



Accessory Breast Tissue

Citation

Patel, Priti P., Ahmed M. S. Ibrahim, Jacob Zhang, John T. Nguyen, Samuel J. Lin, and Bernard T. Lee. 2012. Accessory breast tissue. Eplasty 12:ic5.

Published Version

http://www.eplasty.com/index.php?option=com_content&view=article&id=648&catid=49

Permanent link

<http://nrs.harvard.edu/urn-3:HUL.InstRepos:10357576>

Terms of Use

This article was downloaded from Harvard University's DASH repository, and is made available under the terms and conditions applicable to Other Posted Material, as set forth at <http://nrs.harvard.edu/urn-3:HUL.InstRepos:dash.current.terms-of-use#LAA>

Share Your Story

The Harvard community has made this article openly available.
Please share how this access benefits you. [Submit a story](#).

[Accessibility](#)

Interesting Case Series

Accessory Breast Tissue

**Priti P. Patel, MD, Ahmed M. S. Ibrahim, MD, Jacob Zhang, John T. Nguyen, MD,
Samuel J. Lin, MD, and Bernard T. Lee, MD, MBA**

Beth Israel Deaconess Medical Center/Harvard Medical School, Brookline Avenue, Boston, MA

Correspondence: blee3@bidmc.harvard.edu



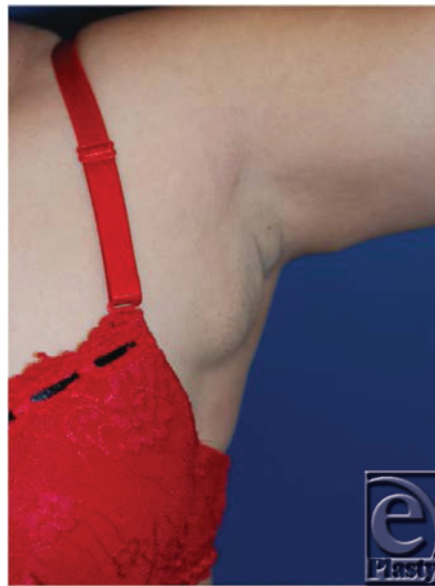

DESCRIPTION

A 36-year-old woman presents with significant pain and swelling over the left axillary area, which she reports worsened over the last 3 years. The tenderness becomes more prominent with her menstrual cycle. The patient denies any other changes in her breast.

NEXT

QUESTIONS

- 1. What is the most likely pathology in this scenario?**
- 2. What is the best course of treatment for this patient?**
- 3. Discuss the classification system for this condition.**

BACK

NEXT

DISCUSSION

Polymastia (supernumerary breasts) is a relatively common congenital condition in which abnormal accessory breast tissue is found in addition to normal breast tissue. However, it may not be evident until puberty.^{1,2} Although accessory breast tissue is usually found along the thoracoabdominal region of the milk line (67%), which extends down to the groin, ectopic breast tissue may also be present in locations such as the face, back, and thigh.^{1,3,4}

About 2% to 6% of females and 1% to 3% of males are affected by this condition, a third of whom have more than one area of supernumerary tissue growth. Occurrence rates vary widely on the basis of ethnicity and gender, ranging from as low as 0.6% in Caucasians to as high as 5% in Japanese females.^{3,4}

Symptoms include swelling and tenderness of the affected region, thickening of the axilla and limited range of shoulder motion, and irritation from clothing. These symptoms are usually worsened by the onset of puberty and pregnancy. Supernumerary breast tissue also develops during this period alongside normal breast tissue growth.¹

Polymastia was categorized in 1915 by Kajava, whose classification system still remains in use today.³⁻⁵

Class I consists of a complete breast including glandular tissue, nipple, and areola.

Class II consists of only glandular tissue and nipple, without areola.

Class III consists of only glandular tissue and areola, without nipple.

Class IV consists of only glandular tissue.

Class V (pseudomamma) consists of only nipple and areola, without glandular tissue.

Class VI (polythelia) consists of only the nipple.

Class VII (polythelia areolaris) consists of only the areola.

Class VIII (polythelia pilosa) consists of only hair.

The development of breast neoplasm in ectopically located glandular tissue has been depicted. Madej et al⁶ describe a rare case of a 50-year-old woman who, in spite of undergoing regular mammography screening, developed an invasive accessory breast cancer. On physical examination, a 2-cm tumor located 4 cm below the left inframammary fold was detected, which infiltrated the thoracic wall. Biopsy revealed an invasive stage IIIB ductal breast cancer. The patient was managed by chemotherapy and surgical excision. The authors advocate that a diagnosis of accessory breast cancer be made by physical examination and ultrasonography. When a diagnosis of symptomatic accessory breast is made, preventive resection of accessory breast may be the treatment of choice.

There are many possible treatments to correct polymastia; however, it is generally recommended that accessory breast tissue be excised.^{1,7} Sadove and van Aalst⁸ reported that when compared to other congenital and acquired breast anomalies, correction of polymastia with breast reduction techniques required the least number of operations per patient. To assess the surgical treatment of axillary accessory breast tissue, Aydogan et al⁹ performed a retrospective analysis of 29 patients over a period of 8 years, of which 16 patients had unilateral and 13 patients had bilateral accessory breasts; 21 patients underwent excision of breast tissue, 5 had liposuction, and 3 had both. It was reported that excision, liposuction, or both resulted in satisfactory outcomes. Fan¹⁰ describes an alternative tumescent liposuction technique to prevent the occurrence of the central depression appearance that is often left as a result of the adjacent fat tissue remnant following the traditional methods of resecting the accessory breast tissue. This alternative approach may result in minimal scarring and better contour than can be obtained by conventional methods.

Regardless of the technique utilized, attempts at removing accessory breast tissue can lead to surgical complications such as contour irregularities, seromas, and possibly recurrence. Large resections often benefit from postoperative drain usage.

REFERENCES

1. Lesavoy MA, Gomez-Garcia A, Nejdl R, et al. Axillary breast tissue: clinical presentation and surgical treatment. *Ann Plast Surg.* 1995;35:356-60.
2. Loukas M, Clarke P, Tubbs RS. Accessory breasts: a historical and current perspective. *Am Surg.* 2007;73:525-8.
3. Gabriel A. Breast embryology. Available at: <http://emedicine.medscape.com/article/1275146-overview#showall>. Accessed August 20, 2011.
4. Castano M. Dorsal scapular supernumerary breast in a woman. Case report. *Plast Reconstr Surg.* 1969;43:536-7.
5. Metzker A. Supernumerary nipple. Available at: <http://emedicine.medscape.com/article/1117825-overview#showall>. Accessed August 20, 2011.
6. Madej B, Balak B, Winkler I, et al. Cancer of the accessory breast—a case report. *Adv Med Sci.* 2009;54:308-10.
7. Brightmore TG. Cystic lesion of a dorsal supernumerary breast in a male. *Proc R Soc Med.* 1971;64:662-3.
8. Sadove AM, van Aalst JA. Congenital and acquired pediatric breast anomalies: a review of 20 years' experience. *Plast Reconstr Surg* 2005;115:1039-50.
9. Aydogan F, Baghaki S, Celik V, et al. Surgical treatment of axillary accessory breasts. *Am Surg.* 2010;76:270-2.
10. Fan J. Removal of accessory breasts: a novel tumescent liposuction approach. *Aesthetic Plast Surg.* 2009;33:809-13.

Patel et al. Accessory Breast Tissue. www.ePlasty.com, Interesting Case, April 23, 2012

BACK