



Pulmonary hypertension caused by pulmonary venous hypertension

Citation

Kulik, Thomas J. 2014. "Pulmonary hypertension caused by pulmonary venous hypertension." Pulmonary Circulation 4 (4): 581-595. doi:10.1086/678471. <http://dx.doi.org/10.1086/678471>.

Published Version

doi:10.1086/678471

Permanent link

<http://nrs.harvard.edu/urn-3:HUL.InstRepos:13890786>

Terms of Use

This article was downloaded from Harvard University's DASH repository, and is made available under the terms and conditions applicable to Other Posted Material, as set forth at <http://nrs.harvard.edu/urn-3:HUL.InstRepos:dash.current.terms-of-use#LAA>

Share Your Story

The Harvard community has made this article openly available.
Please share how this access benefits you. [Submit a story](#).

[Accessibility](#)

Pulmonary hypertension caused by pulmonary venous hypertension

Thomas J. Kulik

Department of Pediatrics, Harvard Medical School, Boston, Massachusetts, USA; and Department of Cardiology, Division of Cardiac Critical Care, and the Pulmonary Hypertension Program, Boston Children's Hospital, Boston, Massachusetts, USA

Abstract: The effect of pulmonary venous hypertension (PVH) on the pulmonary circulation is extraordinarily variable, ranging from no impact on pulmonary vascular resistance (PVR) to a marked increase. The reasons for this are unknown. Both acutely reversible pulmonary vasoconstriction and pathological remodeling (especially medial hypertrophy and intimal hyperplasia) account for increased PVR when present. The mechanisms involved in vasoconstriction and remodeling are not clearly defined, but increased wall stress, especially in small pulmonary arteries, presumably plays an important role. Myogenic contraction may account for increased vascular tone and also indirectly stimulate remodeling of the vessel wall. Increased wall stress may also directly cause smooth muscle growth, migration, and intimal hyperplasia. Even long-standing and severe pulmonary hypertension (PH) usually abates with elimination of PVH, but PVH-PH is an important clinical problem, especially because PVH due to left ventricular noncompliance lacks definitive therapy. The role of targeted PH therapy in patients with PVH-PH is unclear at this time. Most prospective studies indicate that these medications are not helpful or worse, but there is ample reason to think that a subset of patients with PVH-PH may benefit from phosphodiesterase inhibitors or other agents. A different approach to evaluating possible pharmacologic therapy for PVH-PH may be required to better define its possible utility.

Keywords: pulmonary hypertension, pulmonary venous hypertension.

Pulm Circ 2014;4(4):581-595. DOI: 10.1086/678471.

As a perfect example of how clinical imperative can drive basic physiological investigation, studies of the effect of pulmonary venous hypertension (PVH) on the lung's circulation were in full swing by the very early 1950s,¹ close on the heels of the development of surgical relief of mitral valve stenosis. Cardiac catheterization of patients with mitral valve disease has characterized the physiology of PVH, and histological investigations demonstrated the microvascular changes provoked by PVH. Just as important, the effect of relief of left atrial (LA) hypertension on the circulation has been extensively reported, usually for patients who have had mitral valve intervention. We have learned that the circulatory alterations provoked by PVH share some characteristics with other forms of pulmonary hypertension (PH), such as the idiopathic variety, PH due to chronic alveolar hypoxia, and PH secondary to congenital cardiac shunting lesions. For example, acute "reactivity"

to vasodilators may be observed, and there is overlap in the microarchitectural abnormalities seen. On the other hand, the "natural history" of PVH-PH is very different than that of the idiopathic variety or that seen with shunting defects: in the former (as demonstrated with mitral valve disease), PH is likely to largely or completely resolve if PVH is relieved, even with long-standing and severely increased pulmonary vascular resistance (PVR),^{2,3} while in the latter two, PH is more likely to inexorably increase. PVH-PH is therefore one of the very few "models" of increased PVR in which removal of the stimulus is often possible, which is followed by substantial reduction of PVR. (PH caused by chronic alveolar hypoxia shares this quality, but the vascular pathology and elevation of PVR are usually much less severe).⁴⁻⁷

This review will discuss (1) anatomic and physiologic abnormalities that cause PVH; (2) how PVH impacts the

Address correspondence to Dr. Thomas J. Kulik, Pulmonary Hypertension Program, Boston Children's Hospital, 300 Longwood Avenue, Boston, MA 02115, USA. E-mail: thomas.kulik@cardio.chboston.org.

Submitted November 12, 2013; Accepted April 16, 2014; Electronically published October 13, 2014.

© 2014 by the Pulmonary Vascular Research Institute. All rights reserved. 2045-8932/2014/0404-0005. \$15.00.

pulmonary microvascular architecture and physiology, with emphasis on its effect on PVR; (3) the effect of reduction of pulmonary venous pressure on PVR; (4) mechanical forces, especially increased wall stress, as the putative proximate cause of increased PVR with PVH; and (5) issues related to evaluating pharmacologic therapy aimed at reducing PVH-PH. The effect of PVH on lung water is an important but somewhat distinct issue and is not explored. Clinical presentation and diagnostic evaluation are not discussed, nor are specific therapeutic recommendations offered.

CAUSES OF PVH

Multiple abnormalities increase pulmonary venous pressure. One can, and probably should, separate the causes of PVH into two types: (i) those involving increased pressure in the left atrium or extrapulmonary pulmonary veins are referred to as category 1 (corresponding to Dana Point group 2, PH due to left heart disease), and (ii) conditions with primary stenosis/occlusion of intrapulmonary veins (but with normal LA pressure), referred to as category 2 in this review. The Dana Point classification does not specifically accommodate stenosis of the large intrapulmonary veins, although pulmonary veno-occlusive disease is classified as group 1. Both categories share certain characteristics. For example, PH of variable magnitude and some tendency for pulmonary vasodilators to provoke pulmonary edema are seen with both LA hypertension and pulmonary veno-occlusive disease.⁸⁻¹¹ On the other hand, the biology of pathological vascular remodeling originating within the lung (rather than in response to increased LA or proximal pulmonary venous pressure)¹² must be in some ways different from that seen with category 1 PVH. Discussion in this review refers to observations made in and pertinent to category 1 PVH.

Category 1: anatomic and physiologic abnormalities which increase LA or extrapulmonary vein pressure

There are many varieties of these abnormalities, the most important of which include the following:

- i) Anomalously connected pulmonary veins and cor triatriatum.^{13,14} Anomalous connection of the pulmonary veins (to the right atrium, systemic or hepatic veins, or the coronary sinus) can occur with or without obstruction to egress of blood from the veins. In the former, pulmonary vein pressure is usually elevated, and PH can be severe after birth.
- ii) Congenital and acquired structural abnormalities of the mitral valve, including supravalar

mitral ring.¹⁵⁻¹⁸ Rheumatic mitral valve disease is the most common of these abnormalities.

- iii) Narrowing of the extrapulmonary veins. This can be congenital, develop for occult reasons postnatally,¹⁹ or develop after surgery to correct anomalously connected veins.²⁰
- iv) Left ventricular (LV) noncompliance. LV diastolic dysfunction is seen in multiple settings: with dilated, hypertrophic or restrictive cardiomyopathy; structural lesions causing increased LV pressure or volume load (e.g., aortic stenosis); systemic hypertension; in patients with congenital cardiac defects and a small LV.^{21,22} Heart failure and preserved ejection fraction and heart failure with reduced ejection fraction are the most frequent causes of PH due to reduced LV compliance.²¹

Category 2: pulmonary venous stenosis/obstruction within the lung parenchyma

- i) Acquired stenosis or atresia of the intrapulmonary veins. This occurs in several settings: idiopathic, in prematurely born infants with bronchopulmonary dysplasia, after surgical repair of anomalously connected pulmonary veins (including those not obstructed at time of repair), in patients with congenital heart defects without anomalous pulmonary vein connection, and under other circumstances.^{19,20,23-25} It seems unlikely that a single stenotic pulmonary vein can cause significant PH,²⁶ although manifest obstruction of one or more pulmonary veins in one lung can exist with occult obstruction of small veins in the contralateral lung, and additional obstructed veins can develop over time.²⁷
- ii) Pulmonary veno-occlusive disease. In this rare disease, there is stenosis and occlusion of venules and small veins and generally severe and progressive PH.⁹

THE IMPACT OF PVH ON PVR: STRUCTURE, PHYSIOLOGY, AND REVERSIBILITY

Pulmonary arterial pressure (PAP) is increased with PVH, often only due to passive transmission of pulmonary venous pressure (i.e., PVR is unchanged), although PVR in this setting is highly variable and is frequently much increased (see the upper right panel of Fig. 1 in this article and Fig. 2 in Kulik et al.³¹). In 5 reports of adults undergoing intervention for mitral valve disease ($n = 96$ pa-

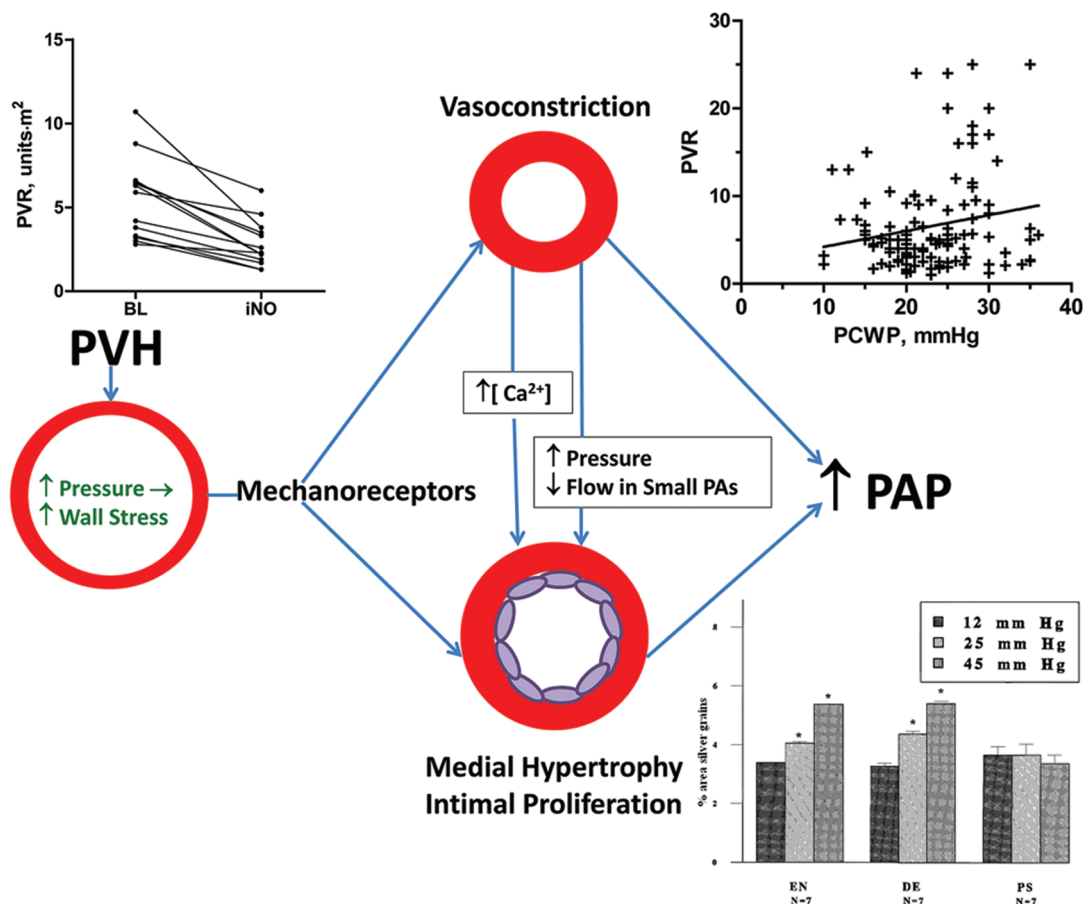

Figure 1. How pulmonary venous hypertension (PVH) causes increased pulmonary vascular resistance (PVR). Increased intravascular pressure increases wall stress in resistance-level pulmonary arteries (PAs), increasing stretch/tension in medial smooth muscle cells (SMCs). This stimulates mechanoreceptors in these cells, causing vasoconstriction, which reversibly increases PVR and also provokes structural changes. The latter may result from shared pathways for smooth muscle contraction and growth and/or reduction in blood flow in very small end and branch PAs. Increased stretch/tension may also directly (independent of vasoconstriction) stimulate medial hypertrophy and intimal hyperplasia. In the upper right panel, pulmonary capillary wedge pressure (PCWP) is plotted against PVR (pulmonary vascular resistance) in 114 adult patients with mitral stenosis (data from Wood et al.²⁸); PVR ranges from normal, despite very high left atrial pressure, to markedly elevated, despite only a modest increase in pulmonary venous pressure. The upper left panel shows the effect of inhaled nitric oxide (iNO) on PVR in 13 children with left atrial hypertension (data from Atz et al.²⁹), demonstrating that a component of increased PVR with PVH is often acutely reversible. BL: baseline, before iNO. The lower right panel shows the relative rate of protein synthesis in the media of rabbit PA strips in tissue culture was measured at wall stresses equivalent to various mean PA pressures using quantitative autoradiography. Protein synthesis increased with wall stress in an endothelium-independent manner; hydrostatic pressure did not alter protein synthesis. Adapted from Kolpakov et al.³⁰ DE: endothelium removed; EN: endothelium present; PS: hydrostatic pressure.

tients), mean PAP ranged from 25 to 104 mmHg (mean \pm standard deviation, 47 ± 12 mmHg), and 41% had mean PAP ≥ 50 mmHg.³²⁻³⁶ Most patients had little or no increase in PVR, but 4 large series reported 23%–29% of adults with mitral valve disease to have PVR ≥ 5 units.^{28,37-39} Data from Guazzi and Borlaug³⁷ indicate roughly the same for patients with LV noncompliance, and variability in PVR is also the case for children with pulmonary vein obstruction (personal observations), indicating that variability in PVR with PVH is a general phe-

nomenon and not limited to mitral valve disease. The fact that many patients have normal PVR may be partly due to passive distention of pulmonary resistance vessels due to pulmonary venous hypertension.^{41,42}

Considerable note has been made of PH “out of proportion” to the magnitude of LA pressure (i.e., a transpulmonary gradient >12 mmHg).^{40,43} Some observers even suggest that this disproportionate increase in PAP may be due to factors independent of the PVH.⁴⁴ Although this notion may be useful in thinking about which patients might most

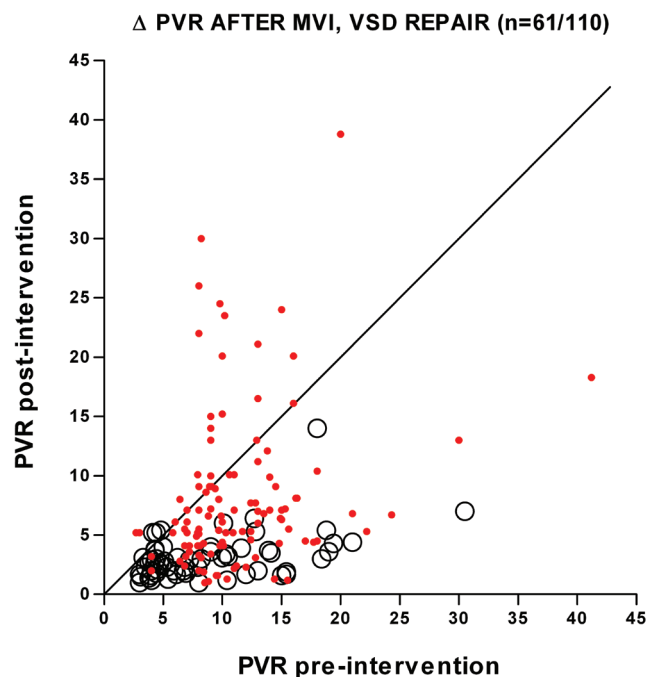

Figure 2. Change in pulmonary vascular resistance (PVR) after mitral valve intervention to effect relief of mitral stenosis/regurgitation (circles; $n = 61$ patients) or closure of ventricular septal defect (VSD; dots; $n = 110$ patients). Nearly all patients with mitral valve disease had a large decrease in PVR after relief of left atrial hypertension. Conversely, for patients with a VSD, the response was quite variable, and many had unchanged or increased PVR after repair. Adapted from Kulik.³ MVI: mitral valve intervention.

likely benefit from pulmonary vasodilators (see below), it seems likely that “out of proportion” is actually a reflection of garden variety biological variability. Indeed, it has been long appreciated⁴⁵ that the lung’s circulation demonstrates considerable variability in its response to multiple stimuli, including acute and chronic hypoxia,^{46,47} and chronic elevation of flow and pressure due to congenital shunting lesions⁴⁵ (Fig. 2). That is not to say that there is no cellular or molecular basis for this marked variability, just that it is not limited to the response of the pulmonary circulation to PVH. Comparing the genetic, proteomic, and metabolic characteristics of patients with striking elevation in PVR with PVH with those of patients evincing normal PVR despite severe PVH may someday yield insights into the mechanisms involved.

Increased PVR with PVH is due to pathological remodeling and active vasoconstriction

Pathological remodeling. With mitral stenosis, in small pulmonary arteries (PAs) there is distal extension of smooth muscle, medial hypertrophy and fibrosis, longi-

tudinal bundles of smooth muscle in the media, and adventitial thickening.⁴⁸ Donald Heath,⁴⁹ in an early analysis of lung tissue from mostly older adults with mitral stenosis, found no more intimal thickening than in control subjects, but many subsequent reports have described substantial intimal thickening and even fibrosis, including in young patients.⁵⁰⁻⁵⁴ (Two observers in the mid-1950s even averred that mitral valvotomy was unlikely to be of benefit given the extent of the arterial intimal changes,⁵⁵ a demonstration of how tenuous the link can be between histology, physiology, and prediction in the pulmonary circulation.) Higher-grade lesions (e.g., dilatation and plexiform) are but very uncommonly described,^{51,56} and some observers do not believe that they are a feature of PVH-PH.⁴⁸ The small veins often (but not always) have thickened and fibrotic media and may be arterialized (i.e., elastin fibers are condensed into internal and elastic laminae). There may also be intimal fibrosis and longitudinal bundles of smooth muscle cells (SMCs). The capillaries are engorged, with thickened basement membranes. The lymphatics are dilated and thicker than normal.⁵⁷

Wagenvoort and Wagenvoort⁵⁷ found little correlation between pulmonary hemodynamics and histological changes, although others have. I am aware of no information regarding the time course of remodeling, although, as noted above, intimal lesions have been described in young children, and pathological remodeling of PA and venous vessels occurs in utero with obstructed pulmonary venous return.⁵⁸

Vasoconstriction. That PVH can cause vasoconstriction is manifest by an acute decrease in PAP/PVR with vasodilators (intravenous acetylcholine, hexamethonium, prisolene, and inhaled NO; see upper left panel in Fig. 1). The response to these agents is variable, and not all patients show vasodilation, but a decrease of approximately 40% in PAP/PVR is typical.^{28,59-61} Vasoconstriction is also inferred from the fact that PVR often decreases within hours of mitral valve intervention, followed by a further decrease over months (the latter presumably reflecting remodeling of pulmonary vessels).^{34-36,62} In 4 series of balloon mitral valvuloplasty (total, 114 patients), the mean (\pm standard deviation) percentage decrease in PVR immediately after the procedure was $24\% \pm 8\%$, and several months later the PVR was $51\% \pm 9\%$ lower than at baseline.^{34-36,63} I am aware of no published information relating “reactivity” with vasodilators with change in PVR after mitral valve intervention.

Evolution and resolution of PH

As previously noted, despite having PH for many years, adults and older children^{52,54,56,64} with mitral valve dis-

ease who have reduction of LAP with valve repair usually (albeit not invariably) show a substantial decrease or even normalization of PVR (Fig. 2); even patients with mean PAP >50 mmHg generally show a large reduction in PAP and PVR.^{28,63,65,66} Most available hemodynamic data are for ≤ 1 year of follow-up, but one large series demonstrated that the reduction in PVR lasts at least several years.⁶⁷

Reliable reduction of PVR with mitral valve replacement or repair probably also occurs in the first few years of life,^{31,54,56} although the available data are limited and far from definitive. (Published long-term follow-up data for patients with significant and isolated [i.e., without left-to-right shunting] PVH and PH at birth are scant, which is surely a reflection of the tendency of these patients to die early absent relief of the PVH.) This is noteworthy, because it is possible that long-standing PH since birth may be much less likely to resolve with relief of the cause than PH commencing after the pulmonary circulation has matured.³

Remodeling and “reversibility” of increased PVR with PVH

The fact that PVR decreases over a matter of months after mitral valve intervention suggests that the decrease is partly due to favorable remodeling. Unfortunately, there is little documentation of what actually happens with the decrease in PVR, but one can speculate: smooth muscle hypertrophy/hyperplasia presumably regresses, and edema in the vessel walls is perhaps reduced. What happens to the intimal proliferation is unclear. Intimal proliferation and fibrosis do not imply a fixed increase in PVR with mitral stenosis,^{50-52,54} even though such lesions often portend an unfavorable outcome with shunting lesions.⁶⁸ This may be mostly a matter of degree: perhaps the fraction of the vascular bed occluded by intima is smaller with PVH than other forms of PH; the observation by Wagenvoort and Wagenvoort⁵⁰ that intimal lesions are rarely occlusive with PVH is consistent with this. Possibly the pattern of intimal proliferation is relevant. Using three-dimensional reconstruction, Yaginuma and co-workers⁶⁹ found that, with cardiac shunting malformations, intimal occlusion mostly affected small (100–150- μ m diameter) PAs at branch points or at the terminal end of very small vessels. If, with PVH, intimal proliferation is mostly confined to arteries with somewhat larger diameters, it would have less impact on the cross-section area of the vascular bed, and favorable remodeling would therefore be mostly due to reduction of smooth muscle mass.

One investigator's analysis of data sets of hemodynamic information obtained at cardiac catheterization suggests that the hydrodynamics of PVH-PH differ from those of PH without venous hypertension: with PH, mean PVR

and PA compliance are consistently inversely related when LAP is normal, but with elevated LAP (>20 mmHg), compliance decreases as PVR increases.⁷⁰ The reasons for this are unclear, but it could be that PVH stimulates changes in the geometry and mechanical properties of small pulmonary vessels different from those that occur in other forms of PH. The fact that plexiform lesions are seldom seen with PVH, even with long-standing and severe PH, also suggests that the architecture of vascular disease with PVH is, at least in some ways, distinct from that of some other forms of PH. Future investigations will hopefully better define the microanatomic and biological characteristics that distinguish PVH-related PH from other varieties of the condition.

WALL STRESS AND PVH-PH

Many molecules and pathways have been identified as being possibly relevant to pulmonary vascular remodeling and vasoconstriction, but it is still unknown for any type of PH to what extent these pathways are actually relevant, how they interact with other pathways, and which biological components have yet to be uncovered.⁷¹ Abnormalities observed with other forms of PH have been demonstrated with PVH-PH (e.g., increased circulating endothelin-1 levels), but the meaning of this is unclear. For example, the fact that plasma endothelin-1 levels correlate with PAP in heart failure⁷² does not establish a role for the peptide in the genesis of the PH. I will thus refrain from speculation regarding the usual PH molecular suspects, recognizing that some pathways that are relevant in other forms of PH will ultimately be shown to be involved in PVH-PH. Focus will be directed on the hypothesis that the fundamental cause of PVH-increased PVR is increased intravascular pressure, leading to increased wall stress and/or stretching of PAs and veins. This hypothesis has intuitive appeal, given that increased intravascular pressure is the obvious consistent consequence of PVH. The fact that relief of PVH usually substantially reduces PVR also powerfully suggests that increased intravascular pressure plays a signal role. Finally, increased wall stress causes pathologic remodeling in systemic arteries.⁷³⁻⁷⁷

Note that intravascular pressure is not the only plausible relevant mechanical force. The cross-sectional area of the pulmonary vascular bed is presumably reduced with PVH-increased PVR, implying (absent lower flow) that shear stress is increased. A general discussion of the effect of shear on vascular biology is left to previous reviews,^{78,79} although attention will be given to a specific way that endothelial shear may modulate the effect of increased wall stress.

There are at least three ways that increased pressure in pulmonary blood vessels may increase PVR: myogenic

vasoconstriction, pathological remodeling induced by increased wall stress, and vasoconstriction induced by distention of large (main and proximal branch) PAs.

Myogenic vasoconstriction

Contractile activation of smooth muscle can be elicited by increased stretch or tension in smooth muscle itself (although it is modulated by endothelial cells) and plays an important role in adjusting tone in at least some systemic vascular beds.⁸⁰ There is ample reason to think that myogenic constriction can also occur in the lung: first, stretch or increased intraluminal pressure stimulates constriction in segments of small PAs in vitro in multiple species,^{81–85} and second, myogenic tone, at physiologically relevant pressures, has been demonstrated in the in situ lung of the ovine fetus^{86,87} and (pace assertions that this response is lacking in normoxic mature animals⁸⁸) mature feline, canine, and ovine lungs.^{42,89,90}

An apparent objection to the pulmonary myogenic tone hypothesis is the observed effect of exercise on PVR (it generally decreases it). Passive distention of small pulmonary vessels at least partly accounts for the flow-mediated decrease in PVR,⁹¹ which seems inconsistent with the notion of distention-mediated vasoconstriction. Storme and colleagues,⁸⁶ however, showed that, in the fetal lung, vasoconstriction with ductal compression occurs only when endothelial release of NO is blocked using NO synthase inhibition. They surmise that increased PA flow with ductal constriction causes endothelial release of NO, which prevents smooth muscle activation, but when NO production is inhibited, myogenic contraction is made manifest. Inhibition of myogenic contraction by flow-stimulated NO release could also occur with exercise,^{92–94} explaining why distention of small PAs in this setting does not cause vasoconstriction. In fact, the magnitude of endothelial modulation of myogenic tone could at least partially account for variability in PVR with PVH: Cooper and colleagues,⁹⁵ using N^G-monomethyl-L-arginine to inhibit NO production, found that, in adults with PH due to left ventricular noncompliance, those with increased PVR had less baseline NO modulation of PVR than patients with normal PVR. Whether this is due to a limited capacity to generate NO or reduced production for other reasons is unclear, but some patients with PVH and increased PVR show substantial vasodilation with acetylcholine infusion,^{28,96} indicating that the endothelium can have the capacity to produce NO but not generate it maximally at baseline.

The myogenic tone hypothesis as an explanation for PVH-related pulmonary vasoconstriction is currently mostly that. There is still much to be learned about this phenome-

non in the lung. To what extent does it occur in humans? Is the magnitude of stretch caused by PVH-related increased intraluminal pressure enough to stimulate myogenic contraction? Does it operate in the setting of chronically increased intraluminal pressure? What non-smooth-muscle cells and circulating or paracrine factors modulate the response? Why do vasodilators only partly abolish increased PVR with PVH and have no effect at all in some people? Presuming myogenic tone is present and important in the pulmonary circulation, is its mechanism sufficiently distinct from that in systemic vessels that specific inhibition is a possibility? Definitive confirmation and characterization of the role—and possible pharmacologic modulation—of myogenic tone in PVH-PH will likely have to wait until selective antagonists for stretch-operated channels and/or other components of the machinery of mechanically induced contractile activation are developed.^{74,80}

Alas, our fragmentary understanding of the molecular mechanisms underlying the SMC stretch response seriously constrains our ability to better characterize it in vivo and manipulate it. Although investigators have learned a lot about how mechanical forces are translated into biological effect in SMC, a granular picture of the mechanisms involved has yet to evolve. Transmembrane Ca²⁺ flux and Ca²⁺ release from intracellular stores are key early events, but exactly what mediates them is unclear. Stretch-responsive elements in vascular SMC likely include ion channels, possibly including nonselective cation channels dubbed stretch-activated channels (SACs) and multiple others (e.g., transmembrane receptor potential channels, BK_{Ca} channels, K_v channels, ENaC channels, and Cl_{Ca} channels). Some of these channels (e.g., SACs) increase [Ca²⁺] via membrane depolarization, whereas others modulate the increase (e.g., BK_{Ca} channels). Alternatively, or in addition to stretch-sensitive channels, cytoskeletal elements may serve as mechanotransducers. For example, integrins, binding to matrix proteins and cytoskeletal elements, induce changes in the latter and have received much attention as putative primary mechanotransducers. Multiple other structures or molecules (e.g., caveolae and G proteins) may also serve as mechanosensors in SMC.^{76,80,97,98} Considerably more work remains before we learn enough to allow the stretch response to be selectively manipulated toward investigative and therapeutic ends.

Pathological remodeling induced by increased wall stress

Pathological remodeling induced by increased wall stress can occur either as a direct consequence of increased vascular tone or as a reaction to increased stress per se. One

possible explanation for increased vascular resistance in systemic hypertension is that contraction of small arteries becomes “entrenched.” With this “eutropic” remodeling, the lumen of the arteries is reduced in diameter without increasing smooth muscle mass.^{99,100} In an analogous way, might myogenic contraction directly lead to the structural changes seen with PVH and other forms of PH? Perhaps the first question one might ask is whether pathologic remodeling in the lung is eutrophic, or whether there is increased smooth muscle mass in remodeled small vessels? We are not aware of information for PVH-PH (most reports describe medial hypertrophy but do not comment on vessel diameter), but with a large ventricular septal defect, the external diameter of small (generally intraacinar) PAs is normal or reduced much more often than it is dilated, and the luminal diameter is reduced by virtue of increased medial thickness.¹⁰¹⁻¹⁰⁴ Likewise, in multiple experimental models of increased pulmonary blood flow with or without increased PAP, small PAs are usually of normal or reduced diameter.¹⁰⁵⁻¹⁰⁷ Whether smooth muscle mass is normal or increased cannot be determined from the data presented, but reduced vessel diameter (and thickened media) is consistent with eutropic remodeling. Although such remodeling would not directly account for dilation lesions (which are not seen with PVH-PH but are seen with other forms of PH), increased PAP due to narrowed resistance vessels could lead to other microarchitectural abnormalities.

Intimal proliferation is a feature of pathological remodeling in some patients with PVH-PH, and there are at least two ways that this might be linked with myogenic vasoconstriction. First, reduced flow in systemic arteries, or vascular grafts, can cause neointimal proliferation.^{99,108} Because the pulmonary microvascular bed branches dichotomously (and also has lateral branches), distal constriction of the small branches will reduce flow in those vessels; reduced flow in these very small arteries could possibly stimulate neointimal proliferation. The pattern of intimal hyperplasia demonstrated by Yaginuma and colleagues⁶⁹ in patients with congenital cardiac shunting defects and PH—that is, occlusion of very small branches arising from an unaffected larger artery—is consistent with this notion.

Second, systemic veins and arteries subject to high intraluminal pressure develop intimal hyperplasia. Although vascular injury and inflammation may account for some of this effect, stretch probably also causes neointima independently of these factors.^{77,109-111} By increasing PAP via constriction of small PAs, myogenic contraction might thus serve as the inciting stimulus for intimal hyperplasia of more proximal arteries. To what extent

the biology of relatively large systemic veins and arteries applies to very small PAs is unclear, but it is noteworthy that, in a murine model of veins subjected to high pressure, neointimal formation is in part dependent upon expression of early growth response factor-1,⁷⁷ a transcription factor associated with intimal lesions in at least 2 forms of PH;^{112,113} similar observations have been made for tissue inhibitor of metalloproteinase-1.^{111,114}

Finally, because myogenic contraction involves transmembrane Ca^{2+} flux,^{80,115,116} and SMC growth and migration require increased intracellular $[\text{Ca}^{2+}]$,^{117,118} these cellular events related to contraction might simultaneously augment pathological remodeling stimulated by other factors.

Whether or not myogenic contraction is an inciting stimulus for pathological remodeling in the lung, multiple studies of *in vitro* systemic and (to a much lesser extent) PA SMC and vascular segments have shown that stretch increases SMC growth and matrix protein synthesis,^{30,119-123} stimulates intimal hyperplasia,⁷⁷ and has multiple other remodeling-relevant effects (e.g., apoptosis and migration).^{73,74} Over the last 30 years, many studies have been published regarding the impact of mechanical forces on many types of cells and tissues, and it now is axiomatic that wall (and shear) stress are important regulators of vascular architecture.

There is still much to be learned. (i) Most studies compare stretched with unstretched cultured cells, but *in vivo*, it is the magnitude of mechanical stimulus—not its presence versus absence—that is relevant. If an SMC subjected to a 5% periodic strain (due to pulsatile expansion of the artery) is subjected to an 8% strain due to higher intraluminal pressure, how does it respond? (ii) Stretched cultured cells are almost always attached to a two-dimensional surface, but they behave differently when embedded in a three-dimensional matrix, which better reflects their *in situ* geometrical arrangement.⁷⁴ (iii) In experiments using vessel segments, they are usually statically stretched,^{30,121,122,124} whereas cyclical stretch pertains *in vivo*. (iv) Cells from large, rather than resistance, arteries are used, and the vast majority of experiments use systemic SMC; there are few studies of PA SMC or vascular segments. Because at least some PA SMC characteristics differ according to the size of the vessel,¹²⁵ experiments using small (<300- μm diameter) vessels or cells from them would be required to know how the body of work noted above applies to the PAs that control PVR. (v) Upon which cells does wall stress act, and how do they modulate contractility and growth? Although most studies have focused on SMC, cultured systemic endothelial cells

respond to pulsatile stretch by increasing production of angiotensin II and superoxide.¹²⁶ Adventitial cells could also be involved.

More studies of the impact of mechanical forces on cellular and molecular events in whole tissues and the *in vivo* pulmonary circulation are needed, but this is challenging. PVH is the only definable stimulus that increases PAP without increased flow, alveolar hypoxia, genetic modification, toxins, or other pharmacological agents, but these studies are technically more difficult than other models of PH. Few have addressed cellular and molecular mechanisms involved in pathologically remodeling.¹²⁷⁻¹²⁹ Ultimately, however, a deeper comprehension of the mechanisms of all types of PH must include a more precise reckoning of how increased wall stress regulates vascular biology.

Vasoconstriction induced by distention of large (main and proximal branch) PAs

Multiple investigators have found that distention of the main or proximal branch PAs acutely increases PVR, presumably via neutrally mediated constriction of resistance vessels. These studies have used closed¹³⁰⁻¹³⁶ and open-chest^{137,138} canine and ovine preparations, and there is one report involving human infants undergoing cardiac catheterization.¹³⁹ The magnitude of PAP increase is variable, generally being modest but sometimes considerable. Infiltration of the large PAs with xylocaine distal to the distended segment^{130,133} and surgical disruption of the adventitia¹³⁴ reduce or abolish the vasoconstriction, as does 6-hydroxydopamine,^{133,134} suggesting that nerves running from large to resistance PAs mediate the vasoconstriction. If so, the nerves are apparently not catecholaminergic, because alpha receptor blockade does not abolish the response.^{131,133} Ganglionic blocking agents, sympathectomy, and vagotomy do not abolish the vasoconstriction.^{130,131}

Not all investigators have found large PA distention to cause distal vasoconstriction.¹⁴⁰⁻¹⁴² Indeed, one investigator responsible for multiple articles describing this vasoconstrictor response (Juratsch) subsequently collaborated on a study suggesting that the technique used by him (inflation of a “Laks” catheter in the main PA to cause distention) may occlude a branch PA and hence increase PAP due to increased flow rather than vasoconstriction.¹⁴¹ However, given that multiple investigators have demonstrated distention-mediated vasoconstriction using multiple techniques, it is hard to discount the possibility that this “reflex” is an important feature of the lung’s circulation. That said, the magnitude of distention required to cause vasoconstriction is rarely quantified, and it is un-

known whether the surely gradual increase in PA diameter accompanying the gradual onset of PH with PVH would be sufficient to stimulate much, if any, vasoconstriction. It seems more likely that the stretch vasoconstrictor response mediates or augments acute increases in PAP occasioned by exercise or other stimuli in people with preexisting PH rather than being an important factor in the genesis of PH.

TREATING PVH-PH

Over half a century ago, cardiologists caring for and performing hemodynamic studies involving people with mitral stenosis appreciated that LA pressure can exceed serum oncotic pressure, putting these patients at risk for pulmonary edema. They suggested that increased resistance to flow through precapillary arteries may be protective, shielding capillaries from high pressure at the cost of limiting cardiac output.^{1,28} Paul Wood, the acerbic “gale force wind of British cardiology,”^{143,144} concluded that pulmonary edema, congestive hemoptysis, and paroxysmal orthopnea were less common in patients with mitral stenosis and high PVR than in those with lower resistance.³⁴ Reducing precapillary constriction with vasodilators can indeed provoke pulmonary edema in some patients with PVH.⁸⁻¹¹ On the other hand, at least one clinician, practicing early in the days of mitral valve palliation, concluded that those with mitral valve disease and high PAP had increased risk of dyspnea attacks relative to those with lower pressure,⁶⁰ and it is certainly plausible that, for some patients, limitation of right ventricular output due to PH, not lung water, is what causes most symptoms. Pharmacologic modulation of the body’s (apparently excessive) response to myocardial dysfunction (diuretics, angiotensin converting enzyme inhibitors, and beta blockers) is foundation therapy for congestive LV failure, and one could argue analogously that carefully monitored use of agents aimed at reducing excessively increased PVR could be useful for some patients with PVH.

However, defining what role PH-targeted therapy may play in the context of PVH-PH is complicated by the current demographic characteristics associated with this derangement. Because mitral valve disease is now largely susceptible to mechanical alleviation, PVH (at least in adults) is mostly a consequence of LV dysfunction. Clinical trials of PH-targeted therapy have therefore involved patients with an additional and often severe physiological liability related to the left heart. So far, at least, there is little to suggest that vasodilators are helpful in patients with LV dysfunction and PVH-PH, and some appear to be harmful. As has been well-reviewed by Guazzi and Arena,²¹ trials of

prostacyclin and endothelin receptor antagonists in patients with congestive heart failure have not yielded significant clinical or hemodynamic benefit or have actually exacerbated heart failure or hastened death. Calcium channel blockers have received little attention in this regard, perhaps because of early studies showing them, with congestive heart failure, to not confer survival benefit and safety concerns regarding their use in this context.^{145,146} A recently reported 16-week randomized, placebo-controlled trial of riociguat in 201 patients with heart failure with LV systolic dysfunction and PH (baseline mean PAP, ~40 mmHg) found that this guanylate cyclase stimulator had no significant effect, relative to placebo, on the primary end point of PAP (although cardiac output was increased, and there was improvement in a health-related quality of life index).¹⁴⁷

The story may be different for sildenafil. Multiple small studies of patients with heart failure and systolic dysfunction suggest that this medication improves pulmonary vascular hemodynamics and sometimes functional status (reviewed in Guazzi and Arena,²¹ Cooper et al.,¹⁴⁸ and Redfield et al.¹⁴⁹). For example, Lewis and colleagues,¹⁵⁰ in a randomized 12-week placebo-controlled trial, found that sildenafil decreased PVR, increased peak oxygen consumption with exercise, and had other salutary clinical effects in patients with systolic heart failure and PH. More information is pending: the Sildenafil in Heart Failure (SilHF) trial, a multicenter, randomized, placebo-controlled clinical trial of sildenafil for patients with heart failure and systolic LV dysfunction, is enrolling patients (October 2014).¹⁴⁸ In this 6-month trial, inclusion criteria include (among others) a systolic PAP >40 mmHg (by echocardiography), and the co-primary end points are patient global assessment and 6-minute walk test.

On the other hand, two studies involving patients with heart failure but *preserved* LV systolic function had disparate findings. Guazzi et al.¹⁵¹ reported that sildenafil significantly improved LV compliance and pulmonary hemodynamics after 6 and 12 months. (The patients had baseline mean PAP of ~38 mmHg and PVR of ~3.6 Wood units.) However, the much larger RELAX trial demonstrated no difference in peak VO₂, 6-minute walk distance, or mean clinical status rank score.¹⁴⁹ (The median systolic PAP by echocardiography was 41 mmHg, considerably lower than in the Guazzi trial, assuming that the noninvasive estimate was accurate.)

Lacking clear benefit, and with evidence of unfavorable effects with some agents, routine use of targeted PH therapy to treat PVH-PH is currently discouraged.^{21,43,147,152} However, the question of whether pharmacologic therapy

could be beneficial is a complex one and is not fully answered by existing studies. It is perhaps useful to speculate on possible reasons why these medications have not appeared to be helpful in the context of PVH-PH, despite their utility in class 1 PH.

The drugs tested are ineffective in reducing PVR in PVH-PH. Although this is likely true for some patients and some drugs (e.g., riociguat), studies have shown that epoprostanol and sildenafil effected at least as much reduction in PVR in patients with heart failure as with idiopathic pulmonary arterial hypertension (PAH).^{150,151,153,154} The fact that many patients with PH due to mitral valve disease are “reactive” when tested with acute vasodilators also suggests that, as a group, patients with PVH-PH should be at least as likely to reduce PVR with chronic vasodilator therapy as other patients with PH.

Unfavorable effects of the medications may be more important than any hemodynamic benefit. Increased lung water is an obvious possible pernicious adverse effect, but there could be any number of others, some known (i.e., fluid retention with endothelin receptor antagonists¹⁵⁵) and others not yet identified. The Flolan International Randomized Survival Trial trial, in which epoprostanol was given to patients with LV dysfunction, is illustrative.¹⁵³ Both PAP and PVR were significantly reduced, but the study was halted early because of increased mortality among treated subjects.

In patients with left heart failure, the physiological liability related to LV dysfunction overwhelms that contributed by PH. This seems likely to be the case when PAP is only modestly elevated and right ventricular (RV) function is adequate, and it could be true even with markedly elevated PAP and severe LV dysfunction. Janicki et al.¹⁵⁶ found that patients with pulmonary vascular disease were able to generate similar cardiac outputs with exercise as patients with heart failure despite having considerably higher PAP, suggesting that LV rather than RV function can be rate-limiting in patients with LV failure and PH. Also, consider that, even when targeted agents are used for patients with PH and normal LV function (e.g., idiopathic PAH), their effect on hemodynamic parameters and exercise capacity is usually quite modest.¹⁵⁴ With severe LV systolic or diastolic dysfunction, the LV may not be up to increasing its output or reserve on account of a small increment in RV performance.

Also, surely patients in any clinical trial who have little elevation in PVR (especially with good RV function) have much less, if anything, to gain from a reduction in that variable compared with those patients with markedly elevated PAP. Data from the trials noted above are consistent

with this. The Lewis study¹⁵⁰ found that the change in oxygen consumption with sildenafil correlated with baseline PVR—those with the highest pretreatment PVR had the greatest increase in oxygen consumption with the drug. In the Guazzi trial of sildenafil with left heart failure,¹⁵¹ the absolute decrease in PVR was (not surprisingly) greatest in those with the highest baseline resistance. With a few exceptions, clinical trials of pulmonary vasodilators with left heart failure have not specified a minimum PAP for inclusion or required only modest elevation, meaning that, *a priori*, some fraction of subjects stood relatively little to gain from a reduction in PVR. In fact, the difference in findings between the RELAX and Guazzi sildenafil trials might, at least in part, relate to the fact that patients likely had higher PAP (and more RV dysfunction) in the latter trial.¹⁴⁹ The greater the percentage of patients with relatively low PAP, the less likely that benefit will be demonstrated, even if some people with higher pressure have significant improvement.

Uncovering what, if any, role targeted PH pulmonary therapy can play in people with PVH may therefore require clinical trials with enrollment limited to patients with substantial PH (and perhaps RV dysfunction); alternatively, a subanalysis of outcomes among patients with high PAP could be performed for large studies that contain subjects with a range of PAP, assuming a sufficient number of patients. However, this poses practical problems. First, accurate determination of baseline pulmonary vascular hemodynamics, given the limitations of echocardiography in accurately estimating PAP,¹⁵⁷ requires cardiac catheterization, with the attendant expense and logistical complications. Second, enrollment of an adequate number of subjects is more challenging if entry criteria are more stringent and subjects need to consent to invasive studies. Alternatively, *n-of-1*-like trials, in which a smaller number of patients are more intensively monitored,¹⁵⁸ may yield generalizable information and be a means of tailoring therapy to individual patients. Echocardiographic screening (for PAP and RV and LV function) and clinical characteristics could identify patients most likely to benefit from targeted PH therapy, and these people could be carefully evaluated for clinically meaningful improvement with therapy. The medication would be discontinued absent positive effect; reevaluation after being switched to placebo could be undertaken for those who appeared to derive benefit. Although expensive and cumbersome, this sort of approach may be a way to rationally use agents that, while showing sufficient promise (e.g., sildenafil) in small trials, do not prove helpful when applied to a mixed (in terms of PAP/PVR and RV function) population of patients. Alter-

natively (or additionally), the response of the pulmonary circulation to exercise may better stratify patients relative to the likelihood of a favorable response to targeted therapy.¹⁵⁹

SUMMARY

Increased PVR due to PVH is a clear demonstration of the effect of increased pressure *per se* on pulmonary vascular tone and structure and is therefore of special interest: the impact of any process that increases PAP (e.g., hypoxia, toxins, and genetic causes) may be magnified by the inherent tendency for PH to beget more PH. Even were the mechanisms involved in the genesis of, for example, idiopathic PAH to be distinct from those operative in PVH-PH, understanding the latter could lead to therapies to ameliorate the effects of the former. PVH-PH confirms the huge variability in the pulmonary circulation's response to vasoconstrictive/pathological remodeling stimuli and offers up a relatively clean model to investigate the biology of this variability. It also shows that, more palpably than in any other form of PH, even long-standing and severely increased PVR can abate with elimination of the inciting stimulus. We do not know what fraction of this resolution is attributable to release of vasoconstriction, reduction of medial hypertrophy with or without intimal hyperplasia, or other structural vascular changes, but this favorable physiological/structural remodeling might serve as a paradigm for pulmonary vascular healing with other forms of PH.

We need much better characterization of the molecular mechanisms of stretch/tension transduction on SMC, including delineation of any differences specific to pulmonary blood vessels. This may lead to means of interfering with mechanically stimulated contraction and remodeling in the pulmonary circulation, which would be invaluable for better defining the role that increased pressure plays, and to developing new types of therapy for all forms of PH.

Despite its capacity for reversal, PVH-PH is an important clinical problem, especially because LV diastolic dysfunction lacks definitive therapy. Clinical studies thus far mostly suggest that currently available targeted PH therapy is not useful—or worse—for the general population of patients with PVH related to left heart dysfunction. However, there are a few reports suggesting that a subset of patients may benefit from such therapy, and the question of whether current or future medications used to alleviate other forms of PH can be safe and useful in this context still hangs fire. It may be that a different way of answering this question is needed, in which patients whose pul-

monary vascular phenotype drives their physiology as much as their left ventricular phenotype are treated and evaluated.

Source of Support: Nil.

Conflict of Interest: None declared.

REFERENCES

- Dexter L. Pathologic physiology of mitral stenosis and its surgical implications. *Bull N Y Acad Med* 1952;28:90–105.
- Kiefer TL, Bashore TM. Pulmonary hypertension related to left-sided cardiac pathology. *Pulm Med* 2011;2011:381787.
- Kulik TJ. Pulmonary blood flow and pulmonary hypertension: is the pulmonary circulation flowophobic or flowophilic? *Pulm Circ* 2012;2:327–339.
- Arias-Stella J, Saldana M. The terminal portion of the pulmonary arterial tree in people native to high altitudes. *Circulation* 1963;28:915–925.
- Heath D, Smith P, Rios Dalenz J, Williams D, Harris P. Small pulmonary arteries in some natives of La Paz, Bolivia. *Thorax* 1981;36:599–604.
- Heath D, Williams D, Rios-Dalenz J, Calderon M, Gosney J. Small pulmonary arterial vessels of Aymara Indians from the Bolivian Andes. *Histopathology* 1990;16:565–571.
- Penaloza D, Arias-Stella J. The heart and pulmonary circulation at high altitudes: healthy highlanders and chronic mountain sickness. *Circulation* 2007;115:1132–1146.
- Bocchi EA, Bacal F, Auler Junior JO, Carmone MJ, Bellotti G, Pileggi F. Inhaled nitric oxide leading to pulmonary edema in stable severe heart failure. *Am J Cardiol* 1994;74:70–72.
- Montani D, O'Callaghan DS, Savale L, et al. Pulmonary veno-occlusive disease: recent progress and current challenges. *Resp Med* 2010;104(suppl 1):S23–S32.
- Mogollón Jiménez MV, Escorrea Ortega AM, Hinojosa Pérez R, et al. Comparison between two drugs on the hemodynamic evaluation of pulmonary hypertension prior to heart transplantation. *Transplant Proc* 2008;40:3009–3011.
- Baird JS, Havalad V, Aponte-Patel L, et al. Nitric oxide-associated pulmonary edema in children with pulmonary venous hypertension. *Pediatr Cardiol* 2013;34:817–825.
- Riedlinger WFJ, Juraszek AL, Jenkins KJ, et al. Pulmonary vein stenosis: expression of receptor tyrosine kinases by lesion cells. *Cardiovasc Pathol* 2006;15:91–99.
- Newfeld EA, Wilson A, Paul MH, Reisch JS. Pulmonary vascular disease in total anomalous pulmonary venous drainage. *Circulation* 1980;61:103–109.
- Alphonso N, Norgaard MA, Newcomb A, d'Udekem Y, Brizard CP, Cochrane A. Cor triatriatum: presentation, diagnosis and long-term surgical results. *Ann Thorac Surg* 2005;80:1666–1671.
- McElhinney DB, Sherwood MC, Keane JF, del Nido PJ, Almond CS, Lock JE. Current management of severe congenital mitral stenosis: outcomes of transcatheter and surgical therapy in 108 infants and children. *Circulation* 2005;112:707–714.
- Chandrashekhar Y, Westaby S, Narula J. Mitral stenosis. *Lancet* 2009;374:1271–1283.
- Barbieri A, Bursi F, Grigioni F, et al. Prognostic and therapeutic implications of pulmonary hypertension complicating degenerative mitral regurgitation due to flail leaflet: a multicenter long-term international study. *Eur Heart J* 2011;32:751–759.
- Toscano A, Pasquini L, Iacobelli R, et al. Congenital supralvar mitral ring: an underestimated anomaly. *J Thorac Cardiovasc Surg* 2009;137:538–542.
- Bini RM, Cleveland DC, Ceballos R, Barger LM Jr., Pacifico AD, Kirklin JW. Congenital pulmonary vein stenosis. *Am J Cardiol* 1984;54:369–375.
- Seale AN, Uemura H, Webber SA, et al. Total anomalous pulmonary venous connection: morphology and outcome from an international population-based study. *Circulation* 2010;122:2718–2726.
- Guazzi M, Arena R. Pulmonary hypertension with left-sided heart disease. *Nat Rev Cardiol* 2010;7:648–659.
- Burch M, Kaufman L, Archer N, Sullivan I. Persistent pulmonary hypertension late after neonatal aortic valvotomy: a consequence of an expanded surgical cohort. *Heart* 2004;90:918–920.
- Del Cerro MJ, Sabate Rotes A, Carton A, et al. Pulmonary hypertension in bronchopulmonary dysplasia: clinical findings, cardiovascular anomalies and outcomes. *Pediatr Pulmonol* 2014;49:49–59.
- Drossner DM, Kim DW, Maher KO, Mahle WT. Pulmonary vein stenosis: prematurity and associated conditions. *Pediatrics* 2008;122:e656–e661.
- Holmes DR Jr., Monahan KH, Packer D. Pulmonary vein stenosis complicating ablation for atrial fibrillation: clinical spectrum and interventional considerations. *JACC Cardiovasc Interv* 2009;2:267–276.
- Driscoll DJ, Hesslein PS, Mullins CE. Congenital stenosis of individual pulmonary veins: clinical spectrum and unsuccessful treatment by transvenous balloon dilation. *Am J Cardiol* 1982;49:1767–1772.
- Sun CC, Doyle T, Ringel RE. Pulmonary vein stenosis. *Hum Pathol* 1995;26:880–886.
- Wood P, Besterman E, Towers MK, McIlroy MB. The effect of acetylcholine on pulmonary vascular resistance and left atrial pressure in mitral stenosis. *Br Heart J* 1957;19:279–286.
- Atz AM, Adatia I, Jonas RA, et al. Inhaled nitric oxide in children with pulmonary hypertension and congenital mitral stenosis. *Am J Cardiol* 1996;77:316–319.
- Kolpakov V, Rekhter MD, Gordon D, Wang WH, Kulik TJ. Effect of mechanical forces on growth and matrix protein synthesis in the in vitro pulmonary artery: analysis of the role of individual cell types. *Circ Res* 1995;77:823–831.
- Kulik TJ, Harris JE, McElhinney DB. The impact of pulmonary venous hypertension on the pulmonary circulation in the young. *Congenit Heart Dis* 2011;6:603–607.
- Goodale F Jr., Sanchez G, Friedlich AL, Scannell JG, Myers GS. Correlation of pulmonary arteriolar resistance with pulmonary vascular changes in patients with mitral stenosis before and after valvulotomy. *New Engl J Med* 1955;252:979–983.

33. Braunwald E, Braunwald NS, Ross J Jr., Morrow AG. Effects of mitral valve replacement on the pulmonary vascular dynamics of patients with pulmonary hypertension. *New Engl J Med* 1965;273:509–514.
34. Levine MJ, Weinstein JS, Diver DJ, et al. Progressive improvement in pulmonary vascular resistance after percutaneous mitral valvuloplasty. *Circulation* 1989;79:1061–1067.
35. Fawzy ME, Mimish L, Sivanandam V, et al. Immediate and long-term effect of mitral balloon valvotomy on severe pulmonary hypertension in patients with mitral stenosis. *Am Heart J* 1996;131:89–93.
36. Dev V, Shrivastava S. Time course of changes in pulmonary vascular resistance and the mechanism of regression of pulmonary arterial hypertension after balloon mitral valvuloplasty. *Am J Cardiol* 1991;67:439–442.
37. Zener JC, Hancock EW, Shumway NE, Harrison DC. Regression of extreme pulmonary hypertension after mitral valve surgery. *Am J Cardiol* 1972;30:820–826.
38. Ribeiro PA, al Zaibag M, Abdullah M. Pulmonary artery pressure and pulmonary vascular resistance before and after mitral balloon valvotomy in 100 patients with severe mitral valve stenosis. *Am Heart J* 1993;125:1110–1114.
39. Hart SA, Krasuski RA, Wang A, Kisslo K, Harrison JK, Bashore TM. Pulmonary hypertension and elevated transpulmonary gradient in patients with mitral stenosis. *J Heart Valve Dis* 2010;19:708–715.
40. Guazzi M, Borlaug BA. Pulmonary hypertension due to left heart disease. *Circulation* 2012;126:975–990.
41. Borst HG, McGreggor M, Whittenberger JL, Berglund E. Influence of pulmonary arterial and left atrial pressures on pulmonary vascular resistance. *Circ Res* 1956;4:393–399.
42. Herno-Weiler CI, Koizumi T, Parker R, Newman JH. Pulmonary vasoconstriction induced by mitral valve obstruction in sheep. *J Appl Physiol* (1985) 1998;85:1655–1660.
43. Galie N, Hoeper MM, Humbert M, et al. Guidelines for the diagnosis and treatment of pulmonary hypertension: the Task Force for the Diagnosis and Treatment of Pulmonary Hypertension of the European Society of Cardiology (ESC) and the European Respiratory Society (ERS), endorsed by the International Society of Heart and Lung Transplantation (ISHLT). *Eur Heart J* 2009;30:2493–2537.
44. Berger G, Hardak E, Obaid W, et al. Characterization of pulmonary venous hypertension patients with reactive pulmonary hypertension as compared to proportional pulmonary hypertension. *Respiration* 2012;83:494–498.
45. Grover RF, Vogel JH, Averill KH, Blount SG Jr. Pulmonary hypertension. Individual and species variability relative to vascular reactivity. *Am Heart J* 1963;66:1–3.
46. Grover RF. Chronic hypoxic pulmonary hypertension. In: Fishman AP, ed. *The Pulmonary Circulation: Normal and Abnormal Mechanism, Management, and the National Registry*. Philadelphia: University of Pennsylvania Press, 1990: 283–299.
47. Vogel JH, Weaver WF, Rose RL, Blount SG Jr., Grover RF. Pulmonary hypertension on exertion in normal man living at 10,150 feet (Leadville, Colorado). *Med Thorac* 1962;19: 461–477.
48. Wagenvoort CA, Wagenvoort N. *Pathology of Pulmonary Hypertension*. New York: Wiley, 1977:187–199.
49. Heath D, Whitaker W. The pulmonary vessels in mitral stenosis. *J Pathol Bacteriol* 1955;70:291–298.
50. Wagenvoort CA. Morphological substrate for the reversibility and irreversibility of pulmonary hypertension. *European Heart J* 1988;9(suppl J):7–12.
51. Tandon HD, Kasturi J. Pulmonary vascular changes associated with isolated mitral stenosis in India. *Br Heart J* 1975; 37:26–36.
52. Haworth SG, Hall SM, Panja M. Peripheral pulmonary vascular and airway abnormalities in adolescents with rheumatic mitral stenosis. *Int J Cardiol* 1988;18:405–416.
53. Wagenvoort CA, Wagenvoort N. Smooth muscle content of pulmonary arterial media in pulmonary venous hypertension compared with other forms of pulmonary hypertension. *Chest* 1982;81:581–585.
54. Endo M, Yamaki S, Ohmi M, Tabayashi K. Pulmonary vascular changes induced by congenital obstruction of pulmonary venous return. *Ann Thorac Surg* 2000;69:193–197.
55. Evans W, Short DS. Pulmonary hypertension in mitral stenosis. *Br Heart J* 1957;19:457–472.
56. Collins-Nakai RL, Rosenthal A, Castaneda AR, Bernhard WF, Nadas AS. Congenital mitral stenosis: a review of 20 years' experience. *Circulation* 1977;56:1039–1047.
57. Wagenvoort CA, Wagenvoort N. *Pathology of Pulmonary Hypertension*. New York: Wiley, 1977:195–202.
58. Haworth SG. Total anomalous pulmonary venous return: prenatal damage to pulmonary vascular bed and extrapulmonary veins. *Br Heart J* 1982;48:513–524.
59. Braun K, Izak G, Rosenberg SZ. Pulmonary arterial pressure after prisolone in mitral stenosis. *Br Heart J* 1957;19: 217–221.
60. Davies LG, Goodwin JF, Van Leuven BD. The nature of pulmonary hypertension in mitral stenosis. *Br Heart J* 1954; 16:440–446.
61. Mahoney PD, Loh E, Blitz LR, Herrmann HC. Hemodynamic effects of inhaled nitric oxide in women with mitral stenosis and pulmonary hypertension. *Am J Cardiol* 2001;87: 188–192.
62. Dalen JE, Matloff JM, Evans GL, et al. Early reduction of pulmonary vascular resistance after mitral-valve replacement. *New Engl J Med* 1967;277:387–394.
63. Krishnamoorthy KM, Dash PK, Radhakrishnan S, Shrivastava S. Response of different grades of pulmonary artery hypertension to balloon mitral valvuloplasty. *Am J Cardiol* 2002; 90:1170–1173.
64. Gotsman MS, van der Horst RL, Le Roux BT, Williams MA. Mitral valvotomy in childhood. *Thorax* 1973;28:453–457.
65. Kaul TK, Bain WH, Jones JV, et al. Mitral valve replacement in the presence of severe pulmonary hypertension. *Thorax* 1976;31:332–336.
66. Umesan CV, Kapoor A, Sinha N, Kumar AS, Goel PK. Effect of Inoue balloon mitral valvotomy on severe pulmonary arterial hypertension in 315 patients with rheumatic mitral stenosis: immediate and long-term results. *J Heart Valve Dis* 2000;9:609–615.
67. Fawzy ME, Hassan W, Stefadouros M, Moursi M, El Shaer F, Chaudhary MA. Prevalence and fate of severe pulmonary hypertension in 559 consecutive patients with severe rheumatic mitral stenosis undergoing mitral balloon valvotomy. *J Heart Valve Dis* 2004;13:942–947.

68. Hoffman JI, Rudolph AM, Heymann MA. Pulmonary vascular disease with congenital heart lesions: pathologic features and causes. *Circulation* 1981;64:873–877.
69. Yaginuma G, Mohri H, Takahashi T. Distribution of arterial lesions and collateral pathways in the pulmonary hypertension of congenital heart disease: a computer aided reconstruction study. *Thorax* 1990;45:586–590.
70. Tedford RJ, Hassoun PM, Mathai SC, et al. Pulmonary capillary wedge pressure augments right ventricular pulsatile loading. *Circulation* 2012;125:289–297.
71. Rabinovitch M. Molecular pathogenesis of pulmonary arterial hypertension. *J Clin Invest* 2012;122:4306–4313.
72. Cody RJ, Haas GJ, Binkley PF, Capers Q, Kelley R. Plasma endothelin correlates with the extent of pulmonary hypertension in patients with chronic congestive heart failure. *Circulation* 1992;85:504–509.
73. Williams B. Mechanical influences on vascular smooth muscle cell function. *J Hypertens* 1998;16:1921–1929.
74. Haga JH, Li YS, Chien S. Molecular basis of the effects of mechanical stretch on vascular smooth muscle cells. *J Biomech* 2007;40:947–960.
75. Humphrey JD. Mechanisms of arterial remodeling in hypertension: coupled roles of wall shear and intramural stress. *Hypertension* 2008;52:195–200.
76. Lu D, Kassab GS. Role of shear stress and stretch in vascular mechanobiology. *J R Soc Interface* 2011;8:1379–1385.
77. Wu X, Cheng J, Li P, et al. Mechano-sensitive transcriptional factor Egr-1 regulates insulin-like growth factor-1 receptor expression and contributes to neointima formation in vein grafts. *Arterioscler Thromb Vasc Biol* 2010;30:471–476.
78. Davies PF. Hemodynamic shear stress and the endothelium in cardiovascular pathophysiology. *Nat Clin Pract Cardiovasc Med* 2009;6:16–26.
79. Chiu JJ, Chien S. Effects of disturbed flow on vascular endothelium: pathophysiological basis and clinical perspectives. *Physiol Rev* 2011;91:327–387.
80. Hill MA, Meininger GA, Davis MJ, Laher I. Therapeutic potential of pharmacologically targeting arteriolar myogenic tone. *Trends Pharmacol Sci* 2009;30:363–374.
81. Kulik TJ, Evans JN, Gamble WJ. Stretch-induced contraction in pulmonary arteries. *Am J Physiol* 1988;255:H1391–H1398.
82. Belik J. The myogenic response of arterial vessels is increased in fetal pulmonary hypertension. *Pediatr Res* 1995;37:196–201.
83. Madden JA, al-Tinawi A, Birks E, Keller PA, Dawson CA. Intrinsic tone and distensibility of in vitro and in situ cat pulmonary arteries. *Lung* 1996;174:291–301.
84. Ducret T, El Arrouchi J, Courtois A, Quignard JF, Marthan R, Savineau JP. Stretch-activated channels in pulmonary arterial smooth muscle cells from normoxic and chronically hypoxic rats. *Cell Calcium* 2010;48:251–259.
85. Naik JS, Earley S, Resta TC, Walker BR. Pressure-induced smooth muscle cell depolarization in pulmonary arteries from control and chronically hypoxic rats does not cause myogenic vasoconstriction. *J Appl Physiol* (1985) 2005;98:1119–1124.
86. Storme L, Rairigh RL, Parker TA, Kinsella JP, Abman SH. In vivo evidence for a myogenic response in the fetal pulmonary circulation. *Pediatr Res* 1999;45:425–431.
87. Tourneux P, Chester M, Grover T, Abman SH. Fasudil inhibits the myogenic response in the fetal pulmonary circulation. *Am J Physiol Heart Circ Physiol* 2008;295:H1505–H1513.
88. Broughton BR, Walker BR, Resta TC. Chronic hypoxia induces Rho kinase-dependent myogenic tone in small pulmonary arteries. *Am J Physiol Lung Cell Mol Physiol* 2008;294:L797–L806.
89. Shirai M, Ninomiya I, Sada K. Constrictor response of small pulmonary arteries to acute pulmonary hypertension during left atrial pressure elevation. *Jpn J Physiol* 1991;41:129–142.
90. Selkurt EE. Effect of acute pulmonary hypertension on pressure/flow in the canine pulmonary vascular bed. *Resp Physiol* 1985;60:169–180.
91. Naeije R, Vanderpool R, Dhakal BP, Saggar R, Vachier J, Lewis GD. Exercise-induced pulmonary hypertension: physiological basis and methodological concerns. *Am J Respir Crit Care Med* 2013;187:576–583.
92. Johnson LR, Rush JW, Turk JR, Price EM, Laughlin MH. Short-term exercise training increases ACh-induced relaxation and eNOS protein in porcine pulmonary arteries. *J Appl Physiol* (1985) 2001;90:1102–1110.
93. Kumar S, Sud N, Fonseca FV, Hou Y, Black SM. Shear stress stimulates nitric oxide signaling in pulmonary arterial endothelial cells via a reduction in catalase activity: role of protein kinase C delta. *Am J Physiol Lung Cell Mol Physiol* 2010;298:L105–L116.
94. Ogasa T, Nakano H, Ide H, et al. Flow-mediated release of nitric oxide in isolated, perfused rabbit lungs. *J Appl Physiol* (1985) 2001;91:363–370.
95. Cooper CJ, Jevnikar FW, Walsh T, Dickinson J, Mouhaffel A, Selwyn AP. The influence of basal nitric oxide activity on pulmonary vascular resistance in patients with congestive heart failure. *Am J Cardiol* 1998;82:609–614.
96. Wensel R, Opitz CF, Kleber FX. Acetylcholine but not sodium nitroprusside exerts vasodilation in pulmonary hypertension secondary to chronic congestive heart failure. *J Heart Lung Transplant* 1999;18:877–883.
97. Chao JT, Davis MJ. The roles of integrins in mediating the effects of mechanical force and growth factors on blood vessels in hypertension. *Curr Hypertens Rep* 2011;13:421–429.
98. Narayanan D, Bulley S, Leo MD, et al. Smooth muscle cell transient receptor potential polycystin-2 (TRPP2) channels contribute to the myogenic response in cerebral arteries. *J Physiol* 2013;591:5031–5046.
99. Dajnowiec D, Langille BL. Arterial adaptations to chronic changes in haemodynamic function: coupling vasomotor tone to structural remodelling. *Clin Sci (Lond)* 2007;113:15–23.
100. Mulvany MJ. Small artery remodelling in hypertension. *Basic Clin Pharmacol Toxicol* 2012;110:49–55.
101. Haworth SG, Radley-Smith R, Yacoub M. Lung biopsy findings in transposition of the great arteries with ventricular septal defect: potentially reversible pulmonary vascular disease is not always synonymous with operability. *J Am Coll Cardiol* 1987;9:327–333.
102. Rabinovitch M, Haworth SG, Castaneda AR, Nadas AS, Reid LM. Lung biopsy in congenital heart disease: a mor-

- phometric approach to pulmonary vascular disease. *Circulation* 1978;58:1107–1122.
103. Hall SM, Haworth SG. Onset and evolution of pulmonary vascular disease in young children: abnormal postnatal remodelling studied in lung biopsies. *J Pathol* 1992;166:183–193.
 104. Haworth SG, Sauer U, Buhlmeyer K, Reid L. Development of the pulmonary circulation in ventricular septal defect: a quantitative structural study. *Am J Cardiol* 1977;40:781–788.
 105. Friedli B, Kent G, Kidd BS. The effect of increased pulmonary blood flow on the pulmonary vascular bed in pigs. *Pediatr Res* 1975;9:547–553.
 106. Rendas A, Lennox S, Reid L. Aorta-pulmonary shunts in growing pigs. Functional and structural assessment of the changes in the pulmonary circulation. *J Thorac Cardiovasc Surg* 1979;77:109–118.
 107. Fasules JW, Tryka F, Chipman CW, Van Devanter SH. Pulmonary hypertension and arterial changes in calves with a systemic-to-left pulmonary artery connection. *J Appl Physiol* (1985) 1994;77:867–875.
 108. Anggrahini DW, Emoto N, Nakayama K, et al. Vascular endothelial cell-derived endothelin-1 mediates vascular inflammation and neointima formation following blood flow cessation. *Cardiovasc Res* 2009;82:143–151.
 109. Zwolak RM, Adams MC, Clowes AW. Kinetics of vein graft hyperplasia: association with tangential stress. *J Vasc Surg* 1987;5:126–136.
 110. Powell JT, Gosling M. Molecular and cellular changes in vein grafts: influence of pulsatile stretch. *Curr Opin Cardiol* 1998;13:453–458.
 111. Berard X, Deglise S, Alonso F, et al. Role of hemodynamic forces in the ex vivo arterialization of human saphenous veins. *J Vasc Surg* 2013;57:1371–1382.
 112. Dickinson MG, Bartelds B, Molema G, et al. Egr-1 expression during neointimal development in flow-associated pulmonary hypertension. *Am J Pathol* 2011;179:2199–2209.
 113. Kwapiszewska G, Chwalek K, Marsh LM, et al. BDNF/TrkB signaling augments smooth muscle cell proliferation in pulmonary hypertension. *Am J Pathol* 2012;181:2018–2029.
 114. Lepetit H, Eddahibi S, Fadel E, et al. Smooth muscle cell matrix metalloproteinases in idiopathic pulmonary arterial hypertension. *Euro Respir J* 2005;25:834–842.
 115. Yang XR, Lin AH, Hughes JM, et al. Upregulation of osmo-mechanosensitive TRPV4 channel facilitates chronic hypoxia-induced myogenic tone and pulmonary hypertension. *Am J Physiol Lung Cell Mol Physiol* 2012;302:L555–L568.
 116. Storme L, Parker TA, Kinsella JP, Rairigh RL, Abman SH. Chronic hypertension impairs flow-induced vasodilation and augments the myogenic response in fetal lung. *Am J Physiol Lung Cell Mol Physiol* 2002;282:L56–L66.
 117. Ren J, Albinsson S, Hellstrand P. Distinct effects of voltage- and store-dependent calcium influx on stretch-induced differentiation and growth in vascular smooth muscle. *J Biol Chem* 2010;285:31829–31839.
 118. Kuhr FK, Smith KA, Song MY, Levitan I, Yuan JX. New mechanisms of pulmonary arterial hypertension: role of Ca(2)(+) signaling. *Am J Physiol Heart Circ Physiol* 2012;302:H1546–H1562.
 119. Wilson E, Mai Q, Sudhir K, Weiss RH, Ives HE. Mechanical strain induces growth of vascular smooth muscle cells via autocrine action of PDGF. *J Cell Biol* 1993;123:741–747.
 120. Liu G, Hitomi H, Hosomi N, et al. Mechanical stretch augments insulin-induced vascular smooth muscle cell proliferation by insulin-like growth factor-1 receptor. *Exp Cell Res* 2011;317:2420–2428.
 121. Tozzi CA, Poiani GJ, Harangozo AM, Boyd CD, Riley DJ. Pressure-induced connective tissue synthesis in pulmonary artery segments is dependent on intact endothelium. *J Clin Invest* 1989;84:1005–1012.
 122. Han H-C, Ku DN, Vito RP. Arterial wall adaptation under elevated longitudinal stretch in organ culture. *Ann Biomed Engineer* 2003;31:403–411.
 123. Schad JF, Meltzer KR, Hicks MR, Beutler DS, Cao TV, Standley PR. Cyclic strain upregulates VEGF and attenuates proliferation of vascular smooth muscle cells. *Vasc Cell* 2011;3:21.
 124. Bardy N, Karillon GJ, Merval R, Samuel JL, Tedgui A. Differential effects of pressure and flow on DNA and protein synthesis and on fibronectin expression by arteries in a novel organ culture system. *Circ Res* 1995;77:684–694.
 125. Stenmark KR, Fagan KA, Frid MG. Hypoxia-induced pulmonary vascular remodeling: cellular and molecular mechanisms. *Circ Res* 2006;99:675–691.
 126. Delli Gatti C, Osto E, Kouroedov A, et al. Pulsatile stretch induces release of angiotensin II and oxidative stress in human endothelial cells: effects of ACE inhibition and AT1 receptor antagonism. *Clin Exp Hypertens* 2008;30:616–627.
 127. Hawe A, Tsakiris AG, McGoon DC, Rastelli GC. Experimental production of chronic graded mitral valve stenosis. *J Thorac Cardiovasc Surg* 1970;60:559–564.
 128. LaBourene JI, Coles JG, Johnson DJ, Mehra A, Keeley FW, Rabinovitch M. Alterations in elastin and collagen related to the mechanism of progressive pulmonary venous obstruction in a piglet model: a hemodynamic, ultrastructural, and biochemical study. *Circ Res* 1990;66:438–456.
 129. Hunt JM, Bethea B, Liu X, et al. Pulmonary veins in the normal lung and pulmonary hypertension due to left heart disease. *Am J Physiol Lung Cell Mol Physiol* 2013;305(10):L725–L736.
 130. Aramendia P, Taguini CM, Fourcade A, Taguini AC. Reflex vasomotor activity during unilateral occlusion of the pulmonary artery. *Am Heart J* 1963;66:53–60.
 131. Hyman AL. Pulmonary vasoconstriction due to nonocclusive distention of large pulmonary arteries in the dog. *Circ Res* 1968;23:401–413.
 132. Laks MM, Juratsch CE, Garner D, Beazell J, Criley JM. Acute pulmonary artery hypertension produced by distention of the main pulmonary artery in the conscious dog. *Chest* 1975;68:807–813.
 133. Juratsch CE, Jengo JA, Laks MM. Role of the autonomic nervous system and pulmonary artery receptors in production of experimental pulmonary hypertension. *Chest* 1977;71:265–269.
 134. Juratsch CE, Jengo JA, Castagna J, Laks MM. Experimental pulmonary hypertension produced by surgical and chemical denervation of the pulmonary vasculature. *Chest* 1980;77:25–530.

135. Juratsch CE, Emmanouilides GC, Thibeault DW, Baylen BG, Jengo JA, Laks MM. Pulmonary arterial hypertension induced by distention of the main pulmonary artery in conscious newborn, young, and adult sheep. *Pediatric Res* 1980; 14:1332–1338.
136. Juratsch CE, Grover RF, Rose CE, Reeves JT, Walby WF, Laks MM. Reversal of reflex pulmonary vasoconstriction induced by main pulmonary arterial distension. *J Appl Physiol* (1985) 1985;58:1107–1114.
137. Osorio J, Russek M. Reflex changes on the pulmonary and systemic pressures elicited by stimulation of baroreceptors in the pulmonary artery. *Circ Res* 1962;10:664–667.
138. Ueda H, Murao M, Momose T, et al. Effects of unilateral pulmonary artery or vein distension with a balloon on the pulmonary and femoral arterial pressures in anesthetized dogs. *Jpn Heart J* 1965;6:428–442.
139. Baylen BG, Emmanouilides GC, Juratsch CE, Yoshida Y, French WJ, Criley JM. Main pulmonary artery distention: a potential mechanism for acute pulmonary hypertension in the human newborn infant. *J Pediatr* 1980;96:540–544.
140. Murao M, Onodera S, Homma T, Kataoka N, Takabori T. Effects of occlusion and further distension of unilateral pulmonary artery with an inflatable balloon upon systemic and pulmonary hemodynamics. *Jpn Heart J* 1969;10: 59–69.
141. Lloyd TC Jr., Juratsch CE. Pulmonary hypertension induced with an intra-arterial balloon: an alternate mechanism. *J Appl Physiol* (1985) 1986;61:746–751.
142. Lloyd TC Jr. Pulmonary arterial distension does not cause pulmonary vasoconstriction. *J Appl Physiol* (1985) 1986;61: 741–745.
143. Silverman ME, Somerville W. To die in one's prime: the story of Paul Wood. *Am J Cardiol* 2000;85:75–88.
144. Weisse A. Heart to heart: the twentieth century against cardiac disease, an oral history. New Brunswick, NJ: Rutgers University Press, 2002.
145. Opie LH, Yusuf S, Kubler W. Current status of safety and efficacy of calcium channel blockers in cardiovascular diseases: a critical analysis based on 100 studies. *Prog Cardiovasc Dis* 2000;43:171–196.
146. Mahe I, Chassany O, Grenard AS, Caulin C, Bergmann JF. Defining the role of calcium channel antagonists in heart failure due to systolic dysfunction. *Am J Cardiovasc Drugs* 2003;3:33–41.
147. Bonderman D, Ghio S, Felix SB, et al. Riociguat for patients with pulmonary hypertension caused by systolic left ventricular dysfunction: a phase IIb double-blind, randomized, placebo-controlled, dose-ranging hemodynamic study. *Circulation* 2013;128:502–511.
148. Cooper TJ, Guazzi M, Al-Mohammad A, et al. Sildenafil in heart failure (SilHF). An investigator-initiated multinational randomized controlled clinical trial: rationale and design. *Eur J Heart Fail* 2013;15:119–122.
149. Redfield MM, Chen HH, Borlaug BA, et al. Effect of phosphodiesterase-5 inhibition on exercise capacity and clinical status in heart failure with preserved ejection fraction: a randomized clinical trial. *JAMA* 2013;309:1268–1277.
150. Lewis GD, Shah R, Shahzad K, et al. Sildenafil improves exercise capacity and quality of life in patients with systolic heart failure and secondary pulmonary hypertension. *Circulation* 2007;116:1555–1562.
151. Guazzi M, Vicenzi M, Arena R, Guazzi MD. Pulmonary hypertension in heart failure with preserved ejection fraction: a target of phosphodiesterase-5 inhibition in a 1-year study. *Circulation* 2011;124:164–174.
152. Rubin LJ. Treatment of pulmonary hypertension caused by left heart failure with pulmonary arterial hypertension-specific therapies: lessons from the right and LEPHT. *Circulation* 2013;128:475–476.
153. Califf RM, Adams KF, McKenna WJ, et al. A randomized controlled trial of epoprostenol therapy for severe congestive heart failure: the Flolan International Randomized Survival Trial (FIRST). *Am Heart J* 1997;134:44–54.
154. Rich S. The current treatment of pulmonary arterial hypertension: time to redefine success. *Chest* 2006;130:1198–1202.
155. Kalra PR, Moon JC, Coats AJ. Do results of the ENABLE (Endothelin Antagonist Bosentan for Lowering Cardiac Events in Heart Failure) study spell the end for non-selective endothelin antagonism in heart failure? *Int J Cardiol* 2002;85:195–197.
156. Janicki JS, Weber KT, Likoff MJ, Fishman AP. The pressure-flow response of the pulmonary circulation in patients with heart failure and pulmonary vascular disease. *Circulation* 1985;72:1270–1278.
157. Farber HW, Foreman AJ, Miller DP, McGoon MD. REVEAL registry: correlation of right heart catheterization and echocardiography in patients with pulmonary arterial hypertension. *Congest Heart Fail* 2011;17:56–64.
158. Lillie EO, Patay B, Diamant J, Issell B, Topol EJ, Schork NJ. The n-of-1 clinical trial: the ultimate strategy for individualizing medicine? *Per Med* 2011;8:161–173.
159. Lewis GD, Bossone E, Naeije R, et al. Pulmonary vascular hemodynamic response to exercise in cardiopulmonary diseases. *Circulation* 2013;128:1470–1479.