



# Rationale for Prostaglandin I<sub>2</sub> in Bone Marrow Oedema – From Theory to Application

## Citation

Jäger, Marcus, Frank Peter Tillmann, Thomas S Thornhill, Marcus Mahmoudi, Dirk Blondin, Gerd Rüdiger Hetzel, Christoph Zilkens, and Rüdiger Krauspe. 2008. Rationale for prostaglandin in bone marrow oedema – from theory to application. *Arthritis Research & Therapy* 10(5): R120.

## Published Version

doi:10.1186/ar2526

## Permanent link

<http://nrs.harvard.edu/urn-3:HUL.InstRepos:4875087>

## Terms of Use

This article was downloaded from Harvard University's DASH repository, and is made available under the terms and conditions applicable to Other Posted Material, as set forth at <http://nrs.harvard.edu/urn-3:HUL.InstRepos:dash.current.terms-of-use#LAA>

## Share Your Story

The Harvard community has made this article openly available.  
Please share how this access benefits you. [Submit a story](#).

[Accessibility](#)

## Research article

## Open Access

**Rationale for prostaglandin I<sub>2</sub> in bone marrow oedema – from theory to application**

Marcus Jäger<sup>1,3</sup>, Frank Peter Tillmann<sup>2</sup>, Thomas S Thornhill<sup>3</sup>, Marcus Mahmoudi<sup>1</sup>, Dirk Blondin<sup>4</sup>, Gerd Rüdiger Hetzel<sup>2</sup>, Christoph Zilkens<sup>1</sup> and Rüdiger Krauspe<sup>1</sup>

<sup>1</sup>Department of Orthopaedics, Heinrich-Heine University Hospital Duesseldorf, Moorenstrasse 5, D-40225 Duesseldorf, Germany

<sup>2</sup>Clinic for Nephrology and Rheumatology, Heinrich-Heine University Duesseldorf, Moorenstrasse 5, D-40225 Duesseldorf, Germany

<sup>3</sup>Department of Orthopedic Surgery, Brigham and Women's Hospital, Harvard Medical School, 75 Francis Street, Boston, MA 02115, USA

<sup>4</sup>Institute of Diagnostic Radiology, Heinrich-Heine University Duesseldorf, Moorenstrasse 5, D-40225 Duesseldorf, Germany

Corresponding author: Marcus Jäger, [Jaeger@med.uni-duesseldorf.de](mailto:Jaeger@med.uni-duesseldorf.de)

Received: 25 Nov 2007 Revisions requested: 29 Jan 2008 Revisions received: 6 Sep 2008 Accepted: 3 Oct 2008 Published: 3 Oct 2008

*Arthritis Research & Therapy* 2008, **10**:R120 (doi:10.1186/ar2526)

This article is online at: <http://arthritis-research.com/content/10/5/R120>

© 2008 Jäger *et al.*; licensee BioMed Central Ltd.

This is an open access article distributed under the terms of the Creative Commons Attribution License (<http://creativecommons.org/licenses/by/2.0>), which permits unrestricted use, distribution, and reproduction in any medium, provided the original work is properly cited.

**Abstract**

**Introduction** Bone marrow oedema (BME) and avascular osteonecrosis (AVN) are disorders of unclear origin. Although there are numerous operative and non-operative treatments for AVN, pain management in patients with AVN remains challenging. Prostaglandins play an important role in inflammatory responses and cell differentiation. It is thought that prostaglandin I<sub>2</sub> ([PGI<sub>2</sub>] or synonoma prostacyclin) and its analogues promote bone regeneration on a cellular or systemic level. The purpose of this study was to assess the curative and symptomatic efficacy of the prostacyclin analogue iloprost in BME and AVN patients.

**Method** We are reporting on 50 patients (117 bones) affected by BME/AVN who were treated with iloprost. Pain levels before, during and 3 and 6 months after iloprost application were evaluated by a visual analogue scale (VAS). The short form(SF)-36 health survey served to judge general health status before and after treatment. Harris Hip Score (HHS) and Knee Society

Score (KSS) were performed as functional scores and MRI and X-rays before and 3 and 6 months after iloprost application served as objective parameters for morphological changes of the affected bones.

**Results** We found a significant improvement in pain, functional and radiological outcome in BME and early AVN stages after iloprost application, whereas patients with advanced AVN stages did not benefit from iloprost infusions. Mean pain level decreased from 5.26 (day 0) to 1.63 (6 months) and both HHS and KSS increased during follow-up. Moreover, the SF-36 increased from 353.2 (day 0) to 560.5 points (6 months). We found a significant decrease in BME on MRI scans after iloprost application.

**Conclusions** In addition to other drugs, iloprost may be an alternative substance which should be considered in the treatment of BME/AVN-associated pain.

**Introduction**

Avascular osteonecrosis (AVN) is a common and multifactorial disease. It has a high incidence, estimated to be 15,000 cases of AVN in the femoral head per year in the USA [1]. Frequent risk factors include trauma, steroid therapy or hypercortisolemia [2-4], alcohol abuse and different coagulopathies, for example, activated protein C (APC) resistance, protein S deficiency, prothrombin mutations and hyperhomocysteinaemia [5,6]. There are also several rare factors associated with osteonecrosis, such as systemic infection diseases (eg, HIV)

[7,8], storage diseases (eg, Gaucher disease) [9], metabolic disorders (eg, hyperuricaemia, hyperlipidaemia) [10,11], sickle cell anaemia [12], aplastic anaemia [13], autoimmune disorders (eg, systemic lupus erythematoses [SLE], rheumatoid arthritis, Behcet's disease) [14], shock and septic syndromes [15], smoking [16], diving [17] and chronic inflammatory bowel diseases. Furthermore, chemotherapy and radiation increase the risk of AVN manifestation in cancer patients [18].

ARCO: Association Research Circulation Osseous; AVN: avascular osteonecrosis; BME: bone marrow oedema; DRG: dorsal root ganglion; HHS: Harris Hip Score; KSS: Knee Society Score; MRI: magnetic resonance imaging; PG: prostaglandin; SF: short form; STIR: short T1 inversion recovery; SLE: systemic lupus erythematoses; VAS: visual analogue scale.

It was shown by Ito and colleagues [19] that there is a correlation between pain and the extent of bone marrow oedema (BME) and that BME is the most significant risk factor for worsening pain. At the time of diagnosis, it is not clear if it is a distinct self-limiting transient condition (ie, BME syndrome, transient osteoporosis) [20-23], a form of reflex sympathetic dystrophy or an early stage of AVN [24]. In addition, subchondral BME is also present in other pathological conditions (eg, tumours, trauma, osteomyelitis) and is also frequently found in osteoarthritis.

Although there is consensus about the different vascular factors that contribute to BME and AVN, the pathogenesis and cause of pain remain unclear. However, the occurrence of associated AVN risk factors, distinct MRI findings, such as a subchondral area of low intensity of at least 4 mm in thickness and 12.5 mm in length, and a prolonged BME for more than 11 weeks correspond to the diagnosis AVN [25].

Advanced stages of AVN can be diagnosed by x-rays showing sclerotic and/or osteolytic areas. Magnetic resonance imaging (MRI) is very sensitive in identifying and characterising BME and AVN in the early stages [26].

The success of different treatment concepts is strongly dependent on the stage of the disease, as classified by the Association Circulation Osseous (ARCO) (Table 1) [27-30]. The treatment options are limited and the long-term prognosis

is poor, particularly in advanced bone necrosis. Thus, early diagnosis and rapid, effective treatment are essential. Conservative management consisting of symptomatic therapy has been recommended, especially in cases of BME. It is thought that prostaglandin I<sub>2</sub> (IPGI<sub>2</sub>) or synonoma prostacyclin and its analogues promote bone regeneration on a cellular or systemic level.

Preliminary promising results in the literature [31-37] and in our own experience [38,39] encouraged us to conduct a prospective study to investigate the curative potential and analgetic efficiency of the vasoactive prostacyclin analogue iloprost. The stable prostacyclin analogue iloprost is approved for treatment of critical ischaemia occurring secondarily to peripheral arteriosclerotic obliterative disease of diabetic angiopathy (intermittent claudication). Furthermore, iloprost is administered as an inhalative for patients with pulmonary arterial hypertension [40] and the application of iloprost in systemic sclerosis is currently under investigation in clinical trials [41]. Other rare indications for iloprost are severe bone pain caused by sickle cell crisis [36], Raynaud's phenomena [42] and SLE [42,43]. Moreover, it has been shown that iloprost improved preservation in organ storage in transplantation surgery for heart, liver, lungs and kidneys [44,45].

**Table 1**

**Classification of avascular osteonecrosis (AVN) as performed by the Association Research Circulation Osseous (ARCO). Diagnostic findings, localisation and extent of AVN are considered. AVN-associated pain usually occurs in late ARCO stages III and IV but can also be found in earlier stages. BME = bone marrow oedema; nps = no pathological signs [27-30]**

	ARCO stages				
	0	I	II	III	IV
<b>Diagnostic techniques and findings X-ray</b>	nps	nps	Sclerosis, osteolysis, focal osteoporosis	Crescent sign, flattening of the articular surface (subchondral fracture)	Collapse, joint space narrowing (osteoarthritis)
<b>CT</b>	nps	nps	Asterix sign, sclerosis	Subchondral fracture	Collapse, joint space narrowing (osteoarthritis)
<b>Bone scan</b>	nps	Cold spot	Cold in hot spot	Hot in hot spot	Hot spot
<b>MRI</b>	nps	BME	Osteonecrosis, reactive interface	Subchondral fracture	Collapse, joint space narrowing (osteoarthritis)
<b>Subclassification</b>	No	- medial - central - lateral			No
<b>Quantification</b>	No	<u>% area involvement:</u>  Minimal A: <15% Moderate B: 15 to 30% Extensive C: >30%	<u>Length of crescent:</u>  A: <15% B: 15 to 30% C: >30%	<u>% of surface collapse and dome depression</u>  (A, B, C)	No

## Materials and methods

### Patients

Between October 2002 and December 2005, 61 patients with painful BME or AVN (mean (SD) age = 45.9 (14.9) years; range = 11 to 76 years) were treated with iloprost. According to the study protocol, we carried out a prospective, MRI-controlled observational study on 50 patients (mean age = 45.2 (14.2) years; range = 24 to 76 years; sex ratio: 22 men to 28 women) with symptomatic AVN or painful BME. The average body weight was 73.5 (14.1) kg and the mean height was 172.0 (9.4) cm. All AVN were associated with an almost distinctive BME, which showed a high variability in extent and was not evaluated separately.

Patients aged between 18 and 80 years with painful BME and additional AVN risk factors or BME persisting for more than six months or AVN stage greater than ARCO I were included in the study. Patients were excluded if they had acute or chronic infections or hypertension with systolic values higher than 160 mmHg, or those who had ischaemic heart attacks or cerebral ischaemia/bleeding within the past six months or surgery within the past six months or bleeding disorders, or if the women were pregnant or breastfeeding. Based on MRI scans, x-rays and clinical examinations, patients with osteoarthritis, joint instabilities and axis deformities 10° more than the statistical normal were also excluded. The study protocol was approved by the local Ethics Committee (local ethical committee of the Heinrich-Heine-University, Düsseldorf, trial number: 2355) and included written informed consent according to the Declaration of Helsinki in its present version.

### Parameters

Iloprost (Ilomedin; Schering AG, Germany) was dissolved in 0.9% saline solution and applied intravenously over a period of six hours per day in a weight-related schedule for a total of five days (Table 2).

Based on medical history and clinical examination, the Harris Hip Score (HHS), the Knee Society Score (KSS) and assessment of pain level on a visual analogue scale (VAS) served for evaluation during a follow-up of up to six months. The VAS is classified from 0 (no pain) to 10 (severe pain). Moreover the short form (SF)-36 health survey was used to assess patients' health status. It is the short form of an instrument developed for the Medical Outcome Study and contains 36 items that can be aggregated to eight scales [46].

In addition to clinical parameters, plain radiographies in two standard planes (one when weight bearing) and MRI scans (T1 weighted, T2 weighted and short T1 inversion recovery (STIR) weighted) were performed for radiographic analysis by a blinded independent radiologist (DB) (parameters: ARCO stages, extent of BME: progression, persistence, regression). Table 2 shows the infusion scheme and table 3 gives an overview of the study design (Table 3).

Any side effects and adverse events were recorded. Uneventful effects during or after iloprost therapy were recorded and classified as severe (hypotension, arrhythmia, bleeding, thromboembolism, myocardial insufficiency, acute respiratory distress syndrome, pulmonary oedema, allergic reactions with systemic clinical signs, shock) and minor (flush, erythema, headaches, nausea) side effects.

### Statistical analysis

Student's *t*-test for independent statistical groups was used for statistical analysis:  $p < 0.01$  was highly statistically significant,  $p < 0.05$  was statistically significant and  $p > 0.05$  showed no significance. The average values, standard deviations and the range from minimum to maximum readings served as descriptive parameters at follow-up examinations. Connections between the different parameters were recorded and determined by linear regression analysis.

**Table 2**

**Detailed iloprost infusion scheme. The body weight-dependent dose was increased from day one to day five. At day five and four, the dose was adjusted according to adverse effects. The infusion time was six hours per day**

	First day (mL/hour)	Second day (mL/hour)	Third to fifth day (mL/hour)
Body weight (kg)	(0.5 ng/kg/minute)	(0.75 ng/kg/minute)	(1.0 ng/kg/minute)
60	2.2	3.4	4.5
70	2.6	4.0	5.3
80	3.0	4.5	6.0
90	3.4	5.1	6.8
100	3.8	5.7	7.5
110	4.1	6.2	8.3

**Table 3**

**Study design to evaluate the therapeutic potential of iloprost over a follow-up of six months. Clinical parameters and MRI evaluation of the patients before and three and six months after iloprost application. X: investigation; -: no investigation**

Follow-up	Before treatment (day 0)	Day one to five	Three months	Six months
Clinical parameters				
Visual analogue pain scale	X	X	X	X
Harris-Hip-Score	X	-	X	X
Knee-Society Score	X	-	X	X
SF-36	X	-	X	X
Radiological parameters				
X-rays in two planes	X	-	X	X
MRI scans	X	-	X	X

## Results

Overall, 117 bones (98 joints) in patients in this study were affected by BME or AVN before treatment. Figure 1 shows the regional distribution and ARCO stages of the 50 patients in this study. Considering medical history, we found different associated risk factors for BME and AVN: nicotine abuse (10 patients), steroid medication (25 patients), trauma (four patients), hyperlipoproteinaemia (three patients), activated protein C resistance (one patient) and chemotherapy (one patient). No risk factors were found in 26 patients (idiopathic

AVN and BME). We found different AVN stages on MRI and x-ray evaluations in two standard planes. Classified by ARCO, there were 82 ARCO I bones, 20 ARCO II bones, 13 ARCO III bones and two ARCO IV bones.

No severe adverse effects were observed in any patients during intravenous iloprost administration. In two patients, severe headaches occurred on infusion day four and led to early termination of iloprost therapy. We observed one thrombophlebitis at the injection site, which was treated with antiseptic

**Figure 1**

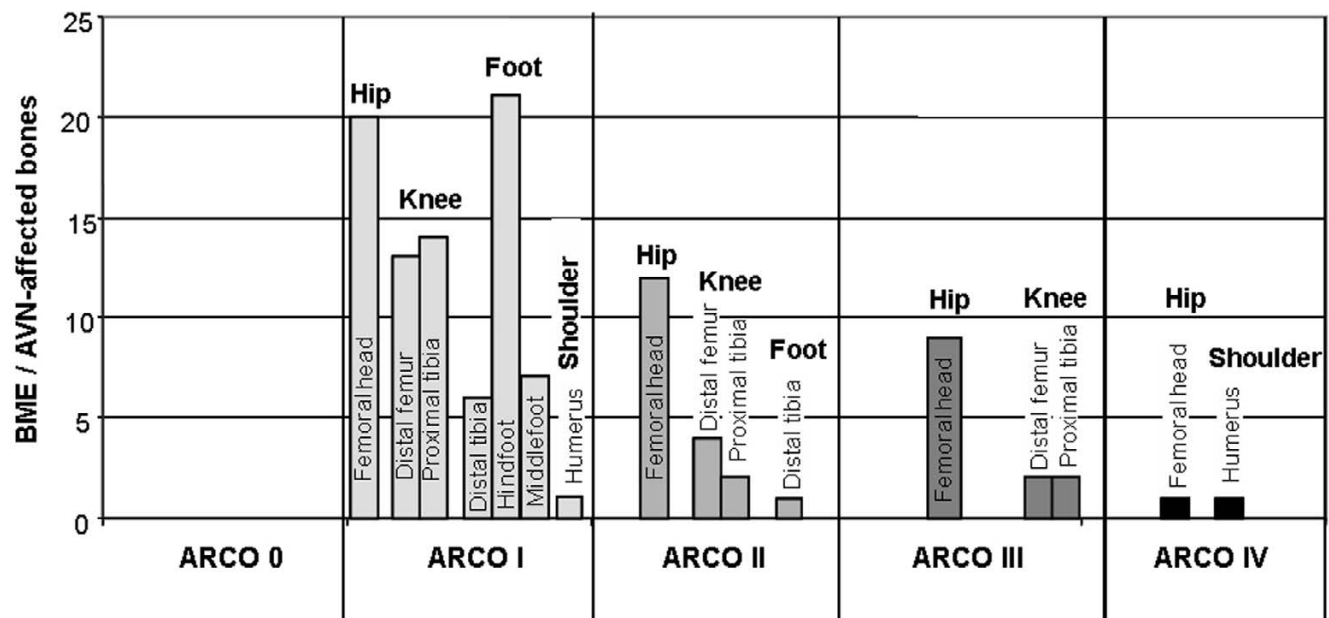

**Distribution of 117 bone marrow oedema (BME)/avascular osteonecrosis (AVN)-affected bones (98 joints) and Association Research Circulation Osseous (ARCO) stages according to roentgenological and MRI-based diagnosis.** Before treatment with iloprost the hip joint was affected in 43%, followed by foot joints in 28%, the knee joint in 26% and the shoulder in 3%. The initial ARCO distribution was as follows: No ARCO 0, 82 ARCO I, 20 ARCO II, 13 ARCO III and two ARCO IV.

patches and healed within four days. Flushes or erythemas occurred from day three in 90% of patients during infusion.

Iloprost showed a highly significant reduction in the level of pain evaluated by VAS during intravenous application within five days starting from 5.3 (sd = 2.0; range = 2 to 10) before treatment (day 0) to 2.5 (sd = 1.7; range = 0 to 6) on average at day five. There was still an improvement in pain three and six months after infusion corresponding to a pain level on the VAS (At three months = 2.0; sd = 2.1; range = 0 to 8; At six months = 1.6; sd = 1.8; range = 0 to 7) but the reduction in pain in this period was not statistically significant ( $p > 0.05$ ). Starting at day three, about 60% of all patients reported intermediate "gnawing and dull" sensations in the affected bones during iloprost application. These dysesthesias disappeared spontaneously within six hours when infusion was stopped. Figure 2 shows the outcome in pain over a six months of follow up.

There was a highly significant improvement in the mean HHS from 52.6 points (sd = 16.5 points; range = 23 to 84 points) before treatment to 73.6 points (sd = 17.9 points; range = 39 to 99 points) after three months and 79.9 points (sd = 21.9; range = 26 to 100 points) after six months. In the period between three and six months after iloprost infusion, the HHS improvement was not significant ( $p > 0.05$ ) as shown in figure

3. Furthermore, the KSS increased from 112.8 points (sd = 28.5 points; range = 60 to 169 points) to 154.7 points (sd = 26.2; range = 100 to 190 points) at three months and to 186.4 points (SD = 14.3; range = 158 to 200 points) at six months (figure 4).

Corresponding to a better functional outcome and a significantly lower pain level in BME and AVN patients, quality of life evaluated by SF-36 score showed significant improvement during and after iloprost infusion (figure 5). The average (sd) values for SF-36 were 353.2 (12.3) points before treatment, 483.7 (8.3) points three months after infusion and 560.5 (10.2) points six months after iloprost application. A highly significant improvement was seen in physical functioning, role physical, bodily pain, social functioning, role emotional and mental health before and after six months of iloprost infusion, and the general health and vitality scales showed a significant improvement. However, after three months we found no significant improvement in vitality and general health, and there was a reduction in mental health scores from month three to six with no significance.

The clinical findings during follow-up correspond to the MRI findings. After three and six months, MRI scans showed a significant decrease in the extent of BME. Overall, 65 of 117

**Figure 2**

### VAS (0-10)



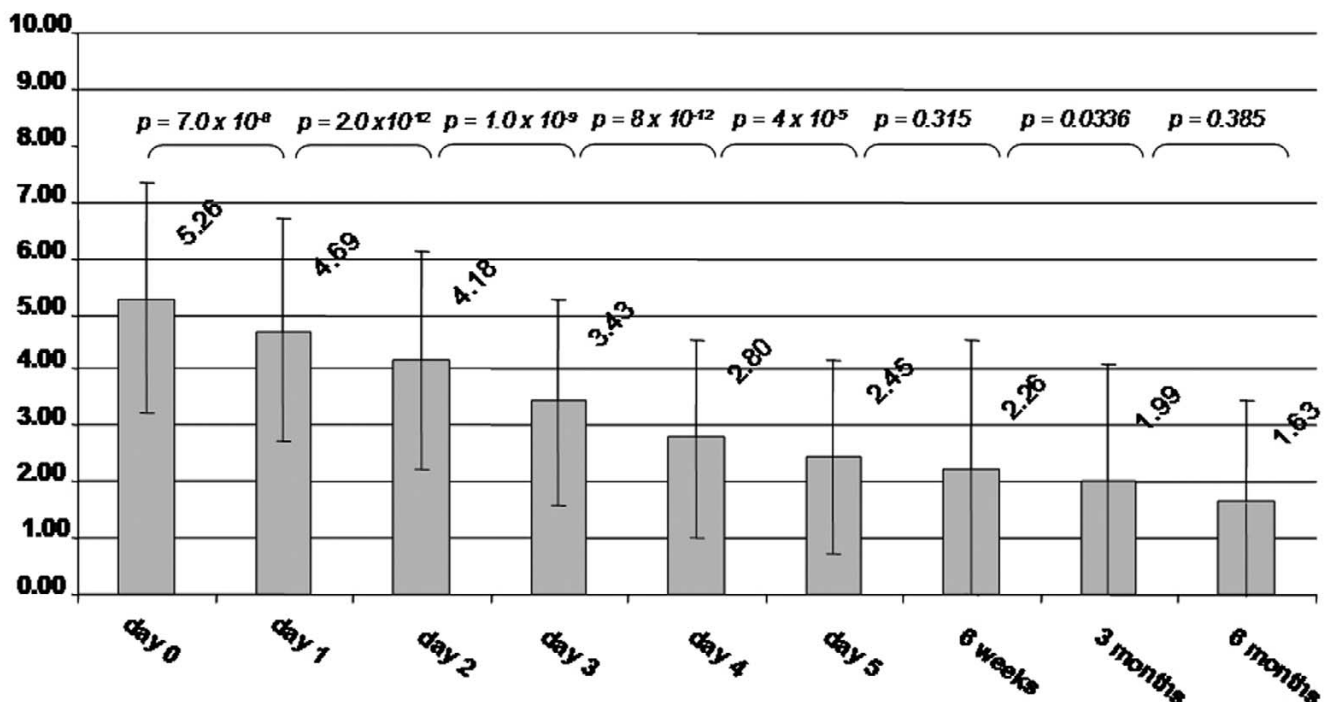

Follow-up of 50 patients in pain level measured by visual analogue scale (VAS) from 0 (no pain) to 10 (severe pain). The graph shows progressive improvement in pain for patients with bone marrow oedema/avascular osteonecrosis during and after iloprost application.

Figure 3



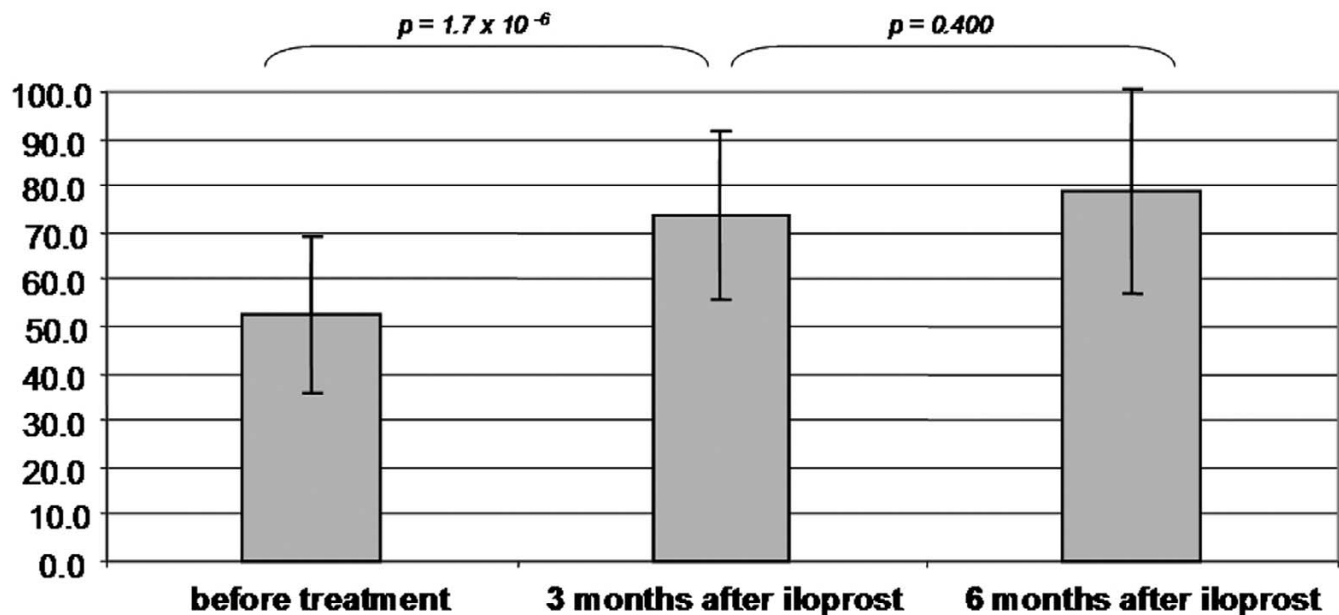

The graph shows the average values in Harris-Hip-Score of bone marrow oedema/avascular osteonecrosis patients before and at three and six months after treatment with iloprost.

affected bones were free of BME within six months of iloprost application. In contrast to a significant decrease in BME and early AVN stages, advanced AVN stages (ARCO III and IV) were not influenced by iloprost; however, in some patients with ARCO stages III and IV iloprost showed an analgetic effect. Figures 6a and 6b and table 4 show detailed data of

MRI follow up after iloprost application and figure 7 shows MRI findings of two typical patients with BME before and after iloprost infusion.

The regression analysis reflects the strong negative correlation between pain level reduction and functional outcome, life

Figure 4



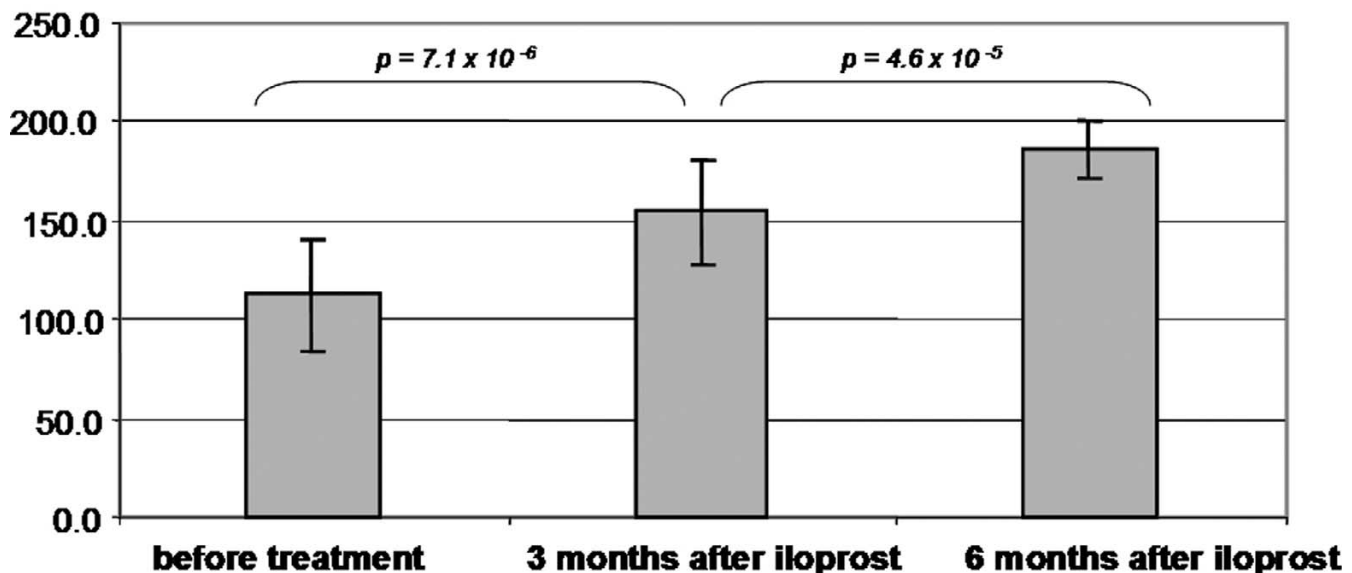

The graph shows the average values in Knee-Society-Score of bone marrow oedema/avascular osteonecrosis patients before and at three and six months after treatment with iloprost.

Figure 5



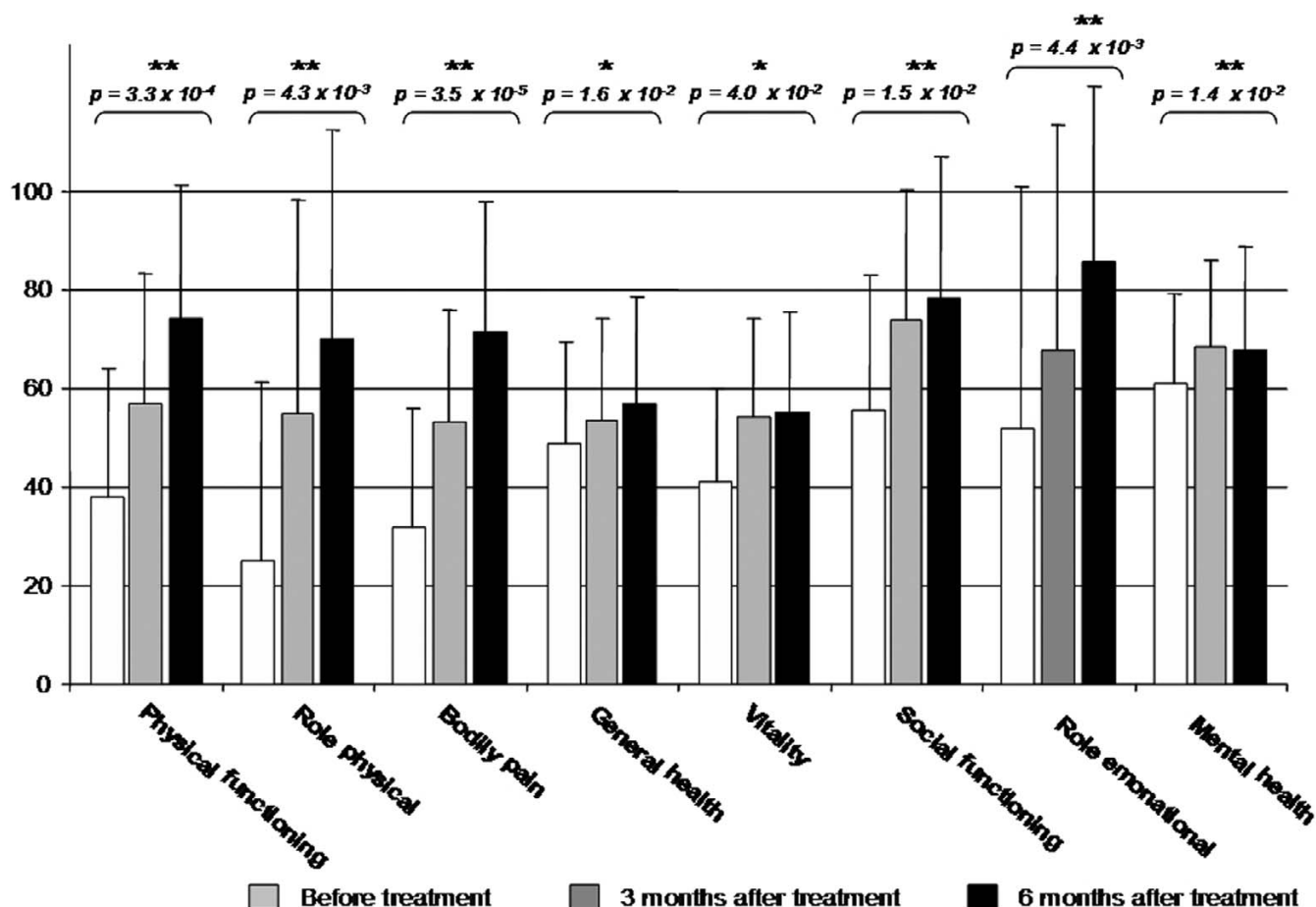

The SF-36 health survey showing improvement in all eight scales. There was a highly significant improvement in physical functioning, role physical, bodily pain, social functioning, role emotional and mental health after iloprost application in bone marrow oedema/avascular osteonecrosis patients. General health and vitality show a significant improvement at the six-month follow-up. \*: significant ( $p < 0.05$ ); \*\*: highly significant ( $p < 0.01$ ).

quality and reduction of BME in MRI scans. The correlation coefficient between pain and the HHS was -0.99, between pain and the KSS it was -0.96, and between pain and the SF-36 it was -0.91. There were no substantial iloprost-mediated effects on joint cartilage in standard MRI sequences.

## Discussion

During intravenous treatment with the prostacyclin analogue iloprost, a highly significant reduction of pain in patients with BME and/or AVN could be demonstrated. Moreover, iloprost showed a non-significant but progressive reduction of pain through to the last follow-up examination. As shown in the results, the anti-oedema effects of iloprost were dependent on the ARCO stage of the AVN. Patients in early ARCO stages I and II especially benefited from iloprost application with respect to pain relief, functional outcome and BME reduction. Although iloprost has a short half-life *in vivo* of about 25 minutes, the clinical and MRI findings were not only short-term

effects but lasted until the final follow up at six months after application. The high number of patients with multifocal AVN (50 patients, 117 bones) in our study is partly due to the fact that 20% of individuals underwent kidney transplantation. All of these patients developed a multifocal painful BME ('post-transplant distal limb syndrome') [47].

Our results correspond to the data from other investigators. Disch and colleagues [35] reported on 16 patients with BME and 17 patients with AVN of the proximal femur who were treated with iloprost. They demonstrated a significant improvement in functional outcome measured by HHS ( $p < 0.001$ ), a reduction in extent of BME and pain relief over 12 weeks. In another study, Aigner and colleagues [32] investigated the effects of intravenously applied iloprost on 38 hips with BME in the femoral head and compared these results with core decompression. The iloprost group achieved better results after a mean follow-up of 11 months. After iloprost application,



Figure 6



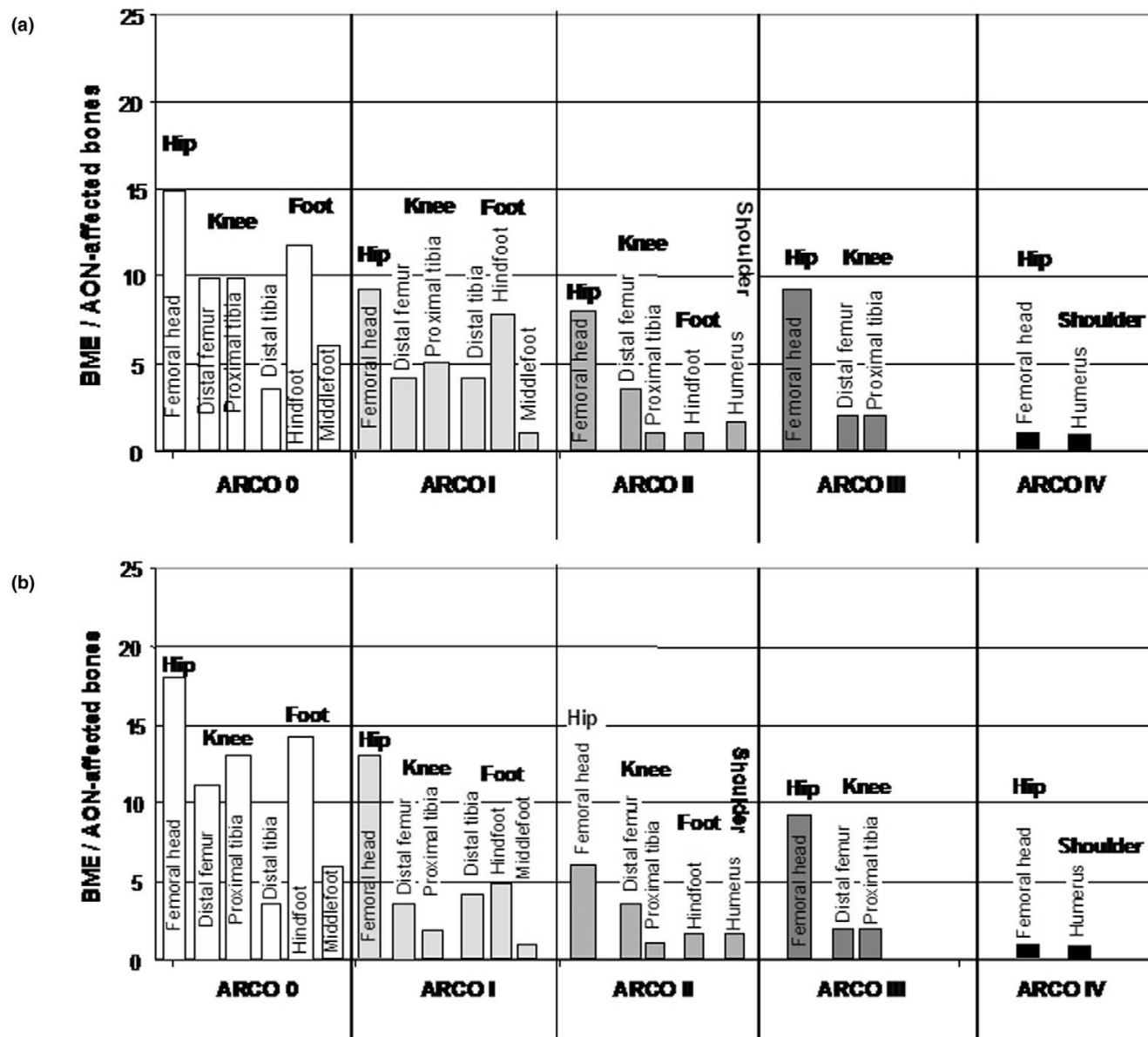

The graph shows the different osteonecrosis stages according to Association Research Circulation Osseous (ARCO) classification during follow-up. (a) ARCO stages three months after iloprost application. The distribution was as follows: 56 ARCO 0, 31 ARCO I, 15 ARCO II, 13 ARCO III and two ARCO IV. (b) ARCO stages six months after iloprost application. The distribution was as follows: 65 ARCO 0, 23 ARCO I, 14 ARCO II, 13 ARCO III and two ARCO IV.

pain at rest was no longer present within a mean of eight days and pain during exercise took four weeks to normalise. Meizer and colleagues [37] reviewed 104 patients with painful BME after intravenous iloprost therapy over four months in an MRI-controlled study. At follow-up, pain reduction was detected in 64% of all patients and 65% of the subjects had a significant reduction in BME size or complete normalisation. Also other recent study supported the effectiveness of prostaglandin (PG)  $I_2$  analogue iloprost in BME and/or AVN [39,48,49].

As an alternative treatment concept, some authors report good results after core decompression, based on the theory that AVN-associated pain is due to elevated intramedullary pressure [16,50,51]. Although core decompression can lead to rapid and complete relief from symptoms and resolution of the changes seen on MRI, some authors underline the perioperative risks including fractures, damage to cartilage, persisting haematomas and local infections. In addition, six weeks of partial or no-weight-bearing and physiotherapy are usually required after core decompression. Based on histological

**Figure 7**

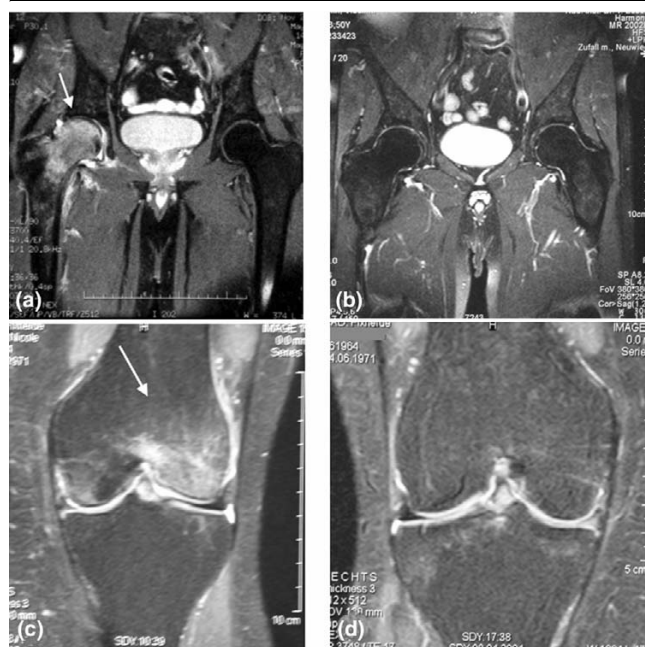

**MRI scans (T2-weighted) of two different patients with bone marrow oedema (BME) (a, c) before and (b, d) six months after iloprost application.** (a, b) The BME of a 50-year-old man with chronic alcohol abuse resolved completely after iloprost infusion. (c, d) A 32-year-old woman with painful BME of the medial condylus during immunosuppressive therapy after kidney transplantation was treated with iloprost and healed within six months.

studies, there is a high failure rate to achieve the correct position of the drill channels after femoral head core decompression [20,23,52]. It is not possible to control and define the destination of the drill wires in early stages of AVN and BME using fluoroscopy, so the risk of dislocation is especially high in these stages. Considering the data from Wang and colleagues [53] extracorporeal shock-wave therapy may be another therapeutic option in the treatment of AVN-associated pain, but it can also induce AVN as reported by Durst and colleagues [54]. In particular, the high energy extracorporeal shock-wave application on bones is associated with pain caused by microtrauma or microfracture and haematoma and requires sufficient anaesthesia during treatment [55].

The pharmacokinetic effects of iloprost that lead to better perfusion in tissue with a critical blood supply are multiple. It induces vasodilation and has an impact on rheological properties of the terminal vascular bed [56]. Moreover, it reduces capillary permeability, inhibits platelet aggregation and diminishes the concentration of free oxygen radicals and leukotrienes [57-60]. However, the pharmacological effects that are responsible for the relief of pain and a decrease in BME are not yet known and remain controversial. It is unclear if the pain relief and reduction in extent of BME during and after iloprost application are primarily based on a normalisation of intraos-

seous pressure or on interactions with local leukotrienes and cytokines.

From a molecular point of view, the G-protein-coupled prostanoïd IP receptor plays a crucial role in the prostacyclin-induced effects. Activation of IP receptors may result in pain sensation, inflammatory responses, inhibition of platelet aggregation and vasodilation in vascular tissue [61]. Furthermore, it has been shown that prostacyclin ( $\text{PGI}_2$ ) is an important mediator implicated in bone metabolism which acts via the kinase A-pathway as a potent inhibitor of bone resorption and mediates bone modelling [62]. Although the specific effects of  $\text{PGI}_2$  on its IP receptor are well documented, there are few data available in the literature about the distribution of IP receptors in human bone. Fortier and colleagues [62] detected IP receptors in fetal and adult osteoclasts and osteoblasts. In contrast to fetal osteocytes, adult osteocytes do not express the IP receptor. Moreover adult osteoblasts lose the IP receptor when these cells are trapped in the bone matrix. As demonstrated by Fortier and colleagues [62], IP receptors show a perinuclear distribution in osteoblasts, but are not frequently seen in multinuclear osteoclasts. Furthermore, there is no difference in the expression of IP receptors in pagetic, osteoporotic and normal bone. Aubert and colleagues [63] demonstrated that IP receptors play a crucial role in preadiposing cell stimulation and differentiation. Figures 8 and 9 give a schematic overview of some  $\text{PGI}_2$ -mediated effects.

The IP receptor plays an important role in rat dorsal root ganglion (DRG) neuron sensitisation, which is measured by the release of the neurotransmitter substance P. Nakae and colleagues [64] showed that the IP antagonist 2-[4-(1H-indol-4-yl)oxymethyl]-benzyloxycarbonylamino]-3-phenyl-propionic acid (compound A) inhibits the accumulation of the second messenger cAMP in the rat osteosarcoma cell line and primary cultured rat DRG neurons without affecting other eicosanoid receptors and leads to an iloprost-induced reduction in the release of substance P.

The interpretation of an osteoblast-protective effect caused by the prostacyclin analogue iloprost and its clinical relevance for pain relief in AVN is critical because the molecular pathways are complex. Other agents, such as the stable analogue carbacyclin ( $\text{cPGI}_2$ ), BMY 45778 and cicaprost, are also potent agents with IP-receptor binding properties and may influence pain [63,64].

The results of this study and our experience with more than 60 BME patients showed that pain associated with BME and AVN can sufficiently be reduced by iloprost application. Our findings confirm those of other investigators that iloprost has a curative potential in ARCO I and early II AVN stages in adults. Although children with early stages of AVN have been successfully treated with iloprost in a pilot study [65], it is unclear

**Table 4**

**Follow-up of 117 bones affected by bone marrow oedema/avascular osteonecrosis before and three and six months after intravenous iloprost application. There is a significant improvement in Association Research Circulation Osseous (ARCO) I and early ARCO II stages**

	ARCO 0	ARCO I	ARCO II	ARCO III	ARCO IV
<b>Femoral head (n = 42)</b>					
Before treatment	0	20	12	9	1
Three months	15	9	8	9	1
Six months	18	8	6	9	1
<b>Distal femur (n = 19)</b>					
Before treatment	0	13	4	2	0
Three months	10	4	3	2	0
Six months	11	3	3	2	0
<b>Proximal tibia (n = 18)</b>					
Before treatment	0	14	2	2	0
Three months	10	5	1	2	0
Six months	13	2	1	2	0
<b>Distal tibia (n = 7)</b>					
Before treatment	0	6	1	0	0
Three months	3	4	0	0	0
Six months	3	4	0	0	0
<b>Hindfoot (n = 21)</b>					
Before treatment	0	21	0	0	0
Three months	12	8	1	0	0
Six months	14	5	2	0	0
<b>Middlefoot (n = 7)</b>					
Before treatment	0	7	0	0	0
Three months	6	1	0	0	0
Six months	6	1	0	0	0
<b>Humerus (n = 3)</b>					
Before treatment	0	1	1	0	1
Three months	0	0	2	0	1
Six months	0	0	2	0	1

**Figure 8**

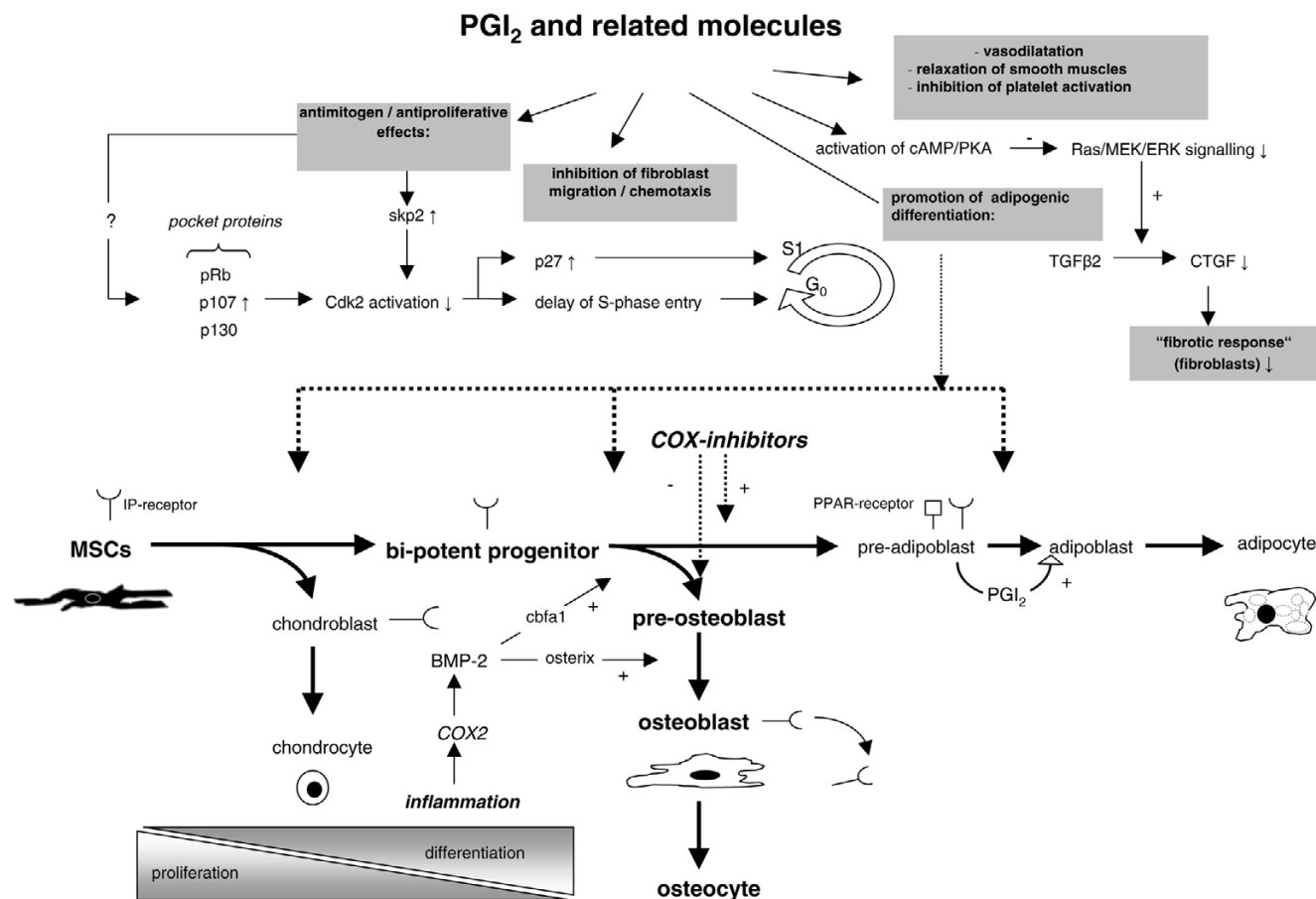

The figure gives an overview of prostacyclin (PGI<sub>2</sub>) and related molecules in mesenchymal cell proliferation and differentiation.

if this vasoactive drug would be appropriate in healing juvenile AVN (eg, Perthes' disease).

Cartilage damage classically occurs late in AVN in response to mechanical strain caused by fracture of the subchondral sequestrum. Therefore, the joint space in conventional x-rays remains normal for longer in AVN patients compared with those with osteoarthritis. To prevent progression of AVN that may result in an early total joint replacement, we recommend an early MRI diagnosis to detect BME or early-stage AVN in cases of joint pain of unknown origin. In MRI, BME appears as high-signal intensity on T2-weighted images, best seen if fat suppressed, and as low-signal intensity on T1-weighted images. In early studies, these findings were described as a diffuse or homogeneous pattern of AVN, but lesions are often uncharacteristic, particularly in an early stage [27,29]. An interface between areas of osseous resorption and healing is often present on MRI and is referred to as the double-line sign. The sign is created by a high-signal intensity line, representing hyperaemic tissue, immediately apposed to a low-signal intensity line, representing sclerotic bone. This characteristic MRI sign is seen in irreversible early-phase AVN, representing

stage II of the ARCO classification (Table 1). MRI has been found to be the most sensitive method of detecting the presence of early AVN [26,66,67].

However, there is controversy about whether BME represents a distinct self-limiting disease (also known as transient osteoporosis), transient marrow oedema or merely reflects a sub-type of AVN. The diagnosis of BME syndrome can only be made retrospectively, regardless of whether a progressive AVN or a BME syndrome will follow subsequently. Considering the similar clinical presentation of BME and AVN and the high variance in prognosis and therapeutic consequences between self-limiting BME syndrome and progressive AVN, we recommend applying iloprost with preference in BME patients with additional AVN risk factors or in persisting and painful BME.

We showed that osteonecrosis-associated pain can be treated sufficiently by the prostacyclin-analogue iloprost. Therapy in bone BME and AVN was only promising in early AVN stages (ARCO I and II). In addition to other drugs, iloprost may be an alternative substance that should be considered in the

Figure 9



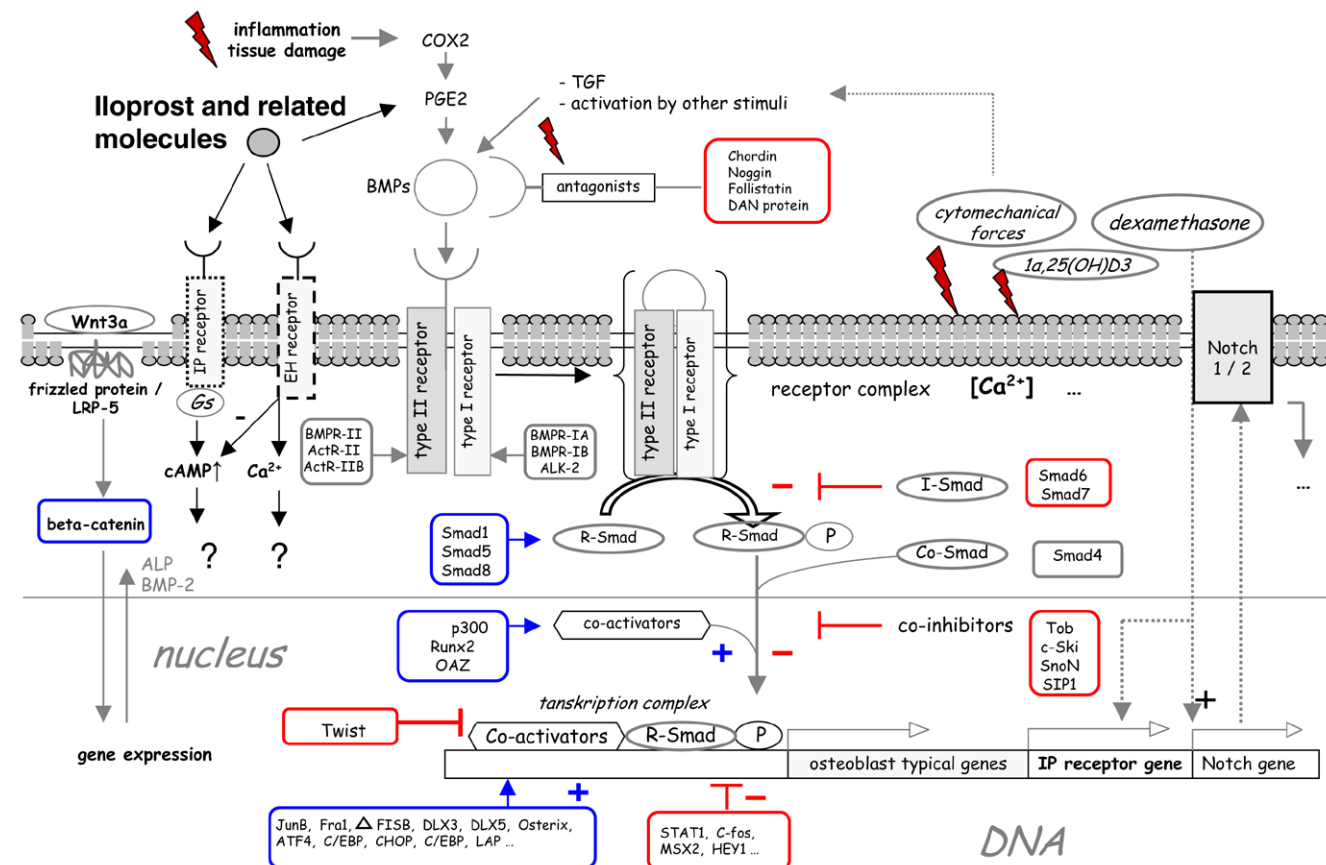

The scheme summarises different intracellular pathways during osteoblast differentiation which include promoting (blue) and inhibiting (red) factors and are mainly mediated by Smad proteins. Based on recent studies it can be assumed that not only the TGFβ/BMP, the Wnt/beta-catenin, the Notch pathway or direct gene activations by steroids but also prostaglandins are involved in osteoblast differentiation. Prostacyclin and its related molecules, such as iloprost, play a crucial role in various cellular mechanisms and control intracellular signals: the IP receptor mediates the actions of its ligand via Gs (or G<sub>q</sub>, G<sub>11</sub>, G<sub>i</sub>) protein activation leading to adenylate cyclase activation followed by an intracellular increase of cAMP. Moreover, the human IP receptor gene presents various bindings sites such as glucocorticoid response element (GRE) and it can be concluded that glucocorticoids also regulate its expression. In addition, the human EP receptors with its various subtypes such as EP<sub>1-4</sub> and their isoforms are also activated by iloprost. One major EP-related effect is the mobilisation of intracellular Ca<sup>2+</sup> but also a down-regulation of intracellular cAMP concentration as described for the EP<sub>4</sub> receptor. However, the complex intracellular effects that are triggered by iloprost and the importance in osteoblast differentiation are poorly understood to date.

treatment of BME and osteonecrosis-associated pain. Further controlled clinical studies are needed to show if iloprost has any effects on joint cartilage and to investigate if osteoarthritis-related BME is an indication for future application of PGI<sub>2</sub> and related molecules. Appropriate MRI sequences such as dGEMRIC, which not only allow evaluation of bone-related effects but may also help to detect molecular changes within the complex cartilage histo-architecture, should be used in further investigations.

## Conclusion

Iloprost improves the functional and radiological outcome in patients with BME. However, advanced AVN stages (≥ ARCO II) are irreversible and iloprost is not potent enough to heal the osteonecrotic areas. Although the individual risk for severe side effects during iloprost treatment is low when the dosage

is adapted to the body weight, contraindications should be considered carefully.

## Competing interests

The authors declare that they have no competing interests.

## Authors' contributions

MJ worked out the design of the study and carried out the clinical investigations of the probands. FPT and GRH drafted the manuscript and performed part of the clinical investigation. TST edited the manuscript. MM, CZ and RK participated in the coordination and clinical investigation of the patients. DB carried out the evaluation of the x-rays and MRI scans. All authors read and approved the final manuscript.

## References

- Mont MA, Jones LC, Einhorn TA, Hungerford DS, Reddi AH: **Osteonecrosis of the femoral head. Potential treatment with growth and differentiation factors.** *Clin Orthop Relat Res* 1998, **355**(Suppl):S314-335.
- Drescher W, Weigert KP, Bunger MH, Ingerslev J, Bunger C, Hansen ES: **Femoral head blood flow reduction and hypercoagulability under 24 h megadose steroid treatment in pigs.** *J Orthop Res* 2004, **22**:501-508.
- Heaf JG: **Bone disease after renal transplantation.** *Transplantation* 2003, **75**:315-325.
- Inoue S, Horii M, Asano T, Fujioka M, Ogura T, Shibatani M, Kim WC, Nakagawa M, Tanaka T, Hirota Y, Kubo T: **Risk factors for nontraumatic osteonecrosis of the femoral head after renal transplantation.** *J Orthop Sci* 2003, **8**:751-756.
- den Heijer M, Koster T, Blom HJ, Bos GM, Briet E, Reitsma PH, Vandenbroucke JP, Rosendaal FR: **Hyperhomocysteinemia as a risk factor for deep-vein thrombosis.** *N Engl J Med* 1996, **334**:759-762.
- Jones LC, Mont MA, Le TB, Petri M, Hungerford DS, Wang P, Glueck CJ: **Procoagulants and osteonecrosis.** *J Rheumatol* 2003, **30**:783-791.
- Miller KD, Masur H, Jones EC, Joe GO, Rick ME, Kelly GG, Mican JM, Liu S, Gerber LH, Blackwelder WC, Falloon J, Davey RT, Polis MA, Walker RE, Lane HC, Kovacs JA: **High prevalence of osteonecrosis of the femoral head in HIV-infected adults.** *Ann Intern Med* 2002, **137**:17-25.
- Scribner AN, Troia-Cancio PV, Cox BA, Marcantonio D, Hamid F, Keiser P, Levi M, Allen B, Murphy K, Jones RE, Skiest DJ: **Osteonecrosis in HIV: a case-control study.** *J Acquir Immune Defic Syndr* 2000, **25**:19-25.
- Wenstrup RJ, Roca-Espiau M, Weinreb NJ, Bembi B: **Skeletal aspects of Gaucher disease: a review.** *Br J Radiol* 2002, **75**(Suppl 1):A2-12.
- Miskew DB, Goldflies ML: **Atraumatic avascular necrosis of the talus associated with hyperuricemia.** *Clin Orthop Relat Res* 1980, **148**:156-159.
- Moskal JT, Topping RE, Franklin LL: **Hypercholesterolemia: an association with osteonecrosis of the femoral head.** *Am J Orthop* 1997, **26**:609-612.
- Hernigou P, Bachir D, Galacteros F: **The natural history of symptomatic osteonecrosis in adults with sickle-cell disease.** *J Bone Joint Surg Am* 2003, **85-A**:500-504.
- Park J, Jun J, Kim Y, Lee J, Kim C, Hahn S: **Osteonecrosis of the hip in patients with aplastic anemia.** *J Korean Med Sci* 2002, **17**:806-810.
- Jäger M, Thorey F, Wild A, Voede M, Krauspe R: **Osteonecrosis of Behcet's disease: diagnosis, therapy, and course.** *Z Rheumatol* 2003, **62**:390-394.
- Bolland MJ, Hood G, Bastin ST, King AR, Grey A: **Bilateral femoral head osteonecrosis after septic shock and multiorgan failure.** *J Bone Miner Res* 2004, **19**:517-520.
- Simank HG, Brocai DR, Strauch K, Lukoschek M: **Core decompression in osteonecrosis of the femoral head: risk-factor-dependent outcome evaluation using survivorship analysis.** *Int Orthop* 1999, **23**:154-159.
- Scotter E, Moody A: **Dysbaric osteonecrosis (caisson disease).** *Radiogr Today* 1988, **54**:41-43.
- Werner A, Jäger M, Schmitz H, Krauspe R: **Joint preserving surgery for osteonecrosis and osteochondral defects after chemotherapy in childhood.** *Klin Padiatr* 2003, **215**:332-337.
- Ito H, Matsuno T, Minami A: **Relationship between bone marrow edema and development of symptoms in patients with osteonecrosis of the femoral head.** *AJR Am J Roentgenol* 2006, **186**:1761-1770.
- Gallant GG, Fisher RL, Sziklas JJ: **Transient regional osteoporosis of the ankle and foot. A report of four cases and review of the literature.** *Orthop Rev* 1994, **23**:405-409.
- Hofmann S, Engel A, Neuhold A, Leder K, Kramer J, Plenk H Jr: **Bone-marrow oedema syndrome and transient osteoporosis of the hip. An MRI-controlled study of treatment by core decompression.** *J Bone Joint Surg Br* 1993, **75**:210-216.
- Kim YM, Oh HC, Kim HJ: **The pattern of bone marrow oedema on MRI in osteonecrosis of the femoral head.** *J Bone Joint Surg Br* 2000, **82**:837-841.
- Plenk H Jr, Hofmann S, Eschberger J, Gstettner M, Kramer J, Schneider W, Engel A: **Histomorphology and bone morphometry of the bone marrow edema syndrome of the hip.** *Clin Orthop Relat Res* 1997, **334**:73-84.
- Doury P: **Bone-marrow oedema, transient osteoporosis, and algodystrophy.** *J Bone Joint Surg Br* 1994, **76**:993-994.
- Vande Berg BC, Malghem JJ, Lecouvet FE, Jamart J, Maldague BE: **Idiopathic bone marrow edema lesions of the femoral head: predictive value of MR imaging findings.** *Radiology* 1999, **212**:527-535.
- Saini A, Saifuddin A: **MRI of osteonecrosis.** *Clin Radiol* 2004, **59**:1079-1093.
- Mitchell DG, Kressel HY, Arger PH, Dalinka M, Spritzer CE, Steinberg ME: **Avascular necrosis of the femoral head: morphologic assessment by MR imaging, with CT correlation.** *Radiology* 1986, **161**:739-742.
- Mitchell DG, Steinberg ME, Dalinka MK, Rao VM, Fallon M, Kressel HY: **Magnetic resonance imaging of the ischemic hip. Alterations within the osteonecrotic, viable, and reactive zones.** *Clin Orthop Relat Res* 1989, **244**:60-77.
- Mont MA, Hungerford DS: **Non-traumatic avascular necrosis of the femoral head.** *J Bone Joint Surg Am* 1995, **77**:459-474.
- Hofmann S, Kramer J, Plenk H: **Osteonecrosis of the hip in adults.** *Orthopade* 2005, **34**:171-183.
- Aigner N, Meizer R, Stolz G, Petje G, Krasny C, Landsiedl F, Steinboeck G: **Iloprost for the treatment of bone marrow edema in the hindfoot.** *Foot Ankle Clin* 2003, **8**:683-693.
- Aigner N, Petje G, Schneider W, Meizer R, Wilk M, Kotsaris S, Knahr K, Landsiedl F: **Bone marrow edema syndrome of the femoral head: treatment with the prostacyclin analogue iloprost vs. core decompression: an MRI-controlled study.** *Wien Klin Wochenschr* 2005, **117**:130-135.
- Aigner N, Petje G, Steinboeck G, Schneider W, Krasny C, Landsiedl F: **Treatment of bone-marrow oedema of the talus with the prostacyclin analogue iloprost. An MRI-controlled investigation of a new method.** *J Bone Joint Surg Br* 2001, **83**:855-858.
- Aigner N, Petje G, Steinboeck G, Schneider W, Krasny C, Landsiedl F: **Bone marrow edema of the forefoot after chevron osteotomy - a rare cause of metatarsalgia: a case report.** *Foot Ankle Int* 2002, **23**:447-451.
- Disch AC, Matziolis G, Perka C: **The management of necrosis-associated and idiopathic bone-marrow oedema of the proximal femur by intravenous iloprost.** *J Bone Joint Surg Br* 2005, **87**:560-564.
- Disch AC, Matziolis G, Reinke P, Perka C: **Intravenous iloprost treatment for severe bone pain caused by sickle cell crisis.** *Thromb Haemost* 2004, **91**:1047-1049.
- Meizer R, Radda C, Stolz G, Kotsaris S, Petje G, Krasny C, Wilk M, Mayerhofer M, Landsiedl F, Aigner N: **MRI-controlled analysis of 104 patients with painful bone marrow edema in different joint localizations treated with the prostacyclin analogue iloprost.** *Wien Klin Wochenschr* 2005, **117**:278-286.
- Jäger M, Werner A, Lentrodt S, Mödder U, Krauspe R: **Pain management in non-juvenile, aseptic osteonecrosis.** *Schmerz* 2004, **18**:481-491.
- Tillmann FP, Jäger M, Blondin D, Schooldermann D, Voiculescu A, Sucker C, Grabensee B, Krauspe R, Hetzel GR: **Intravenous iloprost: a new therapeutic option for patients with post-transplant distal limb syndrome (PTDLS).** *Am J Transplant* 2007, **7**:667-671.
- Hsu HH, Rubin LJ: **Iloprost inhalation solution for the treatment of pulmonary arterial hypertension.** *Expert Opin Pharmacother* 2005, **6**:1921-1930.
- Foti C, Cassano N, Conserva A, Coviello C, De Meo M, Vena GA: **Diffuse cutaneous systemic sclerosis treated with intravenous iloprost.** *Clin Exp Dermatol* 2004, **29**:321-323.
- Marasini B, Massarotti M, Bottasso B, Coppola R, Papa ND, Maglione W, Comina DP, Maioli C: **Comparison between iloprost and alprostadil in the treatment of Raynaud's phenomenon.** *Scand J Rheumatol* 2004, **33**:253-256.
- Mathieu A, Sanna G, Mameli A, Pinna C, Vacca A, Cauli A, Passiu G, Piga M: **Sustained normalization of cerebral blood-flow after iloprost therapy in a patient with neuropsychiatric systemic lupus erythematosus.** *Lupus* 2002, **11**:52-56.
- Changani KK, Fuller BJ, Bell JD, Taylor-Robinson SD, Moore DP, Davidson BR: **Improved preservation solutions for organ stor-**

- age: a dynamic study of hepatic metabolism. *Transplantation* 1999, **68**:345-355.
45. Gohrbandt B, Sommer SP, Fischer S, Hohfeld JM, Warnecke G, Haverich A, Strueber M: **Iloprost to improve surfactant function in porcine pulmonary grafts stored for twenty-four hours in low-potassium dextran solution.** *J Thorac Cardiovasc Surg* 2005, **129**:80-86.
46. Ware JE Jr, Gandek B: **Overview of the SF-36 Health Survey and the International Quality of Life Assessment (IQOLA) Project.** *J Clin Epidemiol* 1998, **51**:903-912.
47. Hetzel GR, Malms J, May P, Heering P, Voiculescu A, Modder U, Grabensee B: **Post-transplant distal-limb bone-marrow oedema: MR imaging and therapeutic considerations.** *Nephrol Dial Transplant* 2000, **15**:1859-1864.
48. Mayerhoefer ME, Kramer J, Breitenseher MJ, Norden C, Vakil-Adli A, Hofmann S, Meizer R, Siedentop H, Landsiedl F, Aigner N: **Short-term outcome of painful bone marrow oedema of the knee following oral treatment with iloprost or tramadol: results of an exploratory phase II study of 41 patients.** *Rheumatology (Oxford)* 2007, **46**:1460-1465.
49. Mont MA, Jones LC, Seyler TM, Marulanda GA, Saleh KJ, Delanois RE: **New treatment approaches for osteonecrosis of the femoral head: an overview.** *Instr Course Lect* 2007, **56**:197-212.
50. Belmar CJ, Steinberg ME, Hartman-Sloan KM: **Does pain predict outcome in hips with osteonecrosis?** *Clin Orthop Relat Res* 2004, **425**:158-162.
51. Radke S, Rader C, Kenn W, Kirschner S, Walther M, Eulert J: **Transient marrow edema syndrome of the hip: results after core decompression. A prospective MRI-controlled study in 22 patients.** *Arch Orthop Trauma Surg* 2003, **123**:223-227.
52. Plenk H Jr, Hofmann S, Breitenseher M, Urban M: **Pathomorphological aspects and repair mechanisms of femur head necrosis.** *Orthopade* 2000, **29**:389-402.
53. Wang CJ, Wang FS, Huang CC, Yang KD, Weng LH, Huang HY: **Treatment for osteonecrosis of the femoral head: comparison of extracorporeal shock waves with core decompression and bone-grafting.** *J Bone Joint Surg Am* 2005, **87**:2380-2387.
54. Durst HB, Blatter G, Kuster MS: **Osteonecrosis of the humeral head after extracorporeal shock-wave lithotripsy.** *J Bone Joint Surg Br* 2002, **84**:744-746.
55. Rodola F, Conti C, Abballe C, Chierichini A, Ciano F, Forte E, Iacobucci T, Sorrentino L, Vagnoni S, Vergari A, D'Avolio S: **Anaesthesia for shock wave therapy in musculoskeletal disorders: a preliminary report.** *Eur Rev Med Pharmacol Sci* 2002, **6**:133-138.
56. Grant SM, Goa KL: **Iloprost. A review of its pharmacodynamic and pharmacokinetic properties, and therapeutic potential in peripheral vascular disease, myocardial ischaemia and extracorporeal circulation procedures.** *Drugs* 1992, **43**:889-924.
57. Aktan AO, Buyukgebiz O, Yegen C, Yalcin SH, Haklar G, Yalin R, Ercan S: **Does PGE2 act as a mediator for endothelin release?** *Prostaglandins Leukot Essent Fatty Acids* 1994, **50**:37-41.
58. Buyukgebiz O, Aktan AO, Yegen C, Yalcin AS, Haklar G, Yalin R, Ercan ZS: **Captopril increases endothelin serum concentrations and preserves intestinal mucosa after mesenteric ischemia-reperfusion injury.** *Res Exp Med (Berl)* 1994, **194**:339-348.
59. Erlansson M, Bergqvist D, Persson NH, Svensjo E: **Modification of postischemic increase of leukocyte adhesion and vascular permeability in the hamster by Iloprost.** *Prostaglandins* 1991, **41**:157-168.
60. Erlansson M, Svensjo E, Bergqvist D: **Leukotriene B4-induced permeability increase in postcapillary venules and its inhibition by three different antiinflammatory drugs.** *Inflammation* 1989, **13**:693-705.
61. Giguere V, Gallant MA, de Brum-Fernandes AJ, Parent JL: **Role of extracellular cysteine residues in dimerization/oligomerization of the human prostacyclin receptor.** *Eur J Pharmacol* 2004, **494**:11-22.
62. Fortier I, Patry C, Lora M, Samadfan R, de Brum-Fernandes AJ: **Immunohistochemical localization of the prostacyclin receptor (IP) human bone.** *Prostaglandins Leukot Essent Fatty Acids* 2001, **65**:79-83.
63. Aubert J, Saint-Marc P, Belmonte N, Dani C, Negrel R, Ailhaud G: **Prostacyclin IP receptor up-regulates the early expression of C/EBPbeta and C/EBPdelta in preadipose cells.** *Mol Cell Endocrinol* 2000, **160**:149-156.
64. Nakae K, Saito K, Iino T, Yamamoto N, Wakabayashi M, Yoshikawa S, Matsushima S, Miyashita H, Sugimoto H, Kiba A, Gupta J: **A prostacyclin receptor antagonist inhibits the sensitized release of substance P from rat sensory neurons.** *J Pharmacol Exp Ther* 2005, **315**:1136-1142.
65. Petje G, Radler C, Aigner N, Manner H, Kriegs-Au G, Grill F: **Pharmacological management of aseptic osteonecrosis in children.** *Expert Opin Pharmacother* 2004, **5**:1455-1462.
66. Plenk H Jr, Gstettner M, Grossschmidt K, Breitenseher M, Urban M, Hofmann S: **Magnetic resonance imaging and histology of repair in femoral head osteonecrosis.** *Clin Orthop Relat Res* 2001, **386**:42-53.
67. Steinberg ME, Hayken GD, Steinberg DR: **A quantitative system for staging avascular necrosis.** *J Bone Joint Surg Br* 1995, **77**:34-41.