



# A Case of Carotid Aneurysm in Familial Retinal Arterial Tortuosity

## Citation

Seo, Je Hyun, Ivana Kim, and Hyeong Gon Yu. 2009. A case of carotid aneurysm in familial retinal arterial tortuosity. Korean Journal of Ophthalmology : KJO 23(1): 57-58.

## Published Version

doi://10.3341/kjo.2009.23.1.57

## Permanent link

<http://nrs.harvard.edu/urn-3:HUL.InstRepos:4882978>

## Terms of Use

This article was downloaded from Harvard University's DASH repository, and is made available under the terms and conditions applicable to Other Posted Material, as set forth at <http://nrs.harvard.edu/urn-3:HUL.InstRepos:dash.current.terms-of-use#LAA>

## Share Your Story

The Harvard community has made this article openly available.  
Please share how this access benefits you. [Submit a story](#).

[Accessibility](#)

# A Case of Carotid Aneurysm in Familial Retinal Arterial Tortuosity

Je Hyun Seo, MD<sup>1</sup>, Ivana Kim, MD<sup>2</sup>, Hyeong Gon Yu, MD<sup>1</sup>

<sup>1</sup>Department of Ophthalmology, College of Medicine, and Medical Research Center, Seoul National University, Seoul, Korea

<sup>2</sup>Department of Ophthalmology, Massachusetts Eye and Ear Infirmary, Harvard Medical School, Boston, Massachusetts, USA

A 44-year-old woman who showed recurrent vitreous hemorrhages with vascular tortuosity received CT angiography which revealed an internal carotid artery aneurysm. A case of internal carotid aneurysm was associated with a pattern of retinal arteriolar tortuosity pathognomic for familial retinal arterial tortuosity (fRAT), suggesting possible involvement of the cerebral circulation. We present a case of internal carotid aneurysm associated with a pattern of retinal arteriolar tortuosity pathognomic for fRAT.

*Korean J Ophthalmol* 2009;23:57-58 © 2009 by the Korean Ophthalmological Society.

**Key Words:** Familial retinal arterial tortuosity (fRAT), Internal carotid artery aneurysm

Familial retinal arterial tortuosity (fRAT) is characterized by marked tortuosity of the second- and third-order retinal arterioles with normal first-order arterioles and normal venules. In most cases, systemic involvement of non-ocular vascular beds has not been demonstrated.<sup>1</sup> However, in a few cases, other associated vascular anomalies have been reported, including malformations in the Kieselbach nasal septum, spinal cord vascular mass,<sup>2</sup> and telangiectasis of bulbar conjunctiva.<sup>3</sup> We present here a case of fRAT associated with an internal carotid artery aneurysm. To our knowledge, the present paper is the first such report.

## Case report

A 44-year-old woman presented with blurred vision in the left eye for 1 week. Best-corrected visual acuity was 20/20 in the right eye and 20/25 in the left eye. Ophthalmologic examination revealed marked tortuosity of the second- and third-order retinal arterioles in both eyes as well as retinal and preretinal hemorrhages near the fovea of the left eye (Fig. 1A, B). She had normal blood pressure, and normal blood glucose. She denied other past medical history and medications. In the course of observation, the preretinal hemorrhage spontaneously resolved without complication. Six months later, she returned with decreased visual acuity in the right eye. Best-corrected visual acuity was 20/50 in the right eye and 20/20 in the left eye. Fundus examination showed new retinal hemorrhages in the right macula (Fig. 1C, D). Since

she complained of headache, computed tomography (CT) was performed, with and without contrast, in order to evaluate for intracranial hemorrhage or cerebrovascular disease. A left internal carotid aneurysm was detected on CT angiography (Fig. 2A). Coiling of the aneurysm was performed by transfemoral cerebral angiography (TFCA) (Fig. 2B-D). No other intracranial vascular lesion was found. After 1 month, the retinal hemorrhages resolved, and visual acuity returned to 20/20 in both eyes.

## Discussion

Patients with fRAT suffer variable degrees of transient vision loss owing to retinal hemorrhages after minor stress or trauma.<sup>2</sup> The prognosis is usually excellent. Although fRAT is generally considered to be an isolated retinal finding, a few cases with associated systemic vascular anomalies have been reported.<sup>2</sup> More recently, a study of nailfold capillaroscopy in patients with fRAT revealed significant tortuosity of the capillaries in all fingers of the patients examined.<sup>4</sup> Such evidence suggests that the vascular malformation may not be limited to the retina. We present a case of internal carotid aneurysm associated with a pattern of retinal arteriolar tortuosity pathognomic for fRAT, suggesting possible involvement of the cerebral circulation. Although cerebral arteriolar tortuosity was not demonstrated on TFCA or CT angiography, the resolution of these techniques is not sufficiently high to detect second- or third-order arterioles.

Occurrence of a carotid aneurysm was rare and incidence of the carotid aneurysm was reported from 0.1% to 4% of all peripheral arterial aneurysm.<sup>5</sup> Also, fRAT is a rare disorder, and only approximately 100 cases have been published literature.<sup>3</sup> Furthermore, the presented case patient did not have such etiology of aneurysm as atherosclerosis, hyper-

Received: January 22, 2008 Accepted: January 5, 2009

Reprint requests to Hyeong Gon Yu, MD, PhD. Department of Ophthalmology, Seoul National University College of Medicine, 28, Yeongeondong, Jongno-gu, Seoul 110-744, Korea. Tel: 82-2-2072-2438, Fax: 82-2-741-3187, E-mail: hgonyu@snu.ac.kr



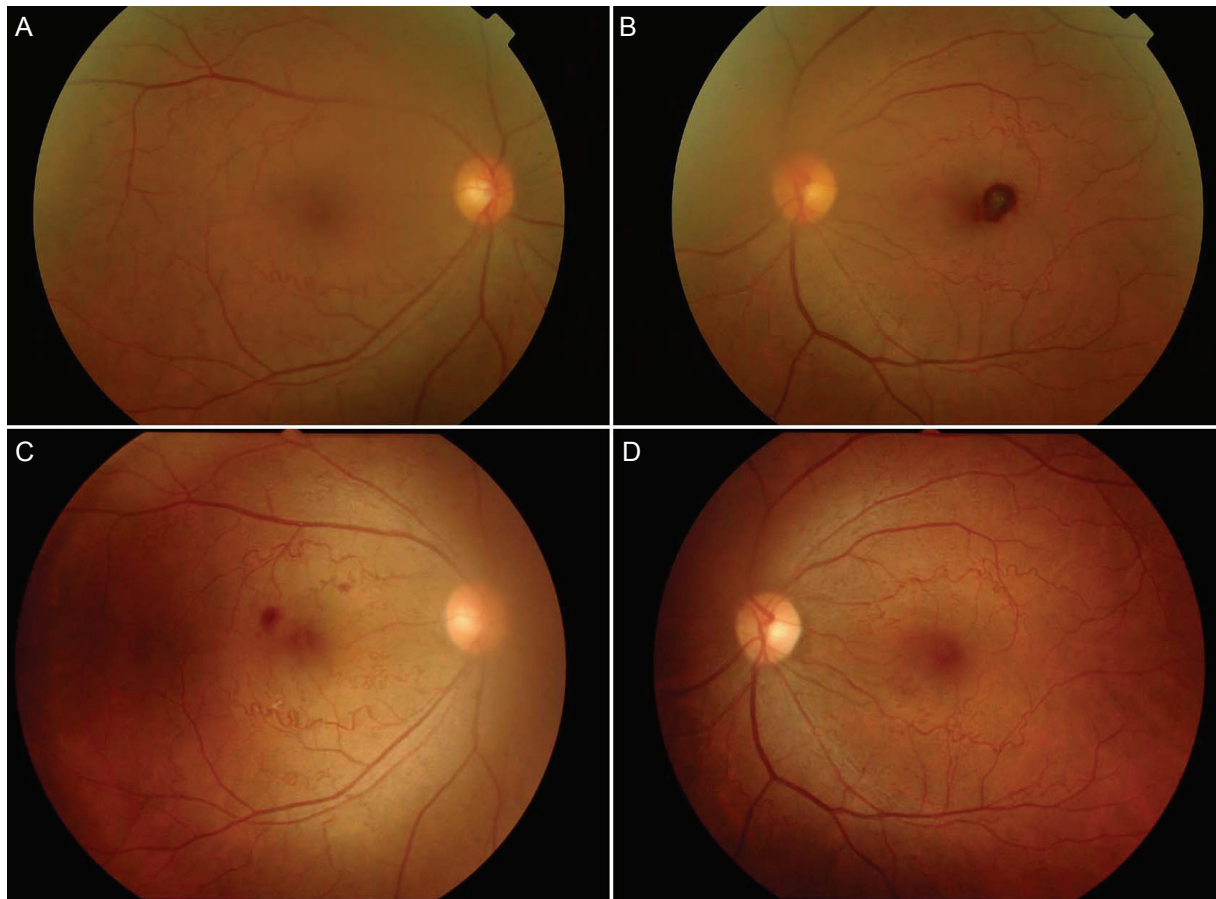

**Fig. 1.** Fundus photography of subject with familial retinal arteriolar tortuosity. (A) Right eye. (B) Left eye. On the patient's first visit to the clinic with decreased visual acuity in the left eye, fundus examination showed marked tortuosity of the second- and third-order retinal arteries in both eyes as well as multiple preretinal hemorrhages in the left eye. (C) Right eye. (D) Left eye. Six months later, the patient noted decreased visual acuity in the right eye and fundus examination showed marked tortuosity of the second- and third-order retinal arteries in both eyes as well as multiple and preretinal hemorrhages in the right eye.



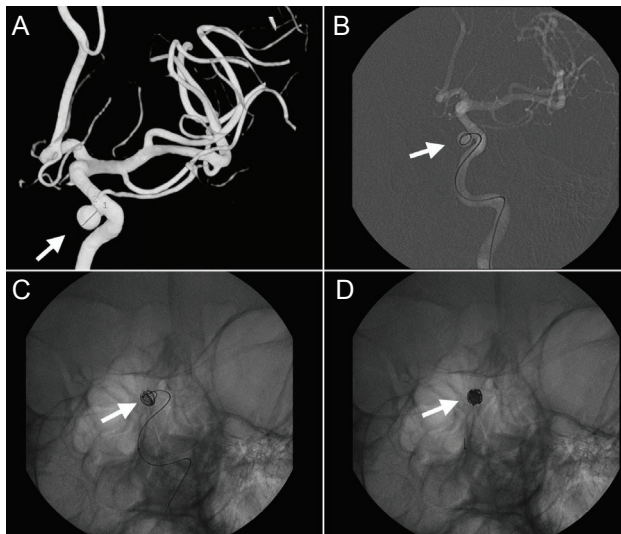

**Fig. 2.** Internal carotid artery aneurysm of patient with familial retinal arteriolar tortuosity. (A) A left internal carotid aneurysm was detected on CT angiography (white arrow). (B, C and D) The coiling of the aneurysm was performed through transfemoral cerebral angiography (white arrow).

tension, trauma, infection, and arteritis.<sup>5</sup> These findings could suggest possible association of aneurysm and fRAT. Also the aneurysm might be a coincidental finding in a fRAT patient, especially since aneurysms are not usually seen in the retina with this condition and the ICA is a large arteriole and not 2<sup>nd</sup> or 3<sup>rd</sup> order branch.

## References

1. Sears J, Gilman J, Sternberg P. Inherited retinal arteriolar tortuosity with retinal hemorrhage. *Arch Ophthalmol* 1998;116:1185-8.
2. Bartlett WJ, Price J. Familial retinal arteriolar tortuosity with retinal hemorrhage. *Am J Ophthalmol* 1983;95:556-8.
3. Sutter FK and Helbig H. Familial retinal arteriolar tortuosity: A Review. *Surv Ophthalmol* 2003;48:245-55.
4. Gekeler F, Shinoda K, Junger M, et al. Familial retinal arterial tortuosity associated with tortuosity in nail bed capillaries. *Arch Ophthalmol* 2006;124:1492-4.
5. Longo GM, Kibbe MR. Aneurysms of the carotid artery. *Semin Vasc Surg* 2005;18:178-83.