



Assessment of Intraatrial Lateral Tunnel Anatomy and Venous Blood Flow in Children with Hypoplastic Left Heart Syndrome in Fontan Circulation

Citation

Voges, Inga, Michael Jerosch-Herold, Jens Scheewe, Christopher Hart, Dominik D. Gabbert, Traudel Hansen, Hans-Heiner Kramer, and Carsten Rickers. 2012. Assessment of intraatrial lateral tunnel anatomy and venous blood flow in children with hypoplastic left heart syndrome in fontan circulation. Abstracts of the 15th Annual SCMR Scientific Sessions: 2012. Special Issue of Journal of Cardiovascular Magnetic Resonance 14(Suppl 1): P113.

Published Version

doi:10.1186/1532-429X-14-S1-P113

Permanent link

<http://nrs.harvard.edu/urn-3:HUL.InstRepos:8792616>

Terms of Use

This article was downloaded from Harvard University's DASH repository, and is made available under the terms and conditions applicable to Other Posted Material, as set forth at <http://nrs.harvard.edu/urn-3:HUL.InstRepos:dash.current.terms-of-use#LAA>

Share Your Story

The Harvard community has made this article openly available.
Please share how this access benefits you. [Submit a story](#).

[Accessibility](#)



POSTER PRESENTATION

Open Access

Assessment of intraatrial lateral tunnel anatomy and venous blood flow in children with hypoplastic left heart syndrome in Fontan circulation

Inga Voges^{1*}, Michael Jerosch-Herold², Jens Scheewe¹, Christopher Hart¹, Dominik Daniel Gabbert¹, Traudel Hansen¹, Hans-Heiner Kramer¹, Carsten Rickers¹

From 15th Annual SCMR Scientific Sessions
Orlando, FL, USA. 2-5 February 2012

Background

In patients (pts) with hypoplastic left heart syndrome (HLHS) post completion of the total cavopulmonary connection (TCPC) with an intraatrial lateral tunnel, deviations of the tunnel from an ideal tubular shape are common. However, little is known about frequency and potential adverse effects of such shape deviations. Therefore, we sought to analyze intraatrial lateral tunnel anatomy, dimensions and blood flow in children with HLHS with cardiac magnetic resonance imaging (CMR).

Methods

Sixty-one pts with HLHS (mean age, 6.4 ± 2.7 years, range, 3.2-14 years) underwent 3.0-T CMR (Achieva 3.0T, Philips Medical Systems) with gradient-echo cine sequences (FOV=280x224 mm, TR/TE=4.4/2.5 ms), 2D-phase-contrast cine imaging (FOV=270x270 mm, TR/TE=4.4/2.7 ms, VENC=100 cm/s) and flow-sensitive 3D-phase-contrast CMR (FOV=320 mm, TR/TE=3.3/2.2 ms, 12 slices, 25 phases). We analyzed tunnel anatomy, diameters, cross-sectional areas and volumes of the tunnel. Tunnel blood flow was measured at the level below the connection of the inferior vena cava with the pulmonary arteries.

Results

23 pts had a tubular-shaped tunnel (Figure 1). In 28 pts bulging and/or narrowing at different locations of the

tunnel was present (Figure 1) (2-4). In 10 pts a classification was not possible because of susceptibility artifacts from implanted devices. Cross-sectional areas, volume of the tunnel, the mean blood flow and the mean and maximal flow velocity were not significantly different between pts with a tubular tunnel and pts with shape deviations of the tunnel. In all pts we found a relation between the normalized tunnel volume and age ($r=0.44$; $p=0.002$), body surface area ($r=0.42$; $p=0.005$) and time after TCPC ($r=0.42$; $p=0.001$). The mean tunnel blood flow correlated with age ($r=0.75$; $p=0.001$) and body surface area ($r=0.83$; $p<1.0e-4$). Flow-sensitive 3D-phase-contrast CMR showed retrograde flow at the junction between the inferior vena cava and the intraatrial tunnel as well as a non-linear tunnel blood flow (e.g. reflux, vortices) below the fenestration.

Conclusions

1) The volume and the mean blood flow of the intraatrial lateral tunnel correlated with age and body surface area of HLHS pts in Fontan circulation, suggesting that the conduit capacity of the tunnel adjusts to body growth, unlike an extracardiac tube. 2) Flow-sensitive 3D phase-contrast CMR showed a non-linear blood flow in the lower part of the tunnel. Follow-up CMRs are needed to detect long term effects of irregular tunnel shapes on flow dynamics.

Funding

This study was supported by the Deutsche Gesellschaft für Pädiatrische Kardiologie (<http://www.kinderkardiologie.org>, Achenbachstr. 43, 40237 Düsseldorf, Germany).

¹Department of Congenital Heart Disease and Pediatric Cardiology, University Hospital of Schleswig-Holstein, Kiel, Germany
Full list of author information is available at the end of the article

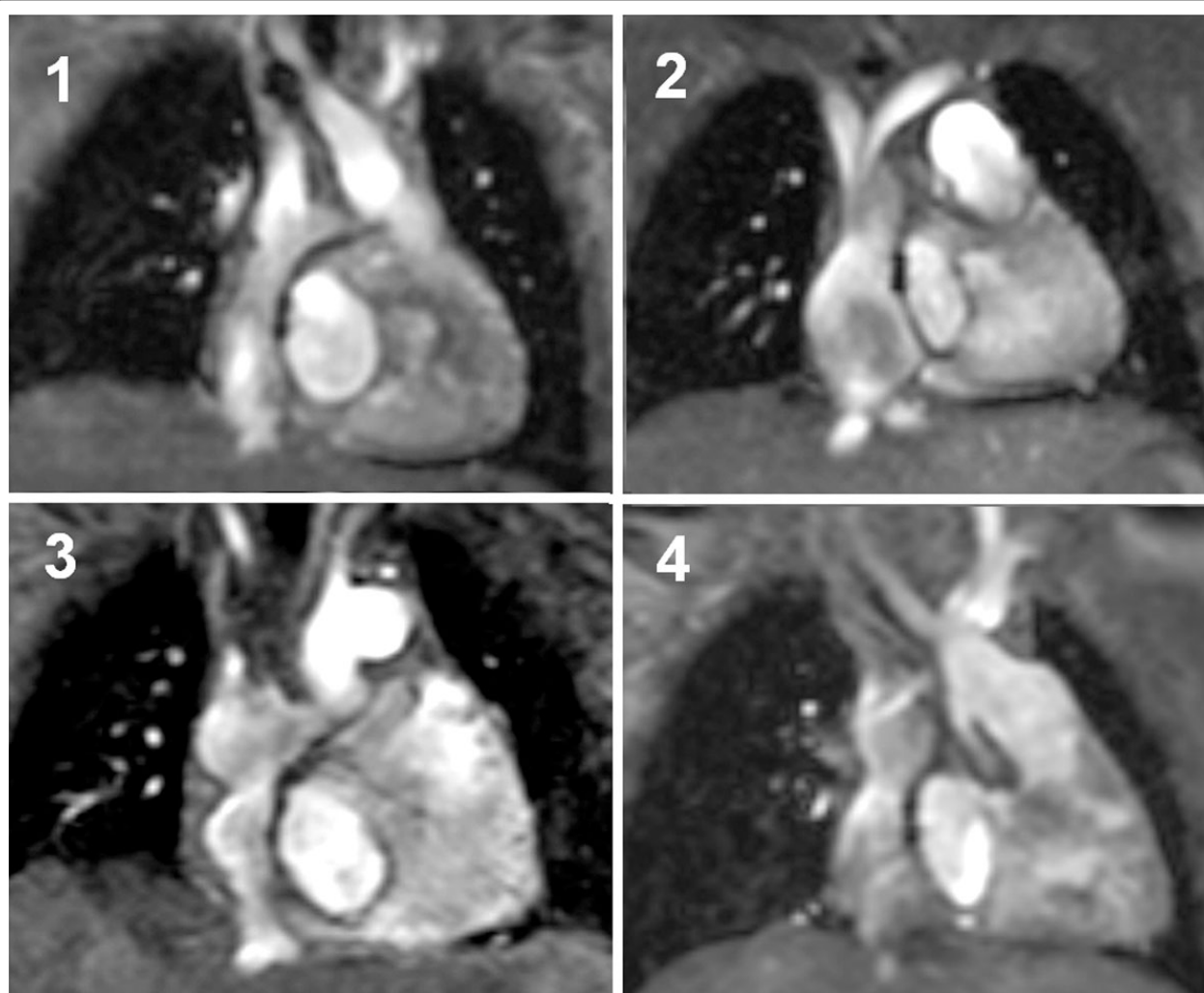

Figure 1

Author details

¹Department of Congenital Heart Disease and Pediatric Cardiology, University Hospital of Schleswig-Holstein, Kiel, Germany. ²Department of Radiology, Brigham & Women's Hospital & Harvard Medical School, Boston, MA, USA.

Published: 1 February 2012

doi:10.1186/1532-429X-14-S1-P113

Cite this article as: Voges *et al.*: Assessment of intraatrial lateral tunnel anatomy and venous blood flow in children with hypoplastic left heart syndrome in Fontan circulation. *Journal of Cardiovascular Magnetic Resonance* 2012 **14**(Suppl 1):P113.

Submit your next manuscript to BioMed Central and take full advantage of:

- Convenient online submission
- Thorough peer review
- No space constraints or color figure charges
- Immediate publication on acceptance
- Inclusion in PubMed, CAS, Scopus and Google Scholar
- Research which is freely available for redistribution

Submit your manuscript at
www.biomedcentral.com/submit

