



Lung MRI and impairment of diaphragmatic function in Pompe disease

Citation

Wens, S. C., P. Ciet, A. Perez-Rovira, K. Logie, E. Salamon, P. Wielopolski, M. de Bruijne, et al. 2015. "Lung MRI and impairment of diaphragmatic function in Pompe disease." BMC Pulmonary Medicine 15 (1): 54. doi:10.1186/s12890-015-0058-3. <http://dx.doi.org/10.1186/s12890-015-0058-3>.

Published Version

doi:10.1186/s12890-015-0058-3

Permanent link

<http://nrs.harvard.edu/urn-3:HUL.InstRepos:16121107>

Terms of Use

This article was downloaded from Harvard University's DASH repository, and is made available under the terms and conditions applicable to Other Posted Material, as set forth at <http://nrs.harvard.edu/urn-3:HUL.InstRepos:dash.current.terms-of-use#LAA>

Share Your Story

The Harvard community has made this article openly available.
Please share how this access benefits you. [Submit a story](#).

[Accessibility](#)

RESEARCH ARTICLE

Open Access

Lung MRI and impairment of diaphragmatic function in Pompe disease

Stephan CA Wens^{1,2}, Pierluigi Ciet^{3,4,5}, Adria Perez-Rovira^{3,6,7}, Karla Logie⁷, Elizabeth Salamon⁷, Piotr Wielopolski³, Marleen de Bruijne^{6,8}, Michelle E Kruijshaar², Harm AWM Tiddens^{3,4}, Pieter A van Doorn^{1,2} and Ans T van der Ploeg^{2,9*}

Abstract

Background: Pompe disease is a progressive metabolic myopathy. Involvement of respiratory muscles leads to progressive pulmonary dysfunction, particularly in supine position. Diaphragmatic weakness is considered to be the most important component. Standard spirometry is to some extent indicative but provides too little insight into diaphragmatic dynamics. We used lung MRI to study diaphragmatic and chest-wall movements in Pompe disease.

Methods: In ten adult Pompe patients and six volunteers, we acquired two static spirometer-controlled MRI scans during maximum inspiration and expiration. Images were manually segmented. After normalization for lung size, changes in lung dimensions between inspiration and expiration were used for analysis; normalization was based on the cranial-caudal length ratio (representing vertical diaphragmatic displacement), and the anterior-posterior and left-right length ratios (representing chest-wall movements due to thoracic muscles).

Results: We observed striking dysfunction of the diaphragm in Pompe patients; in some patients the diaphragm did not show any displacement. Patients had smaller cranial-caudal length ratios than volunteers ($p < 0.001$), indicating diaphragmatic weakness. This variable strongly correlated with forced vital capacity in supine position ($r = 0.88$) and postural drop ($r = 0.89$). While anterior-posterior length ratios also differed between patients and volunteers ($p = 0.04$), left-right length ratios did not ($p = 0.1$).

Conclusions: MRI is an innovative tool to visualize diaphragmatic dynamics in Pompe patients and to study chest-wall and diaphragmatic movements in more detail. Our data indicate that diaphragmatic displacement may be severely disturbed in patients with Pompe disease.

Keywords: Pompe disease, Glycogen storage disease type II, Lysosomal storage disorder, MRI, Diaphragm, Pulmonary function, Spirometry

Background

Pompe disease (OMIM 232300: acid maltase deficiency or glycogen storage disease type II) is an inherited progressive metabolic myopathy caused by acid α -glucosidase deficiency due to mutations in the acid α -glucosidase (GAA) gene (OMIM 606800) [1,2]. Pulmonary dysfunction caused by progressive weakness of the respiratory muscles is a characteristic feature of the disease [1,3,4]. In patients with the classic infantile form cardiorespiratory failure leads to death within the first year of life [5,6]. In patients

with late-onset or non-classic Pompe disease pulmonary dysfunction progresses more slowly. The first sign of respiratory involvement in these patients is decreased pulmonary function in supine position, eventually necessitating respiratory support during sleep. Patients in the end-stage of the disease require continuous respiratory support [7-9]. Weakness of the diaphragm—the main respiratory muscle—is considered to be the major cause of respiratory dysfunction in Pompe disease [3,10]. Although pulmonary function tests (PFTs) may be indicative of diaphragmatic weakness by showing a difference between forced vital capacity (FVC) in sitting and supine position—i.e. postural drop—or by a decreased mean inspiratory pressure (MIP), they provide too little insight in dynamics of the diaphragm [11].

* Correspondence: a.vanderploeg@erasmusmc.nl

²Centre for Lysosomal and Metabolic Diseases, Erasmus MC-Sophia, Rotterdam, The Netherlands

⁹Department of Pediatrics, Division of Metabolic Diseases and Genetics, Erasmus MC-Sophia, Rotterdam, The Netherlands

Full list of author information is available at the end of the article

More insight in the function of the diaphragm has become extra relevant since enzyme replacement therapy (ERT) has been available for Pompe disease. While several studies have shown that ERT has positive effects on skeletal muscle function by showing stabilization or improvement of muscle strength or the distance walked in six minutes, the effects on lung function especially in supine position seem to be less pronounced [7,12-16]. In an earlier study that compared the effects of ERT on pulmonary function in sitting and supine positions, we found that 15% of patients were therapy resistant when pulmonary function was measured in sitting position, and that 35% were therapy resistant when it was measured in supine position [13]. Recent MRI sequences and image analysis techniques make it possible to directly assess the individual contribution of respiratory muscles—including the diaphragm—during the breathing cycle [17-22].

The aim of the current study was to determine whether MRI could be used as an innovative tool to gain greater insight into the function of the diaphragm in Pompe disease, and to correlate these data with the results of PFTs.

Methods

Study population

All patients with Pompe disease in the Netherlands are referred to Erasmus MC University Medical Centre Rotterdam. For this cross-sectional pilot study we selected ten adult patients with various degrees of respiratory dysfunction. As controls we included six age- and gender-matched volunteers. Informed consent was obtained from all participants. The study protocol was approved by the Medical Ethical Committee at our hospital (Amendment 7 to protocol MEC-2007-103).

PFT

An MRI-compatible spirometer was used to standardize lung volumes and breathing movements during the MRI (MasterScen Pneumo spirometer, CareFusion, Houten, the Netherlands). Before MRI, FVC and forced expiratory volume in one second (FEV_1) were measured according to ATS/ERS standards [23,24]. Spirometry parameters are expressed in percentages predicted. Postural drop (ΔFVC) was calculated as $(FVC_{\text{sitting}} - FVC_{\text{supine}}) / FVC_{\text{sitting}} \cdot 100\%$. An ΔFVC of more than 25% is thought to reflect diaphragmatic weakness [11,25]. Before MRI, a Dwyer pressure gauge was used according to ATS/ERS standards to measure maximum static inspiratory (MIP) and expiratory pressures (MEP) [26]. Results are expressed in kilopascal (kPa). The carbon dioxide (CO_2) fraction in the expired gas was measured with a capnograph (ms-capno, Viasys Healthcare, Wurzburg, Germany) at maximum expiration. In the absence of ventilation irregularities, the expiratory CO_2 approximates the arterial CO_2 pressure. A daytime

expiratory CO_2 over 6.0 kPa suggests hypercapnia and chronic alveolar hypoventilation [27].

MRI and imaging analysis

Scanning was performed with a 3T GE Signa 750 MRI (General Electric Healthcare, Milwaukee, USA) using the whole-body coil for radio-frequency excitation and a 32-channel torso coil for signal reception. First, a 3-plane localizer was performed during a maximum inspiratory movement (i.e. a five-second breath-hold scan); all subsequent volumes imaged were based on this localizer. Second, shimming was performed on this localizer, and shim settings were maintained throughout scanning. To evaluate changes in lung shape and volume, two static scans were acquired. These use two 12-second breath-hold scans covering the entire thoracic region acquired at end-inspiration and end-expiration in a 3D RF-spoiled gradient echo sequence with $TR/TE = 1/0.5$ ms, flip angle 2° , sagittal volume acquisition with 3 mm slice thickness, 1.5 mm slice separation between slices and planar pixel resolution between 1.4×1.4 and 1.5×1.5 mm². Overall acquisition time per patient was 20 minutes.

Each lung was segmented manually at inspiration and expiration using 3D Slicer (<http://www.slicer.org>), with segmentation being performed every second slice in the axial plane [28]. A full 3D segmentation was reconstructed by interpolating the individual segmentation slices in the cranial-caudal axis. Using the 3D lung segmentations, the length and volume of each independent lung was estimated along the main axes of the MRI acquisition (cranial-caudal, anterior-posterior and left-right). To cope for variations in lung size due to inter-subject anatomical variations, each length at maximum inspiration was divided by the corresponding length at maximum expiration. Therefore the normalised value is a rate of length increase compared with the expiration point (e.g. a ratio of 1.2 would mean an increase of 20% in length). Because of the assumption that the chest-wall is responsible for changes in volume in the anterior-posterior and left-right directions, and the diaphragm expands the lung in the cranial-caudal directions, it is possible to study the contributions to volume changes of the chest-wall and the diaphragm individually.

Statistical analysis

Data were analyzed using SPSS version 21 (SPSS, Chicago, IL, USA) and are presented as medians with ranges, or as numbers with percentages. The Mann-Whitney test was used to analyze differences in PFT results and MRI findings between patients and volunteers. The Spearman's correlation coefficient (r) was used to calculate the relationship between PFT outcomes and MRI results in Pompe patients. A p -value <0.05 was considered statistically significant.

Table 1 Patient characteristics and PFT results in patients and volunteers

	Patients	Volunteers	P-value
Age (years)	46 (32-66)	43 (27-55)	0.25
Gender, (% males)	5 (50)	3 (50)	1.0
Height (cm)	178 (154-196)	177 (175-190)	0.39
Weight (kg)	73 (61-88)	85 (65-94)	0.13
BMI (kg/m ²)	23.4 (20.6-25.4)	24.9 (21-25.7)	0.18
Duration of the disease (years)	16 (9-30)	-	-
Duration of ERT (years)	5.5 (0-7)	-	-
Wheelchair-dependent (%)	1 (10)	0 (0)	0.79
Ventilator-dependent (%)	3 (30)	0 (0)	0.37
<i>Pulmonary function test</i>			
FVC _{sitting} (%)	60 (45-84)	102 (92-111)	0.001
FVC _{supine} (%)	43 (27-70)	102 (87-113)	0.001
Δ FVC (%) ^a	33 (11-44)	0 (0-10)	0.001
FEV ₁ sitting (l/s)	59 (42-80)	98 (85-117)	0.001
FEV ₁ supine (l/s)	40 (30-63)	91 (76-112)	0.001
MIP (kPa)	6.9 (3.9-8.3)	8.6 (6.4-11.8)	0.07
MEP (kPa)	10.0 (6.4-11.8)	12.5 (10.3-14.2)	0.02

Continuous variables are expressed as median and range, categorical variables as number and percentage. BMI = body mass index, ERT = enzyme replacement therapy, FVC = forced vital capacity, FEV₁ = forced expiratory volume in one second, MIP = maximum static inspiratory pressure, MEP = maximum static expiratory pressure.

^a Δ FVC is calculated as $(FVC_{sitting} - FVC_{supine}) / FVC_{sitting} \times 100\%$.

Results

Study population

Table 1 shows the characteristics of the Pompe patients and the volunteers. All Pompe patients had an acid alpha-glucosidase deficiency and all patients carried the common mutation c.-32-13T > G in one GAA allele and a second pathogenic mutation in the second allele. In five patients this second pathogenic mutation was c.525delT, in two patients c.1548G > A, and the other three patients carried a different second mutation. None of the patients was currently smoking and two patients

had smoked in the past. None of the patients or volunteers had co-morbidities that could influence the function of the diaphragm.

PFT

Table 1 shows PFT in sitting and supine positions. In both these positions, patients had lower median values for FVC and FEV₁ than healthy volunteers did ($p = 0.001$). The median Δ FVC was higher in Pompe patients ($p = 0.001$). The median MEP was lower in patients (10.0 kPa) than in volunteers (12.5 kPa, $p = 0.02$). The median MIP showed a trend towards a lower median value for the patients (6.9 kPa) relative to the healthy volunteers (8.6 kPa, $p = 0.07$). Three patients had a expiratory CO₂ fraction over 6.0 kPa and two of these patients were ventilator-dependent.

MRI

Figure 1 shows the line-up during the MRI. Participants were placed in supine position with the MRI-compatible spirometer positioned above them. Figure 2 shows coronal slices through the carina for the breath-hold scans with the corresponding color plots of a Pompe patient and a volunteer. In the Pompe patient there was hardly any displacement of the diaphragm. Additional file 1 in the online data supplement shows the color plots of each individual subject and Additional files 2 and 3 demonstrate two examples of dynamic MRI scans in a healthy volunteer and a patient with Pompe disease.

Figure 3 shows the changes per individual in the three chest-cage directions between inspiration and expiration. In volunteers, the main contributor to the changes in lung volume was the diaphragm (white bars). In most Pompe patients, these changes were due mainly to the thoracic muscles (grey and black bars), but, as Figure 3 shows, these patients had a large variety in diaphragmatic and chest-wall movements. The median cranial-caudal length change, representing diaphragmatic displacement before normalization for lung size, was 82 mm (range 46-



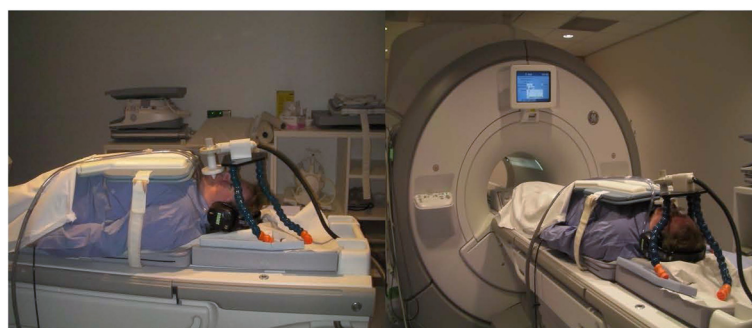

Figure 1 Line-up during the MRI Patients were placed in supine position in the MRI scanner with an MRI-compatible spirometer positioned just above the head.

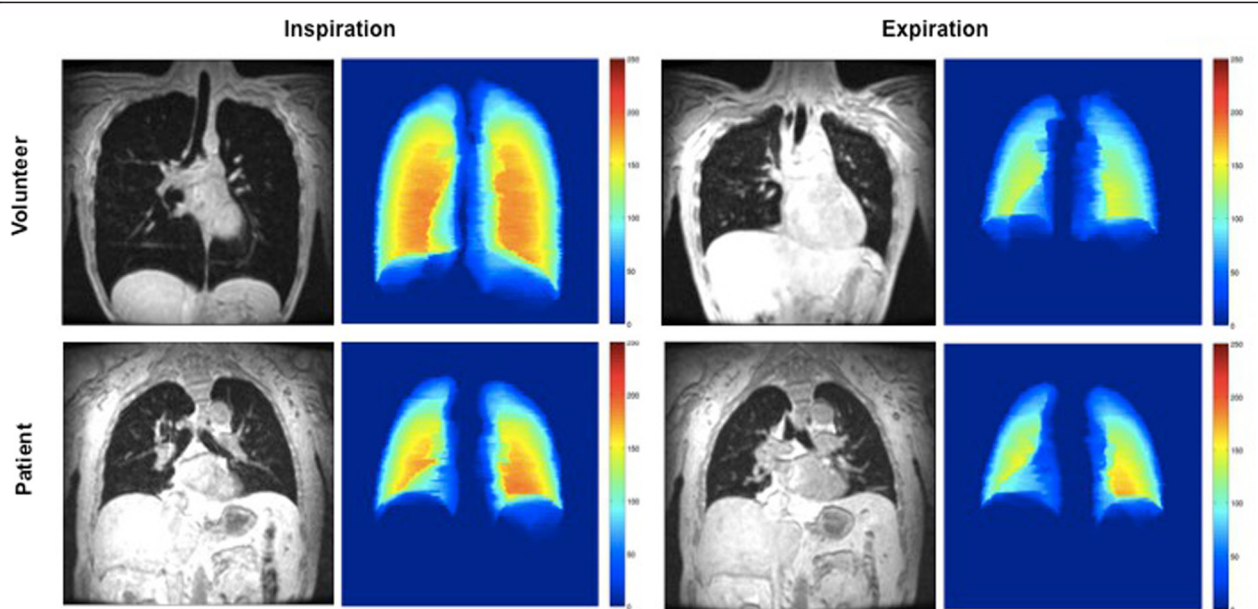

Figure 2 MR images and color maps at maximum inspiration and expiration MR images during 12-second breath-holds in inspiration and expiration in a patient with Pompe disease and a healthy volunteer. The color maps represent the thickness of the segmentation in the anterior-posterior axis (red being the thickest and blue being the thinnest). Note the limited increase in vertical length in the Pompe patient relative to the increase in the healthy volunteer.

90 mm) in volunteers and 28 mm (range 5-49 mm) in patients ($p = 0.002$). The median anterior-posterior length change was 37 mm in volunteers (range 25-42 mm) and 18 mm (range 13-31 mm) in patients ($p = 0.006$); the median left-right length change was 24 mm in volunteers (range 21-34 mm) and 17 mm (10-26 mm) in patients ($p = 0.02$).

Figure 4 shows the different length ratios after normalization for lung size. The cranial-caudal length ratio between inspiration and expiration (representing diaphragmatic displacement) was lower in Pompe patients (median 1.35, range 1.07-1.64) than in volunteers

(median 1.82, range 1.66-2.08) ($p = 0.001$). While the anterior-posterior length ratio was also lower in patients (median 1.40, range 1.20-1.58) than in volunteers (median 1.59, range 1.42-1.71) ($p = 0.04$), the left-right length ratio did not differ significantly between patients (median 1.35, range 1.20-1.56) and volunteers (median 1.41, range 1.36-1.58) ($p = 0.1$). In the three Pompe patients who were ventilator-dependent the cranial-caudal length ratio was lower than in the other Pompe patients (median 1.22 versus 1.43, $p = 0.02$). These ventilator-dependent patients had a longer duration of the disease

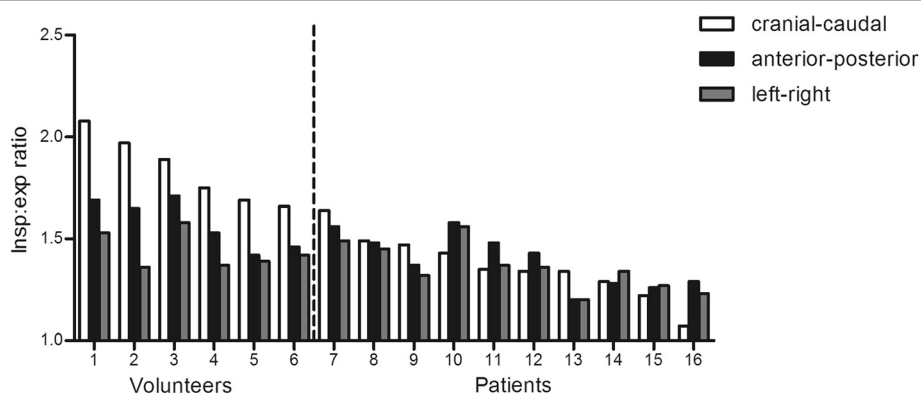

Figure 3 Ratios between inspiration and expiration in three directions for patients and volunteers measured with MRI. The length ratios between inspiration and expiration in the cranial-caudal direction (white bars), anterior-posterior direction (black bars) and left-right direction (grey bars) are shown for individual patients and volunteers. Volunteers are numbered 1 to 6 and patients 7 to 16. The length ratios are calculated by dividing the median length during inspiration by the median length during expiration for each axis.



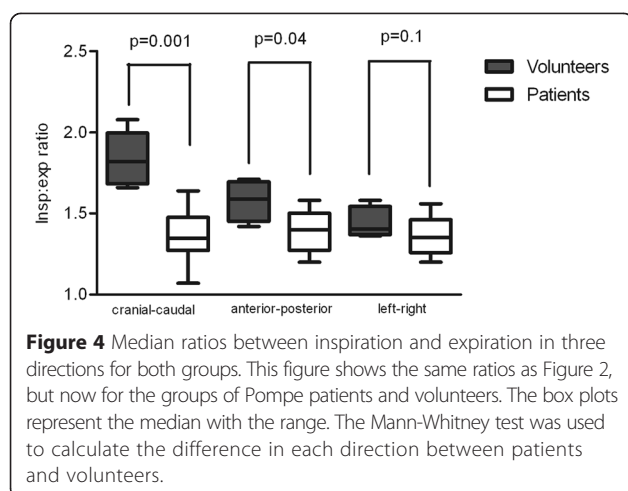

(median 29 years versus 15 years). There was no correlation between the cranial-caudal length ratio and the duration of ERT.

Correlation between PFT and MRI

As Figure 5 shows, Δ FVC and FVC supine were strongly correlated with the cranial-caudal length ratio ($r = 0.89$ and $r = 0.88$, $p < 0.001$) in Pompe patients, but there were no correlation between MIP and the cranial-caudal length ratio ($r = 0.32$, $p = 0.37$), MEP and cranial-caudal length ratio ($r = 0.23$, $p = 0.53$), or FVC sitting and cranial-caudal length ratio ($r = 0.46$, $p = 0.18$). The only significant correlation regarding the anterior-posterior length ratio was with FVC supine ($r = 0.74$, $p = 0.02$).

Discussion

Our study shows that MRI can be used as an innovative tool to gain greater insight into involvement of the diaphragm in Pompe disease. It was demonstrated that the diaphragmatic function is severely impaired and in some patients there was even hardly any displacement of the

diaphragm. To a lesser extent, movement of the anterior chest-wall was reduced. Our results suggest that diaphragmatic displacement measured with MRI is strongly correlated with the postural drop and FVC in supine position measured with common spirometry.

Decreased pulmonary function is an important feature of Pompe disease. Ten or 15 years after onset, half of the adult patients with Pompe disease require ventilator assistance. The main cause of death in this group of patients is respiratory failure, a process in which dysfunction of the diaphragm is considered to play an important role [8,9,29]. Our MRI study suggests that the function of the diaphragm in Pompe disease is more impaired than that of the thoracic musculature. It is not clear how and why the diaphragm muscles are more severely affected than the other respiratory muscles. Our study supports a recent study describing atrophy of the diaphragm and reduced lung height on static MRI and computed tomography scans in patients with Pompe disease. In this latter study semi-quantitative scoring scales were used, and computed tomography was used to measure lung height in one direction [30]. In our study MRI was performed under spirometry control and lung-shape variations were quantified in three directions. This enabled us to show that the cranial-caudal movement related to diaphragmatic function in patients with Pompe disease is impaired more than the anterior-posterior motions of the anterior chest-wall. Similarly, the correlation we found between Δ FVC and FVC in supine position and our MRI results suggest that both these parameters might be used as an indirect tool for determining diaphragmatic function, with the advantage that MRI also visualizes diaphragmatic and chest-wall movements.

A striking finding in our study was that displacement of the diaphragm was extremely impaired in some of the patients, while still residual pulmonary function in supine position was measurable. This could have important consequences when therapy comes in place and might explain



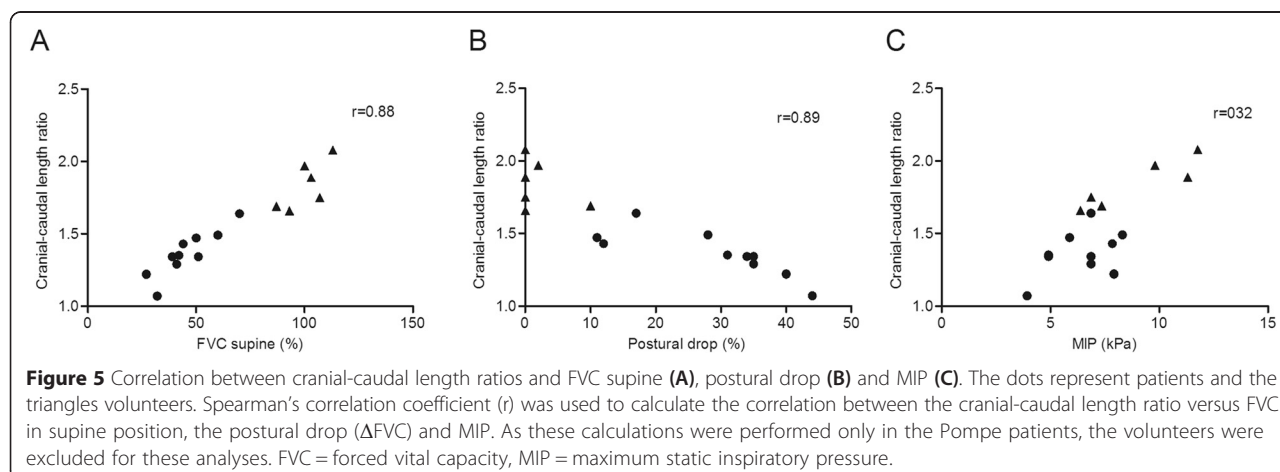

why pulmonary function, particularly in supine position, responds poorly to ERT in some of the Pompe patients. Therefore, more studies are required to investigate at what stage the diaphragm and other respiratory muscles become affected in Pompe disease; especially since it has been shown that response to ERT is better in patients who are less severely affected [3,13,31]. Another intriguing question is how MIP and MEP relate to diaphragmatic weakness. It has been hypothesized that these parameters might be better predictors for diaphragmatic weakness than FVC in supine position [30]. Our study implied a weak correlation between MIP or MEP and diaphragmatic displacement. A possible explanation could be that MIP reflects both the strength of the diaphragm and other inspiratory muscles, while the cranial-caudal length ratio only reflects diaphragmatic displacement. In an earlier study we found a positive correlation between FVC in upright position and MIP and MEP [3]. Larger studies are required to explore this relationship in more depth. Comparison of diaphragmatic involvement in patients with Pompe disease to those with other neuromuscular disorders such as Duchenne Muscular Dystrophy might provide insight whether onset and the extent of diaphragmatic involvement is disease specific.

A limitation of our pilot study is that we selected a relatively small number of adult Pompe patients with variable degrees of respiratory dysfunction (FVC in supine position: 27 to 70% of normal). This subset of patients may not be fully representative for the total group of Pompe patients. In subsequent studies also patients with normal or close to normal respiratory function need to be studied to get more insight at what stage of the disease the diaphragm becomes affected. The use of MRI to evaluate diaphragmatic and chest-wall movements has some limitations. Contraindications such as metal implants, invasive ventilation and claustrophobia make it impossible to scan certain patients. Moreover, patients need to be able to perform spirometry in supine position. In next studies it might also be considered to include other techniques to measure lung and respiratory muscle function in addition to spirometry such as sniff nasal inspiratory pressures, transdiaphragmatic pressures or transdiaphragmatic twitch pressures [32]. Prigent et al. showed that transdiaphragmatic pressures and transdiaphragmatic twitch pressures correlated well with all spirometry volumes and non-invasive maximal pressures in adult patients with Pompe disease [33]. Whether transdiaphragmatic pressure measurements show a better correlation with the cranial-caudal length ratio measured with lung MRI than with spirometry data needs further investigation.

Conclusions

MRI appears to be an innovative tool to visualize diaphragmatic dynamics in Pompe patients and to study

chest-wall and diaphragmatic movements in more detail. Our data indicate that diaphragmatic displacement can be very severely impaired in patients with Pompe disease and might explain why FVC responds poorly to ERT in some of the patients. As MRI adds detailed dynamic and structural information to data obtained by pulmonary function tests, particularly of the diaphragm, it may serve as a valuable tool in providing new insights in when the diaphragm starts to be involved in the disease process and on its responsiveness to therapy. It may also serve as a prognostic tool. More research is warranted to explore these topics.

Additional files

Additional file 1: Color maps made at maximum inspiration and expiration.

Additional file 2: Dynamic MRI in a Pompe patient during an FEV1 measurement.

Additional file 3: Dynamic MRI in a healthy volunteer during an FEV1 measurement.

Abbreviations

ΔFVC: Postural drop in forced vital capacity from sitting to supine position; BMI: Body mass index; ERT: Enzyme replacement therapy; FVC: Forced vital capacity; FEV₁: Forced expiratory volume in one second; MIP: Maximum static inspiratory pressure; MEP: Maximum static expiratory pressure; MRI: Magnetic resonance imaging; PFT: Pulmonary function test; PFT: Pulmonary function test.

Competing interests

Research on Pompe disease at Erasmus MC is funded by the Erasmus MC Revolving Fund [project number 1054, NAMEvdB]; European Union, 7th Framework Programme "Euclid – a European Consortium for Lysosomal Storage Diseases" [health F2/2008 grant number 201678]; ZonMw – Netherlands organization for health research and development [grant number 152001005]; and the Prinses Beatrix Fonds [project number OP07-08]. ATvdP has provided consulting services to, and have received research funding from Genzyme Corporation, a Sanofi company, under an agreement between Genzyme and Erasmus MC University Medical Centre, Rotterdam, The Netherlands. The other authors declare that they have no competing interests.

Authors' contributions

ATvdP takes responsibility for the content of the manuscript, including the data and analysis. SCAW and PC conceived and designed the study, delineated the hypothesis and acquired the data. APR was the main contributor to computer-assisted image analysis and data quantification. HAWMT, PAVD and ATvdP helped conceive and design the study; they also helped with data interpretation. PW, KL, ES, MdB and MEK were involved in data acquisition and interpretation. All authors contributed to the writing of the manuscript and approved the final manuscript.

Acknowledgements

As well as thanking patients and volunteers for participating in this study, we would like to thank Jeremy Riekerk, student at Erasmus University Medical Centre, for assisting in the manual segmentation process; Marein Favejee, physiotherapist at Erasmus University Medical Centre and Centre for Lysosomal and Metabolic Diseases, for measuring MIP and MEP; and David Alexander for critically reviewing the manuscript.

Author details

¹Department of Neurology, Erasmus MC, Rotterdam, The Netherlands.

²Centre for Lysosomal and Metabolic Diseases, Erasmus MC-Sophia, Rotterdam, The Netherlands. ³Department of Radiology, Erasmus MC, Rotterdam, The Netherlands. ⁴Department of Pediatrics, Respiratory Medicine and Allergology,

Erasmus MC-Sophia, Rotterdam, The Netherlands. ⁵Department of Radiology, Beth Israel Deaconess Medical Center- Harvard Medical School, Boston, MA, USA.

⁶Biomedical Imaging Group Rotterdam, Departments of Radiology and Medical Informatics, Erasmus MC, Rotterdam, The Netherlands. ⁷Department of Pediatric Pulmonology, Erasmus MC-Sophia, Rotterdam, The Netherlands. ⁸Department of Computer Science, University of Copenhagen, Copenhagen, Denmark.

⁹Department of Pediatrics, Division of Metabolic Diseases and Genetics, Erasmus MC-Sophia, Rotterdam, The Netherlands.

Received: 18 December 2014 Accepted: 23 April 2015

Published online: 06 May 2015

References

- van der Ploeg AT, Reuser AJ. Pompe's disease. *Lancet*. 2008;372:1342–53.
- van der Beek NA, de Vries JM, Hagemans ML, Hop WC, Kroos MA, Wokke JH, et al. Clinical features and predictors for disease natural progression in adults with Pompe disease: a nationwide prospective observational study. *Orphanet J Rare Dis*. 2012;7:88.
- van der Beek NA, van Capelle CL, van der Velden-van Etten KI, Hop WC, van den Berg B, Reuser AJ, et al. Rate of progression and predictive factors for pulmonary outcome in children and adults with Pompe disease. *Mol Genet Metab*. 2011;104:129–36.
- Pellegrini N, Laforet P, Orlikowski D, Pellegrini M, Caillaud C, Eymard B, et al. Respiratory insufficiency and limb muscle weakness in adults with Pompe's disease. *Eur Respir J*. 2005;26:1024–31.
- van den Hout HM, Hop W, van Diggelen OP, Smeitink JA, Smit GP, Poll-The BT, et al. The natural course of infantile Pompe's disease: 20 original cases compared with 133 cases from the literature. *Pediatrics*. 2003;112:332–40.
- Kishnani PS, Hwu WL, Mandel H, Nicolino M, Yong F, Corzo D, et al. A retrospective, multinational, multicenter study on the natural history of infantile-onset Pompe disease. *J Pediatr*. 2006;148:671–6.
- van der Ploeg AT, Clemens PR, Corzo D, Escolar DM, Florence J, Groeneveld GJ, et al. A randomized study of alglucosidase alfa in late-onset Pompe's disease. *N Engl J Med*. 2010;362:1396–406.
- Muller-Felber W, Horvath R, Gempel K, Podskarbi T, Shin Y, Pongratz D, et al. Late onset Pompe disease: clinical and neurophysiological spectrum of 38 patients including long-term follow-up in 18 patients. *Neuromuscul Disord*. 2007;17:698–706.
- Gungor D, de Vries JM, Hop WC, Reuser AJ, van Doorn PA, van der Ploeg AT, et al. Survival and associated factors in 268 adults with Pompe disease prior to treatment with enzyme replacement therapy. *Orphanet J Rare Dis*. 2011;6:34.
- McCool FD, Tzelepis GE. Dysfunction of the diaphragm. *N Engl J Med*. 2012;366:932–42.
- Fromageot C, Lofaso F, Annane D, Falaize L, Lejaille M, Clair B, et al. Supine fall in lung volumes in the assessment of diaphragmatic weakness in neuromuscular disorders. *Arch Phys Med Rehabil*. 2001;82:123–8.
- van der Ploeg AT, Barohn R, Carlson L, Charrow J, Clemens PR, Hopkin RJ, et al. Open-label extension study following the Late-Onset Treatment Study (LOTS) of alglucosidase alfa. *Mol Genet Metab*. 2012;107(3):456–61.
- de Vries JM, van der Beek NA, Hop WC, Karstens FP, Wokke JH, de Visser M, et al. Effect of enzyme therapy and prognostic factors in 69 adults with Pompe disease: an open-label single-center study. *Orphanet J Rare Dis*. 2012;7:73.
- Furusawa Y, Mori-Yoshimura M, Yamamoto T, Sakamoto C, Wakita M, Kobayashi Y, et al. Effects of enzyme replacement therapy on five patients with advanced late-onset glycogen storage disease type II: a 2-year follow-up study. *J Inher Metab Dis*. 2012;35:301–10.
- Schneider I, Hanisch F, Muller T, Schmidt B, Zierz S. Respiratory function in late-onset Pompe disease patients receiving long-term enzyme replacement therapy for more than 48 months. *Wien Med Wochenschr*. 2013;163:40–4.
- Strothotte S, Strigl-Pill N, Grunert B, Kornblum C, Eger K, Wessig C, et al. Enzyme replacement therapy with alglucosidase alfa in 44 patients with late-onset glycogen storage disease type 2: 12-month results of an observational clinical trial. *J Neurol*. 2010;257:91–7.
- Suga K, Tsukuda T, Awaya H, Takano K, Koike S, Matsunaga N, et al. Impaired respiratory mechanics in pulmonary emphysema: evaluation with dynamic breathing MRI. *J Magn Reson Imaging*. 1999;10:510–20.
- Cluzel P, Similowski T, Chartrand-Lefebvre C, Zelter M, Derenne JP, Grenier PA. Diaphragm and chest wall: assessment of the inspiratory pump with MR imaging-preliminary observations. *Radiology*. 2000;215:574–83.
- Craigheo S, Promayon E, Baconnier P, Lebas JF, Coulomb M. Dynamic echo-planar MR imaging of the diaphragm for a 3D dynamic analysis. *Eur Radiol*. 2005;15:742–8.
- Kiryu S, Loring SH, Mori Y, Rofsky NM, Hatabu H, Takahashi M. Quantitative analysis of the velocity and synchronicity of diaphragmatic motion: dynamic MRI in different postures. *Magn Reson Imaging*. 2006;24:1325–32.
- Gierada DS, Curtin JJ, Erickson SJ, Prost RW, Strandt JA, Goodman LR. Diaphragmatic motion: fast gradient-recalled-echo MR imaging in healthy subjects. *Radiology*. 1995;194:879–84.
- Unal O, Arslan H, Uzun K, Ozbay B, Sakarya ME. Evaluation of diaphragmatic movement with MR fluoroscopy in chronic obstructive pulmonary disease. *Clin Imaging*. 2000;24:347–50.
- Miller MR, Hankinson J, Brusasco V, Burgos F, Casaburi R, Coates A, et al. Standardisation of spirometry. *Eur Respir J*. 2005;26:319–38.
- Quanjer PH, Stanojevic S, Cole TJ, Baur X, Hall GL, Culver BH, et al. Initiative ERSGLF: multi-ethnic reference values for spirometry for the 3–95-yr age range: the global lung function 2012 equations. *Eur Respir J*. 2012;40:1324–43.
- Allen SM, Hunt B, Green M. Fall in vital capacity with posture. *Br J Dis Chest*. 1985;79:267–71.
- American Thoracic Society/European Respiratory S. ATS/ERS Statement on respiratory muscle testing. *Am J Respir Crit Care Med*. 2002;166:518–624.
- Annane D, Orlikowski D, Chevret S, Chevrolet JC, Raphael JC. Nocturnal mechanical ventilation for chronic hypoventilation in patients with neuromuscular and chest wall disorders. *Cochrane Database Syst Rev*. 2007. CD001941.
- Fedorov A, Beichel R, Kalpathy-Cramer J, Finet J, Fillion-Robin JC, Pujol S, et al. 3D Slicer as an image computing platform for the Quantitative Imaging Network. *Magn Reson Imaging*. 2012;30:1323–41.
- Hagemans ML, Winkel LP, Van Doorn PA, Hop WJ, Loonen MC, Reuser AJ, et al. Clinical manifestation and natural course of late-onset Pompe's disease in 54 Dutch patients. *Brain*. 2005;128:671–7.
- Gaeta M, Barca E, Ruggeri P, Minutoli F, Rodolico C, Mazziotti S, et al. Late-onset Pompe disease (LOPD): correlations between respiratory muscles CT and MRI features and pulmonary function. *Mol Genet Metab*. 2013;110(3):290–6.
- Kobayashi H, Shimada Y, Ikegami M, Kawai T, Sakurai K, Urashima T, et al. Prognostic factors for the late onset Pompe disease with enzyme replacement therapy: from our experience of 4 cases including an autopsy case. *Mol Genet Metab*. 2010;100:14–9.
- DePalo VA, McCool FD. Respiratory muscle evaluation of the patient with neuromuscular disease. *Semin Respir Crit Care Med*. 2002;23:201–9.
- Prigent H, Orlikowski D, Laforet P, Letilly N, Falaize L, Pellegrini N, et al. Supine volume drop and diaphragmatic function in adults with Pompe disease. *Eur Respir J*. 2012;39:1545–6.

Submit your next manuscript to BioMed Central and take full advantage of:

- Convenient online submission
- Thorough peer review
- No space constraints or color figure charges
- Immediate publication on acceptance
- Inclusion in PubMed, CAS, Scopus and Google Scholar
- Research which is freely available for redistribution

Submit your manuscript at
www.biomedcentral.com/submit

