



Severity of Retinopathy Parallels the Degree of Parasite Sequestration in the Eyes and Brains of Malawian Children With Fatal Cerebral Malaria

Citation

Barrera, V., P. S. Hiscott, A. G. Craig, V. A. White, D. A. Milner, N. A. V. Beare, I. J. C. MacCormick, et al. 2014. "Severity of Retinopathy Parallels the Degree of Parasite Sequestration in the Eyes and Brains of Malawian Children With Fatal Cerebral Malaria." *The Journal of Infectious Diseases* 211 (12): 1977-1986. doi:10.1093/infdis/jiu592. <http://dx.doi.org/10.1093/infdis/jiu592>.

Published Version

doi:10.1093/infdis/jiu592

Permanent link

<http://nrs.harvard.edu/urn-3:HUL.InstRepos:17295545>

Terms of Use

This article was downloaded from Harvard University's DASH repository, and is made available under the terms and conditions applicable to Other Posted Material, as set forth at <http://nrs.harvard.edu/urn-3:HUL.InstRepos:dash.current.terms-of-use#LAA>

Share Your Story

The Harvard community has made this article openly available.
Please share how this access benefits you. [Submit a story](#).

[Accessibility](#)

Severity of Retinopathy Parallels the Degree of Parasite Sequestration in the Eyes and Brains of Malawian Children With Fatal Cerebral Malaria

Valentina Barrera,¹ Paul Stephenson Hiscott,¹ Alister Gordon Craig,² Valerie Ann White,^{4,5} Danny Arnold Milner,^{6,7} Nicholas Alexander Venton Beare,^{1,3} Ian James Callum MacCormick,^{1,9} Steve Kamiza,¹⁰ Terrie Ellen Taylor,^{8,11} Malcolm Edward Molyneux,^{2,7} and Simon Peter Harding¹

¹Department of Eye and Vision Science, Institute of Ageing and Chronic Disease, University of Liverpool, ²Liverpool School of Tropical Medicine, and ³St. Paul's Eye Unit, Royal Liverpool University Hospital, United Kingdom; ⁴Department of Pathology and Laboratory Medicine, and ⁵Department of Ophthalmology and Visual Science, University of British Columbia and Vancouver General Hospital, Canada; ⁶Anatomic and Clinical Pathology, Brigham and Women's Hospital, and ⁷Immunology and Infectious Diseases, Harvard School of Public Health, Boston, Massachusetts; ⁸Department of Osteopathic Medical Specialties, College of Osteopathic Medicine, Michigan State University, East Lansing; ⁹Malawi-Liverpool-Wellcome Trust Clinical Research Programme, ¹⁰Department of Histopathology, and ¹¹Blantyre Malaria Project, College of Medicine, University of Malawi, Blantyre

Background. Malarial retinopathy (MR) has diagnostic and prognostic value in children with *Plasmodium falciparum* cerebral malaria (CM). A clinicopathological correlation between observed retinal changes during life and the degree of sequestration of parasitized red blood cells was investigated in ocular and cerebral vessels at autopsy.

Methods. In 18 Malawian children who died from clinically defined CM, we studied the intensity of sequestration and the maturity of sequestered parasites in the retina, in nonretinal ocular tissues, and in the brain.

Results. Five children with clinically defined CM during life had other causes of death identified at autopsy, no MR, and scanty intracerebral sequestration. Thirteen children had MR and died from CM. MR severity correlated with percentage of microvessels parasitized in the retina, brain, and nonretinal tissues with some neuroectodermal components (all $P < .01$). In moderate/severe MR cases ($n = 8$), vascular congestion was more intense ($\rho = 0.841$; $P < .001$), sequestered parasites were more mature, and the quantity of extraerythrocytic hemozoin was higher, compared with mild MR cases ($n = 5$).

Conclusions. These data provide a histopathological basis for the known correlation between degrees of retinopathy and cerebral dysfunction in CM. In addition to being a valuable tool for clinical diagnosis, retinal observations give important information about neurovascular pathophysiology in pediatric CM.

Keywords. malarial retinopathy; cerebral malaria; *Plasmodium falciparum* malaria; pediatric coma; clinicopathological correlation; neurovasculature; parasite sequestration; microvascular congestion; vascular pathology; histopathology.

Received 17 July 2014; accepted 10 October 2014; electronically published 28 October 2014.

Presented in part: 9th Annual Biology and Pathology of the Malaria Parasite Conference, Heidelberg, Germany, 13 May 2013 [abstract 53]; 10th Annual Biology and Pathology of the Malaria Parasite Conference, Heidelberg, Germany, 14 May 2014 [abstract 34]; American Society of Tropical Medicine and Hygiene 62nd Annual Meeting, Washington, D. C., 17 November 2013 [abstract 155].

Correspondence: Valentina Barrera, Department Eye and Vision Science, University of Liverpool, Daulby St, Liverpool L69 3GA, UK (vbarrera@liverpool.ac.uk).

The Journal of Infectious Diseases® 2015;211:1977–86

© The Author 2014. Published by Oxford University Press on behalf of the Infectious Diseases Society of America. This is an Open Access article distributed under the terms of the Creative Commons Attribution License (<http://creativecommons.org/licenses/by/4.0/>), which permits unrestricted reuse, distribution, and reproduction in any medium, provided the original work is properly cited.

DOI: 10.1093/infdis/jiu592

Cerebral malaria (CM) is a severe complication of infection with *Plasmodium falciparum* that has a disproportionate impact on children in sub-Saharan Africa. CM is defined clinically as peripheral parasitemia with coma not directly attributable to convulsions, hypoglycemia, concomitant infections, or any other identifiable cause [1, 2]. This definition is broad, and where malaria is endemic it may misclassify CM in up to 25% of cases, when postmortem histopathological analysis of the brain is the reference standard [2].

Pediatric CM is associated with several retinal signs collectively known as malarial retinopathy (MR) [3–5]. These include retinal whitening, vessel discoloration, retinal hemorrhages, and papilledema [6]. MR is an important finding in children with suspected CM because it is the only clinical sign recognized during life that distinguishes between histopathologically confirmed CM and cases that meet the broad clinical definition of CM but actually have another cause of death [2]. The severity of retinopathy in CM is associated with death [7], and the number of hemorrhages in the retina before death is correlated with the density of hemorrhages in the brain at autopsy [8]. Since the retina and brain share many features, including their neuroectodermal origin, these empirical associations suggest that retinal observations in CM may approximate similar but unseen cerebral pathology [4]. However, a direct quantitative comparison of the degree of sequestration in retina and brain has not been carried out.

P. falciparum grows in human red blood cells (RBCs) over a 48-hour cycle [9]. At 18–20 hours after invasion, the parasite matures and parasitized RBCs (pRBCs) sequester in the microvasculature of various tissues, including neural tissue. In CM, intracerebral accumulation of sequestered pRBCs is linked to vascular pathology [10], with changes potentially causing moderate blood brain barrier dysfunction [11]. The pigment hemozoin is created by the consumption of hemoglobin by parasites [12], and because it becomes unambiguously visible microscopically at 30–34 hours [13], it is a useful indicator of the stage of parasite development. Hemozoin becomes extraerythrocytic when is released into the vessel lumen after schizont rupture [14–18].

Vascular congestion is a pathological process occurring in vessels because of increased accumulation of blood cells and impaired outflow from the tissue, and it has recently been identified as a potential mechanism of coma during CM. Intense sequestration of pRBCs, enhanced by adherence of noninfected RBCs to pRBCs (known as rosetting), may lead to vascular congestion in the brain, which in adults has been associated with deeper levels of premortem coma and a shorter time to death [19].

To further elucidate the relationship between and the parasitological basis for MR and CM, we conducted a clinicopathological study of intact retinas from eyes obtained as part of a previous long-term autopsy study of Malawian children who died with coma and *P. falciparum* parasitemia. We postulated that the presence of sequestration in retinal vessels would distinguish between CM and non-CM coma and that it would parallel neurovascular sequestration in the brain. Moreover, we hypothesized that there may be an association between the severity of retinopathy diagnosed during life and the degree of parasite sequestration, the latter including levels (percentage of parasitized vessels), intensity (number of pRBCs sequestered), and maturation stage of sequestered pRBCs. In addition to neural tissue, the eye contains tissues derived from nonneuroectodermal sources, as well as tissues with some neuroectodermal components, in addition to those derived from the mesoderm and ectoderm

([Supplementary Materials](#)). We hypothesized that the density of sequestration would be greatest in tissues that have the same embryological origin as the brain and least in tissues fully derived from nonneural progenitors. If correct, this finding would support the concept that neuroectodermal origin is a factor in the pathogenesis of pediatric CM and that clinically observed signs of malarial retinopathy are likely to reflect cerebral pathology, because the retina and brain share a common embryological heritage [4, 20].

MATERIALS AND METHODS

Study Subjects and Clinical Eye Examination

Individuals in the autopsy study [2] were recruited from among children admitted to the Queen Elizabeth Central Hospital in Blantyre, Malawi, between 1996 and 2010 with a clinical diagnosis of CM and whose parent/guardian gave informed consent. The definition of CM was presence of coma (Blantyre coma score ≤ 2 [21]) and *P. falciparum* parasitemia in the absence of any other identifiable cause of coma (including meningitis, hypoglycemia, or postictal state of ≤ 2 hours).

Subjects for our study of MR were patients from the archive of this autopsy study who had had a full clinical eye examination during life. Based on our previously published findings of the prognostic significance of severity of MR [7], cases were available from 3 groups: no MR, mild MR, and moderate/severe MR. pRBC counts in the brain, determined by histological analysis, were available for the same patients, for whom parasite sequestration in cerebral capillaries was quantified [16] (a detailed description of CM classification and cerebral pathology is available in [Supplementary Table 1](#)). Clinical eye examinations were performed by indirect ophthalmoscopy before death. MR was graded according to a previously published system on standardized charts [6] with records made of retinal whitening (central and peripheral), retinal vessel discoloration, retinal hemorrhages, and papilledema. Mild MR was defined as the presence of the mildest positive category for any retinal sign(s) during clinical examination (vessel changes ≤ 2 quadrants, hemorrhages ≤ 5 , composite central retinal whitening ≤ 2 , and peripheral retinal whitening ≤ 1). Moderate/severe MR was defined as MR in which ≥ 1 retinal sign exceeded the mild category [7]. The presence of papilledema was also scored because it is the highest predictor of death in patients with MR [7]. If a patient died, autopsy was performed to international standards and eyes were removed. The last measurement of parasitemia was performed within 6 hours of death, and the patient's human immunodeficiency virus type 1 serological status was determined as previously described [2].

Tissue Processing and Pathologic Microscopy

The eye specimens were coded and fixed in 10% v/v neutral buffered formalin and then processed and embedded in paraffin

wax as previously described [22]. Tissue sections 3–4 μm thick were cut and stained with standard hematoxylin-eosin or Giemsa stains. All observations were performed by individuals who were masked to the patient's disease status. Eye histopathological analysis was conducted to quantify sequestration in microvessels (arterioles, venules, and capillaries) in the neural retina, optic nerve, choroid, ciliary body, iris, episclera/Tenon capsule, and extraocular muscles. Three different malaria parasite elements were scored after death in the microvasculature: unpigmented pRBCs (without hemozoin; known as immature forms), pigmented pRBCs (with intraerythrocytic hemozoin; known as mature forms), and extraerythrocytic hemozoin. These evaluations were made per vessel cross-section, across a minimum of 5 tissue sections stepped through a depth of at least 200 μm of tissue thickness for each case, in a standardized fashion as described elsewhere (Supplementary Materials) [2, 16, 22]. Parasite counts were reported for at least 100 vessels for each vessel subtype examined in each specimen for each ocular tissue. Both levels (expressed as a percentage of parasitized vessels) and intensity (expressed as the number of pRBCs sequestered) were reported for parasite sequestration. Microvascular congestion was measured using a method modified from that described by Ponsford et al [19] by summing the number of pRBCs and nonparasitized RBCs (npRBCs) in vessel subtypes (diameter range, 8–50 μm). Counted cells were recorded individually, and data were normalized and reported as pRBCs plus npRBCs per 100 parasitized microvessels.

Statistical Analysis

After the quantitative evaluations were completed, specimen codes were broken, and the results were compared to the clinical data, using SPSS Statistics 20 (Supplementary Materials). Means (\pm SDs) are reported. The Student *t* test was used to compare parametric data between 2 groups. One-way analysis of variance (with the Bonferroni post-hoc modification) and the Kruskal–Wallis test were used to compare data across the 3 MR classification groups, for parametric and nonparametric data, respectively. Values of $P \leq .05$ were considered statistically significant. Spearman bivariate analysis (with statistical significance defined as a *P* value of $< .01$) was used to correlate the percentage of vessels parasitized or the number of RBCs (npRBCs and pRBCs) with the MR ranking score, based on the sum of scores assigned to grading of vessel changes, hemorrhages, central and peripheral whitening, and papilledema (papilledema, if present, was weighted at a score of 2 to reflect the high odds of death associated with this factor [7]). To further investigate congestion in parasitized vessels, linear regression analysis was performed.

Ethics Statement

The study was approved by the research ethics committees at the University of Malawi College of Medicine, Michigan State

University, and the Liverpool School of Tropical Medicine and was performed in accordance with the Declaration of Helsinki. Written consent for the clinical eye examination was sought in English or in the language of the parent/guardian who gave the permission on the patient's behalf. If a patient died, additional informed written consent for autopsy was sought from the parent/guardian (as approved by the research ethics committees at the University of Malawi).

RESULTS

A total of 18 patients from the archive met the clinical and consent criteria for inclusion in the study. Of these 18 patients, 5 had no MR, 5 had mild MR, and 8 had moderate/severe MR. Full details of the retinal clinical examinations are presented in Table 1, and additional clinical information is presented in Supplementary Table 1. The 5 children in the no MR group were found to have died from a nonmalaria cause (pneumonia or hepatitis) and had a low proportion of parasitized capillaries in the brain (Supplementary Table 1) [2, 16]. Although these children had peripheral *P. falciparum* parasitemia on admission, none of them had MR. In the 13 MR cases, no other causes of death were identified at autopsy, and in each case the amount of intracerebral sequestration of pRBCs exceeded 21% of capillaries, consistent with a diagnosis of CM (Supplementary Table 1) [2, 16]. The clinical signs of MR are shown in Figure 1 and Supplementary Figure 1.

Percentage of Retinal Vessels With Parasite Sequestration

Five children had causes of death other than CM, had no MR and had sequestration of pRBCs in $<10\%$ of their retinal capillaries and in $<20\%$ retinal venules (mean [\pm SD], $5\% \pm 3\%$ and $9\% \pm 8\%$, respectively; Supplementary Table 2). These findings were consistent with the paucity of sequestration seen in the brains of the same patients (Supplementary Table 1). By contrast, all 13 children with histologically proven CM had MR and exhibited pRBC sequestration in a mean (\pm SD) of $69\% \pm 21\%$ and $81\% \pm 16\%$ of retinal capillaries and venules, respectively ($P < .001$; data not shown).

The percentage of vessels with pRBC sequestration in the retina measured after death was correlated positively with the grade of MR severity observed before death. This was true for all retinal vessel types ($\rho = 0.800$ for capillaries [Figure 2A]; $\rho = 0.823$ for arterioles and $\rho = 0.851$ for venules [data not shown]; $P < .001$ for all). Cases were distributed in 3 clusters, corresponding to the severity of MR. Cases with moderate/severe MR had the highest percentage of parasitized capillaries (mean [\pm SD], $84\% \pm 10\%$; Figure 2B and Figure 3A–C), compared with mild MR (mean [\pm SD] $45\% \pm 6\%$; Supplementary Figure 1). Arterioles were generally less affected than other microvessels in patients with no MR or mild MR (mean [\pm SD], $2\% \pm 2\%$ and $15\% \pm 11\%$ parasitized arterioles, respectively),

Table 1. Master Table of Retinal Pathological Features and Scores for Each Subject

Patient	Eye	Vessel Changes		Retinal Hemorrhages		Retinal Whitening				Papilledema		Overall Score
		Quadrants Affected, No.	Score ^a	No.	Score ^b	Macular, DA	Foveal, FA	Central Retinal, Score ^c	Peripheral, Score	Present	Score ^d	
1	Right	4	3	≥51	4	1/3–1	1/3–2/3	4	3	Yes	2	16
2	Right	4	3	1–5	1	>1	>2/3	6	3	Yes	2	15
3	Left	4	3	1–5	1	>1	>2/3	6	1.75	Yes	2	13.75
4	Right	4	3	≥51	4	<1/3	<1/3	2	0	Yes	2	11
5	Right	2	1	0	0	>1	>2/3	6	2	Yes	2	11
6	Left	0	0	21–50	3	1/3–1	1/3–2/3	4	1.5	No	0	8.5
7	Left	0	0	6–20	2	1/3–1	1/3–2/3	4	0	Yes	2	8
8	Left	3	2	1–5	1	<1/3	<1/3	2	0.5	No	0	5.5
9	Right	1	1	0	0	<1/3	<1/3	2	1	Yes	2	6
10	Right	1	1	0	0	<1/3	<1/3	2	1	No	0	4
11	Right	0	0	1–5	1	<1/3	<1/3	2	1	No	0	4
12	Left	0	0	1–5	1	<1/3	ND	1	0.25	No	0	2.25
13	Left	0	0	0	0	0	0	0	0.25	No	0	0.25
14	Right	0	0	0	0	0	0	0	0	No	0	0
15	Left	0	0	0	0	0	0	0	0	No	0	0
16	Right	0	0	0	0	0	0	0	0	No	0	0
17	Left	0	0	0	0	0	0	0	0	No	0	0
18	Left	0	0	0	0	0	0	0	0	No	0	0

Abbreviations: DA, disc area of involvement; FA, foveal area of involvement; ND, not defined.

^a Defined on the basis of the no. of retinal quadrants affected, where 1 = ≤2 quadrants affected, 2 = 3 quadrants affected, and 3 = 4 quadrants affected.

^b Defined on the basis of the no. of hemorrhages, where 1 = 1–5 hemorrhages, 2 = 6–20 hemorrhages, 3 = 21–50 hemorrhages, and 4 = ≥51 hemorrhages.

^c Defined as the sum of macular and foveal whitening scores, where 1 = <1/3 DA or FA, 2 = 1/3–1 DA or 1/3–2/3 FA, and 3 = >1 DA or >2/3 FA.

^d Defined on the basis of the presence of papilledema, where 2 = present.

except in patients with moderate/severe MR, in which the sequestration levels were higher (mean [\pm SD], 66% \pm 24% parasitized arterioles; Figure 2*B* and 3*D* and [Supplementary Table 2](#)). Intense sequestration in venules was sometimes associated with retinal hemorrhages (Figure 3*E*).

Sequestration in Tissues With Neuroectodermal and Nonneuroectodermal Origins

To further explore the association between clinically observed MR and pRBC sequestration in neural tissue, we analyzed measurements of sequestration in vessels from the brain and from a range of ocular tissues in the same cohort of patients. We found a positive correlation between the percentages of parasitized capillaries in the retina and brain (Figure 2*C*), and those in the brain were also associated with the MR severity score ($\rho = 0.606$; $P < .001$; data not shown). The 5 patients without evidence of MR showed sequestration levels of <21% of cerebral capillaries, a threshold above which cerebral pathology is seen and clinical CM is diagnosed [2] ([Supplementary Table 1](#)). The distribution of sequestered pRBCs in multiple ocular tissues is shown in Figure 4. The most intense sequestration was seen in tissues containing or closely juxtaposed to a neuroectodermal

component (ie, optic nerve head, ciliary body, and iris; [Supplementary Materials](#)), similar to that observed in the retina (Figure 4*A–D*). Choroidal vessels showed significantly less pRBC sequestration than the retina (Figure 4*E*). Tissues with a non-neuroectodermal origin, such as the episclera/Tenon capsule and extraocular muscles, had the lowest amount of pRBCs of the groups. A positive correlation was found between the percentage of parasitized vessels in ocular vasculature and MR severity grade (both capillaries and venules; $P < .05$; data not shown), except for choroidal capillaries and episcleral capillaries and venules. The maturation stage of sequestered pRBCs in the optic nerve, iris, and ciliary body was the same as that found in the retina (a representative image of pigmented pRBCs is shown in Figure 4*H*).

Vascular Congestion in Parasitized Retinal Vessels

The intensity (calculated as the number of sequestered pRBCs/100 venules) and level (reported as the percentage of microvessels with pRBCs) of sequestration were positively correlated with each other in the retina ($\rho = 0.829$; $P < .001$; Figure 5*A*). Microvascular congestion, measured as the total number of RBCs in the retinal vasculature (pRBCs plus npRBCs), assessed

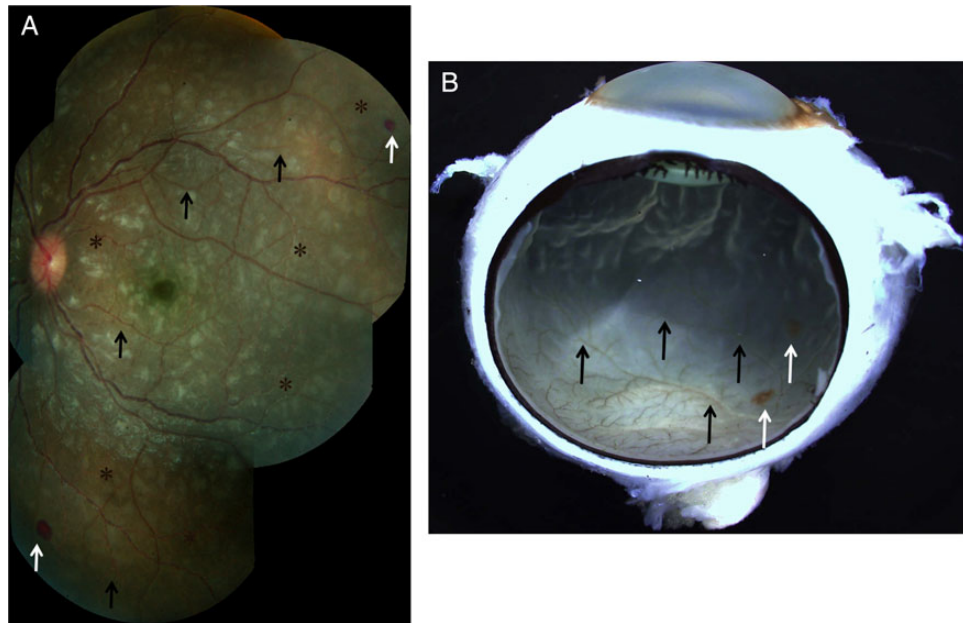

Figure 1. Clinical and gross pathology photographs for patient 3, who had moderate/severe MR. *A*, Color fundus montage image from the left eye. Retinal whitening, appearing as patches of opacification, can be seen in all retinal quadrants. Vessel discoloration, characterized by orange color changes, was seen (black arrows), frequently in association with vessel tortuosity (asterisks). Two hemorrhages are present at the retinal periphery (white arrows). *B*, Gross photograph, taken after death, of the enucleated eye of patient 3, showing retinal vessel discoloration and hemorrhages (black and white arrows, respectively).

per 100 parasitized venules, was increased in patients with MR, compared with those without MR (mean \pm SD], 843 ± 337 and 352 ± 222 , respectively; $P = .004$; data not shown) and positively associated with sequestration levels ($\rho = 0.841$; $P < .001$; data not shown). We compared means across the 3 MR severity

classification groups and found significantly greater congestion in individuals with moderate/severe MR, compared with those without MR ($P = .008$).

A descriptive model using linear regression analysis confirmed the relationship between vascular congestion and levels

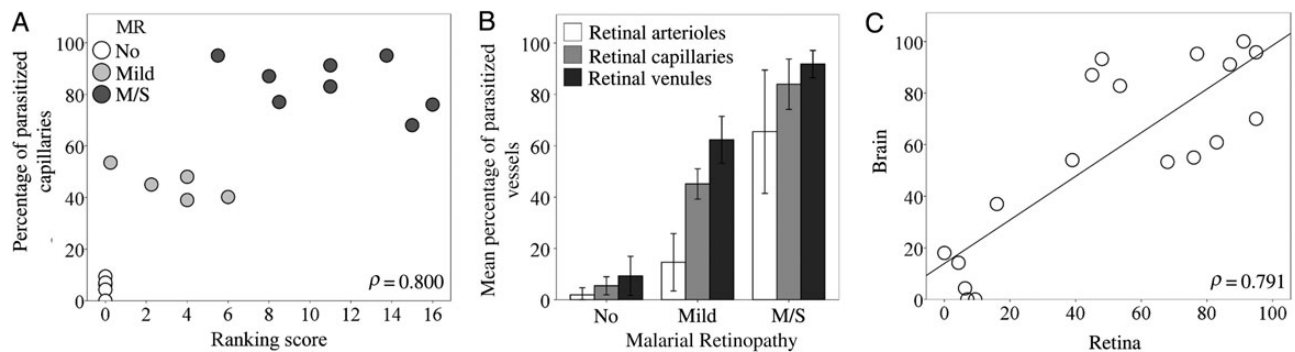

Figure 2. Quantitative assessment of parasitized red blood cell (pRBC) sequestration in retinal and cerebral microvasculature. *A*, Correlation between the overall score for clinical fundoscopy (Table 1) and the percentage of parasitized capillaries ($n = 18$; $P < .001$). No malarial retinopathy (MR); (No; $n = 5$) open circles; mild MR ($n = 5$), light gray circles; moderate/severe (m/s) MR ($n = 8$), dark gray circles. *B*, Bar chart showing percentages of arterioles, capillaries, and venules affected by pRBC sequestration across the 3 MR classification groups. Results are shown as means \pm SDs for each individual MR group. $P \leq .001$ for all tests across groups per type of vessel, except $P = .8$ for the comparison of means of arterioles in patients with no MR vs those with mild MR. Data were normally distributed (Shapiro-Wilk test). Means were compared using analysis of variance (with the Bonferroni post-hoc test). *C*, Correlation between the percentage of retinal and cerebral capillaries parasitized in the same patients as in panels *A* and *B* ($n = 18$; $P < .001$).

of sequestration (Figure 5B). The number of npRBCs was not increased in vessels without parasite sequestration ($\rho = -0.401$; $P = .11$; data not shown), confirming that vascular congestion is restricted to affected venules and is not attributable to postmortem artifacts. Histologically, the lumen of congested venules in moderate/severe MR cases appeared to be packed with both pRBCs and npRBCs (Figure 5C).

Parasite Stage in Relation to MR and CM Severity

In moderate/severe MR cases, pigmented pRBCs were the most predominant forms, with unpigmented pRBCs composing <10% of the total amount of pRBCs sequestered, except patient 5 (Figure 6A). Unpigmented pRBCs were more commonly observed in retinopathy-negative and mild MR cases (Figure 6B and 6C). We used hemozoin as an additional marker of parasite

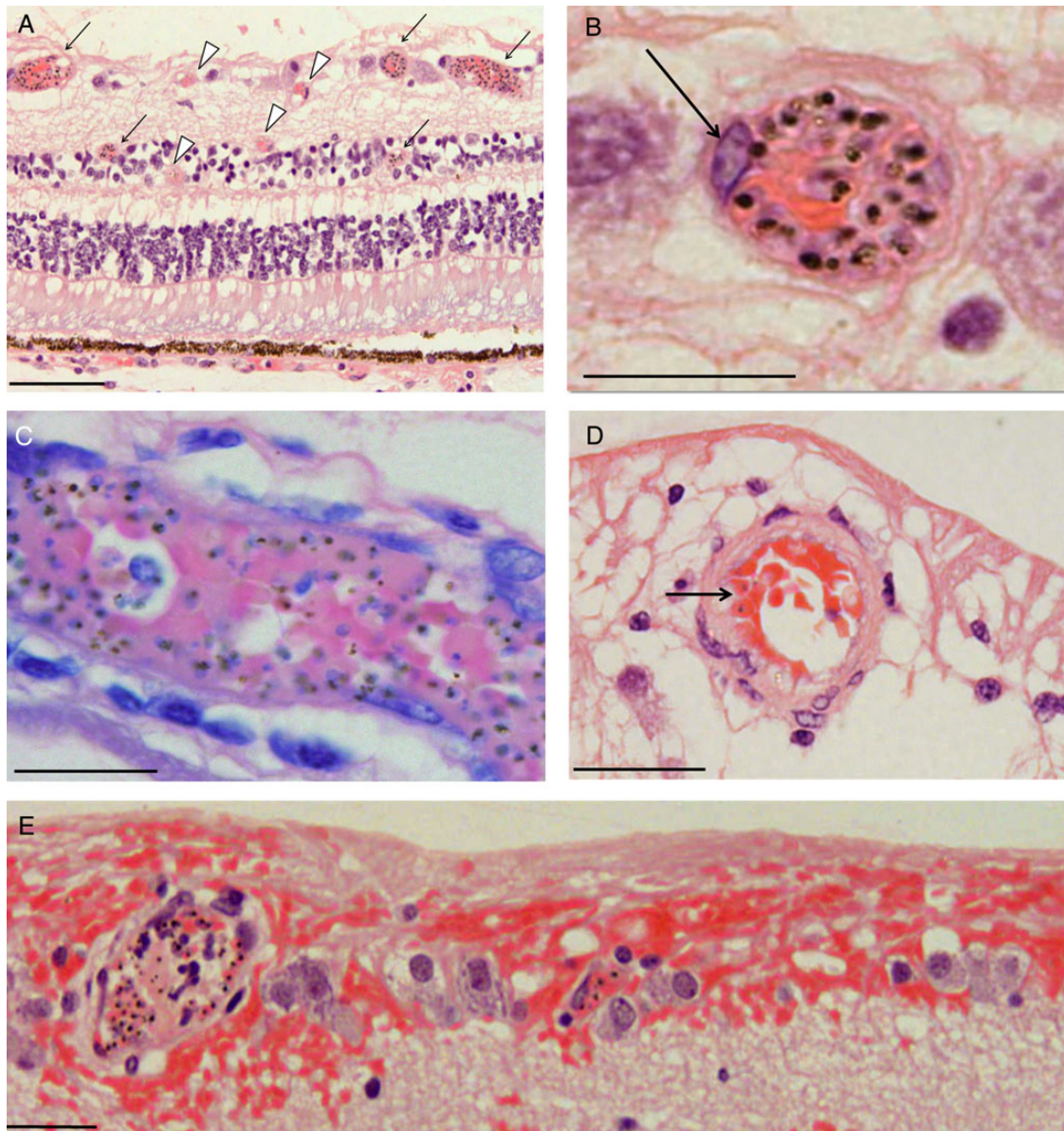

Figure 3. Photomicrographs of parasitized retinal capillaries and venules. *A*, Representative image of retina cross-sections from a moderate/severe MR specimen (patient 3) containing pigmented (mature-form) parasitized red blood cells (pRBCs). Cross-section showing capillaries and venules affected by parasite sequestration are shown (arrows, intense sequestration; arrowheads, low or no sequestration). *B*, High-power image of 1 representative venule with numerous pRBCs. A prominent endothelial cell nucleus is shown (arrow). *C*, A Giemsa-stained venule illustrating pigmented (mature-form) pRBCs (patient 7). *D*, Parasitized arteriole in a cross-section stained by hematoxylin-eosin, with a lower number of pRBCs (arrow; patient 8). The vessel wall is characterized by a thick, pink-stained muscle layer. *E*, Highly parasitized venules with adjacent superficial retinal hemorrhage (patient 4). Section was stained by hematoxylin-eosin. Nonparasitized RBCs stain red, while pigmented pRBCs contain hemozoin, which appears as dark brown spots. Scale bars: 100 μm (*A*); 20 μm (*B–D*), and 50 μm (*E*).

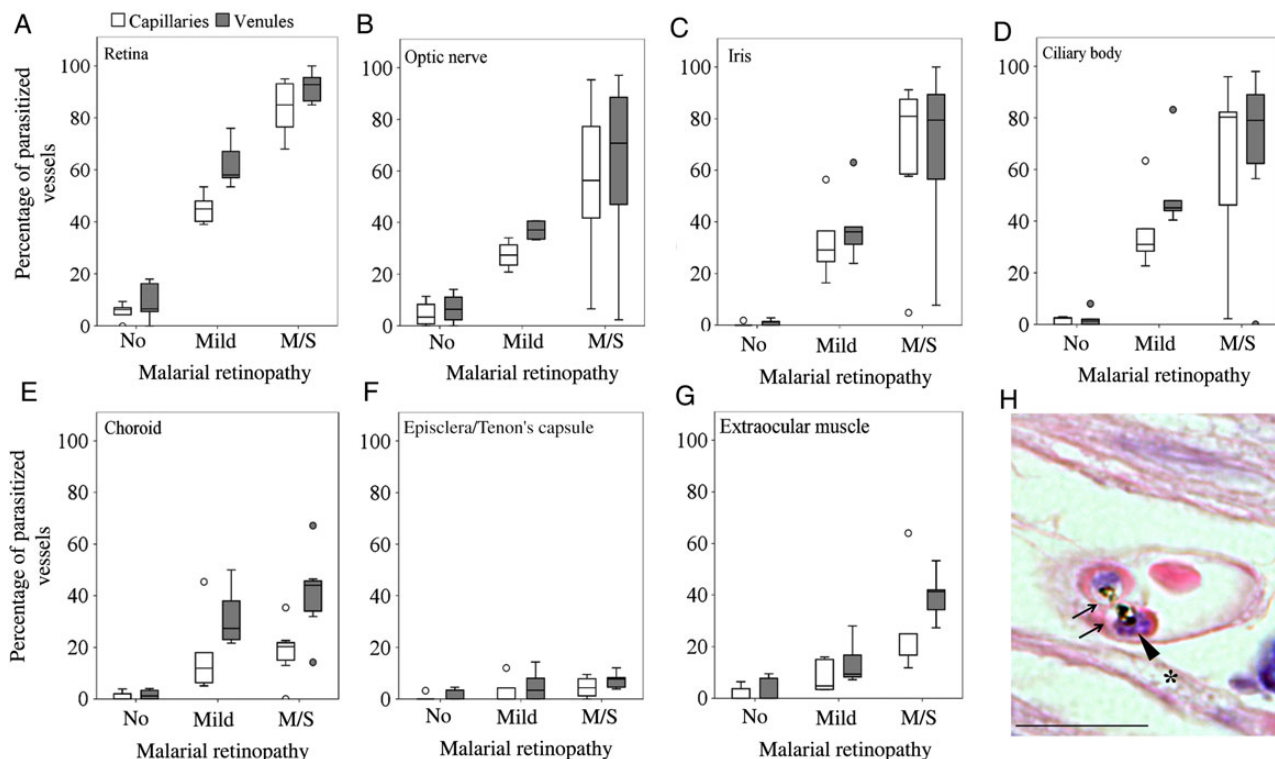

Figure 4. Differential parasitized red blood cell (pRBC) sequestration in ocular microvasculature. A–G, Box plots showing the percentage of parasitized capillaries (white boxes) and venules (gray boxes) in the different ocular tissues. A and C–G, There were 5 specimens in the group with no malaria retinopathy (MR), 5 in the mild MR group, and 8 in the moderate/severe (m/s) MR group. B, There were 4 specimens in the group with no MR, 4 in the group with mild MR, and 8 in the group with m/s MR $n=8$. Data were compared using analysis of variance (with the Bonferroni post-hoc test). $*P<.05$ and $**P<.01$, when comparing no MR or mild MR vs m/s MR per vessel type. $P<.01$ for all tests comparing no MR vs mild MR per vessel type, except for choroidal capillaries and episcleral and extraocular muscle vessels. Boxes denote medians and 25th and 75th percentiles. Outliers are reported as white or grey dots outside the boxes. H, Representative image of a cross-section of a parasitized capillary from a ciliary body (patient 4), stained by hematoxylin-eosin. Two pigmented mature pRBCs, probably schizonts, are shown. The parasitophorous vacuoles of the parasites inside the RBCs are clearly visible (arrows), with dark brown dots of hemozoin and blue nuclei of new growing parasites (arrowhead). Ciliary muscle fiber is indicated by an asterisk. Scale bar: 20 μm .

maturation across classification groups (Figure 6D–E). In patients with no MR and those with mild MR, extraerythrocytic hemozoin was seen in $<2\%$ of retinal capillaries and $<15\%$ of retinal venules. Mean percentages ($\pm\text{SD}$) of retinal capillaries and venules containing extraerythrocytic hemozoin were high in the moderate/severe MR group ($43\% \pm 24\%$ and $59\% \pm 28\%$, respectively). The percentage of retinal capillaries with extraerythrocytic hemozoin was significantly greater in patients with cerebral sequestration plus additional vascular pathology in the brain (CM2) than in patients with cerebral sequestration alone (CM1; $P<.05$; Figure 6F), confirming previously published evidence for hemozoin in cerebral capillaries [2].

DISCUSSION

Clinical observation of MR in children with CM is predictive of cerebral sequestration and death [2]. Our results add important new histological evidence to this finding by showing that the

degree of sequestration of pRBCs in the retinal microvasculature discriminates between patients with MR and those without MR, reflecting the severity of sequestration and pathology in the brain. We also provide quantitative evidence for the first time that the severity of MR is correlated with the intensity of sequestration and the parasite maturation stage in retinal microvasculature. Intense sequestration was found in almost all the ocular tissues with neuroectodermal components, and the proportion of retinal capillaries with extraerythrocytic hemozoin predicts CM1 and CM2, 2 histological categories in the brain. The parallels between ocular pathology and brain pathology strongly suggest that features of clinically observed MR closely reflect the CM process, which is taking place throughout the neurovasculature, and that the severity of retinopathy is directly related to the intensity of sequestration.

In all patients without MR, $<20\%$ of retinal microvessels contained parasites, which were in smaller numbers and at earlier stages than in MR-positive patients, hypothetically reflecting a

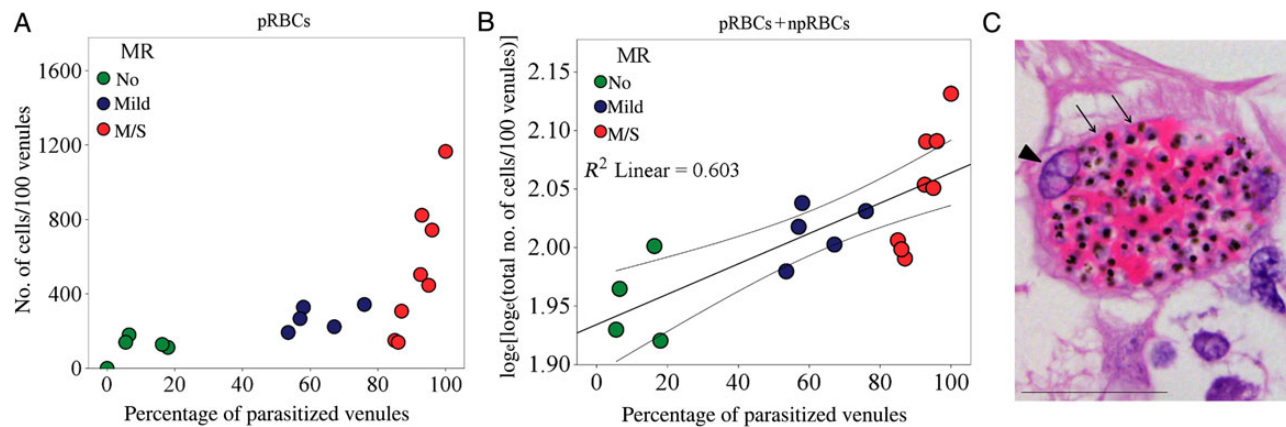

Figure 5. Congestion in retinal venules affected by parasite sequestration. *A*, Scatterplots and ranking correlation between the percentage of parasitized venules and number of parasitized red blood cells (pRBCs) sequestered ($n = 18$). *B*, Correlation between the number of pRBCs plus nonparasitized RBCs and the percentage of parasitized venules ($n = 17$; $P = .001$). Linear regression was performed after natural logarithm $\log_e(\log_e)$ transformation of dependent variables. The coefficient was 1.911. The fit line, R^2 , and 95% confidence interval for the mean are reported on the plot. Patient 18 was removed from the analysis because values for the dependent and independent variables were 0. To evaluate the quality of the model, residual diagnostics were accomplished, and confounders were excluded. *C*, Highly congested venule from a moderate/severe malarial retinopathy (MR) case (patient 3). The section was stained by hematoxylin-eosin. Vessel wall (thin and attenuated) and endothelium nucleus are indicated by arrows and an arrowhead, respectively. Scale bar: 50 μm .

nonmalarial coma with incidental parasitemia. These values are comparable with the 21% cutoff of parasitized capillaries in the brain described previously [2], which separated children whose death appeared to be due to CM from those with another cause of death and incidental parasitemia. Among patients with MR, there were significantly different levels (expressed as a percentage of parasitized vessels), as well as intensity (expressed as the number of pRBCs) of parasite sequestration between mild MR and moderate/severe MR.

Parasite sequestration can lead to vessel engorgement [23] and alterations of the vessel wall [24], histologically described as distension of vessels [25] or dilation [19], with impaired venous outflow resulting in vascular congestion. We found an increased number of pRBCs sequestered in retinal venules from retinopathy-positive patients. We have shown histopathological evidence of vascular congestion as a measure of the density of accumulated cells (pRBCs plus npRBCs [19]) and abnormal alterations in retinal venules packed with pRBCs plus npRBCs; a representative image of distended vessel wall and rounded large endothelial nuclei is shown in Figure 5C. In a postmortem histopathology study of fatal CM in Vietnamese adults, congestion of heavily parasitized cerebral microvessels was associated with length of coma before death occurred (ie, shorter time to death) [19].

Vascular congestion may be an important part of the retinal disease process leading to MR, possibly reflecting the abnormal accumulation of pRBCs in the cerebral vasculature evolving with CM. Increased vascular congestion may be due to the rosetting process occurring in malaria, by which pRBC can bind to multiple npRBCs, and potentially contributing to microvascular obstruction [26] and CM [27]. When evolving with vessel

obstruction, congestion is likely to induce local hypoxia, intravascular thrombosis [22, 28], increased transmural and shear stress, and pathological changes to endothelial cells [23, 29], already described in abnormal vessels observed in children with MR [4, 6].

We are the first to have directly correlated sequestration levels in neurovasculature from the retina and brain, 2 organs of neuroectodermal origin, in children dying of CM. To explore further the association between MR and pRBC sequestration in neural tissues, we analyzed ocular tissues closest to neuroectodermal origin, namely the optic nerve head, ciliary body, and iris (Supplementary Materials), and found that sequestration was as intense as seen in the retina. This similarity is likely due to similar vascular endothelial surface receptor profiles, induced by the tissue in which the vessels are situated and mediating the adhesion of pRBCs within the vessel. The choroid, despite its proximity to the retinal pigment epithelium, which is derived from the neuroectoderm, contained less intense sequestration than other intraocular tissues. Other mechanisms, such as ocular hemodynamics, may play an important role in determining the degree of sequestration in microvessels; the choroid has a high rate of blood flow, roughly 20 times that of the retina [4]. Our observation of greater sequestration in retinal venules and capillaries than in arterioles is consistent with the hypothesis that pRBC sequestration is favored by lower blood velocity, with consequent lower shear stress [4]. These data may reflect how hemodynamics can impact differential sequestration rates in central nervous system, compared with other organs, and confirm the important diagnostic value of MR investigation during life. For this reason, our study may

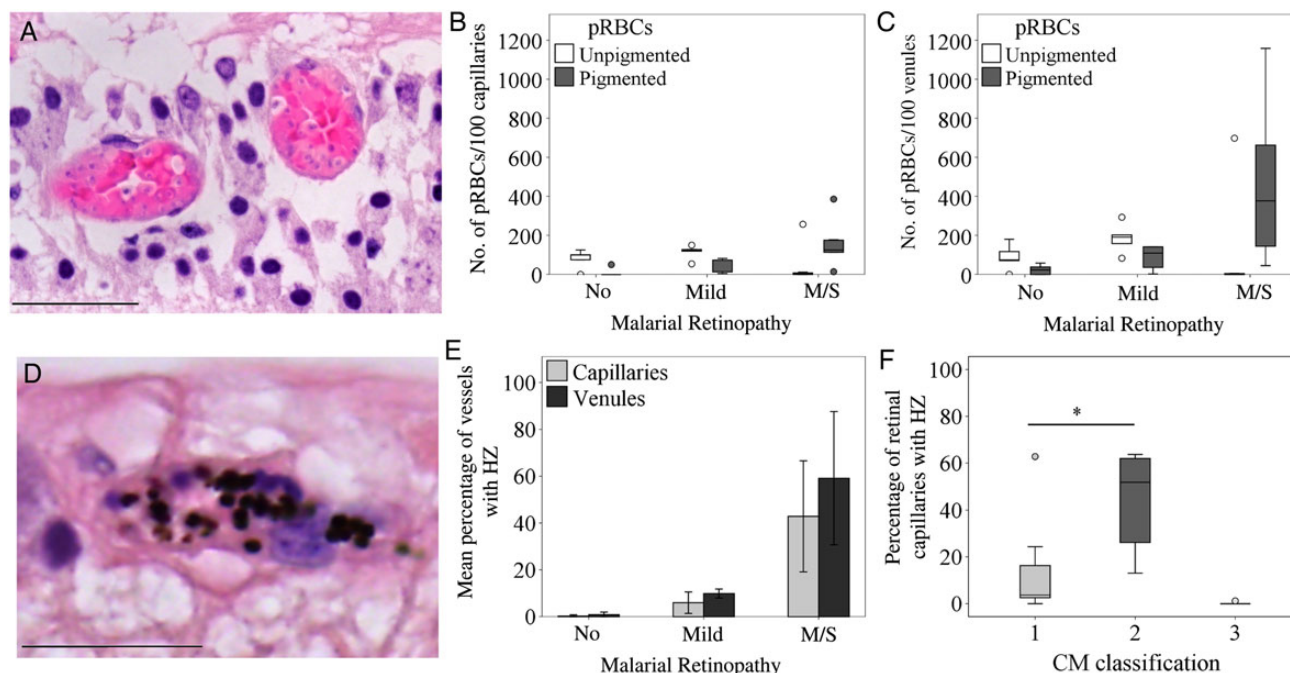

Figure 6. Maturation stage of parasitized red blood cells (pRBCs) in retinal microvasculature. *A*, Representative image of retinal venules containing un-pigmented (immature form, with parasite nucleus stained blue inside the infected RBC) stage pRBCs detected in patient 5. *B* and *C*, Box plots showing the relative number of un-pigmented (white boxes) and pigmented (gray boxes) pRBCs sequestered in 100 retinal capillaries (*B*) and venules (*C*) across classification groups. There were 5 specimens in the group with no malaria retinopathy (MR), 5 in the mild MR group, and 8 in the moderate/severe (m/s) MR group. *D*, Representative image of retinal microvessel with extraerythrocytic hemozoin (HZ) from patient 2, who had m/s MR (*E*). Bar graphs showing the percentage of retinal capillaries and venules containing extraerythrocytic HZ across classification groups. Results are reported as means \pm SD for each individual MR group. *F*, Box plots showing the percentage of parasitized retinal capillaries in the same patients as in panel *E*, but clustered by CM classification. CM1, sequestration of pRBCs in cerebral capillaries; CM2, sequestration of pRBCs in cerebral capillaries plus intravascular and perivascular pathology (Supplementary Table 1); CM3, sequestration of <21% of cerebral capillaries. Boxes denote medians and 25th and 75th percentiles. Data were analyzed by the Kruskal–Wallis test within classification groups. * $P \leq .05$ and ** $P \leq .01$. Scale bars: 50 μ m (*A*); 20 μ m (*D*).

also contribute to defining the mechanism through which the severity of MR predicts cerebral involvement in CM. We have also associated the life-cycle stage of sequestered parasites (seen in the retina after death) with the severity of MR observed during life. This confirms our previous studies on cerebral capillaries in children [2, 16] and evidence from other groups in adults [13], in which un-pigmented pRBCs were detected in patients with less evident pathological features (CM1). The presence of more-mature parasites in sequestered pRBCs is associated with more intravascular and perivascular pathology, and this is consistent with previously published evidence of a greater amount of extraerythrocytic hemozoin in cerebral capillaries from CM2 cases [2].

Our analysis is limited by the fact that only 18 patients could be studied, but among these there was a wide spectrum of retinopathy severity, and we identified significant correlations between the grade of MR and the intensities of retinal sequestration in various vessel types. More investigations will be necessary to confirm mechanisms of microvascular pathology associated with sequestration in retina and brain.

In conclusion, we have found evidence that the clinical severity of MR predicts the intensity and level of pRBC sequestration in the neurovasculature of the eyes and brain. Our findings suggest that MR seen in pediatric CM is not an epiphenomenon, but rather a direct reflection of the neurovascular disease process, using the retina as a window to the brain. Retinal examination appears to be a key tool with which to diagnose, follow patients with, and investigate CM during life.

Supplementary Data

Supplementary materials are available at *The Journal of Infectious Diseases* online (<http://jid.oxfordjournals.org>). Supplementary materials consist of data provided by the author that are published to benefit the reader. The posted materials are not copyedited. The contents of all supplementary data are the sole responsibility of the authors. Questions or messages regarding errors should be addressed to the author.

Notes

Acknowledgments. We thank the parents and guardians of the patients participating in the study; Dr Simon J Glover of the Department of Ophthalmology, Addenbrooke's Hospital (Cambridge, United Kingdom), for

assistance with retinal examinations; Dr Macpherson Mallewa and the nurses of the Pediatric Department Research Ward, Queen Elizabeth Central Hospital (Blantyre, Malawi), for caring for the patients; Dr Gabriela Czanner of the Biostatistics Department, University of Liverpool (Liverpool, United Kingdom), for assistance with statistical analysis; Dr Richard Carr of the Pathology Laboratory, South Warwickshire General Hospitals NHS Trust (Warwick, United Kingdom), for his support with parasite stage evaluation in histological sections; Simon Biddolph, Thomas Whitehead, and Duaha Ghafouri of the Royal Liverpool University Hospital and University of Liverpool and laboratory technologists at Vancouver General Hospital (Vancouver, Canada), for assistance with histopathological quantitative analysis (see data analysis in [Supplementary Materials](#)); and Dr Yalin Zheng and Man Ting Kwong, for clinical photographic montages.

V. B. and D. A. M. performed the histopathological experiments on ocular and brain tissues, respectively. V. B., P. S. H., A. G. C., N. A. V. B., and S. P. H. conceived and designed the experiments. V. B. and P. S. H. analyzed the data. V. B., P. S. H., V. A. W., D. A. M., N. A. V. B., and S. P. H. contributed to reagents, materials, and/or analysis tools. V. B. wrote the first draft of the manuscript. V. B., P. S. H., A. G. C., V. A. W., D. A. M., N. A. V. B., I. J. C. M., S. K., T. E. T., M. E. M., and S. P. H. contributed to the writing and agreed with manuscript results and conclusions.

Disclaimer. The funders had no role in study design, data collection and analysis, decision to publish, or preparation of the manuscript.

Financial support. This work was supported by the Wellcome Trust (grant 092668/Z/10/Z to S. P. H., grant 084679/Z/08/Z, and grant 074125 to M. E. M.) and the National Institutes of Health (grant 5R01AI034969-11 to T. E. T.), the last two for The Blantyre Autopsy Study (access to ocular and brain specimens).

Potential conflicts of interest. All authors: No reported conflicts.

All authors have submitted the ICMJE Form for Disclosure of Potential Conflicts of Interest. Conflicts that the editors consider relevant to the content of the manuscript have been disclosed.

References

- Newton CR, Taylor TE, Whitten RO. Pathophysiology of fatal falciparum malaria in African children. *Am J Trop Med Hyg* **1998**; 58:673–83.
- Taylor TE, Fu WJ, Carr RA, et al. Differentiating the pathologies of cerebral malaria by postmortem parasite counts. *Nat Med* **2004**; 10: 143–5.
- Hero M, Harding SP, Riva CE, Winstanley PA, Peshu N, Marsh K. Photographic and angiographic characterization of the retina of Kenyan children with severe malaria. *Arch Ophthalmol* **1997**; 115: 997–1003.
- Maccormick IJ, Beare NA, Taylor TE, et al. Cerebral malaria in children: using the retina to study the brain. *Brain* **2014**; 137(Pt 8):2119–42.
- Essuman VA, Ntim-Amponsah CT, Astrup BS, et al. Retinopathy in severe malaria in Ghanaian children—overlap between fundus changes in cerebral and non-cerebral malaria. *Malar J* **2010**; 9:232.
- Harding SP, Lewallen S, Beare NA, Smith A, Taylor TE, Molyneux ME. Classifying and grading retinal signs in severe malaria. *Trop Doct* **2006**; 36(suppl 1):1–13.
- Beare NA, Southern C, Chalira C, Taylor TE, Molyneux ME, Harding SP. Prognostic significance and course of retinopathy in children with severe malaria. *Arch Ophthalmol* **2004**; 122:1141–7.
- White VA, Lewallen S, Beare N, Kayira K, Carr RA, Taylor TE. Correlation of retinal haemorrhages with brain haemorrhages in children dying of cerebral malaria in Malawi. *Trans R Soc Trop Med Hyg* **2001**; 95:618–21.
- Bannister L, Mitchell G. The ins, outs and roundabouts of malaria. *Trends Parasitol* **2003**; 19:209–13.
- Grau GE, Craig AG. Cerebral malaria pathogenesis: revisiting parasite and host contributions. *Future Microbiol* **2012**; 7:291–302.
- Brown H, Rogerson S, Taylor T, et al. Blood-brain barrier function in cerebral malaria in Malawian children. *Am J Trop Med Hyg* **2001**; 64:207–13.
- Hempelmann E, Motta C, Hughes R, Ward SA, Bray PG. *Plasmodium falciparum*: sacrificing membrane to grow crystals? *Trends Parasitol* **2003**; 19:23–6.
- Silamut K, Phu NH, Whitty C, et al. A quantitative analysis of the microvascular sequestration of malaria parasites in the human brain. *Am J Pathol* **1999**; 155:395–410.
- Armah H, Dodoo AK, Wiredu EK, et al. High-level cerebellar expression of cytokines and adhesion molecules in fatal, paediatric, cerebral malaria. *Ann Trop Med Parasitol* **2005**; 99:629–47.
- Dorovini-Zis K, Schmidt K, Huynh H, et al. The neuropathology of fatal cerebral malaria in malawian children. *Am J Pathol* **2011**; 178: 2146–58.
- Milner DA, Valim C, Carr RA, et al. A histological method for quantifying *Plasmodium falciparum* in the brain in fatal paediatric cerebral malaria. *Malar J* **2013**; 12:191.
- Nguansangiam S, Day NP, Hien TT, et al. A quantitative ultrastructural study of renal pathology in fatal *Plasmodium falciparum* malaria. *Trop Med Int Health* **2007**; 12:1037–50.
- White NJ, Turner GD, Day NP, Dondorp AM. Lethal malaria: Marchiafava and Bignami were right. *J Infect Dis* **2013**; 208:192–8.
- Ponsford MJ, Medana IM, Prapansilp P, et al. Sequestration and microvascular congestion are associated with coma in human cerebral malaria. *J Infect Dis* **2012**; 205:663–71.
- Maude RJ, Dondorp AM, Abu Sayeed A, Day NP, White NJ, Beare NA. The eye in cerebral malaria: what can it teach us? *Trans R Soc Trop Med Hyg* **2009**; 103:661–4.
- Molyneux ME, Taylor TE, Wirima JJ, Borgstein A. Clinical features and prognostic indicators in paediatric cerebral malaria: a study of 131 comatose Malawian children. *QJM* **1989**; 71:441–59.
- White V, Lewallen S, Beare N, Molyneux M, Taylor T. Retinal pathology of pediatric cerebral malaria in Malawi. *PLoS One* **2009**; 4:e4317.
- Dondorp AM, Pongponratn E, White NJ. Reduced microcirculatory flow in severe falciparum malaria: pathophysiology and electron-microscopic pathology. *Acta Trop* **2004**; 89:309–17.
- Mitchell RN. Hemodynamic disorders, thromboembolism and shock. In Kumar V, Abbas A, Aster J, eds. *Robbins basic pathology*. 9th ed. Philadelphia, Pennsylvania: Elsevier, **2012**:75–98.
- Mathan VI, Penny GR, Mathan MM, Rowley D. Bacterial lipopolysaccharide-induced intestinal microvascular lesions leading to acute diarrhea. *J Clin Invest* **1988**; 82:1714–21.
- Kaul DK, Roth EF Jr, Nagel RL, Howard RJ, Handunnetti SM. Rosetting of *Plasmodium falciparum*-infected red blood cells with uninfected red blood cells enhances microvascular obstruction under flow conditions. *Blood* **1991**; 78:812–9.
- Carlson J, Helmby H, Hill AV, Brewster D, Greenwood BM, Wahlgren M. Human cerebral malaria: association with erythrocyte rosetting and lack of anti-rosetting antibodies. *Lancet* **1990**; 336:1457–60.
- Moxon CA, Wassmer SC, Milner DA, et al. Loss of endothelial protein C receptors links coagulation and inflammation to parasite sequestration in cerebral malaria in African children. *Blood* **2013**; 122:842–51.
- Popel AS, Johnson PC. Microcirculation and hemorheology. *Ann Rev Fluid Mech* **2005**; 37:43–69.