



Sensitivity and Specificity of Cardiac Tissue Discrimination Using Fiber-Optics Confocal Microscopy

Citation

Huang, Chao, Frank B. Sachse, Robert W. Hitchcock, and Aditya K. Kaza. 2016. "Sensitivity and Specificity of Cardiac Tissue Discrimination Using Fiber-Optics Confocal Microscopy." PLoS ONE 11 (1): e0147667. doi:10.1371/journal.pone.0147667. <http://dx.doi.org/10.1371/journal.pone.0147667>.

Published Version

doi:10.1371/journal.pone.0147667

Permanent link

<http://nrs.harvard.edu/urn-3:HUL.InstRepos:25658401>

Terms of Use

This article was downloaded from Harvard University's DASH repository, and is made available under the terms and conditions applicable to Other Posted Material, as set forth at <http://nrs.harvard.edu/urn-3:HUL.InstRepos:dash.current.terms-of-use#LAA>

Share Your Story

The Harvard community has made this article openly available.
Please share how this access benefits you. [Submit a story](#).

[Accessibility](#)

RESEARCH ARTICLE

Sensitivity and Specificity of Cardiac Tissue Discrimination Using Fiber-Optics Confocal Microscopy

Chao Huang¹, Frank B. Sachse^{1,2}, Robert W. Hitchcock¹, Aditya K. Kaza^{1,3*}

1 Department of Bioengineering, University of Utah, Salt Lake City, Utah, United States of America, **2** Nora Eccles Harrison Cardiovascular Research and Training Institute, University of Utah, Salt Lake City, Utah, United States of America, **3** Department of Cardiac Surgery, Boston Children's Hospital and Harvard Medical School, Boston, Massachusetts, United States of America

* Aditya.Kaza@cardio.chboston.org



OPEN ACCESS

Citation: Huang C, Sachse FB, Hitchcock RW, Kaza AK (2016) Sensitivity and Specificity of Cardiac Tissue Discrimination Using Fiber-Optics Confocal Microscopy. PLoS ONE 11(1): e0147667. doi:10.1371/journal.pone.0147667

Editor: Jing Ai, Harbin Medical University, CHINA

Received: June 4, 2015

Accepted: January 6, 2016

Published: January 25, 2016

Copyright: © 2016 Huang et al. This is an open access article distributed under the terms of the [Creative Commons Attribution License](http://creativecommons.org/licenses/by/4.0/), which permits unrestricted use, distribution, and reproduction in any medium, provided the original author and source are credited.

Data Availability Statement: Data has been deposited with The Cell: An Image Library (<http://www.cellimagelibrary.org/groups/48351>), Cell Image Library accession numbers (CIL): 48351, 48302-48306.

Funding: This research was supported by the US National Institutes of Health (R21 HL108099), the Nora Eccles Treadwell Foundation, and the Utah Science Technology and Research initiative. The funders had no role in study design, data collection and analysis, decision to publish, or preparation of the manuscript.

Abstract

Disturbances of the cardiac conduction system constitute a major risk after surgical repair of complex cases of congenital heart disease. Intraoperative identification of the conduction system may reduce the incidence of these disturbances. We previously developed an approach to identify cardiac tissue types using fiber-optics confocal microscopy and extracellular fluorophores. Here, we applied this approach to investigate sensitivity and specificity of human and automated classification in discriminating images of atrial working myocardium and specialized tissue of the conduction system. Two-dimensional image sequences from atrial working myocardium and nodal tissue of isolated perfused rodent hearts were acquired using a fiber-optics confocal microscope (Leica FCM1000). We compared two methods for local application of extracellular fluorophores: topical via pipette and with a dye carrier. Eight blinded examiners evaluated 162 randomly selected images of atrial working myocardium ($n = 81$) and nodal tissue ($n = 81$). In addition, we evaluated the images using automated classification. Blinded examiners achieved a sensitivity and specificity of $99.2 \pm 0.3\%$ and $98.0 \pm 0.7\%$, respectively, with the dye carrier method of dye application. Sensitivity and specificity was similar for dye application via a pipette ($99.2 \pm 0.3\%$ and $94.0 \pm 2.4\%$, respectively). Sensitivity and specificity for automated methods of tissue discrimination were similarly high. Human and automated classification achieved high sensitivity and specificity in discriminating atrial working myocardium and nodal tissue. We suggest that our findings facilitate clinical translation of fiber-optics confocal microscopy as an intraoperative imaging modality to reduce the incidence of conduction disturbances during surgical correction of congenital heart disease.

Introduction

Congenital heart disease is the most common birth defect, which affects approximately 1% of all live births [1]. The main treatment modality is surgical repair. Tremendous progress was

Competing Interests: The authors have read the journal's policy and have the following competing interest: patents related to FCM imaging of tissues (WO2013109957A1 & WO2010016885A1, University of Utah Research Foundation).

made over the past half century to lower the incidence of conduction disturbances following surgical repair of congenital heart defects. The primary therapeutic intervention in treating persistent conduction disturbances is permanent pacemaker implantation. Improved understanding of the anatomy of the conduction system and advances in surgical techniques have reduced the incidence of disturbances after repair of some common congenital lesions such as ventricular septal defect from greater than 10% to 1–3% [2–4]. However, repair of complex cardiac malformations including abnormally related great arteries, atrioventricular discordance and single ventricle physiology are still associated with high incidence of permanent pacemaker implantation. For instance, the incidence is 41–45% after repair of congenitally corrected transposition of the great arteries [5, 6].

Currently, in order to prevent conduction disturbances, surgeons rely on anatomical landmarks to approximate the location of the cardiac conduction system. In complex cardiac malformations where the location of these specialized tissues is distorted, the established approach may not be able to localize the conduction tissue [7, 8]. With an increasing prevalence of complex cardiac malformations [9], and therefore increasing occurrence of surgical correction for these less common malformations, a more reliable and accurate intraoperative method for localizing the conduction system is indicated. There have been previous attempts at electrophysiological identification of the conduction system during open heart surgery [8, 10]. However, the reliance on atrial pacing to achieve reliable recordings without arrhythmias limited the application of these electrophysiology-based localization techniques.

Fiber-optics confocal microscopy (FCM) allows for real-time imaging of cellular and sub-cellular features up to 100 μm below the specimen's surface. Current clinical applications of FCM include imaging of tissues in gastrointestinal [11], respiratory [12] and urinary [13] system. We recently introduced approaches based on FCM and local delivery of extracellular fluorophores for imaging in the living heart [14, 15]. In these studies we demonstrated feasibility of these approaches for cardiac tissue discrimination in the living heart of a rodent model, as well as in the fixed human fetal and pediatric heart. In particular, we were able to discriminate the specialized tissue of the conduction system in the sinoatrial node (SAN) and atrioventricular node (AVN) from atrial working myocardium (AWM) based on the spatial arrangement of the extracellular space. We found that AWM, which consists of highly aligned myocytes, presented extracellular space that had a regular striated arrangement. In contrast, nodal tissue presented an irregular reticular arrangement of the extracellular space. Furthermore, in these studies we evaluated several extracellular fluorophores, as well as local and systemic approaches for delivery of these fluorophores. Our studies suggest that AWM and nodal tissue can be identified based on their characteristic microstructural arrangement regardless of the abovementioned fluorophores or delivery approach.

In this study, we investigated the performance of human and automated classification systems in discriminating images of AWM and specialized tissue of the conduction system acquired. We assessed the performance of these classification systems based on measures of sensitivity and specificity [16]. We defined sensitivity, which is the true positive rate of a classification system, as the proportion of AWM images correctly identified as such. Similarly, we defined specificity, which describes the true negative rate, as the proportion of specialized tissue images correctly identified as specialized tissue of the conduction system. Our hypothesis is that human and automated tissue classification can discriminate FCM images of AWM and specialized tissue of the conduction system with high sensitivity and specificity. For this purpose, we used conventional three-dimensional laser-scanning confocal microscopy, FCM, and two methods for local delivery of extracellular fluorophores to acquire images from AWM and nodal tissue from the SAN and AVN. Spatial regularity of the extracellular space in the images of AWM and nodal tissue was measured using texture analysis. We performed receiver

operating characteristic (ROC) analysis to compare sensitivity versus specificity across a range of spatial regularity thresholds measured over three image sets [17]. From the ROC analysis of the distributions of spatial regularity, we determined optimal cutoff values used in automated tissue classification. Subsequently, we evaluated the sensitivity and specificity of blinded human examiners, as well as automated classification based on optimal cutoff values in discriminating a set of randomly selected images of AWM and nodal tissue.

Materials and Methods

Heart Tissue Preparations

Animal procedures were approved by the University of Utah Institutional Care and Use Committee and followed the guidelines of the National Institutes of Health Guide for the Care and Use of Laboratory Animals. Human studies were reviewed and approved for exemption by the institutional review board at the University of Utah. Details on the preparation and fluorescent labeling of fixed tissue samples from rodent, neonatal lamb, and human hearts are provided in the [S1 Appendix](#). In particular, fixed tissue samples were fluorescently labeled with wheat germ agglutinin (WGA) to visualize constituents of the extracellular space, the outer membrane of cells and the tissue microstructure [18, 19]. Furthermore, fixed tissue samples from rodent were also immunolabeled with antihyperpolarization-activated cyclic nucleotide-gated potassium channel 4 (HCN4) to detect cells of the conduction system [20, 21].

Imaging of Fluorescently Labeled Fixed Tissue

Fluorescently labeled fixed tissue preparations from rodent, neonatal lamb, and human were imaged using conventional confocal microscopy based on established methods [14, 22] and outlined in the [S1 Appendix](#). Representative cross-sections through image stacks from fixed rodent tissue preparations are presented in [Fig 1](#). These image stacks were acquired from the epicardial surface into the subepicardial AWM ([Fig 1A and 1B](#)) and SAN ([Fig 1C and 1D](#)) tissue labeled with WGA ([Fig 1A and 1C](#)) and anti-HCN4 ([Fig 1B and 1D](#)). All acquired high magnification image stacks using conventional confocal microscopy were indexed based on anatomical origin of the imaged tissue region, i.e. AWM or nodal tissue and stored. A particular set of images (referred to as CCM images) from indexed image stacks acquired using conventional confocal microscopy of WGA-labeled rodent tissues were stored for subsequent image analysis. Additionally, we acquired anatomical overviews of the right atrium from fixed rodent hearts labeled with WGA and anti-HCN4. A representative anatomical overview of the HCN4 distribution in the partial right atrium of rodent is presented in [S1 Fig](#).

FCM Imaging of the Living Heart

In addition to conventional confocal microscopy of fixed tissue preparations, we performed FCM on Langendorff-perfused arrested hearts from rodent and neonatal lamb. Our experimental conditions reproduced cardioplegic arrest commonly required for pediatric heart surgery. Two-dimensional image sequences were acquired using a FCM system (FCM 1000; Leica Microsystems GmbH, Wetzlar, Germany) and two methods for local delivery of fluorescent dye [14, 15].

The first method was based on topical application of fluorescent dye via pipette to AWM, SAN and AVN tissue regions of perfused rodent and neonatal lamb hearts. The fluorescent dye solution consisted of 3 or 10 kDa dextran conjugated to Alexa Fluor 488 (Invitrogen, Carlsbad, CA, 1:8) dissolved in Tyrode's solution to a final concentration of 125 $\mu\text{g/mL}$. Following dye delivery, tissue regions were imaged using the FCM system equipped with a custom fiber-optics

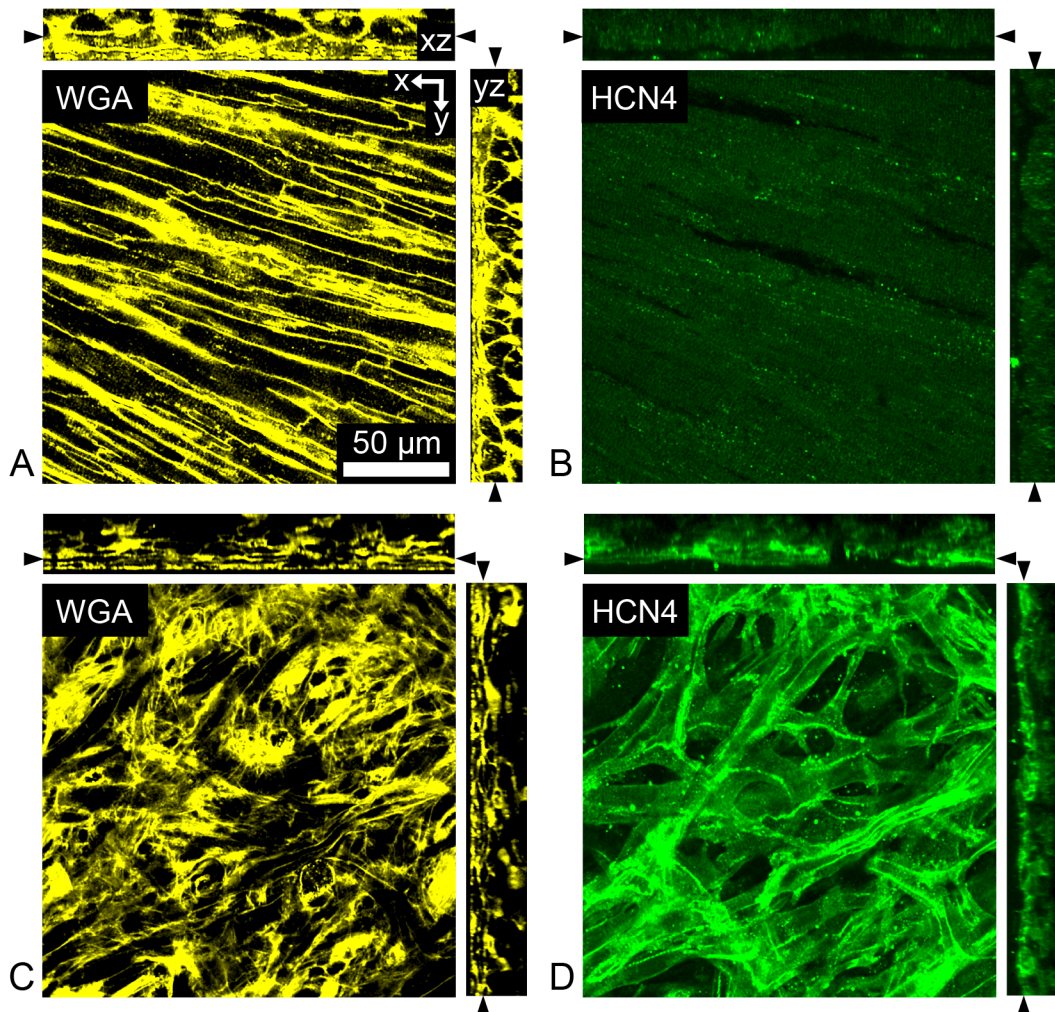

Fig 1. Laser-scanning confocal images of fixed rodent tissue preparations. Cross-section through image stacks of (A,B) atrial working myocardium and (C,D) sinoatrial node tissue. Preparations were fluorescently labeled with (A,C) wheat germ agglutinin to visualize constituents of the extracellular space, the outer membrane of cells and the tissue microstructure. Preparations were also immunofluorescently labeled with (B,D) anti-hyperpolarization-activated cyclic nucleotide-gated potassium channel 4 to detect cells of the conduction system.

doi:10.1371/journal.pone.0147667.g001

microprobe having a numeric aperture of 0.8 (UltraMiniO; Mauna Kea Technologies, Paris, France). Two-dimensional image sequences were acquired at a lateral resolution (xy dimensions) of $1.8 \mu\text{m}$, optical sectioning (z) of $10 \mu\text{m}$, xy field of view of 169 by $120 \mu\text{m}$, frame rate of 12 Hz , and z -scan range of $50 \mu\text{m}$. Images from rodent acquired with this topical method of dye delivery are subsequently referred to as $\text{FCM}_{\text{topical}}$ images

Rodent hearts were also imaged using FCM and a method of local dye delivery based on a dye carrier affixed to the tip of the FCM imaging microprobe. Dye carriers were fabricated according to a recently described method [15] and loaded for 15 min with fluorescent dye, sodium fluorescein [Fluorescein® (fluorescein injection, USP) 10% ; Alcon, Fort Worth, TX, US; $1:1000$]. Images from AWM, SAN, and AVN regions of perfused rodent hearts were acquired using this method with a custom fiber-optics microprobe having a numeric aperture of 0.8 (UltraMiniOWD30; Mauna Kea Technologies) at a lateral resolution (xy) of $1.4 \mu\text{m}$, optical sectioning (z) of $7 \mu\text{m}$, xy field of view of 186 by $130 \mu\text{m}$, frame rate of 12 Hz , and a z -scan range of $26 \mu\text{m}$. Images from rodent acquired with the dye carrier method are subsequently

referred to as FCM_{carrier} images. FCM_{topical} and FCM_{carrier} images were indexed based on anatomical origin, i.e. AWM or nodal, and stored for subsequent image analysis.

Image Analysis

We characterized the spatial regularity of the extracellular space in CCM, FCM_{topical}, and FCM_{carrier} images using two methods of image texture analysis. A detailed description of the characterization is provided in the [S1 Appendix](#). The characterization allowed us to quantitatively measure the spatial regularity, denoted as I_{15} , in all CCM, FCM_{topical}, and FCM_{carrier} images using both methods of texture analysis. We subsequently developed automated classification systems based on the I_{15} distribution of these image sets. In our classification scheme we defined true positive and true negative outcomes as AWM correctly classified as AWM and nodal images correctly classified as nodal, respectively.

Automated classification of tissue images. We evaluated automated methods for classification of AWM and nodal images based on texture analysis. We mapped I_{15} values calculated from both Fourier and second order moment analyses of CCM, FCM_{topical}, and FCM_{carrier} images to ROC curves. ROC curves were obtained using the “percurve” function of the MATLAB (The Mathworks Inc, Natick, MA) Statistics Toolbox. In addition, for each ROC curve, we calculated an optimal cutoff value, which maximizes the product of sensitivity and specificity and therefore minimizes both the false-positives and false-negative cases. In calculation of the optimal cutoff values, additional weight was given for the misclassification of negative results. We defined false positives (i.e., nodal misclassified as AWM) two times as costly as false negatives (i.e., AWM misclassified as nodal). Eight-one images from CCM, FCM_{topical}, and FCM_{carrier} were randomly selected and classified as either AWM or nodal images using automated methods based on these optimal cutoff values. The sensitivity and specificity of these automated methods in discriminating these cardiac tissue types was determined from these classifications.

Human examiner classification of tissue images. Eight human examiners reviewed the set of CCM, FCM_{topical}, and FCM_{carrier} images previously classified by automated methods. The examiners were asked to classify the images as AWM or nodal following a 5 min training phase. Training consisted of a slide presentation of previously indexed images of AWM and nodal tissue that illustrated microstructural features indicative of each tissue type. Examiners were blinded to the classification of the images. Sensitivity and specificity of these examiners in discriminating AWM and nodal images was determined from these classifications. The previously defined classification scheme for a true positive and true negative outcome was used in determining the sensitivity and specificity.

Results

Microscopic Imaging of Cardiac Tissue Microstructure

The neonatal lamb is a common animal model used to study pediatric cardiac diseases. We thus studied the microstructural arrangement of the AWM and nodal tissue in this model. Conventional confocal microscopic imaging of fixed neonatal lamb preparations labeled with WGA are presented in [Fig 2A and 2B](#). The anatomical location of the SAN and AVN in this species is grossly similar as in other mammals including rodent and human. The microstructure of the extracellular space within AWM in neonatal lamb was characterized by a regular striated arrangement ([Fig 2A](#)). In contrast, the microstructure of the extracellular space found within the AVN was characterized by a heterogeneous, irregular arrangement ([Fig 2B](#)). The same microstructural features have been previously observed by us in both rodent and human

Fig 2. Laser-scanning confocal images of neonatal ovine and human tissue preparations. Cross-section through image stacks of fixed (A,B) neonatal lamb and (C,D) human tissue preparations labeled with wheat germ agglutinin. (A,C) Image stacks acquired from the epicardial surface into the subepicardial atrial working myocardium. (B,D) Image stacks acquired from the endocardial surface into the subendocardial atrioventricular node tissue.

doi:10.1371/journal.pone.0147667.g002

[14]. For comparison, we present example cross-sections through image stacks of fixed human tissue in Fig 2C and 2D.

In Fig 3 we present FCM images from rodent (Fig 3A and 3B) and neonatal lamb (Fig 3C and 3D) of AWM (Fig 3A and 3C) and AVN (Fig 3B and 3D) acquired after topical application of dextran-Alexa Fluor 488. Similar microstructural features are apparent in these images as described above for conventional confocal microscopy.

Analyses of Cardiac Tissue Microstructure from FCM Images

Image stacks and sequences of AWM, SAN and AVN regions from rodent were acquired using conventional confocal microscopy, FCM and two methods for fluorescent dye delivery. The resulting images, CCM, FCM_{topical}, and FCM_{carrier}, were indexed based on anatomical origin of imaged region, stored (see Data Availability Statement) and subsequently analyzed using texture analysis. In our analysis, we extracted features of the microstructural arrangement from the extracellular space within these images, in particular the spatial regularity. We then mapped

Fig 3. Fiber-optics confocal microscopy of the living arrested heart. Example fiber-optics confocal microscopy images from (A,B) rodent and (C,D) neonatal lamb. Images were acquired using a UltraMiniO imaging microprobe after topical administration of dextran-Alexa Fluor 488 via pipette to a region of (A,C) atrial working myocardium and (B,D) sinoatrial node. Note that the applied fiber-optics confocal microscope yields images of lower spatial resolution than state-of-the-art laser-scanning confocal microscopes (Fig 1).

doi:10.1371/journal.pone.0147667.g003

the spatial regularity to a simple score denoted as I_{15} . Analysis of ROC curves generated from these I_{15} values allowed us to determine optimal cutoff values for automated classification. In Fig 4 we present histograms and ROC curves of I_{15} for CCM (Fig 4A–4C), FCM_{topical} (Fig 4D–4F), and FCM_{carrier} (Fig 4G–4I) images for both Fourier and image moment based texture analysis. We observed a characteristic bimodal distribution of I_{15} regardless of the method of texture analysis or imaging approach. The distributions coincided distinctively with indexed anatomical regions. I_{15} values derived from nodal and AWM images were distributed around the lower and higher maxima, respectively. The ROC curves were obtained by varying the decision threshold between the minimum and the maximum I_{15} of CCM (Fig 4C), FCM_{topical} (Fig 4F), and FCM_{carrier} (Fig 4I) images calculated from Fourier (green dotted line) and image moment (solid red line) analysis. The inset within the ROC curves shows a magnified view of the curve closest to the region of perfect classification. The inset also shows optimal cutoff values for CCM, FCM_{topical}, and FCM_{carrier} images based on Fourier and image moment analysis. The optimal cutoff value was calculated based on minimizing the distance between the ROC curve and the upper left corner of the plot with the addition of a weighting factor based on the misclassification cost of AWM and nodal images. Details on the ROC analysis are presented in S1 Table, including sample sizes as well as the sensitivity and specificity for each optimal cutoff value.

Evaluation of Human and Automated Classification

In a last set of experiments we evaluated the performance of human and automated classification systems in discriminating AWM and nodal images. A random set of 81 AWM and 81

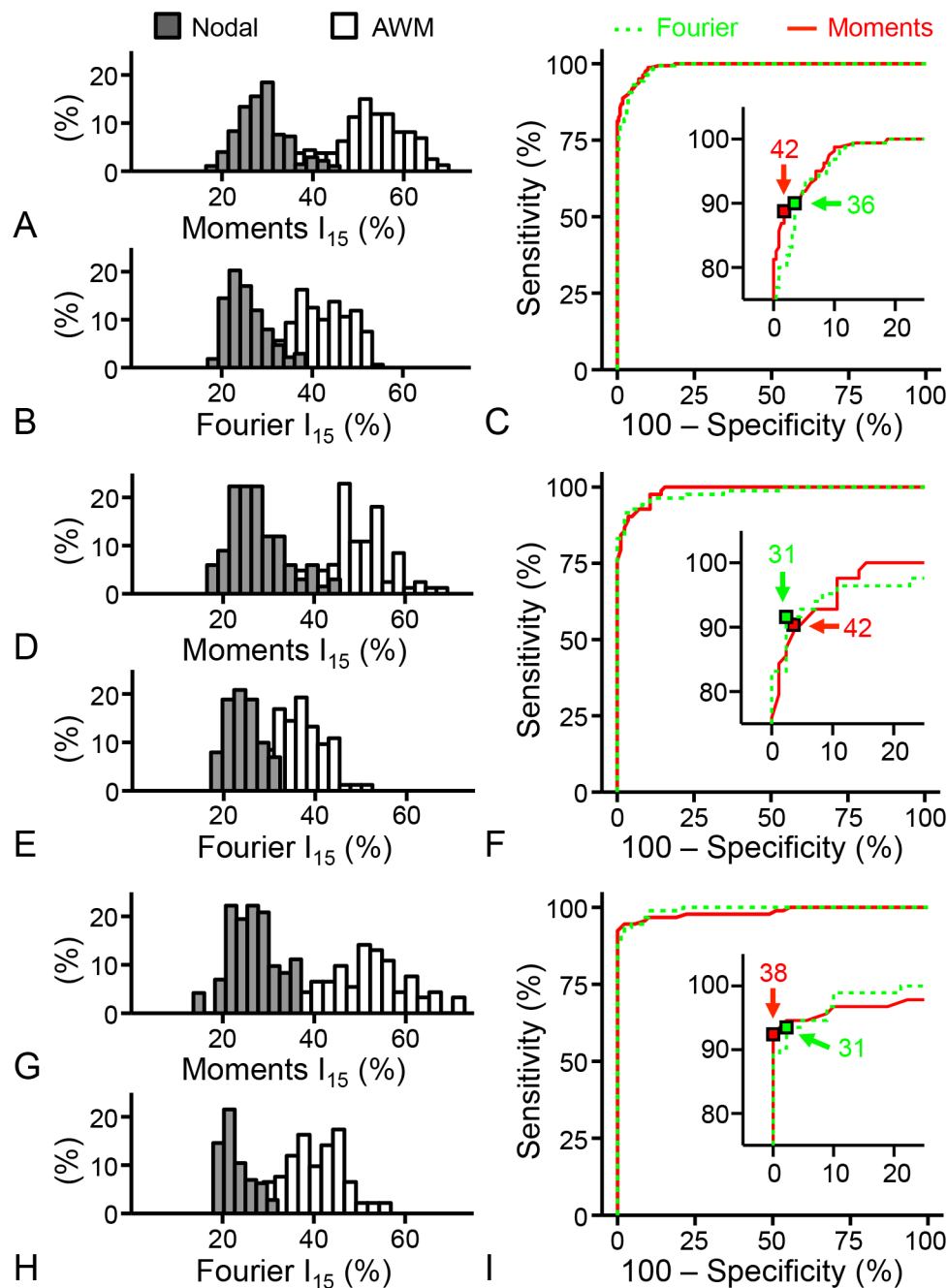

Fig 4. Receiver operating characteristic analysis of indexed image sets. Histograms and receiver operating characteristic curves of I_{15} for (A-C) CCM, (D-F) $FCM_{topical}$ and (G-I) $FCM_{carrier}$ images based on Fourier (green dotted line) and image moment (red solid line) texture analysis. A bimodal I_{15} distribution was observed with indexed nodal (filled histogram) and atrial working myocardium (AWM, unfilled histogram) images grouped around lower and higher maxima, respectively. Inset within ROC curves show a magnified view of the curve closest to the region of perfect classification (upper left corner). Optimal cut-off values from Fourier (green square) and image moment (red square) texture analysis of the (C) CCM, (F) $FCM_{topical}$ and (I) $FCM_{carrier}$ images are shown in the insets.

doi:10.1371/journal.pone.0147667.g004

nodal images from each of the CCM, $FCM_{topical}$, and $FCM_{carrier}$ image sets were evaluated by 8 human examiners. Preceding the evaluation, the examiners were trained to identify hallmark

Table 1. Summary of Human and Automated Classification of Confocal Images.

Images	Examiner (n = 8)		Fourier		Moments	
	SEN	SPE	SEN	SPE	SEN	SPE
	% \pm SE		%		%	
CCM	100.0 \pm 0.0	87.5 \pm 3.3	100.0	95.1	100.0	88.9
FCM _{topical}	99.2 \pm 0.3	94.0 \pm 2.4	98.8	91.4	98.8	91.4
FCM _{carrier}	99.2 \pm 0.3	98.0 \pm 0.7	97.5	95.1	100.0	92.6

CCM, conventional confocal microscopy; FCM, fiber-optics confocal microscopy; SE, standard error; SEN, sensitivity; SPE, specificity.

doi:10.1371/journal.pone.0147667.t001

features in the microstructural arrangement of the extracellular space that allowed for AWM and nodal identification. In addition, the same set of images was evaluated by automated classification systems based on optimal cutoff values from ROC curves and two methods of image texture analysis described above. The sensitivity and specificity of human and automated classification systems in discriminating AWM and nodal images are shown in [Table 1](#). Human examiner results are presented as mean \pm standard error. We achieved a sensitivity of 99.2% \pm 0.3 and specificity of 98.0% \pm 0.7 in human examiner evaluation of FCM_{carrier} images. FCM_{carrier} images were acquired using the dye carrier method of fluorescent dye delivery. Approximately 1 AWM image was misclassified as nodal (false negative) and approximately 2 nodal images were misclassified as AWM (false positive) from the 81 AWM and 81 nodal images classified. In comparison, human examiners misclassified approximately 1 AWM (99.2% \pm 0.3 sensitivity) and 5 nodal (94.0% \pm 2.4 specificity) images in evaluating images acquired using dye application via pipette (FCM_{topical}). A comprehensive summary of the sensitivity and specificity for each human examiner and each image set evaluated is presented in [S2 Table](#). Sensitivity and specificity for the automated method of classification based on Fourier analysis was 97.5% and 95.1%, respectively for the FCM_{carrier} images. In this case, approximately 2 AWM and 4 nodal images were misclassified from the total 162 FCM_{carrier} images. In comparison, sensitivity and specificity of automated classification based on image moments was 100% (0 AWM images misclassified) and 92.6% (6 nodal images misclassified), respectively.

Discussion

Our studies provide evidence that human examiners can discriminate images of AWM and nodal tissue acquired using FCM with extremely high sensitivity and specificity. We also found that automated classification systems were similarly effective at discriminating these cardiac tissue types as human examiners. These results suggest that automated classification has potential to support intraoperative FCM discrimination of AWM and nodal tissue. Furthermore, the sensitivity and specificity of both human and automated classification were similar in discriminating CCM, FCM_{topical}, and FCM_{carrier} ([Table 1](#)). This suggests that differences in the imaging approach such as method of fluorescent dye delivery, imaging modality, type of fluorescent or optical properties of the imaging probe have only marginal effects on the reliability of human and automated tissue discrimination. However, human examiners achieved the highest specificity in discriminating FCM_{carrier} images resulting in only approximately 2 misclassifications of nodal images as AWM images compared to approximately 4–11 nodal misclassifications by the other classifications performed ([Table 1](#)). This result is important in the context of pediatric open heart surgery as we are biased towards reducing the number of nodal rather than AWM misclassifications.

We showed previously that the approach based on sodium fluorescein and dye delivery via carrier is more appropriate for clinical applications of FCM, in particular for translation of FCM for pediatric open heart surgery [15]. This approach was used to acquire FCM_{carrier} images. In contrast to dextran-Alexa Four 488, the toxicity of sodium fluorescein has been extensively studied [23–26]. In particular, sodium fluorescein is a Food and Drug Administration class IIa drug and approved for use in ophthalmic angiography. We also demonstrated that the local dye delivery via carrier was as effective as established systemic dye delivery in visualization of the microstructural arrangement of tissue. However, local dye delivery using a dye carrier required a lower amount of dye than systemic delivery. To obtain FCM images of sufficient quality over an 8 min imaging session required approximately 4.1 and 240 μg of fluorescent dye using local and systemic dye delivery methods, respectively. The lower amount of dye required would make local dye delivery more preferable than systemic methods in the clinical environment.

Our study revealed that the microstructural features of AWM and nodal tissue in neonatal lamb resemble that of rodent and human. A characteristic microstructural feature of AWM in rodent (Figs 1A and 3A), neonatal lamb (Figs 2A and 3C) and human (Fig 2C) is the regularly striated arrangement of the extracellular space. This arrangement is a hallmark of the underlying oriented arrangement of myocytes [27]. In contrast, nodal tissue images from rodent (Figs 1C and 3B), neonatal lamb (Figs 2B and 3D) and human (Fig 2D) were characterized by an irregular, reticular arrangement. We showed previously that an irregular, reticular arrangement is a characteristic microstructural feature of nodal tissue [14]. Our findings in this study support that the microstructural arrangement of AWM and nodal tissue are similar across rodent, human and neonatal lamb. We also found that nodal tissue is located at a depth beneath the tissue surface, which is accessible to FCM imaging. Based on these findings, we suggest that neonatal lamb is an appropriate animal model for investigating the ability of FCM to delineate the conduction system, in particular for applications in pediatric open heart surgery.

Limitations

There are certain limitations associated with FCM such as penetration depth, spatial resolution and its reliance on fluorescent dyes. Current FCM systems can image to a depth of approximately 100 μm at submicrometer resolution. We have shown that up to 50 μm in depth, microstructural features of cardiac tissue types can be discerned to allow for their discrimination, particularly in fetal and infant human hearts (Fig 2C and 2D) [14]. Therefore, we expect that the penetration depth and resolution are sufficient for clinical application of FCM for cardiac tissue discrimination, specifically for pediatric open heart surgery. In addition, recently developed *in vivo* fluorescence imaging systems work at near-infrared wavelengths. These wavelengths will allow higher penetration depth than current imaging systems using wavelengths of visible light [28]. Furthermore, *in vivo* imaging systems based on second-harmonic generation and multi-photon microscopy are rapidly evolving [29, 30]. Beyond increased depth penetration some of these systems do not require application of fluorophores. However, imaging with these systems has only been evaluated in isolated living cells or fixed tissue slices [31–33]. Evaluations in living cardiac tissue using these imaging systems have not yet been performed. However, we note that local dye delivery approaches and automated tissue discrimination methods described in this study can be easily be adapted for emerging *in vivo* imaging technologies.

We investigated automated tissue discrimination methods, which were based on *post hoc* analysis of imaged data. A clinical application of these methods would require processing in near real-time, preferably as the imaging data is being displayed. We believe that real-time automated discrimination is feasible through a combination of parallel processing, algorithm

optimization, and graphics processing units. Medical imaging applications, which are computationally intensive, have seen dramatic improvements in performance by applying these technologies [34].

A further limitation is associated with the use of FCM images acquired from isolated rodent hearts in the evaluation of human and automated tissue discrimination. We expect based on the analysis of the microstructural features in rodent and human performed previously [14] and in this study, that a similarly high sensitivity and specificity of tissue discrimination can be achieved in the neonatal and infant human heart *in situ*.

In conclusion, we demonstrated that human and automated classification systems can achieve high sensitivity and specificity in discriminating images of AWM and nodal tissue acquired using FCM and extracellular fluorophores. We believe that the results of this study will facilitate clinical translation of FCM as an intraoperative imaging modality to reduce the incidence of conduction disturbances during surgical correction of congenital heart disease

Supporting Information

S1 Appendix. Supplemental methods.

(PDF)

S1 Fig. Anatomical overview of the right atrium from fixed rodent heart. The right atrium was labeled with wheat germ agglutinin (yellow) and antihyperpolarization-activated cyclic nucleotide-gated potassium channel 4 (green) to visualize the extracellular space and nodal cells, respectively. Outlined region (blue line) acquired using a 10x objective.

(TIF)

S1 Table. Parameters for ROC analysis.

(TIF)

S2 Table. Comprehensive summary of human and automated tissue classification.

(TIF)

Acknowledgments

We are grateful to Drs. K. Albertine and M. Dahl for their donation of neonatal lamb heart specimens, Mr. L.K. Erickson, PA for his help with human heart specimens, and the examiners for performing the image evaluations in this study. We appreciate the help of Mr. W. Wong for deposition of image data in The Cell: An Image Library.

Author Contributions

Conceived and designed the experiments: RWH CH AKK FBS. Performed the experiments: RWH CH AKK FBS. Analyzed the data: RWH CH AKK FBS. Contributed reagents/materials/analysis tools: RWH CH AKK FBS. Wrote the paper: RWH CH AKK FBS.

References

1. Go AS, Mozaffarian D, Roger VL, Benjamin EJ, Berry JD, Blaha MJ, et al. Heart disease and stroke statistics—2014 update: a report from the American Heart Association. *Circulation*. 2014 Jan 21; 129(3): e28–e292. PMID: [24352519](#). doi: [10.1161/01.cir.0000441139.02102.80](#)
2. Lillehei CW, Sellers RD, Bonnabeau RC, Eliot RS. Chronic Postsurgical Complete Heart Block. With Particular Reference to Prognosis, Management, and a New P-Wave Pacemaker. *J Thorac Cardiovasc Surg*. 1963 Oct; 46:436–56. PMID: [14074450](#).

3. Bonatti V, Agnetti A, Squarcia U. Early and late postoperative complete heart block in pediatric patients submitted to open-heart surgery for congenital heart disease. *Pediatr Med Chir.* 1998 May-Jun; 20(3):181–6. PMID: [9744009](#).
4. Weindling SN, Saul JP, Gamble WJ, Mayer JE Jr, Wessel D, Walsh EP. Duration of complete atrioventricular block after congenital heart disease surgery. *The American Journal of Cardiology.* 1998; 82(4):525–7. PMID: [9723647](#)
5. Bogers AJ, Head SJ, de Jong PL, Witsenburg M, Kappetein AP. Long term follow up after surgery in congenitally corrected transposition of the great arteries with a right ventricle in the systemic circulation. *Journal of cardiothoracic surgery.* 2010; 5:74. PMID: [20920167](#). Pubmed Central PMCID: 2954981. Epub 2010/10/06. eng. doi: [10.1186/1749-8090-5-74](#)
6. Graham TP Jr., Bernard YD, Mellen BG, Celermajer D, Baumgartner H, Cetta F, et al. Long-term outcome in congenitally corrected transposition of the great arteries: a multi-institutional study. *J Am Coll Cardiol.* 2000 Jul; 36(1):255–61. PMID: [10898443](#). Epub 2000/07/18. eng.
7. Anderson RH, Ho SY, Becker AE. The surgical anatomy of the conduction tissues. *Thorax.* 1983 Jun; 38(6):408–20. PMID: [6348996](#). Pubmed Central PMCID: 459576. Epub 1983/06/01. eng.
8. Dick M 2nd, Norwood WI, Chipman C, Castaneda AR. Intraoperative recording of specialized atrioventricular conduction tissue electrograms in 47 patients. *Circulation.* 1979 Jan; 59(1):150–60. PMID: [758107](#).
9. Marelli AJ, Mackie AS, Ionescu-Ittu R, Rahme E, Pilote L. Congenital heart disease in the general population: changing prevalence and age distribution. *Circulation.* 2007 Jan 16; 115(2):163–72. PMID: [17210844](#).
10. Lincoln C, Butler P, Logan-Sinclair R, Anderson RH. A cardiac conduction monitor and probe for intraoperative identification of conduction tissue. *Br Heart J.* 1979 Sep; 42(3):339–44. PMID: [508456](#). Pubmed Central PMCID: 482157.
11. Sharma P, Meining AR, Coron E, Lightdale CJ, Wolfsen HC, Bansal A, et al. Real-time increased detection of neoplastic tissue in Barrett's esophagus with probe-based confocal laser endomicroscopy: final results of an international multicenter, prospective, randomized, controlled trial. *Gastrointest Endosc.* 2011 Sep; 74(3):465–72. PMID: [21741642](#). Pubmed Central PMCID: 3629729. doi: [10.1016/j.gie.2011.04.004](#)
12. Thiberville L, Salaun M, Lachkar S, Dominique S, Moreno-Swirc S, Vever-Bizet C, et al. Human in vivo fluorescence microimaging of the alveolar ducts and sacs during bronchoscopy. *Eur Respir J.* 2009 May; 33(5):974–85. PMID: [19213792](#). doi: [10.1183/09031936.00083708](#)
13. Wu K, Liu JJ, Adams W, Sonn GA, Mach KE, Pan Y, et al. Dynamic real-time microscopy of the urinary tract using confocal laser endomicroscopy. *Urology.* 2011 Jul; 78(1):225–31. PMID: [21601243](#). doi: [10.1016/j.urology.2011.02.057](#)
14. Huang C, Kaza AK, Hitchcock RW, Sachse FB. Identification of nodal tissue in the living heart using rapid scanning fiber-optics confocal microscopy and extracellular fluorophores. *Circulation Cardiovascular imaging.* 2013 Sep 1; 6(5):739–46. PMID: [23811748](#). doi: [10.1161/CIRCIMAGING.112.000121](#)
15. Huang C, Kaza AK, Hitchcock RW, Sachse FB. Local delivery of fluorescent dye for fiber-optics confocal microscopy of the living heart. *Frontiers in physiology.* 2014; 5.
16. Fletcher RH, Fletcher SW. *Clinical Epidemiology: The Essentials*. Lippincott Williams & Wilkins; 2005.
17. Lasko TA, Bhagwat JG, Zou KH, Ohno-Machado L. The use of receiver operating characteristic curves in biomedical informatics. *J Biomed Inform.* 2005 Oct; 38(5):404–15. PMID: [16198999](#).
18. Bhavanandan VP, Katlic AW. The interaction of wheat germ agglutinin with sialoglycoproteins. The role of sialic acid. *J Biol Chem.* 1979 May 25; 254(10):4000–8. PMID: [108267](#). Epub 1979/05/25. eng.
19. Soderstrom KO. Lectin binding to collagen strands in histologic tissue sections. *Histochemistry.* 1987; 87(6):557–60. PMID: [2447040](#). Epub 1987/01/01. eng.
20. Chandler NJ, Greener ID, Tellez JO, Inada S, Musa H, Molenaar P, et al. Molecular architecture of the human sinus node: insights into the function of the cardiac pacemaker. *Circulation.* 2009 Mar 31; 119(12):1562–75. PMID: [19289639](#). Epub 2009/03/18. eng. doi: [10.1161/CIRCULATIONAHA.108.804369](#)
21. Yoo S, Dobrzynski H, Fedorov VV, Xu SZ, Yamanushi TT, Jones SA, et al. Localization of Na⁺ channel isoforms at the atrioventricular junction and atrioventricular node in the rat. *Circulation.* 2006 Sep 26; 114(13):1360–71. PMID: [16966585](#). Epub 2006/09/13. eng.
22. Lackey DP, Carruth ED, Lasher RA, Boenisch J, Sachse FB, Hitchcock RW. Three-dimensional modeling and quantitative analysis of gap junction distributions in cardiac tissue. *Ann Biomed Eng.* 2011 Nov; 39(11):2683–94. PMID: [21822740](#). Epub 2011/08/09. eng. doi: [10.1007/s10439-011-0369-3](#)
23. Kwiterovich KA, Maguire MG, Murphy RP, Schachat AP, Bressler NM, Bressler SB, et al. Frequency of adverse systemic reactions after fluorescein angiography. Results of a prospective study. *Ophthalmology.* 1991 Jul; 98(7):1139–42. PMID: [1891225](#).

24. Kwan AS, Barry C, McAllister IL, Constable I. Fluorescein angiography and adverse drug reactions revisited: the Lions Eye experience. *Clinical & experimental ophthalmology*. 2006 Jan-Feb; 34(1):33–8. PMID: [16451256](#).
25. Wallace MB, Meining A, Canto MI, Fockens P, Miehlke S, Roesch T, et al. The safety of intravenous fluorescein for confocal laser endomicroscopy in the gastrointestinal tract. *Aliment Pharmacol Ther*. 2010 Mar; 31(5):548–52. PMID: [20002025](#). doi: [10.1111/j.1365-2036.2009.04207.x](#)
26. Alford R, Simpson HM, Duberman J, Hill GC, Ogawa M, Regino C, et al. Toxicity of organic fluorophores used in molecular imaging: literature review. *Mol Imaging*. 2009 Dec; 8(6):341–54. PMID: [20003892](#). Epub 2009/12/17. eng.
27. Camelliti P, McCulloch AD, Kohl P. Microstructured cocultures of cardiac myocytes and fibroblasts: a two-dimensional in vitro model of cardiac tissue. *Microscopy and microanalysis: the official journal of Microscopy Society of America, Microbeam Analysis Society, Microscopical Society of Canada*. 2005 Jun; 11(3):249–59. PMID: [16060978](#).
28. Hong G, Lee JC, Robinson JT, Raaz U, Xie L, Huang NF, et al. Multifunctional in vivo vascular imaging using near-infrared II fluorescence. *Nat Med*. 2012 Dec; 18(12):1841–6. PMID: [23160236](#). Pubmed Central PMCID: 3595196. doi: [10.1038/nm.2995](#)
29. Diaspro A. Confocal and two-photon microscopy: foundations, applications, and advances. New York: Wiley-Liss; 2002.
30. Yicong W, Li X. Two-photon Fluorescence Endomicroscopy. 2010. In: *Advances in Lasers and Electro Optics* [Internet]. InTech. Available: <http://www.intechopen.com/articles/show/title/two-photon-fluorescence-endomicroscopy>.
31. Liu G, Chen Z. Fiber-based combined optical coherence and multiphoton endomicroscopy. *J Biomed Opt*. 2011 Mar; 16(3):036010. PMID: [21456873](#). Pubmed Central PMCID: 3188604. doi: [10.1117/1.3555180](#)
32. Wallace SJ, Morrison JL, Botting KJ, Kee TW. Second-harmonic generation and two-photon-excited autofluorescence microscopy of cardiomyocytes: quantification of cell volume and myosin filaments. *J Biomed Opt*. 2008 Nov-Dec; 13(6):064018. PMID: [19123664](#). doi: [10.1117/1.3027970](#)
33. Hoy CL, Durr NJ, Chen P, Piyawattanametha W, Ra H, Solgaard O, et al. Miniaturized probe for femto-second laser microsurgery and two-photon imaging. *Optics express*. 2008 Jun 23; 16(13):9996–10005. PMID: [18575570](#). Pubmed Central PMCID: 3143712.
34. Zhou H, Lange K, Suchard MA. Graphics Processing Units and High-Dimensional Optimization. *Statistical science: a review journal of the Institute of Mathematical Statistics*. 2010 Aug 1; 25(3):311–24. PMID: [21847315](#). Pubmed Central PMCID: 3155776.