



“Fork and bracket” syndrome expands the spectrum of SBF1-related sensory motor polyneuropathies

Citation

Romani, Marta, Cybel Mehawej, Tommaso Mazza, Andre Mégarbané, and Enza Maria Valente. 2016. ““Fork and bracket” syndrome expands the spectrum of SBF1-related sensory motor polyneuropathies.” *Neurology: Genetics* 2 (2): e61. doi:10.1212/NXG.0000000000000061. <http://dx.doi.org/10.1212/NXG.0000000000000061>.

Published Version

doi:10.1212/NXG.0000000000000061

Permanent link

<http://nrs.harvard.edu/urn-3:HUL.InstRepos:26859940>

Terms of Use

This article was downloaded from Harvard University’s DASH repository, and is made available under the terms and conditions applicable to Other Posted Material, as set forth at <http://nrs.harvard.edu/urn-3:HUL.InstRepos:dash.current.terms-of-use#LAA>

Share Your Story

The Harvard community has made this article openly available.
Please share how this access benefits you. [Submit a story](#).

[Accessibility](#)

Marta Romani, PhD
Cybel Mehawej, PhD
Tommaso Mazza, PhD
Andre Mégarbané, MD,
PhD
Enza Maria Valente, MD,
PhD

Neurol Genet
2016;2:e61; doi: 10.1212/
NXG.0000000000000061

“FORK AND BRACKET” SYNDROME EXPANDS THE SPECTRUM OF *SBF1*-RELATED SENSORY MOTOR POLYNEUROPATHIES

OPEN

Charcot-Marie-Tooth neuropathy type 4 (CMT4) comprises a large group of genetically heterogeneous progressive sensory motor neuropathies characterized by autosomal recessive inheritance. Among these, CMT4B includes 3 forms related to genes of the myotubularin family, namely CMT4B1 (*MTMR2*), CMT4B2 (*MTMR13/SBF2*), and CMT4B3 (*MTMR5/SBF1*).

Only 2 CMT4B3 families have been reported to date. In the original Korean family, 3 siblings showed a homogeneous phenotype of pure sensory motor demyelinating neuropathy with focally folded myelin sheaths, closely resembling CMT4B1 and CMT4B2. All patients had onset of distal atrophy and weakness in upper and lower limbs, decreased vibration and position sense, areflexia, and pes planus in the first decade, with a slow progression to loss of ambulation in the fifth decade of life. None had cognitive impairment, dysmorphic features, or obvious extraneurologic syndromic manifestations.¹

In the second *SBF1*-mutated family, from Saudi Arabia, the 3 affected siblings presented a more complex syndromic phenotype. Sensory motor polyneuropathy was associated with progressive microcephaly, intellectual disability, syndactyly, and multiple cranial nerve involvement, which resulted in ophthalmoparesis, absence of pupil reactivity to light, mild facial weakness, swallowing difficulties, and dysarthria. There was distal muscle wasting and weakness but no pes cavus. Brain MRI showed unspecific diffuse brain atrophy.²

We further expand the phenotypic spectrum of *SBF1*-associated CMT to include “fork and bracket” syndrome, a peculiar condition that we previously described in a Syrian family.³ The 2 affected siblings from this family were recently reassessed, and whole-exome sequencing was performed in the proband. Only the *SBF1* homozygous p.L335P mutation survived the filtering pipeline (e-Methods and figure e-1 at Neurology.org/ng). The 2 siblings shared relevant features with the Saudi Arabian family, including early-onset progressive microcephaly, multiple

cranial nerve neuropathies, and moderate to severe intellectual disability. Moreover, the sister recently developed a severe oromandibular dystonia that impaired mouth closure, making it difficult to eat and speak. In contrast to CMT4B1, CMT4B2, and the pure neuropathic form of CMT4B3, which are all characterized by demyelinating neuropathy with focally folded myelin sheaths, both families presented a predominantly axonal sensory motor neuropathy with evidence of denervation, markedly reduced amplitude of action potentials, and relatively preserved nerve conduction velocities (table e-1). However, there were also clinical differences, as proprioception, touch, and temperature sensations were largely spared in the 2 Syrian siblings and they both had joint laxity and thumb sign but no syndactyly. Furthermore, their brain MRI showed peculiar anomalies at the pontine and mesencephalic level described as the “fork and bracket sign” (figure e-2),³ presumably related to the presence of degenerated fiber bundles of oculomotor and facial nerves, which were not reported in the Saudi Arabian family (see table e-2 for a detailed phenotypic comparison among the 3 families).

There seem to be relevant genotype–phenotype correlations in CMT4B3, as the Korean patients with pure demyelinating neuropathy were compound heterozygous for 2 missense variants, both predicted as benign or tolerated by most prediction software, suggesting a mild impact on the protein. On the contrary, the 2 families with severe syndromic presentation carried missense mutations that were consistently predicted to be deleterious for the protein structure or function (figure 1A).

SBF1 is part of the myotubularin family, a large and highly conserved group of ubiquitously expressed phosphatidylinositol 3-phosphatases encompassing catalytically active (including *MTMR2*) and inactive (including *SBF1* and *SBF2*) enzymes that share a core of protein domains.⁴ Most *MTMR2* mutations are truncating or missense changes that drastically reduce phosphatase activity, suggesting loss of function of the protein as the key mechanism leading to CMT4B1. Both *SBF1* and *SBF2* proteins interact

**Supplemental data
at Neurology.org/ng**

Figure 1 Prediction of pathogenicity and protein localization of *SBF1* mutations



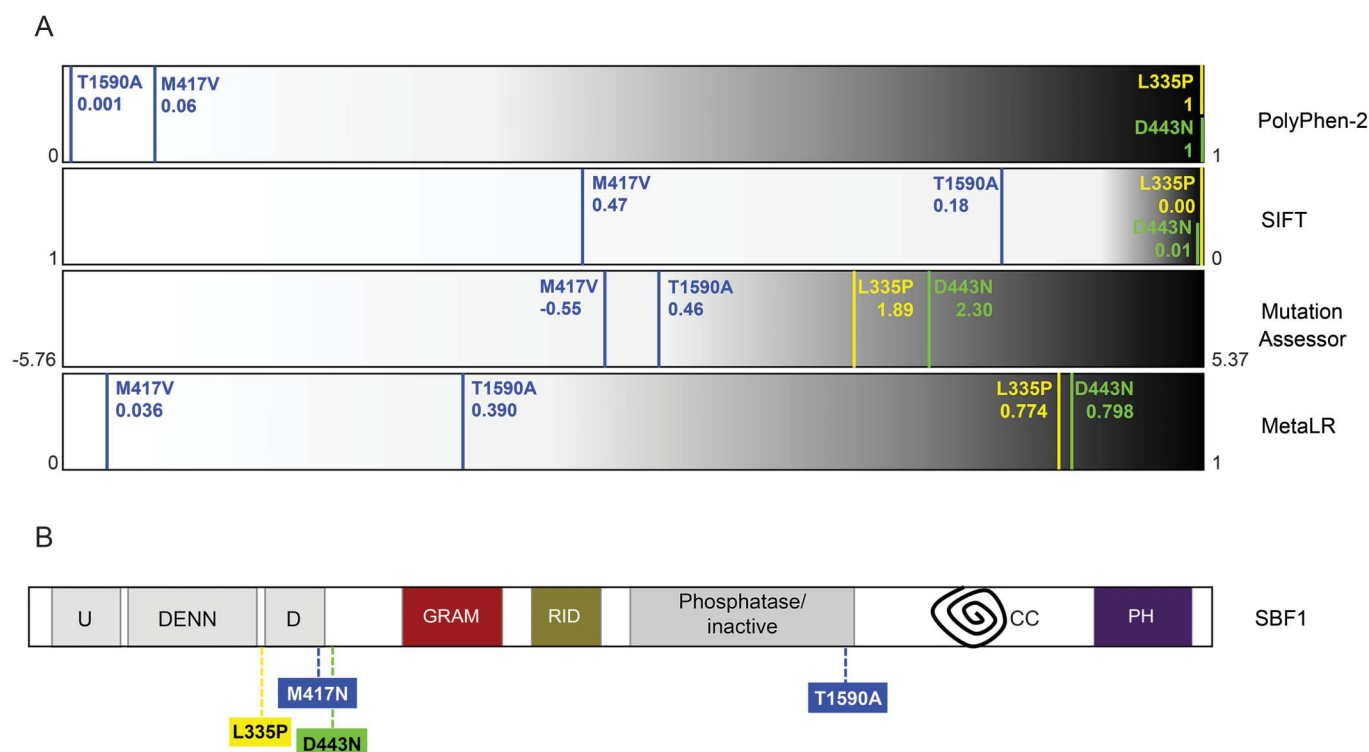

(A) Predicted pathogenicity of *SBF1* missense mutations according to 4 distinct software programs (PolyPhen-2, SIFT, Mutation Assessor, and MetaLR). For each software program, predicted pathogenicity is represented as a spectrum of increasing severity, from white (tolerated/benign variants) to black (deleterious variants). *SBF1* mutations are reported with vertical lines of different colors (blue: Korean family; green: Saudi Arabian family; yellow: Syrian family) (see e-Methods for more details). (B) Schematic structure of *SBF1* protein and site of mutations. Abbreviation of domains is as follows: DENN = differentially expressed in neoplastic vs normal cells domain, made by the 3 modules uDENN (U), DENN, and dDENN (D); GRAM = glucosyltransferase, Rab-like GTPase activators and myotubularins; RID = Rac-induced recruitment domain; phosphatase = inactive catalytic domain of tyrosine and dual-specificity phosphatase; CC = coiled coil domain; PH = pleckstrin homology domain.

directly with MTMR2 in the cytosol, markedly increasing its enzymatic activity⁵; the impairment of this interaction, possibly related to protein absence, subcellular mislocalization, or functional changes of the interacting C-terminus domains, is a likely mechanism to explain the polyneuropathy associated with mutations in both genes. However, the severe syndromic phenotype shown by 2 *SBF1*-mutated families calls for additional explanations.

Of note, both mutations causative of syndromic CMT4B3 fall within the DENN domain (figure 1B), shared only by *SBF1* and *SBF2* among myotubularins.⁴ This domain was implicated in membrane trafficking and endosome function⁵ as well as in regulation of the proteins' subcellular localization, which suggests that it may confer additional functions to *SBF1* and *SBF2* besides interaction with MTMR2.⁶ However, an *SBF2* deletion abolishing the whole D-DENN module caused nonsyndromic demyelinating neuropathy in a Turkish family.⁷ This phenotypic variability may relate to yet unknown differences between *SBF1* and *SBF2* in their function and/or tissue

expression pattern or to a more deleterious impact of missense mutations on the protein structure and function.

From the CSS-Mendel Institute (M.R., T.M., E.M.V.), IRCCS Casa Sollievo della Sofferenza, San Giovanni Rotondo, Italy; Division of Immunology (C.M.), Boston Children's Hospital and Department of Pediatrics, Harvard Medical School, Boston, MA; Institut Jérôme Lejeune (A.M.), Paris, France; and Section of Neurosciences (E.M.V.), Department of Medicine and Surgery, University of Salerno, Salerno, Italy.

Author contributions: M.R.: whole-exome sequencing experiments, data analysis, and manuscript writing; C.F.M.: data analysis and validation of mutations; T.M.: bioinformatics data analysis; A.M.: clinical assessment of patients and critical revision of the manuscript for important intellectual content; E.M.V.: data analysis, manuscript writing. All authors read and approved the manuscript.

Study funding: Supported by the European Research Council (ERC Starting Grant 260888).

Disclosure: Drs. Romani, Mehawej, and Mazza report no disclosures. Dr. Mégarbané has served on the editorial board of the European Journal of Medical Genetics. Dr. Valente has received funding for travel and/or speaker honoraria from Allergan, has received research support from the Italian Ministry of Health, European Community FP7 Program, European Research Council, Italian Ministry of University and Research, and Telethon Foundation Italy. Go to Neurology.org/ng for full disclosure forms. The Article Processing Charge was paid by the authors.

This is an open access article distributed under the terms of the Creative Commons Attribution-NonCommercial-NoDerivatives License 4.0 (CC BY-NC-ND), which permits downloading and sharing the work provided it is properly cited. The work cannot be changed in any way or used commercially.

Received November 5, 2015. Accepted in final form December 21, 2015.

Correspondence to Dr. Valente: valente@unisa.it

1. Nakhro K, Park JM, Hong YB, et al. SET binding factor 1 (SBF1) mutation causes Charcot-Marie-Tooth disease type 4B3. *Neurology* 2013;81:165–173.
2. Alazami AM, Alzahrani F, Bohlega S, Alkuraya FS. SET binding factor 1 (SBF1) mutation causes Charcot-Marie-Tooth disease type 4B3. *Neurology* 2014;82:1665–1666.
3. Mégarbané A, Dorison N, Rodriguez D, Tamraz J. Multiple cranial nerve neuropathies, microcephaly, neurological degeneration and “fork and bracket sign” in the MRI: a distinct syndrome. *Am J Med Genet A* 2010;152A:2297–2300.
4. Laporte J, Bedez F, Bolino A, Mandel JL. Myotubularins, a large disease associated family of cooperating catalytically active and inactive phosphoinositides phosphatases. *Hum Mol Genet* 2003;12:R285–R292.
5. Marat AL, Dokainish H, McPherson PS. DENN domain proteins: regulators of Rab GTPases. *J Biol Chem* 2011;286:13791–13800.
6. Firestein R, Cleary ML. Pseudo-phosphatase Sbf1 contains an N-terminal GEF homology domain that modulates its growth regulatory properties. *J Cell Sci* 2001;114:2921–2927.
7. Senderek J, Bergmann C, Weber S, et al. Mutation of the SBF2 gene, encoding a novel member of the myotubularin family, in Charcot-Marie-Tooth neuropathy type 4B2/11p15. *Hum Mol Genet* 2003;12:349–356.