



Voxel-based morphometry (VBM) studies in schizophrenia—can white matter changes be reliably detected with VBM?

Citation

Melonakos, Eric D., Martha E. Shenton, Yogesh Rathi, Douglas P. Terry, Sylvain Bouix, and Marek Kubicki. 2011. Voxel-Based Morphometry (VBM) Studies in Schizophrenia—can White Matter Changes Be Reliably Detected with VBM? *Psychiatry Research: Neuroimaging* 193, no. 2: 65–70. doi:10.1016/j.psychresns.2011.01.009.

Published Version

doi:10.1016/j.psychresns.2011.01.009

Permanent link

<http://nrs.harvard.edu/urn-3:HUL.InstRepos:28548982>

Terms of Use

This article was downloaded from Harvard University's DASH repository, and is made available under the terms and conditions applicable to Other Posted Material, as set forth at <http://nrs.harvard.edu/urn-3:HUL.InstRepos:dash.current.terms-of-use#LAA>

Share Your Story

The Harvard community has made this article openly available.
Please share how this access benefits you. [Submit a story](#).

[Accessibility](#)

Published in final edited form as:

Psychiatry Res. 2011 August 30; 193(2): 65–70. doi:10.1016/j.psychres.2011.01.009.

Voxel-based morphometry (VBM) studies in schizophrenia—can white matter changes be reliably detected with VBM?

Eric Melonakos^a, Martha Shenton^{a,b}, Yogesh Rathi^a, Doug Terry^a, Sylvain Bouix^a, and Marek Kubicki^{a,b,*}

^aPsychiatry Neuroimaging Laboratory, Department of Psychiatry, Brigham and Women's Hospital, Harvard Medical School, Boston, MA, USA

^bDepartment of Psychiatry, VA Boston Healthcare System, Harvard Medical School, Boston, MA, USA

Abstract

Voxel-Based Morphometry (VBM) is a hypothesis-free, whole-brain, voxel-by-voxel analytic method that attempts to compare imaging data between populations. Schizophrenia studies have utilized this method to localize differences in Diffusion Tensor Imaging (DTI) derived Fractional Anisotropy (FA), a measure of white matter integrity, between patients and healthy controls. The number of publications has grown, although it is unclear how reliable and reproducible this method is, given the subtle white matter abnormalities expected in schizophrenia. Here we analyze and combine results from 23 studies published to date that use VBM to study schizophrenia in order to evaluate the reproducibility of this method in DTI analysis. Coordinates of each region reported in DTI VBM studies published thus far in schizophrenia were plotted onto a Montreal Neurological Institute atlas, and their anatomical locations were recorded. Results indicated that the reductions of FA in patients with schizophrenia were scattered across the brain. Moreover, even the most consistently reported regions were reported independently in less than 35% of the papers studied. Other instances of reduced FA were replicated at an even lower rate. Our findings demonstrate striking inconsistency, with none of the regions reported in much more than a third of the published papers. Poor replication rate suggests that the application of VBM to DTI data may not be the optimal way for studying the subtle microstructural abnormalities that are being hypothesized in schizophrenia.

Keywords

Diffusion tensor imaging; meta-analysis; chronic schizophrenia; first-episode schizophrenia; fractional anisotropy

1. Introduction

Schizophrenia is a disease characterized, in part, by abnormalities in white matter that affect brain connectivity (Davis et al. 2003). It is not clear, however, whether these abnormalities

© 2011 Elsevier Ireland Ltd. All rights reserved.

*Corresponding author's address: Psychiatry Neuroimaging Laboratory, 1249 Boylston St., Boston, MA 02215, Tel.: 617 525-6105, fax: 617 525-6150.

Publisher's Disclaimer: This is a PDF file of an unedited manuscript that has been accepted for publication. As a service to our customers we are providing this early version of the manuscript. The manuscript will undergo copyediting, typesetting, and review of the resulting proof before it is published in its final citable form. Please note that during the production process errors may be discovered which could affect the content, and all legal disclaimers that apply to the journal pertain.

affect the entire white matter equally, or if they are localized and limited to specific structures or connections. Both of these hypotheses have been suggested, and are frequently tested using a wide variety of *in vitro* and *in vivo* methods. Among those methods is diffusion tensor imaging (DTI), the first and so far the most powerful *in vivo* method that can be used to quantify the integrity of white matter (by means of the properties of water diffusion in human brain tissue) (Basser et al. 1994). Diffusion tensor imaging measures the diffusion of water molecules throughout the brain, including water in the cerebrospinal, intracellular, and extracellular fluids. Since ventricular spaces, gray matter, and white matter each have different structural properties, water diffusion in each respective region is likewise unique.

One measure that is of particular interest in DTI studies is fractional anisotropy (FA). Fractional anisotropy is a measure of directional preference in water diffusion (Basser et al., 1995). As the axon bundles and myelin sheaths in the major fiber bundles of the brain cause water to preferentially diffuse parallel with the direction of the fiber bundle, FA can be interpreted as a measure of the integrity of the white matter in the area being investigated. Many different post-processing methods have been utilized to look at changes in FA in schizophrenic patients, with hopes of linking white matter abnormalities to the clinical symptoms seen in this devastating disease.

Post-processing and analytic techniques used for DTI data usually employ one of two approaches. The first approach is hypothesis driven, where investigators focus on one or a few specific regions of the brain, defined by either manually placed Regions of Interest (ROIs), or extracted through a more automated means such as fiber tractography. The second approach is hypothesis free and involves searching the entire brain in order to find regions (voxels) that differ between groups.

Papers utilizing the first approach have reported both global (or widespread) (e.g. Lim et al. 1999; Minami et al., 2003; Kumra et al., 2004; Mitelman et al., 2006) as well as local FA differences. The latter were reported to be limited to frontal connection abnormalities (Kitamura et al., 2005), interhemispheric connection abnormalities, such as the splenium of the corpus callosum (Foong et al., 2000), and fronto-temporal connection abnormalities, such as the cingulum bundle (Kubicki et al., 2003; Sun et al., 2003), uncinate fasciculus (Kubicki et al., 2002; Price et al., 2008), inferior occipito-frontal fasciculus (Rosenberger et al., 2008), superior longitudinal fasciculus (Jones et al., 2006), inferior longitudinal fasciculus (Ashtari et al., 2007), fornix (Zhou et al., 2008, Fitzsimmons et al., 2009), and anterior limb of the internal capsule (Buchsbaum et al., 2006; Oh et al., 2009).

Although the ROI and tractography approaches have produced significant results in terms of group differences, these results lack consistency and reproducibility. As already suggested in many previous reviews (i.e. Kubicki et al., 2007; Van Hecke et al., 2009), these inconsistencies possibly originate from a lack of methodological standards for data acquisition, post-processing, and analysis.

As opposed to hypothesis based DTI analysis, voxel-based morphometry (VBM) is hypothesis free and allows for an easy, highly automated, and relatively fast analysis of entire populations of subjects. For these reasons it is currently the most popular post-processing method used to compare DTI data across subjects. In this method, all subject scans are co-registered to a common atlas space. Then, images of patients are compared to images of controls voxel by voxel, and regions with statistically significant differences are reported. A number of DTI studies in schizophrenia have utilized VBM to look at differences in FA between patients and normal controls (see Table 1). Using this method,

FA differences can be measured over the entire brain at once and, using a statistical threshold, differences in white matter integrity can be reported.

Despite the advantages of using VBM to look at DTI data, it is unclear how reproducible this method is since, until recently, there had been no systematic analysis of VBM studies in schizophrenia. Ellison-Wright et al. (2009) recently published a meta-analysis of fifteen different studies published to date, reporting FA reductions in the left frontal deep white matter and the left temporal deep white matter. For reasons presented below, we chose to use a different method of comparison between DTI VBM publications.

DTI VBM studies, unlike structural VBM studies, do not necessarily feature similar scanning and processing methods. More specifically, a variety of different scan parameters are used, as well as a variety of magnet strengths, image resolutions, numbers of diffusion directions, numbers of repetitions, ways of tensor estimation, and even slight differences in analytic parameters, all of which make it impossible to account for in a statistical meta-analysis comparison, such as the one by Ellison-Wright et al. previously mentioned. For these reasons, we sought to gain a clearer picture of the white matter abnormalities observed in schizophrenia as well as the reproducibility of DTI VBM studies by plotting the coordinates from twenty-three different papers, each utilizing the VBM analytic technique applied to schizophrenic populations, onto a single atlas and analyzing the distribution of observed abnormalities.

2. Methods

We used the Medline and Ovid engines, searching for papers using “DTI” or “diffusion”, “whole brain” or “voxel based” or “VBM”, and “schizophrenia” as keywords. From among the results of these searches, we chose papers that used SPM for registration and reported reduced FA in schizophrenic patients compared to normal controls. Our review covers 23 papers (13 chronic; 10 first-episode/early onset), all of which meet these criteria, published between February of 1998 and April of 2010.

For most papers, statistically significant coordinates representing reduced FA were extracted from tables or from the text. For papers with no points listed, coordinates were approximated by comparing the images in the papers showing highlighted regions of statistically significant FA reduction to the Talairach atlas using the Talairach Applet (www.talairach.org) and Sleuth v.1.1 (www.brainmap.org). Coordinates for all papers were initially extracted in their reported atlas space (or Talairach space if no points were listed), but were ultimately converted to Montreal Neurological Institute (MNI) atlas space. For this reason, as well as for reasons of consistency, only studies that used SPM for registration were selected and plotted. This led to the exclusion of papers from our original search query that used a newer voxel-based approach, introduced by Smith et al. (2006), tract-based spatial statistics (TBSS). Talairach coordinates were converted to MNI space using an affine transformation. Using 3D Slicer (www.slicer.org), we plotted the coordinates from the papers onto a single MNI atlas.

Cubes representing each coordinate were generated and labeled depending on whether the study was conducted with chronic or early onset/first episode patients. We chose to make each cube model was $3 \times 3 \times 3$ voxels in size for the following reasons: 1) MNI atlas voxels are 1mm^3 , whereas most DTI data is about $2\text{mm} \times 2\text{mm} \times 2\text{mm}$ at best. 2) Smoothing increases the size of clusters. 3) Actual cluster sizes were not reported in many of the papers. Finally, in order to quantify the percentage of studies reporting each white matter area, we used the MNI space white matter atlas (Laboratory of Neuro Imaging, 2008) to count the number of coordinates (models) that overlapped with each of the white matter structures (tracts).

3. Results

The coordinates representing reduced FA in patients with schizophrenia were scattered across the brain (Fig. 1). The genu of the corpus callosum, the splenium of the corpus callosum, the right anterior corona radiata, and the posterior thalamic radiation bilaterally (including the optic radiation) were the most consistently reported regions; however, each was reported in only six (26.09%; genu of the corpus callosum and left posterior thalamic radiation), seven (30.43%; right anterior corona radiata and right posterior thalamic radiation), or eight (34.78%; splenium of the corpus callosum) of the twenty-three papers reviewed. Other instances of reduced FA were replicated at an even lower rate.

When the results were grouped by time since diagnosis, results improved only marginally. One region was reported in five (38.46%) of the thirteen chronic schizophrenia studies: the left posterior thalamic radiation (including the optic radiation). Likewise, first episode and early onset patient studies reported two regions in four of the ten studies: the splenium of the corpus callosum and the right anterior corona radiata. In addition, sixteen of the twenty-three papers (ten chronic; six early onset) reported coordinates that were outside of any label on the white matter atlas. Our observations show a need for increased consistency and reproducibility among DTI VBM studies in schizophrenia.

4. Discussion

Results of our investigation indicated that when transferred to a common atlas space, findings from publications utilizing DTI and investigating whole brain white matter integrity in schizophrenia are shown to be scattered across the brain and largely inconsistent. Only one region, the splenium of the corpus callosum, was reported in eight of the 23 papers reviewed, only two regions were reported in seven, and only two regions were reported in six. In addition, these regions were not all reported together in any of the papers. In fact, all four of the most commonly reported regions were not reported together in any of the papers. Furthermore, although all of the regions considered here have shown decreased FA for patients, increased FA (Hubl et al., 2004; Seok et al., 2007; Shergill et al., 2007) and negative results (Moriya et al., 2010) have also been reported.

In our set of papers, measures other than FA were used with VBM as well, but with a much lower frequency (e.g. mean diffusivity, mentioned in 4 out of the 23 articles). The reproducibility of the mean diffusivity results does not seem to be higher than that of FA, though there are too few papers in our study that perform this analysis to reach a definitive conclusion.

Such inconsistencies of schizophrenia DTI VBM findings and their lack of replications certainly require attention. Understanding the meaning of these findings and the possible source of observed discrepancies will hopefully lead us to better analytic protocols. It may also get us closer to understanding the relationship between anatomy, microstructure, and DTI abnormalities.

When closely reviewing the publications in the field of DTI and schizophrenia, it is apparent that their comparison, as well as their combined meta-analyses, might be quite challenging. There are two major reasons for this challenge: one is related to the populations studied and the other to DTI data itself. Each can influence the results and potentially lead to inconsistencies, such as those we observed in the present review. Below, we discuss some of these potential confounds, related both to the subject sample populations and to the DTI data:

One of the reasons for inconsistencies in the results reported in DTI, as well as in other areas of schizophrenia research, is the inhomogeneity of schizophrenic populations. Current schizophrenia diagnostic methods require patients to show at least two of the following symptoms: delusions, hallucinations, disorganized speech, grossly disorganized or catatonic behavior, or negative symptoms (American Psychiatric Association, 2010). Because the disorders in this list affect a number of different cognitive domains, two patients with completely different cognitive/clinical profiles might both carry the diagnosis of schizophrenia. A few studies that segregated subjects by symptoms already seem to confirm this hypothesis. Such studies have found that certain positive symptoms, such as hallucinations, are linked with increases in FA (Hubl et al., 2004; Seok et al., 2007; Shergill et al., 2007), whereas negative symptoms are more likely to be linked with FA decreases (Bai et al., 2009). Some studies also show decreased FA in poor outcome patients when compared to good outcome patients (Mitelman et al., 2007). Therefore white matter changes may be more specific to symptoms, making it difficult to draw conclusions from studies in which populations consist of patients with heterogeneous symptoms. Studying homogeneous populations, on the other hand, would lead to an increased understanding of which patient symptoms cause different observed DTI findings (Shenton et al., 2001).

Apart from different clinical characteristics, populations differ with respect to age, gender, race, and medication, to name just a few. Unfortunately, most, if not all of these factors are believed to be related to white matter pathology. For example, there are indications that white matter might mature differently in schizophrenics than in healthy controls (Tang et al., 2009), leading to difficulties in interpreting DTI data when subjects are not matched accordingly (Jones et al., 2006; Rosenberger et al., 2008). Medication may also be a factor in differing white matter properties across subjects. Diffusivity has been shown to decrease after medication, but only if the patients were drug-responders; no significant diffusivity differences were seen in poor responders before and after medication (Garver et al., 2008). Positive correlations between antipsychotic dose and FA have also been found in both the left frontal white matter and the right middle cerebellar peduncle (Minami et al., 2003; Okugawa et al., 2004).

All the examples discussed above, along with the results of our current investigation, suggest that the white matter pathologies detected with DTI might be specific to the studied population, rather than to schizophrenia in general. One solution involves significantly increasing the sample size in order to discover white matter changes common to all of the schizophrenia subpopulations. The alternative solution requires identifying clinical subpopulations and analyzing each of them separately.

As previously mentioned, the second major possible factor responsible for the lack of reproducibility among schizophrenia DTI VBM studies may arise from differences in the DTI data itself. These include differences in data acquisition, processing, and analysis. For example, data resolution has been shown to affect FA in white matter (thinner slice resolution was related to higher FA values) (Oouchi et al., 2007). Diffusion weighting (or B value) has been shown to impact FA values (Alexander and Barker, 2005), and different B values have been shown to be sensitive to different water compartments (Bashat et al., 2005). Data processing also has an enormous impact on study results. Even though no parametric studies have been performed to understand all possible implications of processing parameters on data analysis, differences in smoothing (smoothing minimizes, to some degree, registration errors in VBM studies), for example, have been shown to produce very different results depending on the filter size (Jones et al., 2005). Inter-subject registration and the way by which it is performed in voxel-based approaches also seems to affect group differences in clinical results, as suggested by the example of two TBSS

analyses of the same data set showing much more extensive changes when more precise registration (a newer software version) was employed (Asami et al., 2009).

It is worth mentioning that when the results from all schizophrenia investigations were plotted together, white matter abnormalities in schizophrenia seemed to involve almost the entire white matter. It is thus possible that because of the aforementioned confounding factors (clinical, anatomical, and methodological), DTI derived measures are not sensitive and specific enough to detect possibly subtle white matter abnormalities in schizophrenia, especially at such small sample sizes. If this is the case, results observed in our study could be explained by the fact that when larger datasets are analyzed together (such as in this case), the confounding factors discussed above play a smaller role and common abnormalities that characterize the entire schizophrenia population are being detected.

Besides the biological explanation of observed whole-brain DTI VBM abnormalities in schizophrenia, there is another explanation that is related to the methodology of the VBM studies reviewed here. This issue is related to the subject-to-subject co-registration of images and problems related to this approach when it is applied to schizophrenic populations, where neurodevelopmental changes might occur. Voxel-based morphometry assumes anatomical conformity among subjects. However, even healthy brains are characterized by moderate anatomical variability involving various gray matter structures and, as an effect, the architecture of white matter connections between these gray matter regions. Furthermore, these anatomical differences might be exaggerated in schizophrenia, which is viewed as a neurodevelopmental disease with possible abnormalities involving cortical complexity (Crow et al., 1989; Matsumoto et al., 2001). These slight anatomical differences in gray and white matter architecture between controls and schizophrenics can cause false positive findings as registration attempts to warp images into conformity. Such errors, though they indicate localized differences in studies involving small samples, when put together, could potentially produce results similar to those observed here. In this scenario, the results of this investigation might be indicative of abnormalities in the brain architecture, rather than in the white matter microstructure.

Our hypotheses need to be confirmed by further studies. If indeed the entire white matter is involved in schizophrenia, analyses of larger datasets and the combination of DTI with other imaging methods (such as MTR, spectroscopy, etc.) should be performed in order to confirm this finding. In addition, more attempts to differentiate between white matter abnormalities affecting the macro-architecture versus the microstructure are needed. Here, more precise anatomical tools for DTI data analysis, including diffusion tractography and tract parametrization (e.g. Maddah et al., 2008), give us a better chance to observe abnormalities along specific anatomical structures and should be used.

We believe that our method of plotting the coordinates on a single atlas was appropriate because it allowed for direct comparison of the results from different studies. However, in analyzing these results, one cannot simply compare the average distance between coordinates with that of a random sprinkling of points on an atlas because that assumes FA is normally distributed across the brain. Fiber crossing and fanning ensure that, even across the white matter, FA is not normally distributed. In any case, reproducibility of future VBM studies may be increased by standardized methodological procedures (Van Hecke et al., 2009).

A comprehensive analysis of the results of diffusion tensor voxel-based studies that have been conducted to date in schizophrenia demonstrates that the results are inconsistent, non-replicated, and scattered over the entire white matter. Such diversity among findings most likely arises from both clinical and methodological variabilities that are usually very

difficult to control for. Cumulative results of this investigation, however, do suggest several possible ways for improving such studies. The first conclusion is that the sample sizes that are being used in clinical studies are likely too small. Clinical and anatomical variability among subjects, as well as the lack of methodological standards, might require large sample sizes for DTI to be methodologically sensitive enough to detect subtle brain abnormalities. Secondly, the anatomical variability (differences in the shape, thickness, length, number, and location of both individual axons as well as entire fiber tracts) already observed in healthy controls is possibly exaggerated in schizophrenics. This casts doubt on the validity of the assumption—that it is possible to achieve perfect anatomical matching through subject-to-subject registration (even with ever-improving registration algorithms)—behind VBM and other similar whole-brain DTI analytic methodologies. Also, slight modifications in the analytic pipeline tend to completely change the study outcome, and the non-normal distribution of FA puts into question the sensitivity of voxel-based approaches for studying local microstructural abnormalities. Other analytic methods, or a combination of DTI with other imaging and non-imaging methods, should be used in this case.

References

- Agartz I, Andersson JLR, Skare S. Abnormal brain white matter in schizophrenia: A diffusion tensor imaging study. *Neuroreport*. 2001; 12:2251–2254. [PubMed: 11447344]
- Alexander DC, Barker GJ. Optimal imaging parameters for fiber-orientation estimation in diffusion MRI. *Neuro Image*. 2005; 27:357–367. [PubMed: 15921931]
- American Psychiatric Association. Diagnostic and Statistical Manual of Mental Disorders. 4. American Psychiatric Publishing, Inc; Text Revision. Copyright 2010 Printed 1/25/2010 from www.psychiatryonline.com
- Ardekani BA, Nierenberg J, Hoptman MJ, Javitt DC, Lim KO. MRI study of white matter diffusion anisotropy in schizophrenia. *Neuroreport*. 2003; 14:2025–2029. [PubMed: 14600491]
- Asami T, Kubicki M, Bouix S, Rath Y, McCarley RW, Shenton ME. White matter abnormalities in chronic schizophrenia - A whole brain voxel-wise analysis. *Biological Psychiatry*. 2009; 65 (Suppl 1):159S.
- Ashtari M, Cottone J, Ardekani BA, Cervellione K, Szeszko PR, Wu J, Chen S, Kumra S. Disruption of white matter integrity in the inferior longitudinal fasciculus in adolescents with schizophrenia as revealed by fiber tractography. *Archives of General Psychiatry*. 2007; 64:1270–1280. [PubMed: 17984396]
- Bai YM, Chou K, Lin C, Chen I, Li C, Yang KC, Chou Y, Su T. White matter abnormalities in schizophrenia patients with tardive dyskinesia: A diffusion tensor image study. *Schizophrenia Research*. 2009; 109:167–181. [PubMed: 19261444]
- Ben Bashat D, Ben Sira L, Graif M, Pianka P, Hendler T, Cohen Y, Assaf Y. Normal white matter development from infancy to adulthood: Comparing diffusion tensor and high b value diffusion weighted MR images. *Journal of Magnetic Resonance Imaging*. 2005; 21:503–511. [PubMed: 15834918]
- Basser PJ. Inferring microstructural features and the physiological state of tissues from diffusion-weighted images. *NMR in Biomedicine*. 1995; 8:333–344. [PubMed: 8739270]
- Basser PJ, Mattiello J, Lebihan D. MR diffusion tensor spectroscopy and imaging. *Biophysical Journal*. 1994; 66:259–267. [PubMed: 8130344]
- Buchsbaum MS, Schoenkecht P, Torosjan Y, Newmark R, Chu KW, Mitelman S, Brickman AM, Shihabuddin L, Haznedar MM, Hazlett EA, Ahmed S, Tang C. Diffusion tensor imaging of frontal lobe white matter tracts in schizophrenia. *Annals of General Psychiatry*. 2006; 5:19. [PubMed: 17132158]
- Buchsbaum MS, Tang CY, Peled S, Gudbjartsson H, Lu DF, Hazlett EA, Downhill J, Haznedar M, Fallon JH, Atlas SW. MRI white matter diffusion anisotropy and PET metabolic rate in schizophrenia. *Neuroreport*. 1998; 9:425–430. [PubMed: 9512384]

- Burns J, Job D, Bastin ME, Whalley H, MacGillivray T, Johnstone EC, Lawrie SM. Structural disconnectivity in schizophrenia: A diffusion tensor magnetic resonance imaging study. *British Journal of Psychiatry*. 2003; 182:439–443. [PubMed: 12724248]
- Cheung V, Cheung C, McAlonan GM, Deng Y, Wong JG, Yip L, Tai KS, Khong PL, Sham P, Chua SE. A diffusion tensor imaging study of structural dysconnectivity in never-medicated, first-episode schizophrenia. *Psychological Medicine*. 2008; 38:877–885. [PubMed: 17949516]
- Crow TJ, Colter N, Frith CD, Johnstone EC, Owens DGC. Developmental arrest of cerebral asymmetries in early onset schizophrenia. *Psychiatry Research*. 1989; 29:247–253. [PubMed: 2608767]
- Davis KL, Stewart DG, Friedman JI, Buchsbaum M, Harvey PD, Hof PR, Buxbaum J, Haroutunian V. White matter changes in schizophrenia - evidence for myelin-related dysfunction. *Archives of General Psychiatry*. 2003; 60:443–456. [PubMed: 12742865]
- Ellison-Wright I, Bullmore E. Meta-analysis of diffusion tensor imaging studies in schizophrenia. *Schizophrenia Research*. 2009; 108:3–10. [PubMed: 19128945]
- Foong J, Maier M, Clark CA, Barker GJ, Miller DH, Ron MA. Neuropathological abnormalities of the corpus callosum in schizophrenia: A diffusion tensor imaging study. *Journal of Neurology, Neurosurgery and Psychiatry*. 2000; 68:242–244.
- Fitzsimmons J, Kubicki M, Smith K, Bushell G, Estepar RSJ, Westin CF, Nestor PG, Niznikiewicz MA, Kikinis R, McCarley RW, Shenton ME. Diffusion tractography of the fornix in schizophrenia. *Schizophrenia Research*. 2009; 107:39–46. [PubMed: 19046624]
- Garver DL, Holcomb JA, Christensen JD. Compromised myelin integrity during psychosis with repair during remission in drug-responding schizophrenia. *International Journal of Neuropsychopharmacology*. 2008; 11:49–61. [PubMed: 17708778]
- Hao Y, Liu Z, Jiang T, Gong G, Liu H, Tan L, Kuang F, Xu L, Yi Y, Zhang Z. White matter integrity of the whole brain is disrupted in first-episode schizophrenia. *Neuroreport*. 2006; 17:23–26. [PubMed: 16361944]
- Hao Y, Yan Q, Liu H, Xu L, Xue Z, Song X, Kaneko Y, Jiang T, Liu Z, Shan B. Schizophrenia patients and their healthy siblings share disruption of white matter integrity in the left prefrontal cortex and the hippocampus but not the anterior cingulate cortex. *Schizophrenia Research*. 2009; 114:128–135. [PubMed: 19643580]
- Hubl D, Koenig T, Strik W, Federspiel A, Kreis R, Boesch C, Maier SE, Schroth G, Lovblad K, Dierks T. Pathways that make voices - white matter changes in auditory hallucinations. *Archives of General Psychiatry*. 2004; 61:658–668. [PubMed: 15237078]
- Jones DK, Catani M, Pierpaoli C, Reeves SJC, Shergill SS, O'Sullivan M, Golesworthy P, McGuire P, Horsfield MA, Simmons A, Williams SC, Howard RJ. Age effects on diffusion tensor magnetic resonance imaging tractography measures of frontal cortex connections in schizophrenia. *Human Brain Mapping*. 2006; 27:230–238. [PubMed: 16082656]
- Jones DK, Symms MR, Cercignani M, Howard RJ. The effect of filter size on VBM analyses of DT-MRI data. *Neuro Image*. 2005; 26:546–554. [PubMed: 15907311]
- Kitamura H, Matsuzawa H, Shioiri T, Someya T, Kwee IL, Nakada T. Diffusion tensor analysis in chronic schizophrenia - A preliminary study on a high-field (3.0T) system. *European Archives of Psychiatry and Clinical Neuroscience*. 2005; 255:313–318. [PubMed: 15647957]
- Kubicki M, McCarley R, Westin C, Park H, Maier S, Kikinis R, Jolesz FA, Shenton ME. A review of diffusion tensor imaging studies in schizophrenia. *Journal of Psychiatric Research*. 2007; 41:15–30. [PubMed: 16023676]
- Kubicki M, Park H, Westin CF, Nestor PG, Mulkern RV, Maier SE, Niznikiewicz M, Connor EE, Levitt JJ, Frumin M, Kikinis R, Jolesz FA, McCarley RW, Shenton ME. DTI and MTR abnormalities in schizophrenia: Analysis of white matter integrity. *NeuroImage*. 2005; 26:1109–1118. [PubMed: 15878290]
- Kubicki M, Westin CF, Maier SE, Frumin M, Nestor PG, Salisbury DF, Kikinis R, Jolesz FA, McCarley RW, Shenton ME. Uncinate fasciculus findings in schizophrenia: A magnetic resonance diffusion tensor imaging study. *American Journal of Psychiatry*. 2002; 159:813–820. [PubMed: 11986136]

- Kubicki M, Westin CF, Nestor PG, Wible CG, Frumin M, Maier SE, Kikinis R, Jolesz FA, McCarley RW, Shenton ME. Cingulate fasciculus integrity disruption in schizophrenia: A magnetic resonance diffusion tensor imaging study. *Biological Psychiatry*. 2003; 54:1171–1180. [PubMed: 14643084]
- Kumra S, Ashtari M, Cervellione KL, Henderson I, Kester H, Roofeh D, Wu J, Clarke T, Thaden E, Kane JM, Rhinewine J, Lencz T, Diamond A, Ardekani BA, Szeszko PR. White matter abnormalities in early-onset schizophrenia: A voxel-based diffusion tensor imaging study. *Journal of the American Academy of Child and Adolescent Psychiatry*. 2005; 44:934–941. [PubMed: 16113622]
- Kumra S, Ashtari M, McMeniman M, Vogel J, Augustin R, Becker DE, Nakayama E, Gyato K, Kane JM, Lim K, Szeszko P. Reduced frontal white matter integrity in early-onset schizophrenia: A preliminary study. *Biological Psychiatry*. 2004; 55:1138–1145. [PubMed: 15184032]
- Kyriakopoulos M, Vyas NS, Barker GJ, Chitnis XA, Frangou S. A diffusion tensor imaging study of white matter in early-onset schizophrenia. *Biological Psychiatry*. 2008; 63:519–523. [PubMed: 17662964]
- Lim KO, Hedehus M, Moseley M, de Crespigny A, Sullivan EV, Pfefferbaum A. Compromised white matter tract integrity in schizophrenia inferred from diffusion tensor imaging. *Archives of General Psychiatry*. 1999; 56:367–374. [PubMed: 10197834]
- Laboratory of Neuro Imaging. LONI ICBM DTI-81 Atlas. University of California; Los Angeles: 2008. Retrieved from http://www.loni.ucla.edu/Atlases/Atlas_Detail.jsp?atlas_id=15
- Maddah M, Kubicki M, Wells WM, Westin CF, Shenton ME, Grimson WE. Findings in schizophrenia by tract-oriented DT-MRI analysis. *Medical Image Computing and Computer Assisted Intervention*. 2008; 11 (Pt 1):917–24. [PubMed: 18979833]
- Matsumoto H, Simmons A, Williams S, Hadjulis M, Pipe R, Murray R, Frangou S. Superior temporal gyrus abnormalities in early-onset schizophrenia: Similarities and differences with adult-onset schizophrenia. *American Journal of Psychiatry*. 2001; 158:1299–1304. [PubMed: 11481166]
- Minami T, Nobuhara K, Okugawa G, Takase K, Yoshida T, Sawada S, Ha-Kawa S, Ikeda K, Kinoshita T. Diffusion tensor magnetic resonance imaging of disruption of regional white matter in schizophrenia. *Neuropsychobiology*. 2003; 47:141–145. [PubMed: 12759557]
- Mitelman SA, Newmark RE, Torosjan Y, Chu K, Brickman AM, Haznedar MM, Hazlett EA, Tang CY, Shihabuddin L, Buchsbaum MS. White matter fractional anisotropy and outcome in schizophrenia. *Schizophrenia Research*. 2006; 87:138–159. [PubMed: 16854563]
- Mitelman SA, Torosjan Y, Newmark RE, Schneiderman JS, Chu K, Brickman AM, Haznedar MM, Hazlett EA, Tang CY, Shihabuddin L, Buchsbaum MS. Internal capsule, corpus callosum and long associative fibers in good and poor outcome schizophrenia: A diffusion tensor imaging survey. *Schizophrenia Research*. 2007; 92:211–224. [PubMed: 17329081]
- Mori T, Ohnishi T, Hashimoto R, Nemoto K, Moriguchi Y, Noguchi H, Nakabayashi T, Hori H, Harada S, Saitoh O, Matsuda H, Kunugi H. Progressive changes of white matter integrity in schizophrenia revealed by diffusion tensor imaging. *Psychiatry Research-Neuroimaging*. 2007; 154:133–145.
- Moriya J, Kakeda S, Abe O, Goto N, Yoshimura R, Hori H, Ohnari N, Sato T, Aoki S, Ohtomo K, Nakamura J, Korogi Y. Gray and white matter volumetric and diffusion tensor imaging (DTI) analyses in the early stage of first-episode schizophrenia. *Schizophrenia Research*. 2010; 116:196–203. [PubMed: 19854618]
- Oh JS, Kubicki M, Rosenberger G, Bouix S, Levitt JJ, McCarley RW, Westin CF, Shenton ME. Thalamo-frontal white matter alterations in chronic schizophrenia: A quantitative diffusion tractography study. *Human Brain Mapping*. 2009; 30:3812–3825. [PubMed: 19449328]
- Okugawa G, Nobuhara K, Minami T, Tamagaki C, Takase K, Sugimoto T, Sawada S, Kinoshita T. Subtle disruption of the middle cerebellar peduncles in patients with schizophrenia. *Neuropsychobiology*. 2004; 50:119–123. [PubMed: 15292664]
- Oouchi H, Yamada K, Sakai K, Kizu O, Kubota T, Ito H, Nishimura T. Diffusion anisotropy measurement of brain white matter is affected by voxel size: Underestimation occurs in areas with crossing fibers. *American Journal of Neuroradiology*. 2007; 28:1102–1106. [PubMed: 17569968]

- Perez-Iglesias R, Tordesillas-Gutierrez D, Barker GJ, McGuire PK, Roiz-Santianez R, Mata I, de Lucas EM, Quintana F, Vazquez-Barquero JL, Crespo-Facorro B. White matter defects in first episode psychosis patients: A voxelwise analysis of diffusion tensor imaging. *NeuroImage*. 2010a; 49:199–204. [PubMed: 19619664]
- Perez-Iglesias R, Tordesillas-Gutierrez D, McGuire PK, Barker GJ, Roiz-Santianez R, Mata I, de Lucas EM, Rodriguez-Sanchez JM, Ayasa-Arriola R, Vazquez-Barquero JL, Crespo-Facorro B. White matter integrity and cognitive impairment in first-episode psychosis. *American Journal of Psychiatry*. 2010b; 167:451–458. [PubMed: 20160006]
- Price G, Cercignani M, Parker GJM, Altmann DR, Barnes TRE, Barker GJ, Joyce EM, Ron MA. White matter tracts in first-episode psychosis: A DTI tractography study of the uncinate fasciculus. *NeuroImage*. 2008; 39:949–955. [PubMed: 17988894]
- Rametti G, Junque C, Falcon C, Bargallo N, Catalan R, Penades R, Garzon B, Bernardo M. A voxel-based diffusion tensor imaging study of temporal white matter in patients with schizophrenia. *Psychiatry Research-Neuroimaging*. 2009; 171:166–176.
- Rosenberger G, Kubicki M, Nestor PG, Connor E, Bushell GB, Markant D, Niznikiewicz M, Westin CF, Kikinis R, Saykin A, McCarley RW, Shenton ME. Age-related deficits in fronto-temporal connections in schizophrenia: A diffusion tensor imaging study. *Schizophrenia Research*. 2008; 102:181–188. [PubMed: 18504117]
- Schlosser RGM, Nenadic I, Wagner G, Guellmar D, von Consbruch K, Kohler S, Schultz CC, Koch K, Fitzek C, Matthews PM, Reichenbach JR, Sauer H. White matter abnormalities and brain activation in schizophrenia: A combined DTI and fMRI study. *Schizophrenia Research*. 2007; 89:1–11. [PubMed: 17085018]
- Seok J, Park H, Chun H, Lee S, Cho HS, Kwon JS, Kim JJ. White matter abnormalities associated with auditory hallucinations in schizophrenia: A combined study of voxel-based analyses of diffusion tensor imaging and structural magnetic resonance imaging. *Psychiatry Research-Neuroimaging*. 2007; 156:93–104.
- Shenton ME, Dickey CC, Frumin M, McCarley RW. A review of MRI findings in schizophrenia. *Schizophrenia Research*. 2001; 49:1–52. [PubMed: 11343862]
- Shergill SS, Kanaan RA, Chitnis XA, O'Daly O, Jones DK, Frangou S, Williams SC, Howard RJ, Barker GJ, Murray RM, McGuire P. A diffusion tensor imaging study of fasciculi in schizophrenia. *American Journal of Psychiatry*. 2007; 164:467–473. [PubMed: 17329472]
- Skelly LR, Calhoun V, Meda SA, Kim J, Mathalon DH, Pearlson GD. Diffusion tensor imaging in schizophrenia: Relationship to symptoms. *Schizophrenia Research*. 2008; 98:157–162. [PubMed: 18031994]
- Smith SM, Jenkinson M, Johansen-Berg H, Rueckert D, Nichols TE, Mackay CE, Watkins KE, Ciccarelli O, Cader MZ, Matthews PM, Behrens TE. Tract-based spatial statistics: Voxelwise analysis of multi-subject diffusion data. *NeuroImage*. 2006; 31:1487–1505. [PubMed: 16624579]
- Sun Z, Wang F, Cui L, Breeze J, Du X, Wang X, Cong Z, Zhang H, Li B, Hong N, Zhang D. Abnormal anterior cingulum in patients with schizophrenia: A diffusion tensor imaging study. *Neuroreport*. 2003; 14:1833–1836. [PubMed: 14534430]
- Szeszko PR, Ardekani BA, Ashtari M, Kumra S, Robinson DG, Sevy S, Gunduz-Bruce H, Malhotra AK, Kane JM, Bilder RM, Lim KO. White matter abnormalities in first-episode schizophrenia or schizoaffective disorder: A diffusion tensor imaging study. *American Journal of Psychiatry*. 2005; 162:602–605. [PubMed: 15741480]
- Szeszko PR, Robinson DG, Ashtari M, Vogel J, Betensky J, Sevy S, Ardekani BA, Lencz T, Malhotra AK, McCormack J, Miller R, Lim KO, Gunduz-Bruce H, Kane JM, Bilder RM. Clinical and neuropsychological correlates of white matter abnormalities in recent onset schizophrenia. *Neuropsychopharmacology*. 2008; 33:976–984. [PubMed: 17581532]
- Tang B, Chang W, Lanigan CM, Dean B, Sutcliffe JG, Thomas EA. Normal human aging and early-stage schizophrenia share common molecular profiles. *Aging Cell*. 2009; 8:339–342. [PubMed: 19245676]
- Van Hecke W, Sijbers J, De Backer S, Poot D, Parizel PM, Leemans A. On the construction of a ground truth framework for evaluating voxel-based diffusion tensor MRI analysis methods. *NeuroImage*. 2009; 46:692–707. [PubMed: 19268708]

- White T, Kendi ATK, Lehericy S, Kendi M, Karatekin C, Guimaraes A, Davenport N, Schulz SC, Lim KO. Disruption of hippocampal connectivity in children and adolescents with schizophrenia - A voxel-based diffusion tensor imaging study. *Schizophrenia Research*. 2007; 90:302–307. [PubMed: 17141478]
- Zhou Y, Shu N, Liu Y, Song M, Hao Y, Liu H, Yu C, Liu Z, Jiang T. Altered resting-state functional connectivity and anatomical connectivity of hippocampus in schizophrenia. *Schizophrenia Research*. 2008; 100:120–132. [PubMed: 18234476]

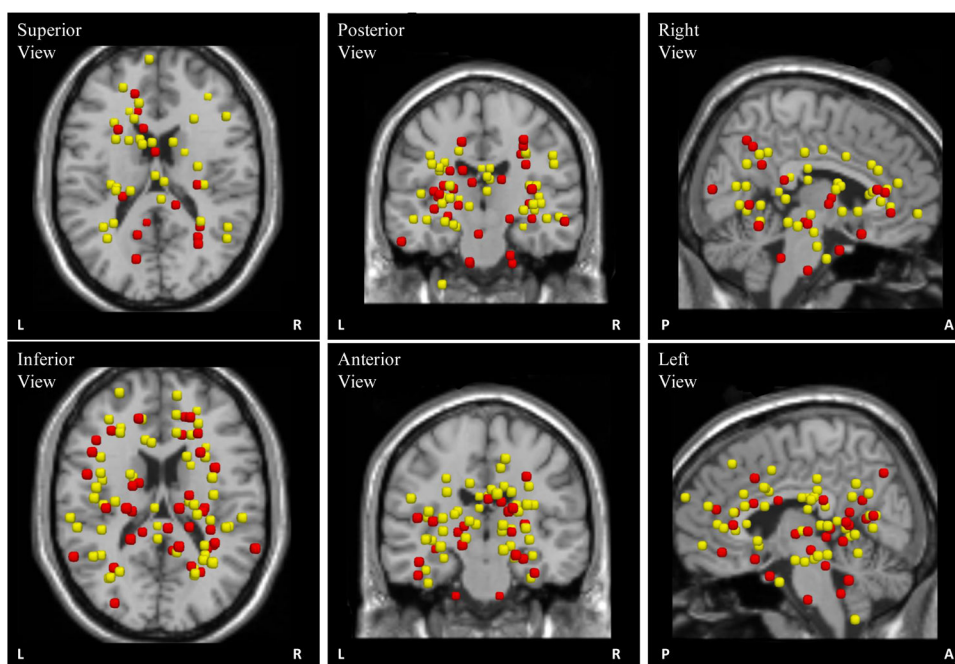

Fig. 1.
Coordinates from 23 chronic (yellow) and first-episode (red) schizophrenia studies that used DTI VBM.

Table 1

23 DTI VBM studies in schizophrenia used in the analysis.

Author	Date	No. of Patients/Controls	No. of Coordinates	Atlas
<i>Chronic Schizophrenia Studies</i>				
Agartz et al.	2001	15/15	2	Talairach
Ardekani et al.	2003	14/14	13	Talairach
Buchsbaum et al.	1998	5/6	3	Talairach
Burns et al.	2003	30/30	3	Talairach
Hao et al.	2009	34/66	3	MNI
Hubl et al.	2004	26/13	17	Talairach
Kubicki et al.	2005	21/26	10	Talairach
Mori et al.	2007	42/42	10	MNI
Rametti et al.	2009	25/24	1	MNI
Schlosser et al.	2007	18/18	3	MNI
Seok et al.	2007	30/22	6	Talairach
Shergill et al.	2007	33/40	3	Talairach
Skelly et al.	2008	25/25	7	Talairach
<i>First Episode/Early Onset Schizophrenia Studies</i>				
Ashtari et al.	2007	23/21	2	Talairach
Cheung et al.	2008	25/26	7	Talairach
Hao et al.	2006	21/21	17	MNI
Kumra et al.	2005	26/34	1	Talairach
Kyriakopoulos et al.	2008	19/20	3	MNI
Perez-Iglesias et al.	2010a	62/54	4	Talairach
Perez-Iglesias et al.	2010b	49/41	4	Talairach
Szeszko et al.	2005	10/13	3	Talairach
Szeszko et al.	2008	33/30	4	Talairach
White et al.	2007	15/15	1	Talairach