



Lipodystrophy, Diabetes and Normal Serum Insulin in PPAR γ -Deficient Neonatal Mice

Citation

O'Donnell, Peter E., Xiu Zhen Ye, Melissa A. DeChellis, Vannessa M. Davis, Sheng Zhong Duan, Richard M. Mortensen, and David S. Milstone. 2016. "Lipodystrophy, Diabetes and Normal Serum Insulin in PPAR γ -Deficient Neonatal Mice." PLoS ONE 11 (8): e0160636. doi:10.1371/journal.pone.0160636. <http://dx.doi.org/10.1371/journal.pone.0160636>.

Published Version

doi:10.1371/journal.pone.0160636

Permanent link

<http://nrs.harvard.edu/urn-3:HUL.InstRepos:29002504>

Terms of Use

This article was downloaded from Harvard University's DASH repository, and is made available under the terms and conditions applicable to Other Posted Material, as set forth at <http://nrs.harvard.edu/urn-3:HUL.InstRepos:dash.current.terms-of-use#LAA>

Share Your Story

The Harvard community has made this article openly available.
Please share how this access benefits you. [Submit a story](#).

[Accessibility](#)

RESEARCH ARTICLE

Lipodystrophy, Diabetes and Normal Serum Insulin in PPAR γ -Deficient Neonatal Mice

Peter E. O'Donnell^{1a}, Xiu Zhen Ye¹, Melissa A. DeChellis^{1ab}, Vannessa M. Davis¹, Sheng Zhong Duan^{2ac}, Richard M. Mortensen², David S. Milstone^{1*}

1 Vascular Research Division, Department of Pathology, Brigham & Women's Hospital and Harvard Medical School, Boston, MA, United States of America, **2** Department of Physiology, University of Michigan Medical School, Ann Arbor, MI, United States of America

^a Current address: Novartis Institutes for Biomedical Research, Cambridge, MA, United States of America

^b Current address: Joslin Diabetes Center, Boston, MA, United States of America

^c Current address: Institute for Nutritional Sciences, Shanghai Institutes for Biological Sciences, Shanghai, People's Republic of China

* milstone@rics.bwh.harvard.edu



OPEN ACCESS

Citation: O'Donnell PE, Ye XZ, DeChellis MA, Davis VM, Duan SZ, Mortensen RM, et al. (2016) Lipodystrophy, Diabetes and Normal Serum Insulin in PPAR γ -Deficient Neonatal Mice. PLoS ONE 11(8): e0160636. doi:10.1371/journal.pone.0160636

Editor: Víctor Sánchez-Margalet, Virgen Macarena University Hospital, School of Medicine, University of Seville, SPAIN

Received: May 5, 2016

Accepted: July 23, 2016

Published: August 9, 2016

Copyright: © 2016 O'Donnell et al. This is an open access article distributed under the terms of the [Creative Commons Attribution License](https://creativecommons.org/licenses/by/4.0/), which permits unrestricted use, distribution, and reproduction in any medium, provided the original author and source are credited.

Data Availability Statement: All relevant data are within the paper and its Supporting Information files.

Funding: This work was supported by grants from the National Institute of Child Health and Human Development R01HD40895 (DSM), the National Heart, Lung and Blood Institute P01HL36028 (DSM), a pilot project and cores of the Michigan Diabetes Research and Training Center (NIH5P60 DK20572) from the National Institute of Diabetes & Digestive & Kidney Diseases (RMM), the Tissue Microarray and Imaging Core Facility of the Dana-Farber/Harvard Cancer Center (P30 CA06516) and by the

Abstract

Peroxisome proliferator activated receptor gamma (PPAR γ) is a pleiotropic ligand activated transcription factor that acts in several tissues to regulate adipocyte differentiation, lipid metabolism, insulin sensitivity and glucose homeostasis. PPAR γ also regulates cardiomyocyte homeostasis and by virtue of its obligate role in placental development is required for embryonic survival. To determine the postnatal functions of PPAR γ in vivo we studied globally deficient neonatal mice produced by epiblast-restricted elimination of PPAR γ . PPAR γ -rescued placentas support development of PPAR γ -deficient embryos that are viable and born in near normal numbers. However, PPAR γ -deficient neonatal mice show severe lipodystrophy, lipemia, hepatic steatosis with focal hepatitis, relative insulin deficiency and diabetes beginning soon after birth and culminating in failure to thrive and neonatal lethality between 4 and 10 days of age. These abnormalities are not observed with selective PPAR γ 2 deficiency or with deficiency restricted to hepatocytes, skeletal muscle, adipocytes, cardiomyocytes, endothelium or pancreatic beta cells. These observations suggest important but previously unappreciated functions for PPAR γ 1 in the neonatal period either alone or in combination with PPAR γ 2 in lipid metabolism, glucose homeostasis and insulin sensitivity.

Introduction

Peroxisome proliferator activated receptor gamma (PPAR γ) was discovered as an important ligand-activated transcription factor and pleiotropic regulator of adipocyte differentiation and lipid metabolism [1]. PPAR γ functions in insulin sensitivity and glucose homeostasis [2] also suggest a prominent role in the metabolic syndrome, or syndrome X, a frequently occurring constellation of pathophysiologic abnormalities including obesity, insulin resistance, and dyslipidemia associated with type 2 diabetes mellitus, hypertension and atherosclerosis [3, 4]. In

Department of Pathology, Brigham and Women's Hospital (DSM). The funders had no role in study design, data collection and analysis, decision to publish, or preparation of the manuscript.

Competing Interests: The authors have declared that no competing interests exist.

Abbreviations: P0, P1, etc., postnatal day 0, postnatal day 1, etc; NEFA, non-esterified fatty acid; FPLC, fast protein liquid chromatography; WAT, white adipose tissue; BAT, brown adipose tissue.

addition to its important functions in adults, PPAR γ also plays a crucial role during placental vascular development. Mice lacking PPAR γ die at midgestation with abortive differentiation of the placental labyrinth and failure to form the primary maternal-fetal vascular exchange interface ([5, 6] and unpublished observations).

Our goal is to determine the postnatal roles of PPAR γ by a loss-of-function experimental strategy. However, pharmacologic inhibitors have not been suitable due to lack of specificity and potency [7], and placental failure precludes studies of non-conditional loss-of-function. Therefore, in our initial approach we analyzed embryonic stem cell/blastocyst-derived mice that were chimeric for homozygous PPAR γ deficiency [8]. These experiments confirmed a specific and obligate role for PPAR γ in adipocyte differentiation and adipose tissue development *in vivo* [9] and helped define PPAR γ 's role in cholesterol metabolism by macrophage [10]. Subsequently, we and others used Cre-*loxP* to investigate cell-type specific loss of PPAR γ function in adults. These studies revealed that: cardiomyocyte PPAR γ participates in cardiac hypertrophy [11]; adipocyte PPAR γ is required for normal adiposity [12–14] and for insulin sensitivity in fat and liver, but not in muscle [12]; skeletal myocyte PPAR γ is required for normal adiposity and for insulin sensitivity in liver, but not in fat or muscle [15, 16]; hepatic PPAR γ is required to maintain whole body insulin sensitivity, particularly in older animals or in genetically diabetic backgrounds, and mediates hepatic steatosis [17, 18]; endothelial PPAR γ is important in diet-induced hypertension [19] and lipid metabolism [20]; and mice with PPAR γ -deficient pancreatic beta cells show normal glucose homeostasis and retain antidiabetic responses to rosiglitazone despite showing islet hyperplasia on a chow diet and blunted islet expansion on a high fat diet [21]. Isoform-related functions of PPAR γ have also been determined. Global deficiency of PPAR γ 2, the predominate isoform expressed in adipocytes [22], with retention of PPAR γ 1 expression mimics adipocyte-specific deficiency of all PPAR γ isoforms [23]. Isoform-specific deficiency of PPAR γ 1 has not been reported.

Taken together, these studies began to elucidate the tissue and lineage-restricted functions of PPAR γ and its isoforms. However, the effects of generalized PPAR γ deficiency in the postnatal period remained unknown. Determining such effects is important for understanding how tissue-restricted and isoform-specific functions are integrated, which effects predominate, and which effects are rate limiting in different physiologic and pathophysiologic settings. Therefore, to determine the effects of generalized PPAR γ deficiency *in vivo*, we used the MORE-Cre (Mox2-Cre) allele [24] to conditionally delete PPAR γ in epiblast-derived tissues while sparing placental trophoblast. This approach rescued PPAR γ -deficient placental failure and produced live born mice with severe, generalized PPAR γ deficiency. Studies with these animals confirmed PPAR γ 's role in adipocyte differentiation, revealed new effects in glucose, insulin and lipid metabolism, extended the appreciation of PPAR γ function to circadian rhythms of behavior and metabolism and documented the feasibility of analyzing PPAR γ function in adults by genetic loss-of-function [25–27]. Subsequent experiments substituting Sox2^{Cre} for MORE^{Cre} to achieve more complete PPAR γ deletion in epiblast confirmed rescue of midgestation embryonic lethality while administering PPAR γ agonists produced fetal growth restriction with altered trophoblast and microvascular morphogenesis [28]. Angiogenesis-related gene expression was also altered in the latter stages of pregnancy. We now report that PPAR γ -deficient neonatal mice born from MORE^{Cre}-rescued gestations show near complete absence of adipose tissue at birth, severe alterations in lipid and glucose metabolism with functional insulin deficiency and diabetes and failure to thrive usually resulting in death by the second week of life. These findings suggest important but previously unappreciated consequences of PPAR γ 1 deficiency in the neonatal period either alone or in combination with PPAR γ 2 in lipid metabolism, glucose homeostasis and insulin sensitivity.

Results

Epiblast-restricted PPAR γ deficiency rescues placental failure and reveals neonatal lethality

Breeding PPAR $\gamma^{+/-}$ x PPAR $\gamma^{+/-}$ mice did not yield any PPAR $\gamma^{-/-}$ neonates among more than 500 live births (Table 1A) [5, 6]. In contrast, breeding PPAR $\gamma^{F/F}$ females to PPAR $\gamma^{+/-}$:MORE $^{+/Cre}$ males yielded substantial numbers of live PPAR $\gamma^{-/F}$:MORE $^{+/Cre}$ newborns (Table 1B). 95% of the floxed PPAR γ allele in adults that survive from these matings was recombined to the null allele [25]. More extensive recombination is expected in mice that die during the neonatal period such that these adult results likely underestimate the amount of recombination in the neonates studied here that succumb. In addition, PPAR γ mRNA was present but at very low levels in the small amounts of periuterine adipose tissue found in adult female mutant mice [25] suggesting that any such cells in these mosaic adults or neonates likely represent escape from recombination." Therefore, conditional epiblast-restricted recombination directed by the MORE Cre allele efficiently rescued embryonic lethality as previously reported [25] and similar to the results reported using Sox2 Cre [28]. However, both parental genotype matings produce fewer than expected neonates bearing placental tissues with heterozygous deficiency for PPAR γ (PPAR $\gamma^{-/+}$ in Table 1A or PPAR $\gamma^{-/F}$ in Table 1B) [29, 30].

PPAR $\gamma^{-/F}$:MORE $^{+/Cre}$ neonates were identifiable by gross inspection at birth displaying dermal hypopigmentation and a prominent interscapular concavity (Fig 1A). The latter reflected absence, or near absence of brown adipose tissue (BAT) (Fig 1B–1D). Occasionally, a small amount of residual tissue (as little as 5 mg could be appreciated visually) was present (Fig 1D). In

Table 1. Epiblast-restricted recombination rescues PPAR γ -deficient embryonic lethality.

A				
PPAR $\gamma^{+/-}$ x PPAR $\gamma^{+/-}$				
PPAR γ	O	E1	E2	
+/+	194 38%	127 25%	168 33%	
+/-	314 62%	254 50%	340 67%	
-/-	0 0%	127 25%	-	
B				
PPAR $\gamma^{F/F}$ x PPAR $\gamma^{+/-}$:MORE $^{+/Cre}$				
PPAR γ	MORE			
	+/+		+/Cre	
	O	E	O	E
+/F	127 27%	117 25%	141 30%	117 25%
-/F	96 21%	117 25%	104 22%	117 25%

For each genotype the tables show the number and percent of live born neonates observed (O) and expected assuming Mendelian inheritance (E). (A) PPAR $\gamma^{+/-}$ female x PPAR $\gamma^{+/-}$ male. (B) PPAR $\gamma^{F/F}$ female x PPAR $\gamma^{+/-}$:MORE $^{+/Cre}$ male. E1, expected assuming survival of all gestations until genotype determination. E2, expected assuming PPAR $\gamma^{-/-}$ embryonic lethality. Global PPAR γ deficiency is uniformly fatal prior to birth. In contrast, substantial numbers of PPAR $\gamma^{-/F}$:MORE $^{+/Cre}$ neonates are born with epiblast-restricted PPAR γ deficiency. However, fewer neonates than expected are observed from PPAR γ haploinsufficient placentas in the absence of MORE Cre (PPAR $\gamma^{+/-}$ and PPAR $\gamma^{-/F}$ in A and B, respectively). A. $p < 0.0001$ vs. E1; $p = 0.014$ vs. E2. B. $p = 0.012$, 0.021 and 0.044 observed vs. expected for all genotypes, for mice inheriting Cre and for mice not inheriting Cre, respectively [29, 30].

doi:10.1371/journal.pone.0160636.t001

addition, PPAR γ ^{-/-}:MORE^{+/-}Cre newborns were 9% smaller than control littermates at birth ($p = 0.002$, Fig 1E) and, despite successful nursing as judged by the presence of gastric milk, failed to gain weight postpartum: PPAR γ ^{-/-}:MORE^{+/-}Cre newborns were not significantly larger at P3 than at P1 ($p > 0.06$, Fig 1E). In contrast, control littermates gained weight daily between P0 and P3 ($p < 0.0003$ at each day, Fig 1E) and were 31% larger than PPAR γ ^{-/-}:MORE^{+/-}Cre neonates at P3 ($p = 0.00001$, Fig 1E). Significantly, the difference in birth weight was comparable to the weight of BAT in normal P0 neonates (~100 mg, data not shown) suggesting that other organs attained normal size during embryogenesis in the absence of PPAR γ . The majority of these extensively PPAR γ deficient neonates either failed to thrive (see Methods for criteria) and were euthanized at P5 or P8 or were less severely affected but found dead at P12 or P13 (Fig 1G, $p < 0.0001$, log-rank (Mantel-Cox) test compared to non-mutant animals). However, a small number (Fig 1G) survive to weaning thus enabling experiments in adults as previously reported [25, 27].

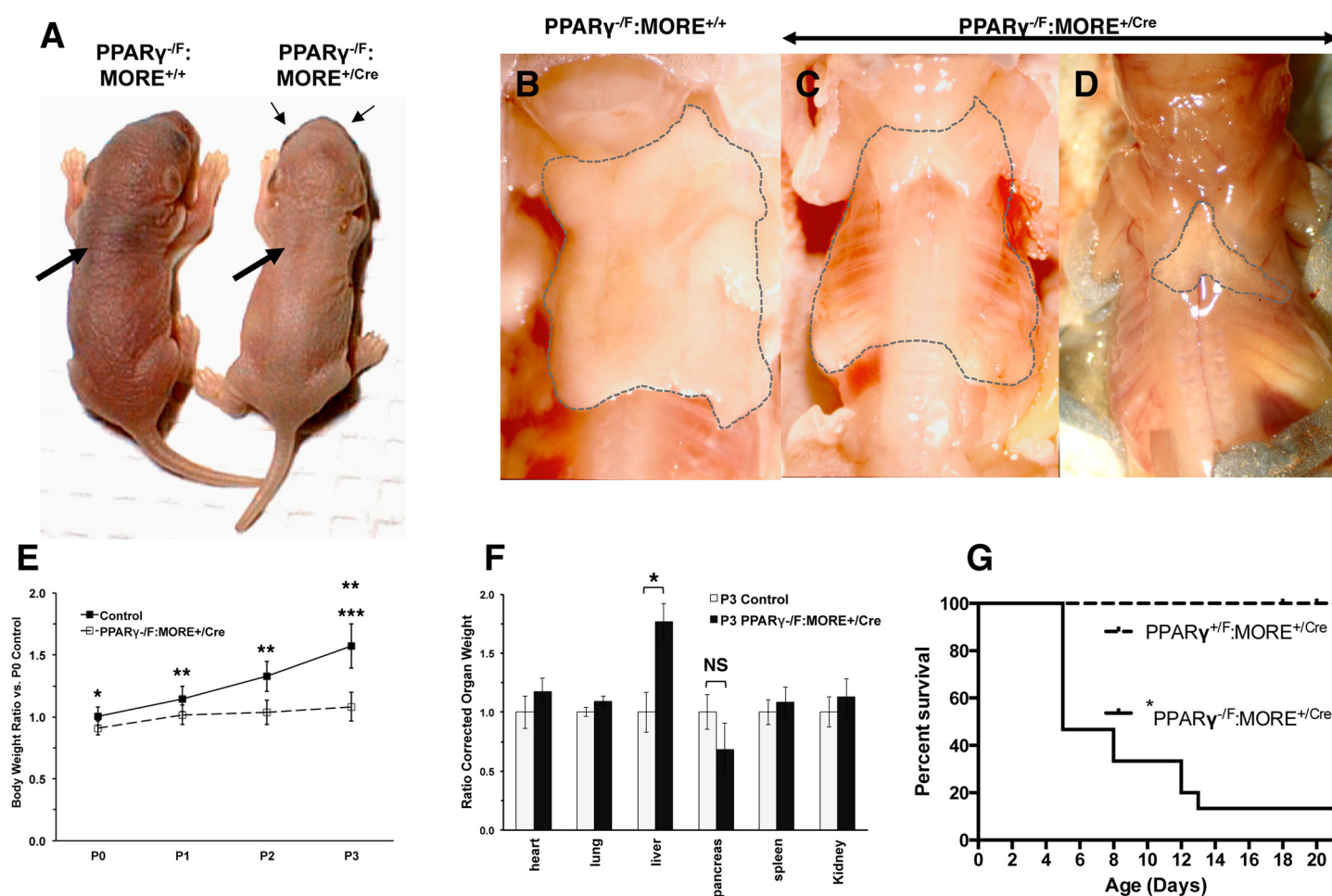

Fig 1. Failure to thrive and neonatal lethality in PPAR γ ^{-/-}:MORE^{+/-}Cre mice. (A) PPAR γ ^{-/-}:MORE^{+/-}Cre mice (right) show dermal hypopigmentation and an interscapular concavity (thick arrow, right panel) corresponding to the position of the interscapular brown fat pad in normal mice (thick arrow, left panel). Thin arrows designate retinal pigment indicating the paleness of this PPAR γ ^{-/-}:MORE^{+/-}Cre neonate is not due to albinism. (B-D) Interscapular adipose tissue was virtually absent in PPAR γ ^{-/-}:MORE^{+/-}Cre P3 neonates. The interscapular region contains BAT in control (dashed outline, B), but not in mutant (dashed outline, C) P3 neonates. Occasional mutants retained small amounts of interscapular tissue consisting primarily of white adipose tissue (WAT)-like tissue (dashed outline, D). (E) Body weight of neonatal mice from PPAR γ ^{+/-} x PPAR γ ^{-/-}:MORE^{+/-}Cre matings. PPAR γ ^{-/-}:MORE^{+/-}Cre mice are slightly smaller than littermates at birth (* $p < 0.002$), subsequently fail to gain weight in spite of apparently normal suckling and the appearance of a milk spot and are markedly smaller than littermates at P3 (*** $p = 0.00001$). In contrast, littermates gain weight daily (** $p < 0.0003$ vs. previous day). (F) Organ weights showing selective hepatomegaly in P3 PPAR γ ^{-/-}:MORE^{+/-}Cre mice (* $p < 0.05$; NS, $p > 0.05$). (G) Neonatal lethality of PPAR γ ^{-/-}:MORE^{+/-}Cre mice. The majority of PPAR γ ^{-/-}:MORE^{+/-}Cre mice were euthanized at humane endpoints or found dead between P5 and P13 (* $p < 0.0001$). In E and F "Control" indicates combined results for PPAR γ ^{+/-}:MORE^{+/-}, PPAR γ ^{-/-}:MORE^{+/-} and PPAR γ ^{+/-}:MORE^{+/-}Cre neonates.

doi:10.1371/journal.pone.0160636.g001

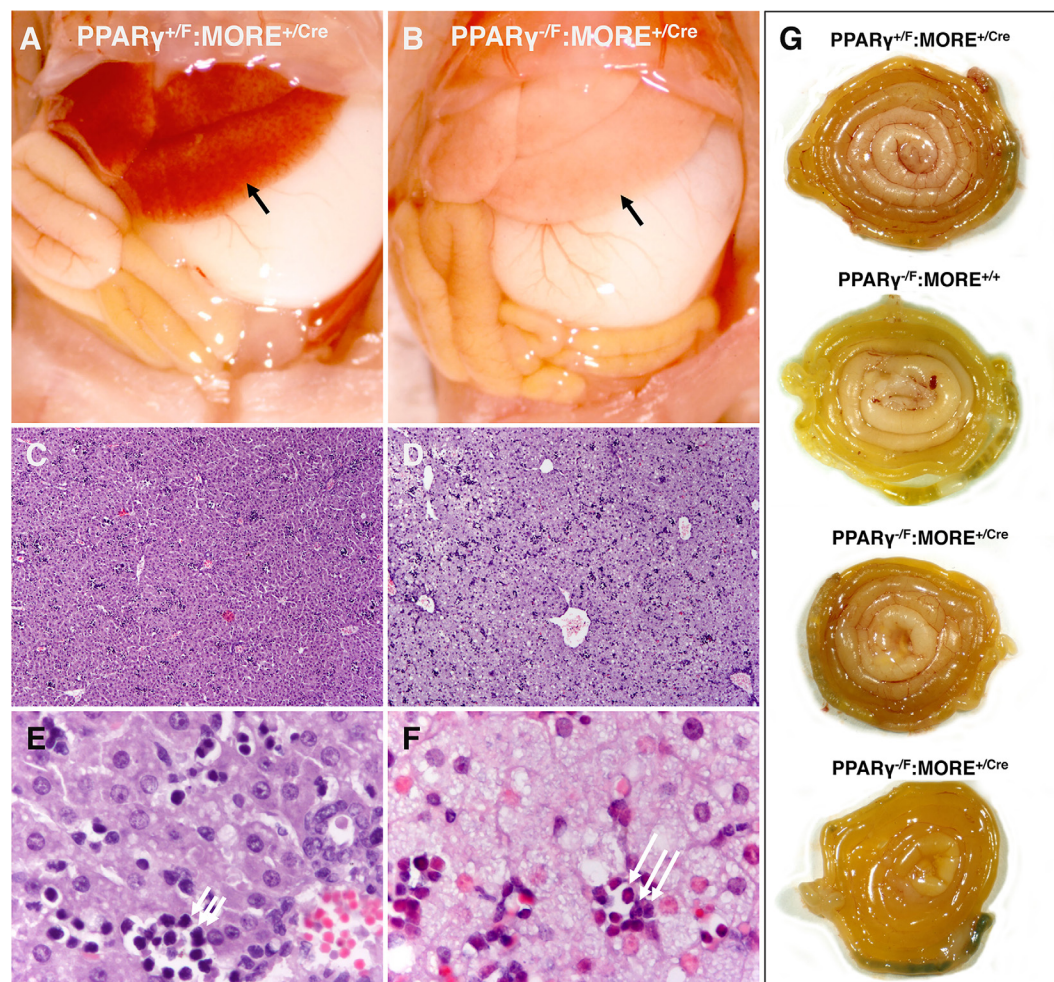

Fig 2. Hepatic steatosis and normal bowel in PPAR γ ^{-/-}:MORE^{+/Cre} neonatal mice. (A and B) The abdominal contents reveal pale, enlarged liver (arrows) in P3 PPAR γ ^{-/-}:MORE^{+/Cre} mice (B) compared to normal controls (A). (C–F) H & E histology of the liver reveals microvessicular steatosis and focal hepatitis in mutant mice (D and F) but absence of steatosis or inflammation and presence of normal extramedullary hematopoiesis in control mice (C and E). Short and long arrows in E and F distinguish normal extramedullary hematopoiesis (E) from acute inflammation (F with neutrophils) in control (E) and PPAR γ ^{-/-}:MORE^{+/Cre} (F) mice, respectively. (G) Gastrointestinal tracts were dissected from duodenum to rectum, loosely coiled on a flat surface with duodenum central and rectum peripheral, and photographed. PPAR γ -deficient small and large bowel is normal without evidence of ischemia, hemorrhage, inflammation or necrosis.

doi:10.1371/journal.pone.0160636.g002

Hepatomegaly, hepatitis and hepatocellular necrosis in PPAR γ deficient neonates

Livers of mutant mice were normal size and appearance at birth (not shown). However, P3 mutant mice showed marked hepatomegaly (Fig 1F) with macroscopic pallor (Fig 2A and 2B), microvessicular steatosis, and hepatocellular necrosis with associated acute hepatitis and hemorrhage (Fig 2C–2F and not shown). Extramedullary hematopoiesis, normal at this age (Fig 2C and 2E arrows) was greatly diminished or absent in mutant mice (Fig 2D and 2F). Instead, focal collections of neutrophils were frequent in mutant liver (Fig 2F arrows) immediately adjacent to steatotic hepatocytes reflecting active hepatitis. Pancreata of mutant mice were normal size at P3 (Fig 1F).

Small and large bowel were grossly normal in mutant neonates (Fig 2G) without gross or histologic evidence of ischemia, hemorrhage or necrosis (Fig 2G and not shown). The differences in gross appearance of bowel are consistent with normal variation and variable bowel contents.

Severe lipodystrophy with lipemia and hyperlipoproteinemia in PPAR γ deficient neonates

While the interscapular BAT fat pad was entirely absent in most mutant neonates (Fig 1A–1D) necropsy revealed normal size heart, lung, spleen and kidney at P3 (Fig 1F). In contrast, axillary, inguinal and gonadal WAT was well formed in control P3 neonatal mice (Fig 3A, 3B, 3D, 3F and 3H) but was largely absent in PPAR γ ^{-/-}:MORE^{+/-}:Cre animals (Fig 3A, 3C, 3E, 3G and 3I). In place of WAT were small amounts of fragile, wispy tissue with blood vessels rendered especially prominent in relief (Fig 3C) and lacking histologic evidence of maturing adipocytes (Fig 3G).

Prominent dermal hypopigmentation was also observed in mutant P3 neonates (Figs 1A, 3A, 3D and 3E). In addition, nascent subcutaneous adipose tissue, appreciated grossly in control skin as translucent, refractile collections (Fig 3D) and histologically as fibrovascular tissue with collections of recognizable adipocytes (Fig 3F inset), was also absent or severely reduced

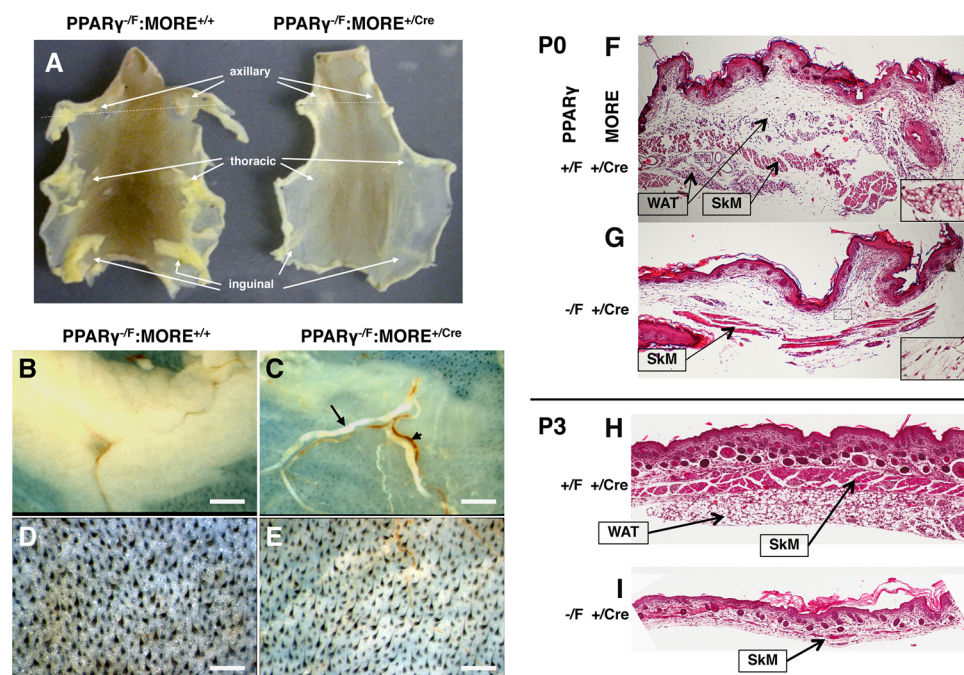

Fig 3. Lipodystrophy in PPAR γ ^{-/-}:MORE^{+/-}:Cre neonatal mice. Axillary, inguinal and subcutaneous WAT is significantly diminished and lacks mature adipocytes in PPAR γ ^{-/-}:MORE^{+/-}:Cre mice. (A–E) Skin was removed intact from euthanized P3 mice, restrained in a flattened position, fixed in 10% NBF and photographed from the deep aspect. PPAR γ ^{-/-}:MORE^{+/-}:Cre mice show greatly diminished axillary, thoracic and inguinal WAT (arrows in A) that contained wispy fibrovascular connective tissue, decreased mature adipocytes, and normal-appearing blood vessels (A, C, E, G, I) in place of well-formed WAT in controls (A, B, D PPAR γ ^{+/+}:MORE^{+/+}; F, H PPAR γ ^{+/+}:MORE^{+/+}:Cre). Control (D) but not mutant (E) skin also showed refractile collections of subcutaneous adipose tissue that were diffusely distributed both superficial and deep (arrows in F and H) to the panniculus carnosus and were largely lacking in mutant skin (G and I). Dashed lines in A indicate the planes of microtome sectioning used for the histologic images presented in F–I. Long and short arrows in C indicate grossly lipemic and non-lipemic blood, respectively. Dashed rectangles in F and G indicate the areas shown at higher power in the insets. Scale bars: B, C 3 mm; D, E 1 mm.

doi:10.1371/journal.pone.0160636.g003

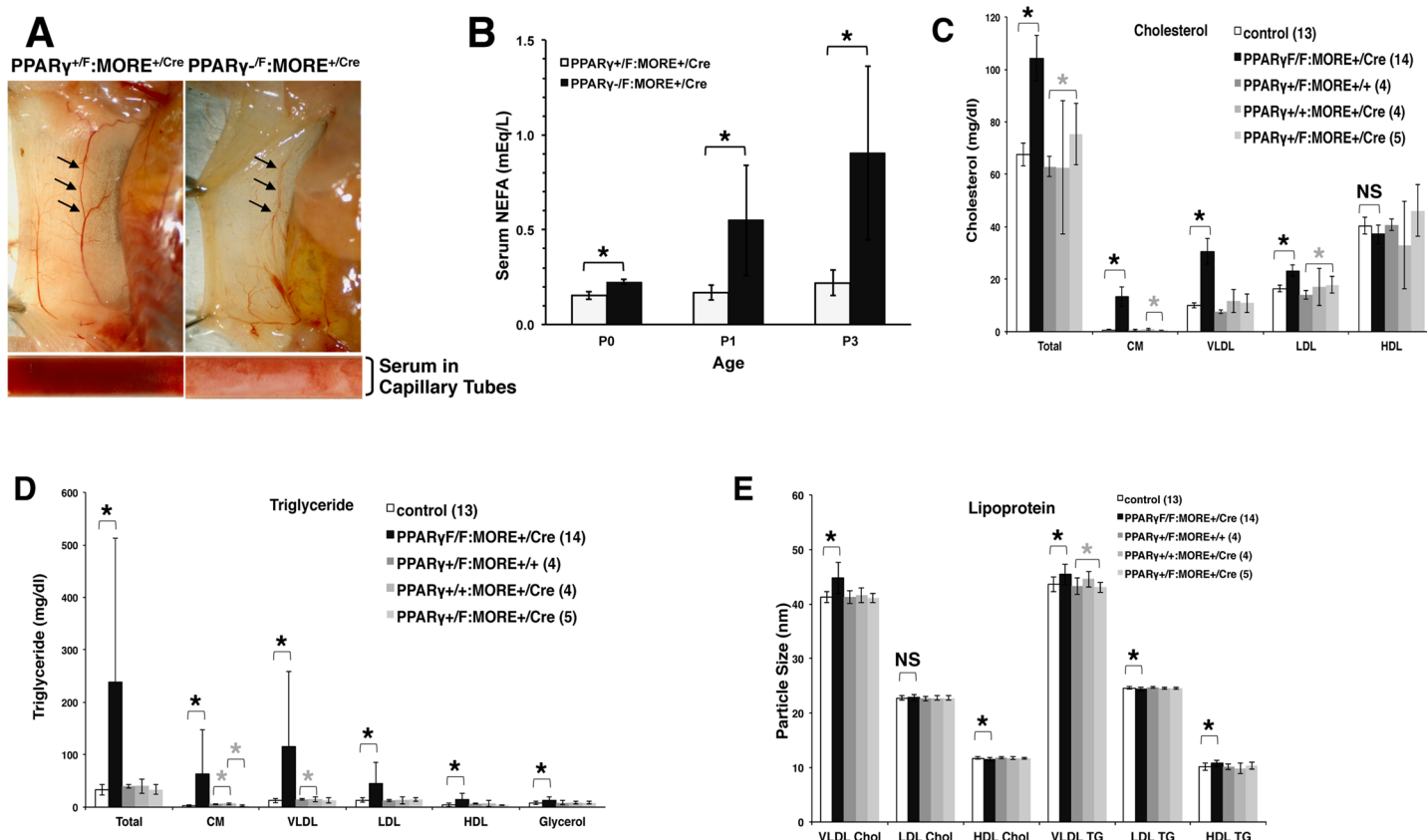

Fig 4. Lipemia with elevated serum lipids and lipoproteins in severely PPAR γ deficient PPAR $\gamma^{-/F}$:MORE $^{+/Cre}$ neonatal mice. (A) Grossly lipemic serum. Abdominal skin was reflected and viewed from the deep aspect. Blood in control mice is dark red (left, arrows). Blood in mutant mice is light pink (right, arrows) reflecting lipemia. Gross lipemia was also evident in serum viewed in capillary tubes as prepared from mutant (right) compared to control (left) mice. (B) Serum non-esterified fatty acid levels reveal lipemia in P0, P1 and P3 mutant neonates. (C-E) Serum was analyzed by FPLC followed by quantitative assay for cholesterol, triglyceride, glycerol and lipoprotein particle size. (C.) Total serum cholesterol was elevated approximately 50% in mutant neonatal mice including elevation of cholesterol content in chylomicrons, VLDL and LDL but not in HDL. (D) Total serum triglyceride was elevated almost ten-fold in mutant neonatal mice with significant elevation in triglyceride content of chylomicrons, VLDL, LDL and HDL and elevation of total serum glycerol. (E) VLDL particles carrying cholesterol and triglyceride and HDL carrying triglyceride were 8%, 4% and 6% larger in diameter, respectively, in mutant neonatal mice while other values varied by less than 2%. * $p < 0.05$; NS, $p > 0.05$. "Control" indicates combined values for PPAR $\gamma^{+/F}$:MORE $^{+/+}$, PPAR $\gamma^{+/+}$:MORE $^{+/Cre}$ and PPAR $\gamma^{+/F}$:MORE $^{+/Cre}$ neonates. The numbers of mice analyzed of each genotype is indicated in parentheses. Black asterisks, statistically significant difference between PPAR γ -deficient neonates and pooled control groups. Grey asterisks, statistically significant difference between the control groups indicated. See also S1 Table.

doi:10.1371/journal.pone.0160636.g004

in PPAR $\gamma^{-/F}$:MORE $^{+/Cre}$ neonates (Fig 3E and 3G inset). Instead, mutant subcutis often contained small amounts of skeletal muscle (panniculus carnosus) directly opposed to dermis without the intervening and/or surrounding adipocyte collections present in controls. By P3 well-formed subcutaneous adipose tissue was present in controls (Fig 3H) but largely absent in mutants (Fig 3I).

Mutant neonatal mice were also markedly lipemic. This was immediately apparent as pink/white blood readily observed *in vivo* and *ex vivo* (Fig 3C long arrow, Fig 4A) and was due in part to a 4-5-fold elevation of free fatty acids in serum (Fig 4B and not shown). FPLC and quantitative assay for serum lipoprotein and lipids revealed that total serum cholesterol was also elevated approximately 50% in mutant neonatal mice including elevation of cholesterol content in chylomicrons, VLDL and LDL but not in HDL (Fig 4C). More strikingly, total serum triglyceride was elevated almost ten-fold, with significant elevation in triglyceride content of chylomicrons, VLDL, LDL and HDL and elevation of total serum glycerol (Fig 4D). In

addition, lipoprotein particle size was altered in mutants (Fig 4E): VLDL particles carrying cholesterol and triglyceride and HDL carrying triglyceride were 8%, 4% and 6% larger in diameter, respectively, while other values, some showing statistically significant differences, varied by less than 2%. Despite some statically significant differences (Fig 4C–4E, grey asterisks) the three different control genotypes used in these experiments each show the same phenotype relative to the PPAR γ -deficient group and are more similar to each other than they are to PPAR γ -deficient neonates (Fig 4C and 4E and S1 Table).

Severe diabetes mellitus with ketosis and relative insulin deficiency in PPAR γ deficient neonates

PPAR γ -deficient neonates were severely diabetic beginning at P1 (serum glucose at P3 355 \pm 155 mg/dL in MORE^{+/Cre}:PPAR γ ^{-/-}, n = 7 vs. 91 \pm 11 mg/dL in MORE^{+/Cre}:PPAR γ ^{+/F}, n = 6,

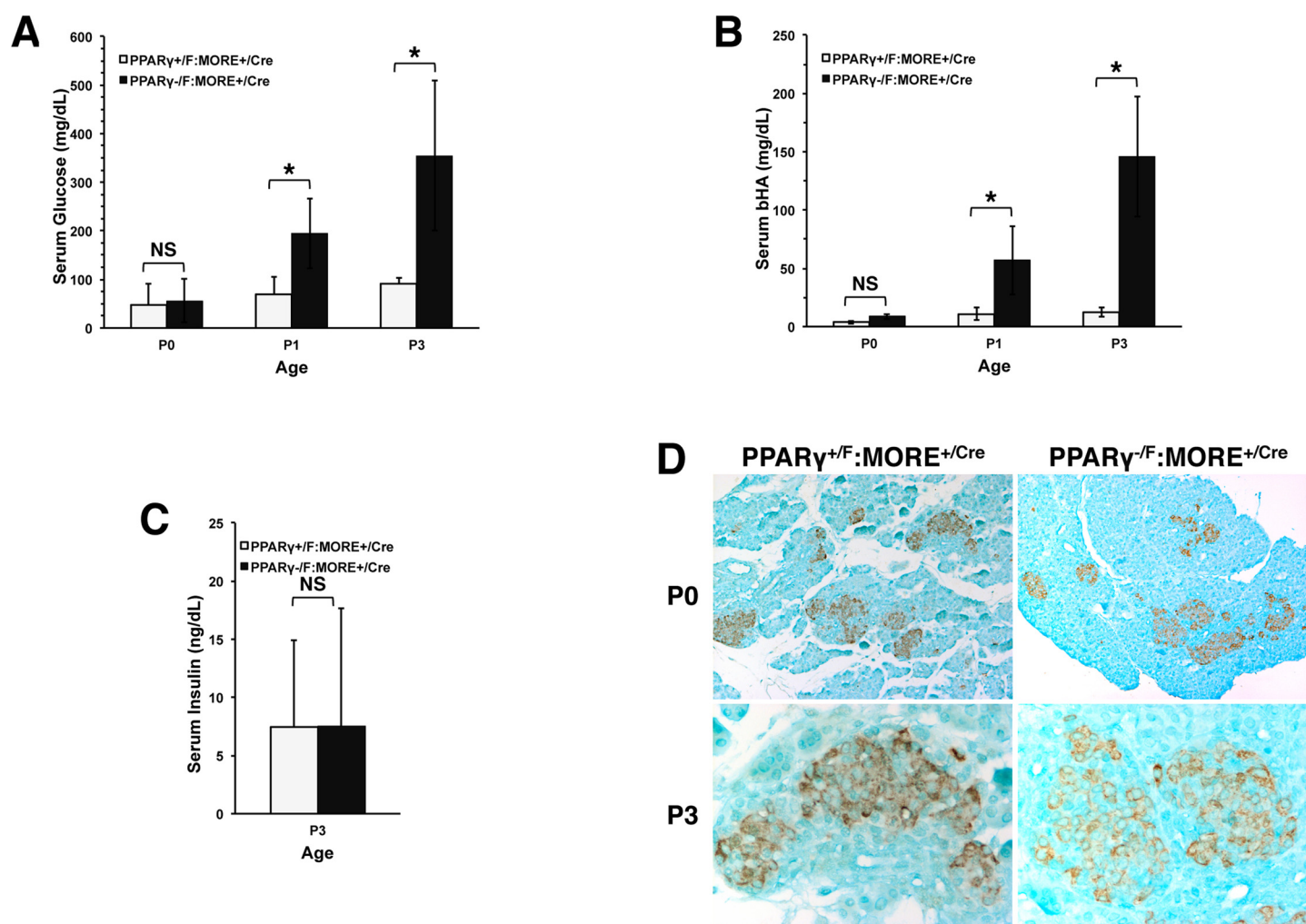

Fig 5. Diabetes mellitus and relative insulin deficiency in severely PPAR γ deficient PPAR γ ^{-/-}:MORE^{+/Cre} neonatal mice. (A) Serum glucose levels reveal severe diabetes mellitus in P1 and P3, but not P0, mutant neonates. (B) Serum BHA levels reveal ketonemia in P1 and P3, but not P0, mutant neonates. (C) Normal serum insulin in diabetic P3 mutant mice. (D) IHC for insulin in pancreatic islet beta cells of wild type and severely PPAR γ -deficient PPAR γ ^{-/-}:MORE^{+/Cre} neonatal mice. Comparable staining is observed in pancreas from P0 (upper panels) mutant (right) and control (left) mice. At P3 (lower panels), pancreas from mutant mice (right) shows less intense and more diffuse staining for insulin than pancreas from control mice (left). Mutant pancreas reproducibly showed greener counter staining than wild type likely reflecting systemic effects on pancreatic cells in mutant neonates even at P0. In A–C: * p < 0.05; NS, p > 0.05.

doi:10.1371/journal.pone.0160636.g005

$p = 0.0008$) with ketonemia (Fig 5A and 5B, respectively). Although insulin resistance was anticipated in these PPAR γ -deficient, severely lipodystrophic animals, circulating insulin levels were “inappropriately” normal (7.6 ± 10.1 ng/ml in MORE^{+Cre}:PPAR γ ^{-F}, $n = 7$, vs. 7.4 ± 7.4 ng/ml in MORE^{+Cre}:PPAR γ ^{+F}, $n = 6$, $P = 0.98$) (Fig 5C). In addition, while pancreatic islets were approximately normal in size and distribution (Fig 5D) IHC revealed decreased intensity insulin staining in presumptive pancreatic islet beta cells of PPAR γ ^{-F}:MORE^{+Cre} compared to control neonates at P3 (Fig 5D bottom) while insulin staining was more comparable at P0 (Fig 5D top).

Discussion

Despite numerous studies of tissue-restricted and isoform-specific functions of PPAR γ determining the integrated functional consequences of this pleiotropic regulator of adipogenesis, insulin sensitivity and glucose homeostasis *in vivo* has remained problematic because PPAR γ -deficient placental failure uniformly causes embryonic lethality [8–12, 15–23]. To address this important issue we generated mice with global PPAR γ deficiency using a targeted Cre “knock-in”/null allele of Mox2 (MORE^{Cre}) that unexpectedly is expressed in derivatives of epiblast but not trophoblast or primitive endoderm. Such expression, that does not mirror expression of endogenous Mox2 is probably related to sequences retained in the mutant allele including a phosphoglycerate kinase “promoter” used to drive neo^r expression in embryonic stem cells [24]. The MORE^{Cre} allele provided a convenient experimental tool to differentiate extraembryonic from embryonic gene expression and produce live born mice with mutations, such as PPAR γ ^{-F}, that are normally embryo-lethal due to placental failure. Although MORE^{Cre/Cre} mice die young, MORE^{+Cre} mice (obtained from Dr. Philippe Soriano) used in the experiments reported here exhibited only mild muscular weakness, as reported [24], but normal breeding performance in our colony.

Our observation of survival to birth of PPAR γ ^{-F}:MORE^{+Cre} embryos is consistent with intrinsic placental failure [5, 6], rather than effects in embryos per se, as the cause of embryonic lethality in globally deficient PPAR γ gestations: functionally heterozygous PPAR γ ^{-F} trophoblast in the context of epiblast-restricted expression of MORE^{Cre} rescues null-lethal placental failure. In addition, the compromised survival observed by gestations with heterozygous PPAR γ deficiency (Table 1A and 1B) is consistent with the structural abnormalities reported in PPAR γ ^{+/-} placentas that are similar to, but less severe than, those leading to uniform lethality in PPAR γ ^{-/-} placentas [5, 6]. Future studies to identify embryos undergoing intrauterine demise with PPAR γ ^{+/-} placentas will validate this prediction and help determine why haploinsufficient embryos are underrepresented.

To our knowledge PPAR γ ^{-F}:MORE^{+Cre} mice provide the most severe model of global postnatal PPAR γ deficiency studied to date: the vast majority of cells in the tissues examined from mosaic PPAR γ ^{-F}:MORE^{+Cre} mice are genotypically PPAR γ ^{-/-} [25] resulting in severe and global functional PPAR γ deficiency. The few PPAR γ ^{-F}:MORE^{+Cre} mice that survive to weaning allow studies of severe PPAR γ deficiency in adults as previously reported [25–27]. Sox2^{Cre}, which potentially provides more efficient recombination in epiblast [31], has been used to study PPAR γ in placenta [28] and may produce more complete PPAR γ deficiency in embryos. However, the low viability of PPAR γ ^{-F}:MORE^{+Cre} neonates (Fig 1G) suggests that more efficient recombination by Sox2^{Cre} may also decrease the hypothesized mosaic rescue and result in uniform neonatal lethality thus precluding studies in adults. In this case future comparisons of MORE^{Cre} and Sox2^{Cre} may elucidate the tissues and cell types in which PPAR γ is required for survival beyond the neonatal period.

PPAR γ ^{-F}:MORE^{+Cre} neonates were immediately recognizable by gross inspection at birth by virtue of their dermal hypopigmentation and absence of an interscapular brown fat pad. They also displayed diminished subcutaneous adipose tissue examined both grossly and

histologically. These observations are consistent with the conclusion from numerous previous studies that PPAR γ is required to form mature adipose tissue in adults. Small amounts of residual interscapular tissue and small numbers of differentiated adipocytes that were observed in a few PPAR $\gamma^{-/F};\text{MORE}^{+/Cre}$ neonates probably resulted from escape from recombination of a small number of PPAR $\gamma^{-/F}$, functionally heterozygous cells that still express PPAR γ allowing them to enter and expand within the adipocyte lineages in these mosaic animals. Other cells present at sites normally undergoing adipogenesis may include stromal cells and adipocyte precursors whose differentiation from mesenchymal progenitors does not require PPAR γ [9, 22, 32, 33]. Organogenesis was otherwise largely normal in PPAR $\gamma^{-/F};\text{MORE}^{+/Cre}$ mice that were only 9% smaller than control littermates at birth, primarily reflecting absence of the interscapular BAT fat pad. However, such mice failed to gain weight despite nursing successfully and eventually died between P5 and P13 with virtual absence of brown and white adipose tissue, severe hepatic steatosis, lipemia, functional insulin deficiency and diabetes with ketosis. The fact that most of these effects were not observed in mice with either global deficiency of PPAR γ 2 or deficiency of both PPAR γ 1 and PPAR γ 2 specifically in adipocytes or several other cell types [11–23] suggests that they reflect previously unappreciated functions of PPAR γ 1 in one or more tissues either alone or in combination with PPAR γ 2.

Gastrointestinal bleeding was observed in the viable PPAR $\gamma^{-/-}$ neonate produced by wild type tetraploid rescue [6]. In contrast, none of five PPAR $\gamma^{-/F};\text{MORE}^{+/Cre}$ neonates examined in the current report showed ischemia, hemorrhage or necrosis of small or large bowel suggesting that the original observation was not related solely to PPAR γ deficiency. However, we cannot exclude the possibility that small numbers of PPAR γ -expressing cells present in PPAR $\gamma^{-/F};\text{MORE}^{+/Cre}$ mosaic mice are sufficient to rescue a PPAR γ -deficient ischemic bowel phenotype. More subtle effects in small and large bowel that might result from PPAR γ deficiency remain to be evaluated.

PPAR $\gamma^{-/F};\text{MORE}^{+/Cre}$ neonates were diabetic with normal plasma insulin suggesting that although insulin was expressed by pancreatic β -cells quantitative insulin production, glucose sensing and/or insulin secretion was impaired in the absence of PPAR γ . Onset of severe lipemia soon after birth likely reflects the paucity of adipocytes and the resultant inability to store the large amounts of triglyceride and cholesterol newly encountered during the transition from low fat intrauterine nutrition to the high fat diet of nursing. Elevated serum lipids are associated with exacerbation of acute pancreatitis (“lipotoxicity”) and lipoapoptosis is a prominent feature of diabetes [34, 35] suggesting that lipemia may contribute to diabetes in PPAR $\gamma^{-/F};\text{MORE}^{+/Cre}$ neonates. Defects in insulin secretion have also been reported secondary to absence of BAT [36] suggesting that diminished BAT in PPAR $\gamma^{-/F};\text{MORE}^{+/Cre}$ neonates may also impair glucose metabolism *via* effects on insulin release. However, even if insulin is quantitatively decreased in PPAR $\gamma^{-/F};\text{MORE}^{+/Cre}$ pancreas this is unlikely to fully explain the inappropriately normal levels of circulating insulin observed in the presence of extreme hyperglycemia (Fig 5A and 5C). In contrast to neonates, PPAR $\gamma^{-/F};\text{MORE}^{+/Cre}$ mice that survive to adulthood show normal serum glucose with greatly elevated plasma insulin [25, 26] suggesting insulin resistance and consistent with predictions from cell culture and pharmacologic studies. The reasons for these differences between neonatal and adult PPAR $\gamma^{-/F};\text{MORE}^{+/Cre}$ mice are unclear but may be related to factors that allowed the latter mosaic animals to escape neonatal lethality. In addition, mice with PPAR γ -deficient pancreatic β -cells show normal glucose homeostasis despite abnormalities in islet mass [21]. It thus seems likely that insulin resistance and defective insulin delivery to the circulation may combine to produce especially severe glucose intolerance in PPAR $\gamma^{-/F};\text{MORE}^{+/Cre}$ neonates and that this combination of defects does not persist in those animals that survive to adulthood. For example, changes in PI3K, FOXO or in insulin and IGF1 receptors can have competing effects on glucose and insulin metabolism that could help explain why surviving PPAR γ -deficient adults are euglycemic with elevated

plasma insulin [25]. However, investigating these and other molecular hypotheses will first require determining which tissues are responsible for these PPAR γ -deficient phenotypes. As a practical matter administering exogenous insulin to PPAR γ ^{-F}:MORE^{+Cre} neonates may transiently improve glucose tolerance and prevent neonatal lethality thus extending survival of a greater fraction of PPAR γ -deficient animals for experimental analysis as adults.

Conclusions

PPAR γ -deficient neonatal mice were rescued from embryonic lethality by epiblast-restricted recombination and showed marked lipodystrophy with diabetes but inappropriately “normal” levels of serum insulin. This constellation of features suggests that PPAR γ 1 plays previously unappreciated functions during the neonatal period either alone or in combination with PPAR γ 2 in lipid metabolism, glucose homeostasis and insulin sensitivity.

Materials and Methods

Mice

All animal procedures were performed in accordance with the recommendations in the Guide for the Care and Use of Laboratory Animals of the National Institutes of Health and were approved by the Center for Animal Resources and Comparative Medicine at Harvard Medical School. All efforts were made to minimize suffering. Mice bearing the MORE^{Cre} allele in a 129/SvSor genetic background [24] and mice bearing a floxed allele of PPAR γ in a mixed 129/Sv: C57BL/6:FVB genetic background [37], obtained from Drs. Philippe Soriano and Dr. Frank Gonzalez, respectively, were maintained in a SPF barrier colony on standard lab chow and water ad libitum. Copulation plugs from virgin female mice mated with male mice were detected between 7 AM and 12 pm and defined day 0.5 (P0.5) of gestation. Newborn mice were genotyped on the day of birth. Health status was monitored daily thereafter until P22 and weights were recorded daily on P0-P3 in 20 neonatal animals. Animal suffering and distress were minimized by euthanasia when humane endpoints were met. Animals were euthanized by decapitation when they failed to grow, showed decreased skin turgor reflecting dehydration and were debilitated with decreased mobility that impaired suckling. This occurred at P5 and P8 in 11 and 3 animals, respectively. Two and one PPAR γ ^F:MORE^{Cre}/+ mutant animals were found dead at P12 and P13, respectively without meeting the criteria for euthanasia on the previous day. Three mutant animals that did not meet the criteria for euthanasia survived throughout the observation period and became eligible for experiments as adults. None of the non-mutant animals met the criteria for euthanasia or died during the observation period. Genotypes reported are those at the time of fertilization as deduced from analysis of neonatal tissue biopsies by allele-specific PCR as described previously [38]. Subsequent MORE-Cre-mediated recombination during embryogenesis produced extensive mosaicism at the time of genotype determination in mice bearing both a MORE^{Cre} and PPAR γ ^F allele. Necropsies were performed essentially as described [39].

Histology and Immunohistochemistry

Tissues were fixed (10% neutral buffered formalin) for 24 hours by immersion after dissection with or without preliminary vascular infusion with 10% neutral buffered formalin beginning in the left ventricle. Eight- μ m paraffin sections were stained with hematoxylin and eosin or were immunostained for insulin using DAB as chromogen and Methyl Green as counterstain as described [40]. Images were obtained either using Nikon digital camera or Aperio ScanScope

XT at 40 x lens setting by the Tissue Microarray and Imaging Core Facility of the Dana-Farber/Harvard Cancer Center.

Serum Chemistry

Neonatal mice were euthanized by decapitation using a fresh blade. A capillary micropipette was used to transfer blood from the decapitation site to a 1.5 ml microcentrifuge tube. After 15 minutes tubes were centrifuged at room temperature and the serum layer was transferred to a fresh tube and stored at -8°C until analyzed. Glucose, β -hydroxybutyrate and NEFA were determined by enzymatic assay with chromogenic substrates (Sigma Chemical GAGO20-1KT, MAK041-1KT and MAK044-1KT, respectively). Insulin was determined by radioimmunoassay (Linco Research/EMD Millipore Sensitive Rat Insulin RIA). FPLC, determination of serum lipoproteins, and assay of triglyceride, glycerol and cholesterol was done by LipoSEARCH Analysis at Skylight Biotech, Inc., Tokyo, Japan.

Statistical analysis

Values presented are mean \pm standard deviation. Weights and serum chemistry were compared using Student's t-test. Inheritance was compared by Chi-square test and Binomial test for all genotypes and for pairs of genotypes, respectively. Survival was compared by log-rank Mantel-Cox test. P-value of 0.05 was taken to indicate statistically significant differences between the populations sampled. Statistical analyses were performed using GraphPad Prism version 6 software for Macintosh (GraphPad Software, San Diego, CA, USA).

Supporting Information

S1 Table. (related to Fig 4C–4E) Serum lipoprotein and lipids values obtained by FPLC and quantitative assay for individual and pooled control groups and for PPAR γ -deficient neonates. The number of mice analyzed of each genotype is indicated in parentheses. These data are presented in graphical form in Fig 4C–4E. Grey backgrounds and white text indicate statistically significant differences between the groups indicated in the table. Some of these neonates are from matings of PPAR $\gamma^{+/F}$:MORE $^{+/Cre}$ females and PPAR $\gamma^{-/F}$ males. In such neonates inheriting maternal MORE Cre it is not possible to determine if their paternal PPAR γ allele is PPAR γ^{-} or PPAR γ^F because near-complete recombination renders the latter undetectable as PPAR γ^F . Data from these mice is combined with neonates with unambiguous inheritance of a PPAR γ^F allele. If the allele in question is designated “N” the problematic genotypes are PPAR $\gamma^{+/N}$:MORE $^{+/Cre}$ and PPAR $\gamma^{F/N}$:MORE $^{+/Cre}$ and their data is combined with unambiguous PPAR $\gamma^{+/F}$:MORE $^{+/Cre}$ and PPAR $\gamma^{F/F}$:MORE $^{+/Cre}$ neonates, respectively. (PDF)

Acknowledgments

We are grateful to Dr. Geraldine Pinkus for assistance with immunohistochemistry for insulin and to Dr. Bernard Rosner for assistance with statistical analysis of survival data.

Author Contributions

Conceived and designed the experiments: DSM SZD RMM.

Performed the experiments: PEO XZY VMD DSM MAD.

Analyzed the data: DSM.

Wrote the paper: DSM SZD RMM.

References

1. Lehmann JM, Moore LB, Smith-Oliver TA, Wilkison WO, Willson TM, Kliewer SA. An antidiabetic thiazolidinedione is a high affinity ligand for peroxisome proliferator-activated receptor gamma (PPAR gamma). *J Biol Chem*. 1995; 270(22):12953–6. PMID: [7768881](#).
2. Beaven SW, Tontonoz P. Nuclear receptors in lipid metabolism: targeting the heart of dyslipidemia. *Annu Rev Med*. 2006; 57:313–29. doi: [10.1146/annurev.med.57.121304.131428](#) PMID: [16409152](#).
3. Evans RM, Barish GD, Wang YX. PPARs and the complex journey to obesity. *Nat Med*. 2004; 10(4):355–61. PMID: [15057233](#).
4. Shulman AI, Mangelsdorf DJ. Retinoid x receptor heterodimers in the metabolic syndrome. *N Engl J Med*. 2005; 353(6):604–15. PMID: [16093469](#).
5. Kubota N, Terauchi Y, Miki H, Tamemoto H, Yamauchi T, Komeda K, et al. PPAR gamma mediates high-fat diet-induced adipocyte hypertrophy and insulin resistance. *Mol Cell*. 1999; 4(4):597–609. PMID: [10549291](#).
6. Barak Y, Nelson MC, Ong ES, Jones YZ, Ruiz-Lozano P, Chien KR, et al. PPAR gamma is required for placental, cardiac, and adipose tissue development. *Molecular Cell*. 1999; 4(4):585–95. PMID: [249WR-0013](#) 249WR: Document Delivery available.
7. Wright HM, Clish CB, Mikami T, Hauser S, Yanagi K, Hiramatsu R, et al. A synthetic antagonist for the peroxisome proliferator-activated receptor gamma inhibits adipocyte differentiation. *J Biol Chem*. 2000; 275(3):1873–7. PMID: [10636887](#).
8. Milstone DS, Bradwin G, Mortensen RM. Simultaneous Cre catalyzed recombination of two alleles to restore neomycin sensitivity and facilitate homozygous mutations. *Nucleic Acids Res*. 1999; 27(15): e10. PMID: [0010454629](#).
9. Rosen ED, Sarraf P, Troy AE, Bradwin G, Moore K, Milstone DS, et al. PPAR gamma is required for the differentiation of adipose tissue in vivo and in vitro. *Molecular Cell*. 1999; 4(4):611–7. PMID: [249WR-0015](#) 249WR: Document Delivery available.
10. Moore KJ, Rosen ED, Fitzgerald ML, Randow F, Andersson LP, Altshuler D, et al. The role of PPAR-gamma in macrophage differentiation and cholesterol uptake. *Nat Med*. 2001; 7(1):41–7. PMID: [11135614](#).
11. Duan SZ, Ivashchenko CY, Russell MW, Milstone DS, Mortensen RM. Cardiomyocyte-specific knock-out and agonist of peroxisome proliferator-activated receptor-gamma both induce cardiac hypertrophy in mice. *Circ Res*. 2005; 97(4):372–9. PMID: [16051889](#).
12. He W, Barak Y, Hevener A, Olson P, Liao D, Le J, et al. Adipose-specific peroxisome proliferator-activated receptor gamma knockout causes insulin resistance in fat and liver but not in muscle. *Proc Natl Acad Sci U S A*. 2003; 100(26):15712–7. PMID: [14660788](#).
13. Imai T, Takakuwa R, Marchand S, Dentz E, Bornert JM, Messaddeq N, et al. Peroxisome proliferator-activated receptor gamma is required in mature white and brown adipocytes for their survival in the mouse. *Proc Natl Acad Sci U S A*. 2004; 101(13):4543–7. PMID: [15070754](#).
14. Jones JR, Barrick C, Kim KA, Lindner J, Blondeau B, Fujimoto Y, et al. Deletion of PPARgamma in adipose tissues of mice protects against high fat diet-induced obesity and insulin resistance. *Proc Natl Acad Sci U S A*. 2005; 102(17):6207–12. PMID: [15833818](#).
15. Hevener AL, He W, Barak Y, Le J, Bandyopadhyay G, Olson P, et al. Muscle-specific Pparg deletion causes insulin resistance. *Nat Med*. 2003; 9(12):1491–7. PMID: [14625542](#).
16. Norris AW, Chen L, Fisher SJ, Szanto I, Ristow M, Jozsi AC, et al. Muscle-specific PPARgamma-deficient mice develop increased adiposity and insulin resistance but respond to thiazolidinediones. *J Clin Invest*. 2003; 112(4):608–18. PMID: [12925701](#).
17. Gavrilova O, Haluzik M, Matsusue K, Cutson JJ, Johnson L, Dietz KR, et al. Liver peroxisome proliferator-activated receptor gamma contributes to hepatic steatosis, triglyceride clearance, and regulation of body fat mass. *J Biol Chem*. 2003; 278(36):34268–76. PMID: [12805374](#).
18. Matsusue K, Haluzik M, Lambert G, Yim SH, Gavrilova O, Ward JM, et al. Liver-specific disruption of PPARgamma in leptin-deficient mice improves fatty liver but aggravates diabetic phenotypes. *J Clin Invest*. 2003; 111(5):737–47. PMID: [12618528](#).
19. Nicol CJ, Adachi M, Akiyama TE, Gonzalez FJ. PPARgamma in endothelial cells influences high fat diet-induced hypertension. *Am J Hypertens*. 2005; 18(4 Pt 1):549–56. PMID: [15831367](#).
20. Kanda T, Brown JD, Orasanu G, Vogel S, Gonzalez FJ, Sartoretto J, et al. PPARgamma in the endothelium regulates metabolic responses to high-fat diet in mice. *J Clin Invest*. 2009; 119(1):110–24. doi: [10.1172/JCI36233](#) PMID: [19065047](#); PubMed Central PMCID: PMC2613459.

21. Rosen ED, Kulkarni RN, Sarraf P, Ozcan U, Okada T, Hsu CH, et al. Targeted elimination of peroxisome proliferator-activated receptor gamma in beta cells leads to abnormalities in islet mass without compromising glucose homeostasis. *Mol Cell Biol*. 2003; 23(20):7222–9. PMID: [14517292](#); PubMed Central PMCID: PMC230305.
22. Tontonoz P, Hu E, Graves RA, Budavari AI, Spiegelman BM. mPPAR gamma 2: tissue-specific regulator of an adipocyte enhancer. *Genes Dev*. 1994; 8(10):1224–34. PMID: [7926726](#).
23. Zhang J, Fu M, Cui T, Xiong C, Xu K, Zhong W, et al. Selective disruption of PPARgamma 2 impairs the development of adipose tissue and insulin sensitivity. *Proc Natl Acad Sci U S A*. 2004; 101(29):10703–8. PMID: [15249658](#).
24. Tallquist MD, Soriano P. Epiblast-restricted Cre expression in MORE mice: a tool to distinguish embryonic vs. extra-embryonic gene function. *Genesis*. 2000; 26(2):113–5. PMID: [10686601](#).
25. Duan SZ, Ivashchenko CY, Whitesall SE, D'Alecy LG, Duquaine DC, Brosius FC, et al. Hypotension, lipodystrophy, and insulin resistance in generalized PPARgamma-deficient mice rescued from embryonic lethality. *J Clin Invest*. 2007; 117(3):812–22. PMID: [17304352](#).
26. Duan SZ, Usher MG, Foley ELT, Milstone DS, Brosius FC 3rd, Mortensen RM. Sex dimorphic actions of rosiglitazone in generalised peroxisome proliferator-activated receptor-gamma (PPAR-gamma)-deficient mice. *Diabetologia*. 2010; 53(7):1493–505. doi: [10.1007/s00125-010-1748-2](#) PMID: [20401461](#); PubMed Central PMCID: PMC2896206.
27. Yang G, Jia Z, Aoyagi T, McClain D, Mortensen RM, Yang T. Systemic PPARgamma deletion impairs circadian rhythms of behavior and metabolism. *PLoS One*. 2012; 7(8):e38117. doi: [10.1371/journal.pone.0038117](#) PMID: [22899986](#); PubMed Central PMCID: PMC3416825.
28. Nadra K, Quignodon L, Sardella C, Joye E, Mucciolo A, Chrast R, et al. PPARgamma in placental angiogenesis. *Endocrinology*. 2010; 151(10):4969–81. doi: [10.1210/en.2010-0131](#) PMID: [20810566](#).
29. Maxwell AE. *Analysing Qualitative Data*. Methuen's Monographs On Applied Probability and Statistics. 1971.
30. Rosner B. *Fundamentals of biostatistics*. 7th ed. Boston: Brooks/Cole, Cengage Learning; 2011. xvii, 859 p. p.
31. Hayashi S, Lewis P, Pevny L, McMahon AP. Efficient gene modulation in mouse epiblast using a Sox2Cre transgenic mouse strain. *Gene Expr Patterns*. 2002; 2(1–2):93–7. PMID: [12617844](#).
32. Chawla A, Schwarz EJ, Dimaculangan DD, Lazar MA. Peroxisome proliferator-activated receptor (PPAR) gamma: adipose-predominant expression and induction early in adipocyte differentiation. *Endocrinology*. 1994; 135(2):798–800. PMID: [8033830](#).
33. Wu Z, Rosen ED, Brun R, Hauser S, Adelmant G, Troy AE, et al. Cross-regulation of C/EBP alpha and PPAR gamma controls the transcriptional pathway of adipogenesis and insulin sensitivity. *Mol Cell*. 1999; 3(2):151–8. PMID: [10078198](#).
34. Long J, Su YX, Deng HC. Lipoapoptosis pathways in pancreatic beta-cells and the anti-apoptosis mechanisms of adiponectin. *Horm Metab Res*. 2014; 46(10):722–7. doi: [10.1055/s-0034-1382014](#) PMID: [25028793](#).
35. Navina S, Acharya C, DeLany JP, Orlichenko LS, Baty CJ, Shiva SS, et al. Lipotoxicity causes multi-system organ failure and exacerbates acute pancreatitis in obesity. *Sci Transl Med*. 2011; 3(107):107ra10. doi: [10.1126/scitranslmed.3002573](#) PMID: [22049070](#); PubMed Central PMCID: PMC3321362.
36. Guerra C, Navarro P, Valverde AM, Arribas M, Bruning J, Kozak LP, et al. Brown adipose tissue-specific insulin receptor knockout shows diabetic phenotype without insulin resistance. *J Clin Invest*. 2001; 108(8):1205–13. doi: [10.1172/JCI13103](#) PMID: [11602628](#); PubMed Central PMCID: PMC209529.
37. Akiyama TE, Sakai S, Lambert G, Nicol CJ, Matsusue K, Pimprale S, et al. Conditional disruption of the peroxisome proliferator-activated receptor gamma gene in mice results in lowered expression of ABCA1, ABCG1, and apoE in macrophages and reduced cholesterol efflux. *Mol Cell Biol*. 2002; 22(8):2607–19. PMID: [11909955](#).
38. Parast MM, Yu H, Ciric A, Salata MW, Davis V, Milstone DS. PPARgamma regulates trophoblast proliferation and promotes labyrinthine trilineage differentiation. *PLoS One*. 2009; 4(11):e8055. doi: [10.1371/journal.pone.0008055](#) PMID: [19956639](#); PubMed Central PMCID: PMC2778869.
39. Feldman DB, DSeely JC. *Necropsy Guide: Rodents and the Rabbit*. Boca Raton, Florida: CRC Press; 1988. 167 p.
40. Pinkus GS, Etheridge CL, O'Connor EM. Are keratin proteins a better tumor marker than epithelial membrane antigen? A comparative immunohistochemical study of various paraffin-embedded neoplasms using monoclonal and polyclonal antibodies. *Am J Clin Pathol*. 1986; 85(3):269–77. PMID: [2428237](#).