



Clinical Results of Complex Subtrochanteric Femoral Fractures with Long Cephalomedullary Hip Nail

Citation

Kim, Kwang-kyoun, Yougun Won, Danica H. Smith, Gi-Soo Lee, and Hee Young Lee. 2017. "Clinical Results of Complex Subtrochanteric Femoral Fractures with Long Cephalomedullary Hip Nail." *Hip & Pelvis* 29 (2): 113-119. doi:10.5371/hp.2017.29.2.113. <http://dx.doi.org/10.5371/hp.2017.29.2.113>.

Published Version

doi:10.5371/hp.2017.29.2.113

Permanent link

<http://nrs.harvard.edu/urn-3:HUL.InstRepos:33490824>

Terms of Use

This article was downloaded from Harvard University's DASH repository, and is made available under the terms and conditions applicable to Other Posted Material, as set forth at <http://nrs.harvard.edu/urn-3:HUL.InstRepos:dash.current.terms-of-use#LAA>

Share Your Story

The Harvard community has made this article openly available.
Please share how this access benefits you. [Submit a story](#).

[Accessibility](#)



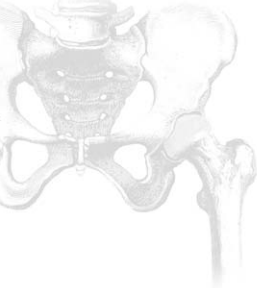

Clinical Results of Complex Subtrochanteric Femoral Fractures with Long Cephalomedullary Hip Nail

Kwang-kyoun Kim, MD, Yougun Won, MD, Danica H. Smith, MD*, Gi-Soo Lee, MD, Hee Young Lee, MD†

Department of Orthopaedic Surgery, College of Medicine, Konyang University, Daejeon, Korea
*Harvard Medical School Orthopedic Trauma Initiative, Boston, MA, USA**
Changwon Fatima Hospital, Changwon, Korea†

Purpose: Good results of the cephalomedullary nails have been reported in proximal femoral fractures recently. Based on length of nails and shape of screws fixed in a femoral head for proximal fragment fixation, the proper nail length was in dispute. The purpose of this study was to evaluate the clinical and radiological results of a long cephalomedullary hip nail for the treatment of comminuted subtrochanteric femoral fractures.

Materials and Methods: Twenty-one consecutive patients with severe subtrochanteric femoral fractures who had undergone intramedullary fixation using long-PFNA II between March 2010 and March 2013 were followed-up for over 12 months. Their mean age was 64.8 years old (range, 43-85 years). Sixteen of 22 cases were high energy trauma. According to Seinsheimer's classification, 5 cases were type IV and 16 cases were type V. For radiological assessment, time to union, change of neck-shaft angle, sliding length, tip-apex distance (TAD) and leg length discrepancy (LLD) were measured. For clinical evaluation, a modified Koval index was investigated.

Results: Mean operation time was 96 minutes. An average decrease of neck-shaft angle was 4.5°. The average sliding length of the helical blade was 4.2 mm. Average LLD was 3.0 mm, and TAD was 23.0 mm. Mean modified Koval index score at final follow-up was 4.6 points. All the 21 subtrochanteric fractures healed uneventfully on an average of 24.2 weeks (range, 18-30 weeks).

Conclusion: Long cephalomedullary hip nail provides excellent clinical and radiological outcomes in the comminuted subtrochanteric fracture.

Key Words: Femur, Subtrochanteric fracture, Long cephalomedullary hip nail

Submitted: November 29, 2016 **1st revision:** March 20, 2017

2nd revision: April 11, 2017 **Final acceptance:** April 18, 2017

Address reprint request to

Yougun Won, MD

Department of Orthopaedic Surgery, Konyang University School of Medicine;

Department of Orthopaedics, Graduate School of Medicine, Yonsei University Research Fellow;

Harvard Medical School Orthopedic Trauma Initiative, Brigham & Women's Hospital, 75 Francis Street, Boston, MA 02115, USA

TEL: +01-617-732-5655 **FAX:** +01-617-264-5167

E-mail: yougunwon@gmail.com, ywon@bidmc.harvard.edu

This is an Open Access article distributed under the terms of the Creative Commons Attribution Non-Commercial License (<http://creativecommons.org/licenses/by-nc/4.0>) which permits unrestricted non-commercial use, distribution, and reproduction in any medium, provided the original work is properly cited.

INTRODUCTION

Subtrochanteric femoral fractures are commonly caused by high-energy injuries in young patients, low-energy injuries in osteoporotic patients¹⁾, and rarely low-energy injuries in long-term bisphosphonate users.

Severe comminuted subtrochanteric fractures have many post-operative complications such as malunions, nonunions, and metal failures related to biomechanical characteristics. Subtrochanteric fractures happen from more stress force on the medial cortex and tensile force on the lateral cortex and have a relatively high ratio of cortical bone to cancellous bone, which has relatively less blood supply²⁻⁵⁾.

Good results of the cephalo-medullary nails have been reported in proximal femoral fractures recently^{1,6-9)}. Based on the length of nails and shape of screws fixed in a femoral head for proximal fragment fixation, various designs of the implant were used^{7,9,10)}. There are many excellent clinical and radiological results of proximal femoral nail anti-rotation in the treatment of intertrochanteric femoral fractures which uses helical blade type screws¹¹⁻¹³⁾. A long intramedullary (IM) nail has a biomechanical advantage over short IM nail theoretically. It has a longer working length than the short IM nail, and it can protect the remnants of the femur shaft below the fracture site¹⁴⁻¹⁶⁾. Up to now, we have some reports of subtrochanteric fractures including simple and complex type. However, there was no investigation of long IM nail focused in the severe comminuted subtrochanteric fractures (Seinsheimer's classification type IV or V).

MATERIALS AND METHODS

Between March 2010 and March 2013, 21 patients with subtrochanteric femoral fractures were treated by long proximal femoral nail antirotation II (PFNA II; DePuy Synthes, Billerica, MA, USA). According to Seinsheimer's classification, five patients were type IV and 16 patients were type V. Ten cases were AO classification 32C1.1, 6 cases were 32C2.1 and 5 cases were 32C3.1¹⁷⁾. A senior surgeon did all operations. The study subjects consisted of 13 men and eight women with an average age of 64.8 years (range, 43-85 years). The follow-up period was 30.9 (12-50) months. Of the causes of injury, 11 were of a traffic accident (52.4%), 5 were a fall from a height more than 3 m (23.8%), and 5 cases were of a simple fall (23.8%). The study was approved by Konyang University Hospital's institutional review board.

1. Operation Techniques

All patients were placed supine position on the fracture table during the operation. Patients had about an 8-cm skin incision proximally from the apex of greater trochanter of the femur and a guide pin inserted from the trochanteric apex, passing through the fracture site. The proximal reamer was then used before inserting the nail into the medullary space. Additional reaming was done in patients with small isthmic diameters of the IM canal less than that of IM nail to insert nail as long as possible. A 340 mm-length nail was used in 18 cases, and a 380-mm nail was used in 3 cases. All patients had a helical blade screw and two distal interlocking screws were used for firm fixation (Fig. 1).

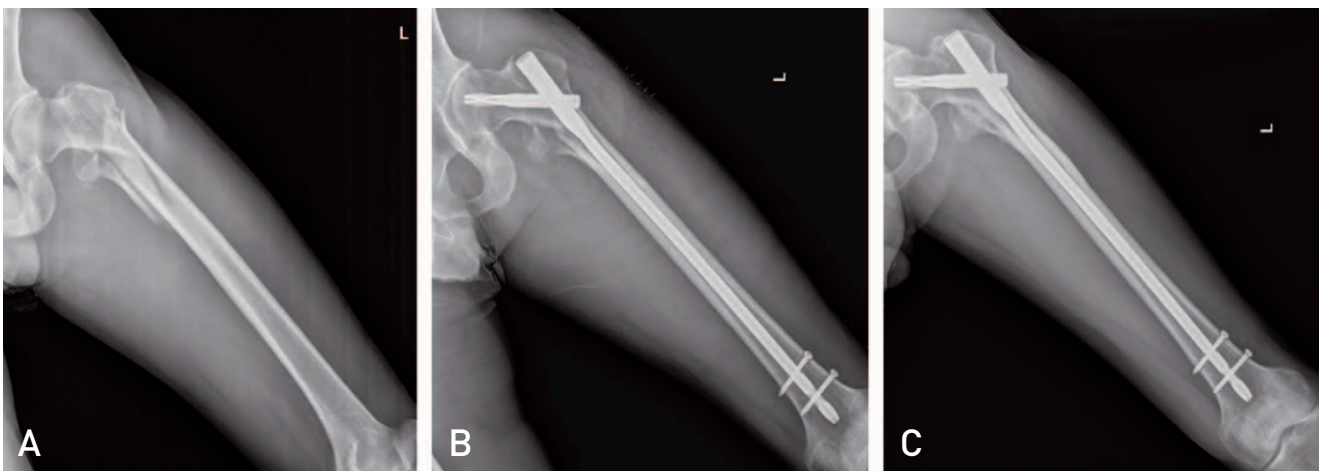

Fig. 1. Plain radiographs of comminuted subtrochanteric fracture of a 53-year-old male patient. (A) Preoperative radiograph. (B) Immediate postoperative radiograph. (C) Post-operative 8 months follow-up radiograph.

In 10 cases, we could get sufficient reduction with closed methods. But in 11 cases a minimal semi-open reduction technique¹⁸⁾. In case of semi-open reduction, we made a 3 cm lateral incision at the level of the lesser trochanter about 1-2 cm posterior to the longitudinal axis of the femur. The tip of the Hohman retractor was placed at the distal fragment which was displaced to anterior and we elevated the handle of the retractor toward the anterior aspect of the thigh using a curved tip placed at the lesser trochanter as a fulcrum. To maintain the reduction bone clamp was applied. In 4 of 11 cases, we used the Dall-Miles cable (Stryker, Kalamanzoo, MI, USA) for maintaining the reduction.

2. Evaluation

Clinical and radiographic results were assessed for bridging callus and outcome measures were applied at a final follow-up of a minimum of 1 year. Radiological union was defined as the presence of a bridging callus in three cortices and were analyzed in the follow-up radiographs¹⁹⁾. For evaluation of reduction state, the degree of neck-shaft angle was measured on immediate postoperative and last follow-up radiographs²⁰⁾. The sliding length of helical blade screw was measured for the amount of collapse of the

fracture site²¹⁾. To confirm the position of helical blade screw in the femoral head, tip-apex distance (TAD) was calculated²²⁾. Evaluation of leg length discrepancy (LLD) was calculated by comparing the length of contralateral uninjured femur and length of fractured femur shaft last follow-up radiographs. For clinical evaluation, modified Koval index was assessed at pre-operation, and last follow-up²³⁾.

RESULTS

The individual demographic data of all patients are presented in Table 1.

All of the fractures healed at union time of 24.2 ± 3.8 weeks (range, 18-30 weeks). The decrease in neck-shaft angle was $4.5^\circ \pm 3.5^\circ$ (range, 0.4° - 9.5°). The sliding length of helical blade screw was 4.2 ± 3.3 mm (range, 0.3-11.7 mm). LLD was 3.0 ± 1.8 mm (range, 0-7 mm). Mean TAD was 23.0 ± 9.1 mm (range, 11.7-44.4 mm) and TAD above 25.0 mm was measured in 7 cases (33.3%) (Table 2). There was no cut-through or cut out of the helical blade screw or metal failure. However, in the 2 cases who experienced prolonged discomfort and pain at the trochanteric area were induced by excessive sliding or protrusion of helical

Table 1. Demographic Data

No.	Age (yr)	Sex	Operation time (min)	Follow up time (mo)	Time to union (wk)	Fracture side	Type*
1	47	M	90	16	22	R	V
2	85	F	80	12	22	L	V
3	59	M	130	13	23	L	V
4	61	F	120	15	23	L	V
5	43	M	55	18	23	L	V
6	82	F	75	28	28	R	V
7	64	F	85	31	30	R	V
8	73	M	65	38	30	L	V
9	83	M	70	48	24	R	V
10	83	F	135	46	23	R	VI
11	64	M	105	48	30	R	V
12	47	F	65	49	25	L	VI
13	54	M	120	50	24	L	V
14	67	M	125	37	28	L	V
15	75	F	80	26	18	R	VI
16	51	M	130	18	22	R	V
17	57	M	115	12	20	R	V
18	73	M	95	35	25	R	VI
19	69	M	80	13	22	L	V
20	45	M	140	18	18	L	VI
21	79	F	75	24	28	L	V

M: male, F: female, R: right, L: left.

* Seinsheimer classification

blade screw, so the helical blade screw was removed after bone union (Fig. 2).

On pre-operative evaluation, modified Koval index score of all the patients was 5 points. On the evaluation of modified Koval index score at final follow-up, the score of 15 patients (71.4%) was 5 points, 4 patients (19.0%) was 4 points, 1 patient (4.8%) was 3 points because she got an another surgery due to intertrochanteric femoral fractures on contralateral side, so she was able to do only independent household ambulation; last 1 patient (4.8%)

responded 0 point due to her underlying disease and general condition but was not associated with the surgery. Operation time was 96 ± 25 minutes (range, 55-140 minutes) (Table 2). None of the patients had malunion, skin problems, or infection. Two patients complained post-operative trochanteric area pain due to helical blade irritation even though the union was achieved. The sliding length was 11.7 mm and 11.5 mm, respectively. The pain was relieved after removal of the blade (Fig. 2).

Table 2. Clinical and Radiological Outcomes

Variable	Outcome
Time to union (wk)	24.2 ± 3.8 (18-30)
Operation time (min)	96 ± 25 (55-140)
Decrease in neck shaft angle (°)	4.5 ± 3.5 (0.4-9.5)
Helical blade sliding (mm)	4.2 ± 3.3 (0.3-11.7)
LLD (mm)	3.0 ± 1.8 (0-7)
TAD (mm)	23.0 ± 9.1 (11.7-44.4)
Seinsheimer classification	IV: 5 / V: 16
AO classification	32C1.1: 10 / 32C2.1: 6 / 32C3.1: 5
Modified Koval index	4.6
5 Points	15 (71.4)
4 Points	4 (19.0)
≤3 Points	2 (9.5)

Values are presented as mean \pm standard deviation (range), number of case, or number of case (%).

LLD: leg length discrepancy, TAD: tip-apex distance.

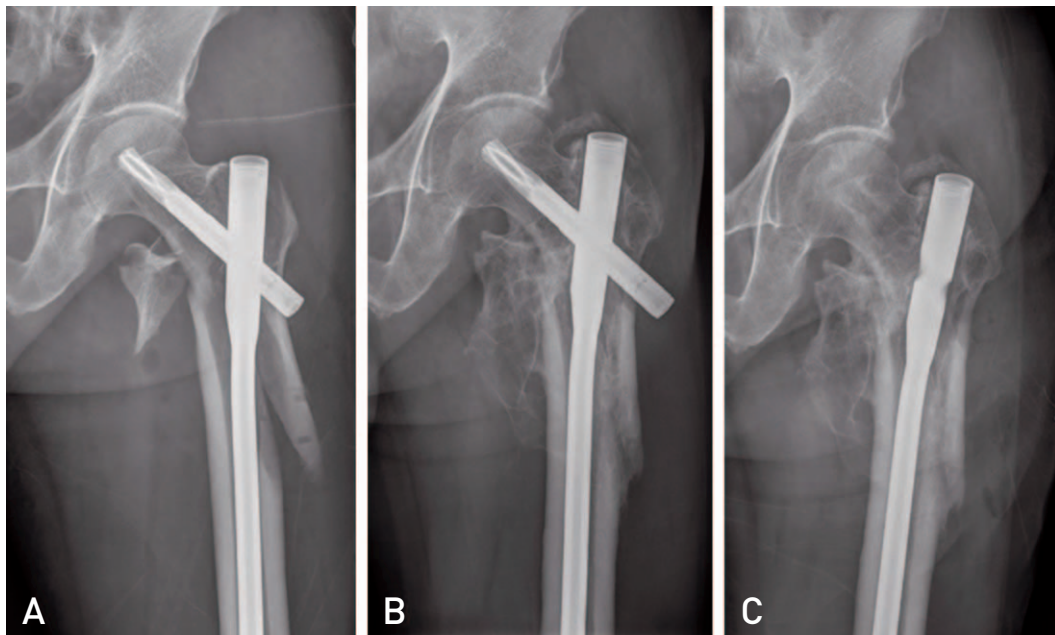

Fig. 2. Seventy three year old male patient complained lateral aspect pain at the left lateral position. (A) Immediate postoperative radiographs. (B) One year after operation radiograph that shows sliding of helical blade screw. (C) Helical blade screw was removed due to sustained discomforts and pain on the trochanteric region.

DISCUSSION

Nowadays, IM nails are used more often than extramedullary devices in the treatment of proximal femoral fractures because IM nails have more biological and mechanical advantages; which includes better preservation of blood supply at fracture sites surrounding soft tissue, and better durability of weight and stresses than extramedullary devices^{13,24-27}. We attempted to reduce and fix the fracture site in the manner of a closed reduction as much as possible, but in the cases of severe comminuted or reducible proximal fragment, we reduced the fracture site with the Hohmann retractor or Dall-Miles cable using minimal skin incisions to mitigate the damage of the soft tissues including periosteum. There was no case that shows complications of non-union or infection. We should avoid widespread soft tissue dissection and wiring that can lead to nonunion or infection by reducing blood supply at the extramedullary area of the fracture site^{3,5,27}.

We can employ the concept of working lengths of plates to IM nails. In the comminuted fractures, enough working length provides less stress to the implant and more strain than a rigid fixation. In that perspective, long IM nails can contribute less stress to the nail, which could cause the metal failure of unstable fracture than a short one¹⁶. In addition, patients with osteoporosis theoretically, have more advantage with the long nail than the short nail to protect remaining bone below the nail if fall occurs afterwards because the short nail tip could elevate stress concentration on the bowing site of the femur^{14,15}. However, short nails could be inserted into the IM space easily even in patients with remarkable ante curvature of the femur shaft. Also, we can easily fix the distal interlocking screw of short or standard PFNA-II using insertion handle and aiming arm. Some authors have mentioned in their research aimed at AO/OTA Type 31-A3 fractures that long IM nail did not show statistically significant clinical and radiological outcomes^{28,29}. They reported that using a long nail was no more helpful for old-aged patients with poor general conditions as it could increase operation time and fluoroscopic radiation time²⁸. The intertrochanteric area is metaphyseal bone which has enough blood supply and has sufficient contact surface for the union. The previously reported good or equal results of short nail applied to the intertrochanteric femur should not be associated with comminuted subtrochanteric fractures, which is more unstable and difficult to get enough contact surface. Application of long-PFNA II's

has a risk of penetration of anterior cortex during the insertion because it has 1,500 mm of the radius of curvature which is not enough for a severe bowing femur³⁰. However, in this study, comminuted subtrochanteric fractures have fewer concerns about the penetration by nail tip because the comminution could provide a minimal correction of the bowing, which leads to minimal LLD that does not affect the clinical results. LLD of the complications is reported with various incidence ranged from 17 to 34% and Borens et al.¹⁰ say that LLD under 2.0 cm does no matter clinically. In all our cases, there was no patient of LLD over 2.0 cm, and no one complained of discomfort in everyday life though it was derived from low expectation due to severely comminuted fractures. Overall reduction was satisfactory. In this study, the mean of decrease in neck shaft angle and helical blade sliding was 4.5° and 4.2 mm, respectively. Multi-fragmentary subtrochanteric femoral fracture has a lack of medial buttress. Comminution leads the acceptable blade sliding which finally leads bone unions. We assume that the spontaneous varus change of neck shaft angle arisen from the lack of medial buttress. However, the clinical results were acceptable.

In 2 cases of this study, patients complained of trochanteric pain. All of them had reverse obliquity fracture line at the helical blade screw insertion site in the lateral cortex. We cautiously think that relatively excessive sliding was caused and facilitated by weakened helical blade support at the lateral cortex, especially iatrogenic comminution of the lateral cortex during the operation³¹. It is also known that trochanteric pain after surgery can be caused by injury to the insertion site of gluteus medius muscle during reaming for nail insertion³², and the possibility of post-operative trochanteric pain should be explained to patients before surgery.

In terms of bone union, Borens et al.¹⁰ reported 17.2 weeks of mean union time with long gamma nail. Kim et al.⁶ reported 18.5 weeks with an IM nail and he reported that a relatively long union period derives from largely a displaced fracture site or comminution of medial cortical bone. In our study, mean union period was 24.3 weeks (range, 17.6-30.5 weeks) and we could consider severe comminution and displaced fragments as the cause of relatively long union periods.

Limitations of this study are as follows. First, this study is not a comparative study with that of other fixation methods especially short length nail. Second, this study has a small number of cases and short term follow up period. Third, this study has a retrospective and nonrandomized

features. It is essential to expand cases of study, and we need a long-term and prospective evaluation for reduce the influence of variations including ages and injury levels as well.

CONCLUSION

The clinical and radiological results after treatment of complex subtrochanteric femoral fractures by long cephalomedullary hip nail show excellent outcomes.

CONFLICT OF INTEREST

The authors declare that there is no potential conflict of interest relevant to this article.

REFERENCES

1. Min BW, Song KS, Bae KC, Cho CH, Son ES, Lee KJ. Nonsurgical treatment strategies after osteoporotic hip fractures. *Hip Pelvis*. 2015;27:9-16.
2. Bedi A, Toan Le T. Subtrochanteric femur fractures. *Orthop Clin North Am*. 2004;35:473-83.
3. Fielding JW, Cochran GV, Zickel RE. Biomechanical characteristics and surgical management of subtrochanteric fractures. *Orthop Clin North Am*. 1974;5:629-50.
4. Froimson AI. Treatment of comminuted subtrochanteric fractures of the femur. *Surg Gynecol Obstet*. 1970;131:465-72.
5. Saini P, Kumar R, Shekhawat V, Joshi N, Bansal M, Kumar S. Biological fixation of comminuted subtrochanteric fractures with proximal femur locking compression plate. *Injury*. 2013;44:226-31.
6. Kim JW, Chang JS, Lee H, Bae JY, Kim JJ. Clinical results of femoral subtrochanteric fractures. *J Korean Hip Soc*. 2010;22:222-6.
7. Hotz TK, Zellweger R, Kach KP. Minimal invasive treatment of proximal femur fractures with the long gamma nail: indication, technique, results. *J Trauma*. 1999;47:942-5.
8. Ruff ME, Lubbers LM. Treatment of subtrochanteric fractures with a sliding screw-plate device. *J Trauma*. 1986;26:75-80.
9. Lee JY, Lee SY. Treatment of the proximal femoral extracapsular fracture with proximal femoral nail antirotation (PFNA): Comparison with proximal femoral nail (PFN). *J Korean Hip Soc*. 2009;19:183-9.
10. Borens O, Wettstein M, Kombot C, Chevalley F, Mouhsine E, Garofalo R. Long gamma nail in the treatment of subtrochanteric fractures. *Arch Orthop Trauma Surg*. 2004;124:443-7.
11. Windolf M, Braunstein V, Dutoit C, Schwieger K. Is a helical shaped implant a superior alternative to the Dynamic Hip Screw for unstable femoral neck fractures? A biomechanical investigation. *Clin Biomech (Bristol, Avon)*. 2009;24:59-64.
12. Strauss E, Frank J, Lee J, Kummer FJ, Tejwani N. Helical blade versus sliding hip screw for treatment of unstable intertrochanteric hip fractures: a biomechanical evaluation. *Injury*. 2006;37:984-9.
13. Ahrengart L, Törnkvist H, Fornander P, et al. A randomized study of the compression hip screw and Gamma nail in 426 fractures. *Clin Orthop Relat Res*. 2002;(401):209-22.
14. Chung PH, Kang S, Kim JP, Kim YS, Lee HM, Huh DJ. Treatment of unstable pertrochanteric fractures with a long intramedullary nail. *Hip Pelvis*. 2013;25:51-6.
15. Menezes DF, Gamulin A, Noesberger B. Is the proximal femoral nail a suitable implant for treatment of all trochanteric fractures? *Clin Orthop Relat Res*. 2005;439:221-7.
16. Ongkiehonga BD, Leemansb R. Proximal femoral nail failure in a subtrochanteric fracture: the importance of fracture to distal locking screw distance. *Injury Extra*. 2007;38:445-50.
17. Rockwood CA, Green DP, Bucholz RW, Heckman JD, Court-Brown CM, Tornetta P. *Rockwood and Green's fractures in adults*. 7th ed. Philadelphia: Lippincott Williams & Wilkins; 2010.
18. Park J, Yang KH. Correction of malalignment in proximal femoral nailing--Reduction technique of displaced proximal fragment. *Injury*. 2010;41:634-8.
19. Yang KH, Won Y, Kang DH, Oh JC, Kim SJ. Role of appositional screw fixation in minimally invasive plate osteosynthesis for distal tibial fracture. *J Orthop Trauma*. 2015;29:e331-5.
20. Ogata K, Goldsand EM. A simple biplanar method of measuring femoral anteversion and neck-shaft angle. *J Bone Joint Surg Am*. 1979;61:846-51.
21. Bendo JA, Weiner LS, Strauss E, Yang E. Collapse of intertrochanteric hip fractures fixed with sliding screws. *Orthop Rev*. 1994;Suppl:30-7.
22. Baumgaertner MR, Curtin SL, Lindskog DM, Keggi JM. The value of the tip-apex distance in predicting failure of fixation of peritrochanteric fractures of the hip. *J Bone Joint Surg Am*. 1995;77:1058-64.
23. Koval KJ, Skovron ML, Aharonoff GB, Meadows SE, Zuckerman JD. Ambulatory ability after hip fracture. A prospective study in geriatric patients. *Clin Orthop Relat Res*. 1995;(310):150-9.
24. Jiang LS, Shen L, Dai LY. Intramedullary fixation of subtrochanteric fractures with long proximal femoral nail or long gamma nail: technical notes and preliminary results. *Ann Acad Med Singapore*. 2007;36:821-6.
25. Windolf J, Hollander DA, Hakimi M, Linhart W. Pitfalls and complications in the use of the proximal femoral nail. *Langenbecks Arch Surg*. 2005;390:59-65.
26. Tencer AF, Johnson KD, Johnston DW, Gill K. A biomechanical comparison of various methods of stabilization of subtrochanteric fractures of the femur. *J Orthop Res*. 1984;2:297-305.
27. Won Y, Yang KH, Kim KK, Weaver MJ, Allen EM. Amputated limb by cerclage wire of femoral diaphyseal fracture: a case report. *Arch Orthop Trauma Surg*. 2016;136:1691-4.
28. Okcu G, Ozkayin N, Okta C, Topcu I, Aktuglu K. Which

- implant is better for treating reverse obliquity fractures of the proximal femur: a standard or long nail? Clin Orthop Relat Res. 2013;471:2768-75.*
29. Lindvall E, Ghaffar S, Martirosian A, Husak L. *Short versus long intramedullary nails in the treatment of pertrochanteric hip fractures: incidence of ipsilateral fractures and costs associated with each implant. J Orthop Trauma 2016;30:119-24.*
 30. Wang WY, Yang TF, Fang Y, Lei MM, Wang GL, Liu L. *Treatment of subtrochanteric femoral fracture with long proximal femoral nail antirotation. Chin J Traumatol. 2010;13:37-41.*
 31. Im GI, Shin YW, Song YJ. *Potentially unstable intertrochanteric fractures. J Orthop Trauma. 2005;19:5-9.*
 32. McConnell T, Tornetta P 3rd, Benson E, Manuel J. *Gluteus medius tendon injury during reaming for gamma nail insertion. Clin Orthop Relat Res. 2003;(407):199-202.*