



# Focal segmental glomerulosclerosis associated with mitochondrial disease

## Citation

Lim, Kenneth, David Steele, Andrew Fenves, Ravi Thadhani, Eliot Heher, and Amel Karaa. 2017. "Focal segmental glomerulosclerosis associated with mitochondrial disease." *Clinical Nephrology. Case Studies* 5 (1): 20-25. doi:10.5414/CNCS109083. <http://dx.doi.org/10.5414/CNCS109083>.

## Published Version

doi:10.5414/CNCS109083

## Permanent link

<http://nrs.harvard.edu/urn-3:HUL.InstRepos:34492244>

## Terms of Use

This article was downloaded from Harvard University's DASH repository, and is made available under the terms and conditions applicable to Other Posted Material, as set forth at <http://nrs.harvard.edu/urn-3:HUL.InstRepos:dash.current.terms-of-use#LAA>

## Share Your Story

The Harvard community has made this article openly available.  
Please share how this access benefits you. [Submit a story](#).

[Accessibility](#)



©2017 Dustri-Verlag Dr. K. Feistle  
ISSN 2196-5293

DOI 10.5414/CNCS109083  
e-pub: March 3, 2017

# Focal segmental glomerulosclerosis associated with mitochondrial disease

Kenneth Lim<sup>1</sup>, David Steele<sup>1</sup>, Andrew Fenves<sup>1</sup>, Ravi Thadhani<sup>1</sup>, Eliot Heher<sup>1</sup>, and Amel Karaa<sup>2</sup>

<sup>1</sup>Division of Nephrology, and <sup>2</sup>Department of Genetics and Pediatrics, Massachusetts General Hospital, Harvard Medical School, Boston, MA, USA

## Key words

focal segmental glomerulosclerosis (FSGS) – kidney transplantation – mitochondrial disease – hearing loss – deafness – whole exome sequencing

**Abstract.** Primary mitochondrial diseases (MD) are complex, heterogeneous inherited diseases caused by mutations in either the mitochondrial or nuclear DNA. Glomerular diseases in MD have been reported with tRNA mutation m.3243A>G causing a syndrome of mitochondrial encephalomyopathy, lactic acidosis and stroke-like episodes (MELAS). We describe here a case of focal segmental glomerulosclerosis (FSGS) associated with a new tRNA mutation site. A 34-year-old man with a history of living related kidney transplantation, diabetes, hearing loss, and developmental delay presented to the outpatient clinic with complaints of new behavioral difficulties, worsening symptoms, and brain involvement on imaging. Physical examination was remarkable for difficulty hearing, a pattern of dysarthric speech, and cerebellar gait. Laboratory investigations including lactate levels were unremarkable. Based on this set of clinical circumstances, concern for an underlying genetic abnormality was raised. Multiple metabolic tests were unremarkable. Whole exome sequencing revealed a mitochondrial MT-TW tRNA change at position m.5538G>A. Genotype-phenotype correlations are consistent with this tRNA mutation as a cause of his symptoms. To the best of our knowledge, this is the first case describing FSGS-associated MD caused by an m.5538 G>A mutation. Consideration of an underlying MD should be made in patients presenting with deafness, neurologic changes, diabetes, and renal failure.

## Introduction

Friedrich Nietzsche (1844 – 1900) was perhaps one of the most influential German philosophers in history [1]. His medical biography has intrigued many for decades, exemplifying a constellation of seemingly unrelated symptoms involving multiple organ systems, and has been a subject of con-

troversy. Today, his symptoms have been widely thought to be secondary to a form of mitochondrial disease (MD) called MELAS syndrome that includes mitochondrial encephalopathy, lactic acidosis, and stroke-like episodes. MELAS syndrome is associated in ~ 80% of cases with a mitochondrial gene mutation at position m.3243A>G [2]. Primary MDs are complex, heterogeneous inherited diseases and they can be caused by mutations in either the mitochondrial or nuclear DNA. Mitochondria are transferred from mothers to their progeny in the oocyte and therefore genetic conditions involving the mitochondrial DNA follow a maternal inheritance [3]. Phenotypic expression of MDs can be highly variable [3] in part reflecting the ubiquitous distribution of mitochondria potentially affecting all tissues and organs.

Over the past two decades, several patterns of renal diseases have been associated with MDs, including glomerular disease, tubulopathies, cystic disease, and tubulointerstitial nephritis [4]. The majority of patients diagnosed with MD-associated renal disease are in their second or third decade of life and over half of these patients have chronic kidney disease (CKD) [3]. While renal involvement in MELAS syndrome is uncommon, patients with m.3243A>G mutations can develop renal failure and proteinuria usually in association with diabetes, sensorineural hearing loss, and other neuromuscular deficits. It is estimated that ~ 1% of the diabetic population in Europe and Japan carry this genetic defect [5]. Approximately 80% of patients with renal involvement have a hearing impairment and these patients can be misleadingly diagnosed with Alport's syndrome [6]. The prevalent histological renal pathology finding in these patients with mitochondrial

Received  
December 7, 2016;  
accepted in revised form  
January 6, 2017

Correspondence to  
Kenneth Lim, MD PhD  
Division of Nephrology,  
Massachusetts General  
Hospital, Harvard  
Medical School, Boston,  
MA, USA  
kjlilim@mgh.harvard.edu  
or

Amel Karaa, MD  
Department of Genetics  
and Pediatrics,  
Massachusetts General  
Hospital, Harvard  
Medical School, Boston,  
MA, USA  
akaraa@mgh.harvard.edu

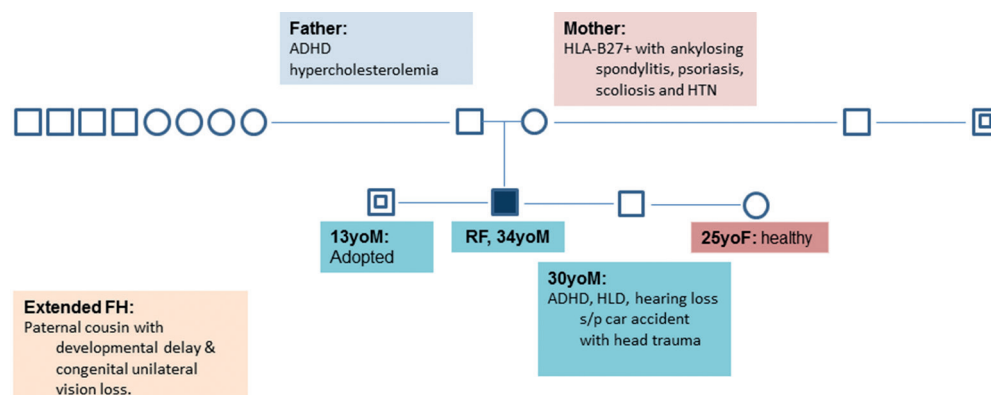

Figure 1. Family pedigree.

DNA point mutations in focal segmental glomerulosclerosis (FSGS) [7].

Only a rare few other mitochondrial point mutations have been described to be associated with FSGS, and these are located at m.4269A>G, m.5728A>G, and m.A5843A>G [8]. Patients with mitochondrial DNA deletions that cause Kearns-Sayre [9, 10] and Pearson syndromes [11] rarely have glomerular pathologies and most often develop renal tubular dysfunction and interstitial nephritis. We describe here a case of FSGS-associated MD caused by an m.5538G>A mutation, which to the best of our knowledge is the first of its kind. An additional unique feature of this is the complex multiorgan involvement on a background of developmental delay, hearing loss, diabetes, and renal failure.

## Case report

A 34-year-old man with a history of end-stage renal disease (ESRD) who underwent living related kidney transplantation in 2005 and had diabetes, hearing loss, hypertension, and mild developmental delay presented to the outpatient clinic with complaints of static encephalopathy (permanent or unchanging brain dysfunction) and worsening MRI findings of progressive cortical and subcortical atrophy, calcification of the bilateral basal ganglia and cerebellar dentate nuclei, subcortical white matter changes, and corpus callosum lesions. At age 12, he first noted bilateral progressive hearing decline secondary to a sensorineural deficit. At age 14, he developed non-nephrotic range proteinuria and

underwent kidney biopsy that showed FSGS. He subsequently developed ESRD and required hemodialysis prior to receiving a living related kidney transplant from his father by age 24. Following his kidney transplantation, he developed steroid-induced diabetes. His kidney transplant course has otherwise been uncomplicated and he has had no indication for an allograft biopsy. At the time of his clinic visit with us, his mother noted him to have new behavioral difficulties, specifically disorganized thought processes with complaints of disorderly conduct likely related to worsening brain abnormalities and raising concern for an underlying genetic abnormality. During evaluation, the patient also suffered a stroke of the posterior right lentiform nucleus and posterior limb of the right internal capsule.

His social history was negative for tobacco, alcohol, or illicit drug usage. The patient was able to finish high school and attend a year in community college. He was the product of a normal pregnancy after a prior miscarriage. His family pedigree is illustrated in Figure 1. His medications included mycophenolate mofetil, tacrolimus, gemfibrozil, esomeprazole, and vitamin D. He has no allergies. Physical examination was remarkable for a mild cerebellar gait, decreased hearing, otherwise all other systems were largely negative including normal retinal exam.

Laboratory investigations including lactate levels and other metabolic profiles were unremarkable. Whole exome sequencing revealed a mitochondrial MT-TW tRNA change at position m.5538G>A with 30% heteroplasmy (HTP) in blood as well as

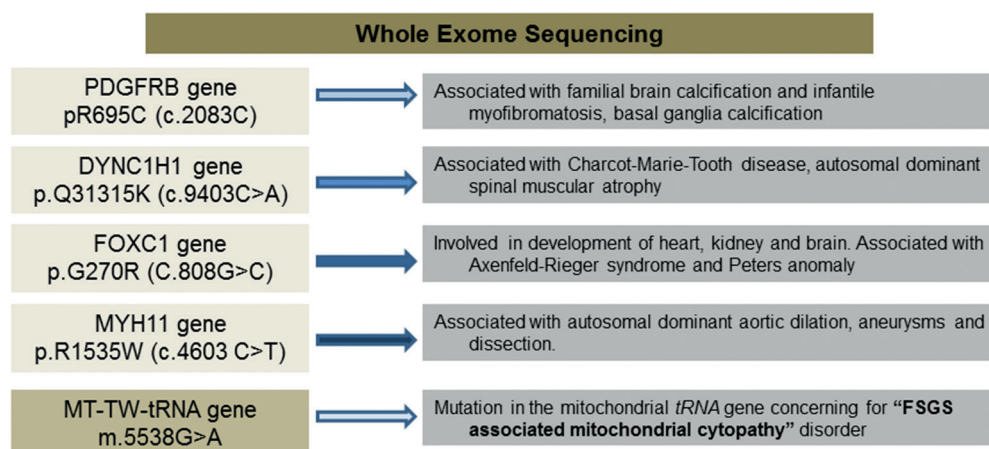

Figure 2. Results of whole exome sequencing.

several variants of unknown significance in genes associated to diseases that do not correlate with patient's phenotype or may only have a slight contribution to symptoms as illustrated in Figure 2. Genotype-phenotype correlation in this case is most consistent with this tRNA mutation as a cause of this patient's symptoms.

## Discussion

There is a paucity of data on genetic mitochondrial defects and their renal manifestations both in pediatric patients, and even more so in adults [4]. This is reflective of their designation as rare diseases, phenotypic, and genotypic heterogeneity making them difficult to recognize and begging the need for initiatives to raise awareness, and improve diagnostic and therapeutic strategies for the care of patients afflicted with MDs. Organ systems and tissue types that are most severely affected by MDs are those that are reliant on aerobic metabolism for ATP production and oxidative phosphorylation, and this is particularly the case for the central nervous system and skeletal muscle. Renal manifestations in MDs are rarely described in isolation and therefore the coexistence of neuromuscular symptoms and renal manifestations should raise the suspicion of an underlying MD [3]. Identifying specific mutation sites involved in mitochondrial-associated renal diseases can help inform our diagnostic approaches while yielding valuable insight into the genetics of these con-

ditions. The case presented here therefore provides critical information on a new mitochondrial MT-TW tRNA change at position m.5538G>A that is potentially associated with the development of FSGS.

The m.3243A>G point mutation is the most commonly described mutation to date in MDs that has been linked to renal disease. In our case, whole exome sequencing did not reveal the presence of this point mutation. Several other gene variants were revealed in our patient (Figure 2), however following literature review, genetic database consultation and detailed phenotyping of patient, the known conditions associated with these variants were not present in our case. Variant in the PDGFRB gene found in the case is common in the general population and is associated with familial brain calcification, however this variant could not account for the constellation of the other phenotypic changes that were present in our patient. Additionally, none of these other variants have been associated with FSGS to the best of our knowledge.

Mitochondrial tRNA mutations have been involved in a host of syndromes ranging from single symptom to multi-systemic disease. The tRNA<sup>Trp</sup> mutation found in this patient has been linked to mitochondrial myopathy, Leigh syndrome, myoclonic epilepsy, and various encephalomyopathies [12]. Skeletal muscles usually reveal ragged red fibers, cytochrome C oxidase negative fibers, abnormal mitochondria on electron microscopy, and electron transport chain deficiencies on biochemical testing [13]. Due to our patient's frail condition and multiple co-mor-

Table 1. Mitochondrial DNA mutations associated with kidney disease.

Mutation	Gene	Renal phenotype	Reference
m.G5538A	mt-tRNA	FSGS	First described in this case report
m.G586A	mt-tRNA	TIN	[20]
m.A608G	mt-tRNA	TIN	[21]
m.G3242A	mt-tRNA	Renal failure, RTA type 4	[22]
m.A3243G	mt-tRNA	FSGS	[2, 8]
m.A3243G	mt-tRNA	TIN	[23, 24]
m.A4269G	mt-tRNA	FSGS	[25]
m.A5656G	Noncoding region	TIN	[26]
m.A5728G	mt-tRNA	FSGS	[27]
m.A5843G	mt-tRNA	FSGS	[28]
m.12425delA	NADH dehydrogenase 5	Glomerulocystic disease, renal failure	[29]

Mt-tRNA = mitochondrial transfer RNA; FSGS = focal segmental glomerulosclerosis; TIN = tubulointerstitial nephritis.

bidities, a muscle biopsy was declined. Mitochondrial function tests such as respiratory chain enzyme activities can be performed on fresh renal tissue, but this is mostly available on a research basis [4]. Tissue can also be obtained from other sources such as in blood peripheral leukocytes and skin fibroblasts for functional analysis however, MDs and their manifestations can be tissue specific and therefore some cases can be missed. A limitation of our case presented is that we were unable to obtain kidney tissue for functional analysis. Serum lactate levels have generally been measured in cases of suspected MDs, however lactate levels can be normal such as in our patient [4]. This means that the diagnosis of MDs relies upon recognition of clinical manifestations and information obtained from a detailed family history ultimately confirmed by molecular testing. Due to these factors, the incidence of renal-associated MDs is in all likelihood underestimated. Known mitochondrial tRNA mutations that have been associated with kidney disease are summarized in Table 1.

Interestingly, 2 other patients who have been reported carrying the m.5538G>A mutation had very different symptoms compared to our patient which included myoclonic epilepsy, cataract, pigmentary retinopathy, hypothyroidism, and mild myopathy in the proband (65% HTP in muscle, 5% in blood) and only hypothyroidism and diabetes mellitus in the proband's mother (20% HTP in muscle) [13]. This discrepancy is not uncommon with mtDNA disease and may be related to mutation heteroplasmy level and tissue segregation. Our patient was noted to develop diabe-

tes after beginning steroid therapy as part of his immunosuppressive regimen. However, it is likely that his mitochondrial disease predisposed him to develop diabetes at such an early age. We also note that other anti-codon stem mutations in the mitochondrial transfer RNA<sup>Trp</sup> at position m.5540G>A present with early onset hearing loss, abnormal brain imaging including basal ganglia calcification, and marked overall brain atrophy with white matter changes very much similar to our case [14]. None of the patients reported with the m.5540G>A mutation had any renal involvement but they were young in age compared to our patient and kidney involvement may have been missed at the time of the initial evaluation.

Due to the association of MDs with deafness and difficulties with defining clear inheritance patterns in some cases, patients with MDs can be mistakenly diagnosed with Alport's syndrome [5]. On review of two studies that screened a total of 90 patients with Alport's syndrome for the MELAS mutation, 2 patients were found to be misdiagnosed [5, 15]. In MDs, hematuria is usually absent and disruption of the glomerular basement-membrane characteristic of Alport's syndrome on renal histopathology is also absent. Therefore, the presence or absence of hematuria may help to distinguish between MDs and Alport's syndrome. Of note, patients with Alport's syndrome can present with FSGS on kidney biopsy and therefore, this cannot be used as a feature to distinguish between the two conditions [16, 17]. Mutations in the *COL4A3-5* genes that encode  $\alpha$ -chains of glomerular basement membrane



collage type IV are classically associated with Alport's syndrome, and recent studies have shown that these mutations can be associated with FSGS [18]. In our patient, whole exome sequencing did not reveal *COL4A3-5* mutations.

While no cure currently exists for the management of MD-associated renal disease, organ transplantation remains a therapeutic option as in the case of our patient. Patients with MD are generally at risk for worsening of their disease by the catabolic stress associated with transplantation and associated risks of infection or medication-related toxicity. However, in a recent case series that examined the largest group of post-transplant patients (35 patients) with primary MDs to-date who underwent either liver, kidney, or heart transplantation, the majority of patients did not have worsening of their MD within 90 days of their transplantation [19]. The authors also reported that post-transplant complications, including organ rejection, were not a common occurrence. Our patient has had an uncomplicated post-transplant course following a living related kidney transplant from his father. As mitochondrial DNA diseases are maternally transmitted, we would not expect the father to carry the same DNA change. If the diagnosis of maternally inherited mitochondrial disease is known prior to transplant, maternal family donors should be avoided as they may also carry the mutation.

In conclusion, consideration of an underlying MD should be made in patients presenting with the constellation of deafness, neurologic changes, diabetes, and proteinuric renal failure. The case presented here adds to our current understanding of MD-associated renal disease and is the first to provide genotype-phenotype evidence of a new FSGS-associated MD located at position m.5538 G>A.

## Funding sources

None.

## Conflict of interest

All authors declare no conflicts of interests.

## References

- [1] Koszka C. Friedrich Nietzsche (1844-1900): a classical case of mitochondrial encephalomyopathy with lactic acidosis and stroke-like episodes (MELAS) syndrome? *J Med Biogr.* 2009; 17: 161-164. [PubMed CrossRef](#)
- [2] Piccoli GB, Bonino LD, Campisi P, Vigotti FN, Ferraresi M, Fassio F, Brocheriou I, Porpiglia F, Restagno G. Chronic kidney disease, severe arterial and arteriolar sclerosis and kidney neoplasia: on the spectrum of kidney involvement in MELAS syndrome. *BMC Nephrol.* 2012; 13: 9. [PubMed CrossRef](#)
- [3] Emma F, Montini G, Salviati L, Dionisi-Vici C. Renal mitochondrial cytopathies. *Int J Nephrol.* 2011; 2011: 609213. [PubMed CrossRef](#)
- [4] Hall AM, Unwin RJ. The not so 'mighty chondrion': emergence of renal diseases due to mitochondrial dysfunction. *Nephron Physiol.* 2007; 105: 1-10. [CrossRef](#)
- [5] Jansen JJ, Maassen JA, van der Woude FJ, Lemmink HA, van den Ouweland JM, t' Hart LM, Smeets HJ, Bruijn JA, Lemkes HH. Mutation in mitochondrial tRNA(Leu(UUR)) gene associated with progressive kidney disease. *J Am Soc Nephrol.* 1997; 8: 1118-1124. [PubMed](#)
- [6] Emma F, Montini G, Parikh SM, Salviati L. Mitochondrial dysfunction in inherited renal disease and acute kidney injury. *Nat Rev Nephrol.* 2016; 12: 267-280. [PubMed CrossRef](#)
- [7] Emma F, Bertini E, Salviati L, Montini G. Renal involvement in mitochondrial cytopathies. *Pediatr Nephrol.* 2012; 27: 539-550. [PubMed CrossRef](#)
- [8] O'Toole JF. Renal manifestations of genetic mitochondrial disease. *Int J Nephrol Renovasc Dis.* 2014; 7: 57-67. [PubMed CrossRef](#)
- [9] Goto Y, Itami N, Kajii N, Tochimaru H, Endo M, Horai S. Renal tubular involvement mimicking Bartter syndrome in a patient with Kearns-Sayre syndrome. *J Pediatr.* 1990; 116: 904-910. [PubMed CrossRef](#)
- [10] Eviatar L, Shanske S, Gauthier B, Abrams C, Maytal J, Slavin M, Valderrama E, DiMauro S. Kearns-Sayre syndrome presenting as renal tubular acidosis. *Neurology.* 1990; 40: 1761-1763. [PubMed CrossRef](#)
- [11] Majander A, Suomalainen A, Vettenranta K, Sariola H, Perkkio M, Holmberg C, Pihko H. Congenital hypoplastic anemia, diabetes, and severe renal tubular dysfunction associated with a mitochondrial DNA deletion. *Pediatr Res.* 1991; 30: 327-330. [PubMed CrossRef](#)
- [12] Barić I, Fumić K, Petković Ramadža D, Sperl W, Zimmermann FA, Muićević-Katanec D, Mitrović Z, Pažanin L, Cvitanović Šojat L, Kekez T, Reiner Z, Mayr JA. Mitochondrial myopathy associated with a novel 5522G>A mutation in the mitochondrial tRNA(Trp) gene. *Eur J Hum Genet.* 2013; 21: 871-875. [PubMed CrossRef](#)
- [13] Malfatti E, Cardaioli E, Battisti C, Da Pozzo P, Malandrini A, Rufa A, Rocchi R, Federico A. A novel point mutation in the mitochondrial tRNA((Trp)) gene produces late-onset encephalomyopathy, plus additional features. *J Neurol Sci.* 2010; 297: 105-108. [PubMed CrossRef](#)
- [14] Granadillo JL, Moss T, Lewis RA, Austin EG, Kelfer H, Wang J, Wong LJ, Scaglia F. Early On-

- set and Severe Clinical Course Associated with the m.5540G>A Mutation in MT-TW. *Mol Genet Metab Rep*. 2014; 1: 61-65. [PubMed CrossRef](#)
- [15] Cheong HI, Chae JH, Kim JS, Park HW, Ha IS, Hwang YS, Lee HS, Choi Y. Hereditary glomerulopathy associated with a mitochondrial tRNA(Leu) gene mutation. *Pediatr Nephrol*. 1999; 13: 477-480. [PubMed CrossRef](#)
- [16] Deltas C, Savva I, Voskarides K, Papazachariou L, Pierides A. Carriers of Autosomal Recessive Alport Syndrome with Thin Basement Membrane Nephropathy Presenting as Focal Segmental Glomerulosclerosis in Later Life. *Nephron*. 2015; 130: 271-280. [PubMed CrossRef](#)
- [17] Kamiyoshi N, Nozu K, Fu XJ, Morisada N, Nozu Y, Ye MJ, Imafuku A, Miura K, Yamamura T, Minamikawa S, Shono A, Ninchoji T, Morioka I, Nakanishi K, Yoshikawa N, Kaito H, Iijima K. Genetic, Clinical, and Pathologic Backgrounds of Patients with Autosomal Dominant Alport Syndrome. *Clin J Am Soc Nephrol*. 2016; 11: 1441-1449. [PubMed CrossRef](#)
- [18] Stokman MF, Renkema KY, Giles RH, Schaefer F, Knoers NV, van Eerde AM. The expanding phenotypic spectra of kidney diseases: insights from genetic studies. *Nat Rev Nephrol*. 2016; 12: 472-483. [PubMed CrossRef](#)
- [19] Parikh S, Karaa A, Goldstein A, Ng YS, Gorman G, Feigenbaum A, Christodoulou J, Haas R, Tarnopolsky M, Cohen BK, Dimmock D, Feyma T, Koenig MK, Mundy H, Niyazov D, Saneto RP, Wainwright MS, Wusthoff C, McFarland R, Scaglia F. Solid organ transplantation in primary mitochondrial disease: Proceed with caution. *Mol Genet Metab*. 2016; 118: 178-184. [PubMed CrossRef](#)
- [20] D'Aco KE, Manno M, Clarke C, Ganesh J, Meyers KE, Sondheimer N. Mitochondrial tRNA(Phe) mutation as a cause of end-stage renal disease in childhood. *Pediatr Nephrol*. 2013; 28: 515-519. [PubMed CrossRef](#)
- [21] Tzen CY, Tsai JD, Wu TY, Chen BF, Chen ML, Lin SP, Chen SC. Tubulointerstitial nephritis associated with a novel mitochondrial point mutation. *Kidney Int*. 2001; 59: 846-854. [PubMed CrossRef](#)
- [22] Wortmann SB, Champion MP, van den Heuvel L, Barth H, Trutnau B, Craig K, Lammens M, Schreuder MF, Taylor RW, Smeitink JA, Wevers RA, Rodenburg RJ, Morava E. Mitochondrial DNA m.3242G > A mutation, an under diagnosed cause of hypertrophic cardiomyopathy and renal tubular dysfunction? *Eur J Med Genet*. 2012; 55: 552-556. [PubMed CrossRef](#)
- [23] Hirano M, Konishi K, Arata N, Iyori M, Saruta T, Kuramochi S, Akizuki M. Renal complications in a patient with A-to-G mutation of mitochondrial DNA at the 3243 position of leucine tRNA. *Intern Med*. 2002; 41: 113-118. [PubMed CrossRef](#)
- [24] Guéry B, Choukroun G, Noël LH, Clavel P, Rötig A, Lebon S, Rustin P, Bellané-Chantelot C, Mougenot B, Grünfeld JP, Chauveau D. The spectrum of systemic involvement in adults presenting with renal lesion and mitochondrial tRNA(Leu) gene mutation. *J Am Soc Nephrol*. 2003; 14: 2099-2108. [PubMed CrossRef](#)
- [25] Taniike M, Fukushima H, Yanagihara I, Tsukamoto H, Tanaka J, Fujimura H, Nagai T, Sano T, Yamaoka K, Inui K, Okada S. Mitochondrial tRNA(Ile) mutation in fatal cardiomyopathy. *Biochem Biophys Res Commun*. 1992; 186: 47-53. [PubMed CrossRef](#)
- [26] Zsurka G, Ormos J, Iványi B, Túri S, Endreffy E, Magyari M, Sonkodi S, Venetianer P. Mitochondrial mutation as a probable causative factor in familial progressive tubulointerstitial nephritis. *Hum Genet*. 1997; 99: 484-487. [PubMed CrossRef](#)
- [27] Meulemans A, Seneca S, Lagae L, Lissens W, De Paepe B, Smet J, Van Coster R, De Meirleir L. A novel mitochondrial transfer RNA(Asn) mutation causing multiorgan failure. *Arch Neurol*. 2006; 63: 1194-1198. [PubMed CrossRef](#)
- [28] Scaglia F, Vogel H, Hawkins EP, Vladutiu GD, Liu LL, Wong LJ. Novel homoplasmic mutation in the mitochondrial tRNA<sup>Tyr</sup> gene associated with atypical mitochondrial cytopathy presenting with focal segmental glomerulosclerosis. *Am J Med Genet A*. 2003; 123A: 172-178. [PubMed CrossRef](#)
- [29] Alston CL, Morak M, Reid C, Hargreaves IP, Pope SA, Land JM, Heales SJ, Horvath R, Mundy H, Taylor RW. A novel mitochondrial MTND5 frameshift mutation causing isolated complex I deficiency, renal failure and myopathy. *Neuromuscul Disord*. 2010; 20: 131-135. [PubMed CrossRef](#)