



Novel Characterization of MHC Class II–Negative Population of Resident Corneal Langerhans Cell–Type Dendritic Cells

Citation

Pedram Hamrah, Zhang, Qiang, Liu Ying, and M. Reza Dana. 2002. Novel Characterization of MHC Class II–Negative Population of Resident Corneal Langerhans Cell–Type Dendritic Cells. *Investigative Ophthalmology & Visual Science* 43, no.3:639–46.

Permanent link

<http://nrs.harvard.edu/urn-3:HUL.InstRepos:34813991>

Terms of Use

This article was downloaded from Harvard University's DASH repository, and is made available under the terms and conditions applicable to Other Posted Material, as set forth at <http://nrs.harvard.edu/urn-3:HUL.InstRepos:dash.current.terms-of-use#LAA>

Share Your Story

The Harvard community has made this article openly available.
Please share how this access benefits you. [Submit a story](#).

[Accessibility](#)

Novel Characterization of MHC Class II–Negative Population of Resident Corneal Langerhans Cell–Type Dendritic Cells

Pedram Hamrah, Qiang Zhang, Ying Liu, and M. Reza Dana

PURPOSE. The presence of antigen-presenting cells (APCs) such as Langerhans cells (LCs), an epithelial form of dendritic cells (DCs), in corneal tissue is critical for generation of immune responses, including graft rejection and herpetic keratitis. The purpose of this study was to characterize the distribution and major histocompatibility complex (MHC) antigen expression of corneal LCs.

METHODS. Normal and inflamed corneas were excised from BALB/c mice, and immunofluorescence staining for CD11c, CD11b, CD45, CD80 (B7.1), CD86 (B7.2), CD3, and MHC class II (Ia) was performed by confocal microscopy on wholemount corneal epithelium.

RESULTS. CD11c⁺ MHC class II–positive LCs were found in the limbus and corneal periphery, but not in the center of the normal cornea. These cells were CD45 positive, exhibiting bone marrow derivation, and CD3 and CD11b negative, confirming a DC lineage. Additionally, these cells were CD80 and CD86 negative, reflecting an immature phenotype. In the central and paracentral areas, however, significant numbers of CD11c⁺ LCs were detected that expressed no MHC class II. It is important to note that although the density of the LCs declined from the limbus toward the center of the cornea, they were always present. In the inflamed cornea, the expression of MHC class II and costimulatory molecules CD80 and CD86 was significantly enhanced, and present in all parts of the cornea, in contrast to the normal cornea.

CONCLUSIONS. The present study demonstrates for the first time the phenotype and distribution of MHC class II–negative LCs in the murine corneal epithelium. In the inflamed cornea, the LCs become activated as reflected by expression of B7 costimulatory markers. These changes in activation markers may provide additional information for devising novel immunomodulatory strategies. (*Invest Ophthalmol Vis Sci.* 2002;43:639–646)

Langerhans cells (LCs) were originally described by Paul Langerhans in 1868 in the skin epidermis,¹ but their function and origin remained obscure for more than a century. It has now been established that LCs are a population of dendritic cells (DCs) that mediate antigen presentation.² The current

dogma holds that these cells represent a discrete leukocyte population of specialized or “professional” antigen-presenting cells (APCs) with an extraordinary capacity for initiating T-lymphocyte responses.² The cardinal properties of APCs include their ability to take up, process, and present antigen; migrate selectively through tissues; and stimulate and direct T-lymphocyte–dependent responses. As such, LCs are the critical sentinel cells of the immune system in epithelial tissues that perform immune surveillance.

In the cornea, the presence of histologically similar atypical “onkeratinocytes” was noted in 1867.³ Corneal LCs, similar to skin LCs, are bone marrow–derived cells^{4–7} that represent the professional APCs of the ocular surface.^{8,9} Constitutive expression of major histocompatibility complex (MHC) class II antigens is thought to be a characteristic feature of DCs (including LCs) in the corneal epithelium.^{9–15} Under nonpathologic circumstances, LCs are the only cells that constitutively express MHC class II (Ia) molecules in the corneal epithelium¹⁰ and in the epidermis of the skin.^{16,17} MHC antigens have been implicated as important components in both the generation and expression of the immune response.¹⁸ Over the past several decades, the search for corneal APCs, largely reliant on their MHC class II expression, has led to the opinion that the normal central cornea is essentially devoid of APCs, regardless of species or strain,^{9,12,19–29} although rare MHC class II–positive cells have been described occasionally.^{11,14,24,30–32} Despite the purported absence of these cells in the normal cornea, it is generally acknowledged that a number of corneal stimuli (e.g., infection, trauma) can induce LC migration into the cornea from the limbus.^{33–39}

There are important biological implications for the contention that the normal cornea is devoid of a DC population. For example, the putative absence of a normal endowment of LCs in the central cornea has led many investigators to propose that the priming of recipient T cells in corneal transplantation relies practically exclusively on migration of host APCs into the cornea, where they can process antigens and then present processed peptides to naive T cells in lymphoid organs through the indirect pathway of sensitization.^{8,37} This is in contrast to other forms of solid organ transplantation, such as heart or kidney, where the donor tissue contains significant numbers of APC passenger leukocytes that can directly sensitize host T cells by the concomitant expression of donor MHC and processed antigens.⁴⁰ In addition to their role in transplantation, the number of class II–positive LCs present in the central areas of the cornea also correlates with the promotion of inflammatory responses in herpes simplex keratitis and the resultant degree of damage to the cornea.^{34,41–45}

In the present study we show, using highly sensitive confocal microscopy techniques, that the normal uninflamed cornea is in fact endowed with a significant number of MHC class II–negative LC-type DCs that are in an immature state. In contrast, the inflamed cornea is characterized by activated LCs, reflected by the upregulated expression of class II MHC and costimulatory molecules, including CD80 (B7.1) and CD86 (B7.2).

From the Laboratory of Immunology, Schepens Eye Research Institute and the Department of Ophthalmology, Harvard Medical School, Boston, Massachusetts.

Supported by Grants K08-EY0363 and R01-EY12963 from the National Institutes of Health, a research grant from the Massachusetts Lions Eye Research Fund, and a William and Mary Greve Special Scholar Award from Research to Prevent Blindness (MRD).

Submitted for publication January, 24 2001; revised October 11, 2001; accepted November 1, 2001.

Commercial relationships policy: N.

The publication costs of this article were defrayed in part by page charge payment. This article must therefore be marked “advertisement” in accordance with 18 U.S.C. §1734 solely to indicate this fact.

Corresponding author: Reza Dana, Schepens Eye Research Institute, Harvard Medical School, 20 Staniford Street, Boston, MA 02114; dana@vision.eri.harvard.edu.

TABLE 1. Monoclonal Antibodies Used in Labeling

Primary Antibody (Clone)	Specificity	Control Antibody
Ia ^d -FITC (39-10-8)	BALB/c mouse class II MHC antigen	Mouse IgG 3-FITC
Ia ^b -FITC (AF6-120.1)	C57BL/6 mouse class II MHC antigen	Mouse IgG 2a-FITC
CD11c (HL3)	Integrin DC/LC marker	Hamster IgG
CD11b-FITC (M1/70)	MAC-1, integrin monocyte-macrophage marker	Rat IgG 2b-FITC
CD45 (30-F11)	Panleukocyte marker	Rat IgG 2b
CD80-FITC (16-10A1)	B7.1 costimulatory molecule	Hamster IgG
CD86-PE (GL1)	B7.2 costimulatory molecule	Rat IgG 2a
CD3e-FITC (145-2C11)	T-lymphocyte marker	Hamster IgG

PE, phycoerythrin.

METHODS

Experimental Animals

Seven to 14-week-old male BALB/c and C57BL/6 mice (Taconic Farms, Germantown, NY) were used in these experiments. For the transplantation experiments BALB/c (H-2^d) mice were used as recipients and C57BL/6 (H-2^b) mice were used as donors. All animals were treated according to the ARVO Statement for the Use of Animals in Ophthalmic and Vision Research.

Cauterization of Corneal Surface

Two weeks before tissue procurement, animals were deeply anesthetized with an intraperitoneal injection of 3 to 4 mg ketamine and 0.1 mg xylazine and were placed under the operating microscope. Using the tip of a hand-held thermal cautery (Aaron Medical Industries Inc., St. Petersburg, FL), five light burns were applied to the central 50% of the cornea, as previously described.³⁵ Immediately after surgery, erythromycin ophthalmic ointment was applied. Corneas were excised 1, 3, 7, and 14 days after cautery application and assessed in immunohistochemical studies as described in later sections.

Transplantation

Orthotopic penetrating keratoplasty was performed as described previously.⁴⁶ Briefly, the recipient cornea was marked with a trephine and excised with microscissors to a size of 1.5 mm. The donor cornea was excised with a 2.0-mm trephine (Storz Instrument Co., St. Louis, MO) and transplanted into the host corneal bed with eight interrupted 11-0 nylon sutures (SharpPoint, Vanguard, TX). Nongrafted donor buttons and transplanted corneas were excised at 2, 6, 16, and 24 hours after surgery and used in immunohistochemical studies.

Transmission Electron Microscopy

Freshly excised healthy BALB/c corneas were fixed in Karnovsky solution. After three washes in cacodylate buffer, corneas were postfixed for 1.5 hours in 1% osmium tetroxide in the same buffer. Corneas were washed with H₂O, stained in aqueous 2% uranyl acetate, dehydrated, and embedded in Epon. Corneal sections were cut at 60 Å and viewed under a transmission electron microscope (model 410; Philips, Eindhoven, The Netherlands).

Antibodies

The primary antibodies (all from PharMingen, San Diego, CA), their specificity, and their respective control antibodies (all from PharMingen), are summarized in Table 1. Secondary antibodies were Cy5-conjugated goat anti-hamster IgG (PharMingen), rhodamine-conjugated goat anti-rat IgG, and FITC-conjugated goat anti-rat IgG (Santa Cruz Biotechnology, Santa Cruz, CA).

Immunohistochemical Studies

Normal, inflamed (cauterized), and transplanted corneas were excised from BALB/c mice. Corneal-conjunctival epithelium was obtained in

whole sheets by a modification of a technique previously described.⁴⁷ Briefly, freshly excised corneas were immersed in phosphate-buffered saline (PBS), containing 20 mM EDTA (Sigma Chemical Co., St. Louis, MO) at 37°C for 1 hour. The epithelium was separated from the underlying stroma with forceps and washed in PBS.

Epithelial sheets were fixed in acetone for 15 minutes at room temperature (RT). To block nonspecific staining, epithelial sheets were incubated in 2% bovine serum albumin (BSA) diluted in PBS (PBS-BSA) for 15 minutes before addition of primary and secondary antibodies. Purified primary antibodies or isotype-matched control antibodies were applied to the samples for 2 hours, followed by a 60-minute incubation of a second FITC- or phycoerythrin (PE)-conjugated primary antibody or by incubation of the secondary antibodies for 60 minutes (all diluted for optimal concentrations in PBS-BSA). Epithelial sheets were further stained with secondary antibodies only, as additional controls. All staining procedures were performed at RT, and each step was followed by three thorough washings in PBS for 5 minutes each. Finally, epithelial sheets were covered with mounting medium (Vector, Burlingame, CA) and examined with a confocal microscope (Leica, Heidelberg, Germany). Epithelial sheets were examined at 160-fold and 400-fold magnifications using a ×10 eyepiece and ×16 or ×40 objective lens. Central, paracentral, and peripheral areas for each cornea were assessed separately. At least three different corneas were examined per each double-staining experiment. Five to eight different fields were analyzed for each specimen using a grid and the numbers averaged. For analytical purposes, the cornea was divided in three different areas. The central area was defined as the area within 0.5 mm of the corneal center. The paracentral region was the area between 0.5 and 1.0 mm of the center. The periphery was defined as being within a 1.0- to 1.5-mm radial distance from the center. The limbus was defined as the intervening zone between the cornea and conjunctiva, slightly more than 1.5 mm radially from the corneal center.

Student's *t*-test was used to compare the number of cells with specific surface markers in different portions of the cornea. *P* < 0.05 was considered significant.

RESULTS

Phenotype, Distribution, and Density of LCs in the Normal Cornea

To characterize the LCs of the corneal epithelium, epithelial sheets were double stained with a combination of antibodies. CD45 staining (the panleukocyte marker) showed large numbers of dendrite-shaped cells throughout the corneal epithelium (Fig. 1A). The density of these cells decreased from the limbus toward the center. Double staining with MHC class II antibody showed expression of MHC class II only at the limbus and periphery of the cornea, whereas the CD45⁺ cells in the paracentral and central areas were all negative for MHC class II (Fig. 1B). Staining with isotype controls instead of primary antibodies showed no labeling (Fig. 1C). All CD45-labeled cells, both in the periphery and in the center of the cornea, had the

FIGURE 1. Corneal, unlike limbal, $CD45^+$ cells were found to be MHC class II negative. Confocal micrographs of CD45 (red) and CD11c (green) double-stained sections show that all $CD45^+$ bone marrow-derived cells were CD11c positive (yellow) in the corneal periphery (A). To evaluate MHC class II expression (Ia^d, green) by $CD45^+$ cells (red) wholemounted corneal epithelial sheets were double stained. $CD45^+$ cells were present throughout the cornea, with the density decreasing from the limbus (lower right corner) toward the center of the cornea (upper left corner) (B). The same cells are MHC class II-positive in the limbus and periphery of the cornea (yellow), but not in the paracentral and central areas (B). Staining with the CD45 isotype control (C) and CD11c isotype control (D) showed no staining (C). Magnification, $\times 160$.



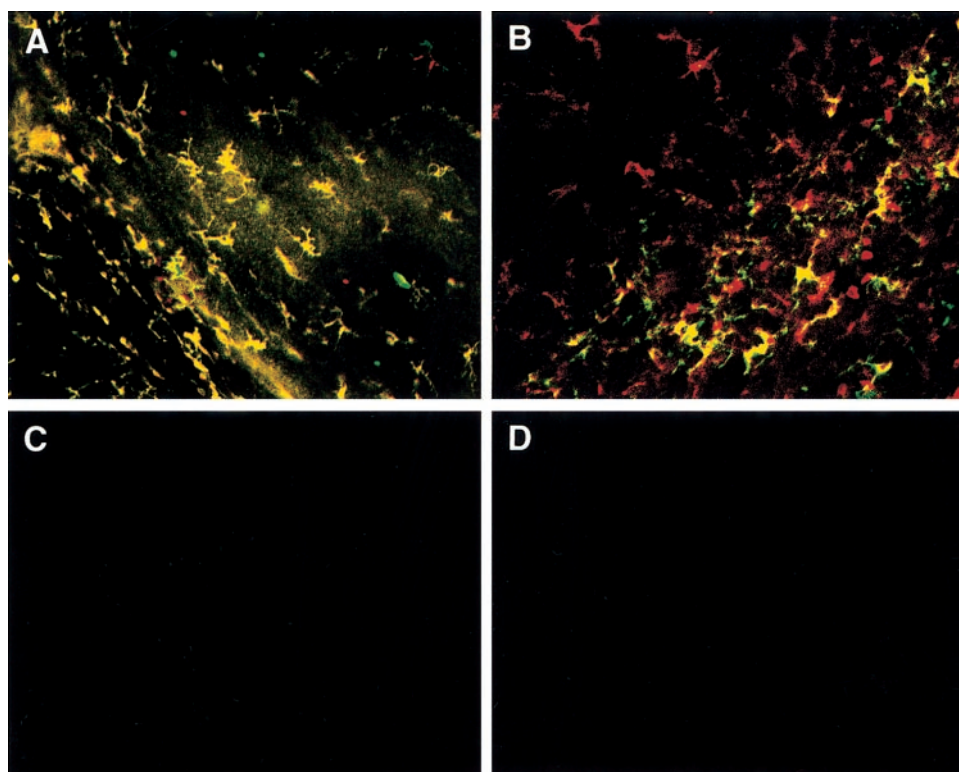

classic dendritic cell morphology of LCs, as shown at higher magnifications (Figs. 2A, 2B). The same cells, however, were all MHC class II negative (Fig. 2C) in paracentral and central areas of the cornea.

Double labeling of epithelial sheets with CD11c and B7 (CD80 or CD86) costimulatory molecules showed that all $CD11c^+$ cells in the normal uninfamed cornea were negative for both CD80 (Fig. 3) and CD86 (results not shown). Further analysis showed that all the dendritic-shaped cells were positive for CD11c, a marker for DCs, and negative for CD11b (monocyte marker) and CD3 (T cell marker), confirming their DC lineage.

The results on cell distribution and cell surface molecules in the normal cornea are summarized in Figure 4: $CD45^+$ - $CD11c^+$ LCs decreased in density from the periphery of the cornea toward the center. Nearly one half of these cells were MHC class II positive in the periphery, but there was no

expression of MHC class II in the central or paracentral areas. Regardless of localization of MHC class II expression, all samples were negative for CD11b, CD3, CD80c, and CD86.

In addition to the immunohistochemical studies, transmission electron microscopy (TEM) was performed to confirm presence of these bone marrow-derived cells in the cornea. TEM demonstrated the presence of numerous dendritic cells with long processes interdigitating among the corneal epithelial cells (Fig. 5A). A subset of these cells contained multilaminated Birbeck granules (Fig. 5B), a specific marker for LCs, suggesting that these cells represent an LC phenotype.

Distribution and Density of LCs in the Inflamed Cornea

The cell surface phenotype of corneal LCs changed dramatically in corneal inflammation. CD45 and CD11c double stain-

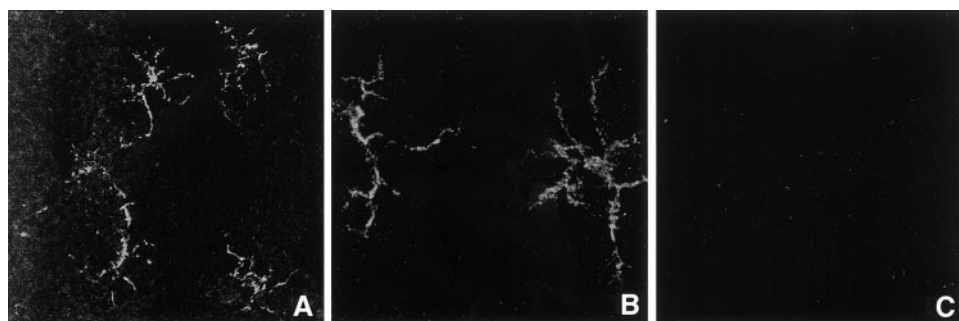

FIGURE 2. Confocal micrographs show MHC class II-negative LCs in the center of the corneal epithelium. Wholemounted corneal epithelial sheets were double stained with anti-CD45 and MHC class II or with anti-CD11c and MHC class II. (A) Center of the cornea contained $CD45^+$ dendritic leukocytes. CD11c expression of these cells in the center of the cornea provides evidence that they were of DC lineage (B) and the higher magnification (C) shows typical dendritic morphology. The $CD45^+$ - $CD11c^+$ cells in the center did not express MHC class II antigens, as reflected by absence of staining with anti-Ia. Magnification: (A, C) $\times 400$; (B) $\times 1000$.

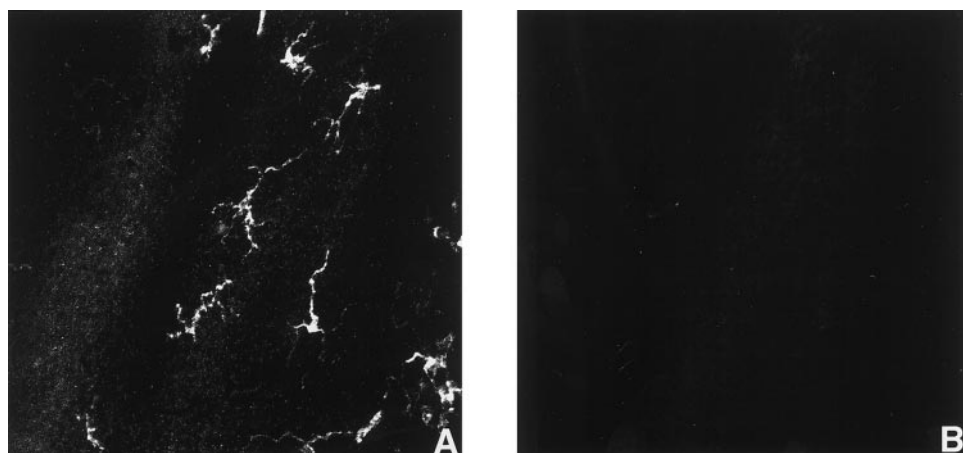

FIGURE 3. LCs throughout the normal corneal epithelium were CD80 negative. Large numbers of CD11c⁺ cells were present in the corneal periphery (A). However, these cells did not express the B7 costimulatory molecules in the uninflamed cornea (B). Results were similar for CD86 (not shown). Magnification, $\times 400$.

ing with MHC class II showed that the density of central LCs increased after cautery application. Furthermore, in BALB/c corneas, a subset of LCs in the center and paracentral areas of the cornea uniformly expressed MHC class II by day 3 after cauterization (Figs. 6A, 6B). The number of MHC class II-positive cells increased through 14 days after cautery. In addition, there was novel expression of CD80 and CD86 (B7 costimulatory molecules) by CD11c⁺ cells throughout the corneas, uniformly by day 3 and at later time points (Fig. 7). The expression of MHC class II and B7 by epithelial DCs, was first observed around the (central) cautery sites at day 3, whereas the paracentral areas between the cautery sites and the limbus remained MHC class II negative. By days 7 and 14 after cautery, these sites also contained class II- and B7-positive cells.

The results on cell distribution and cell surface molecules in inflamed corneas at day 14 after cautery are summarized in Figure 8: The number of leukocytic (CD45⁺) cells in the peripheral, paracentral, and central areas of the cornea increased by 100%, 43%, and 29%, respectively ($P < 0.005$, $P < 0.09$, $P < 0.31$, respectively) compared with the normal cornea. This increase consisted largely of a DC population as suggested by CD11c expression (Fig. 8). In addition to changes in cell number, cells detected in the central and paracentral areas also showed upregulated MHC class II expression in the inflamed cornea. Enhanced expression of MHC class II was particularly apparent in the paracentral and central areas of the cornea. Put another way, although in the inflamed setting the absolute number of MHC class II⁺ cells was still higher in the periphery than in the center, the relative increase in class II expression was more marked in the center of the cornea, in that there was virtually no expression of class II by these cells in the uninflamed setting. In addition, inflammation was also associated with enhanced expression of the B7 costimulatory markers, CD80 and CD86, indicating the relative maturation of these cells and their greater potential capacity for sensitization.

Expression of MHC Class II by Donor Corneal Cells in Transplantation

The presence (or absence) of donor MHC class II antigen in the corneal graft has important implications for the mechanisms by which graft-recipient hosts become sensitized to transplanted antigens.^{8,37,40} To determine whether the enhanced detection of MHC class II-positive cells in grafts is (solely) due to influx of host leukocytes or also due to upregulated expression of resident donor LCs (as described earlier), we performed double staining against the DC marker CD11c and donor-type MHC of C57BL/6 mice (Ia^b) at different time points after transplantation into BALB/c (Ia^d) mice. Staining for donor-derived MHC

class II on nongrafted corneal buttons and at 2, 6, and 16 hours after corneal transplantation showed no expression of donor MHC class II; however, as early as 24 hours after corneal transplantation, novel expression of donor class II was detected (Fig. 9). These MHC class II-positive donor cells were CD11c and CD45 positive. An interesting observation at the early time points when no staining for donor MHC class II was detected was a centrifugal migration of MHC class II-negative CD45⁺CD11c⁺ cells toward the graft-host border (Fig. 9, arrows).

DISCUSSION

The present study indicates that resident MHC class II-negative LCs are present in the epithelium of the normal murine cornea. Previous studies in guinea pig, hamster, mouse, and human have established that MHC class II-positive LCs are present in the epithelium of the conjunctiva and peripheral cornea but are essentially absent from the central cornea.^{9,12,19-29} The

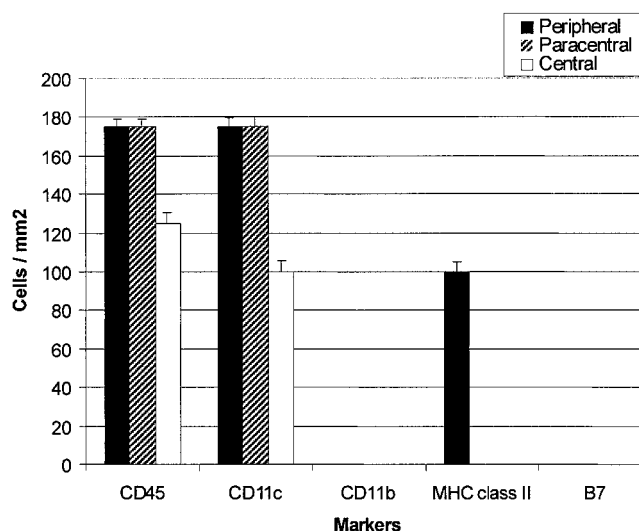

FIGURE 4. Enumeration of multiple cell surface phenotypic markers, based on location, in the uninflamed cornea. Corneas of BALB/c mice were excised, epithelial sheets removed and LC densities in the periphery, paracentral, and central areas of the cornea assessed separately with different markers. The data indicate the presence of large numbers of MHC class II-negative LCs in the paracentral and central regions of the cornea. The mean cells per square millimeter \pm SD from five to eight fields of at least three corneas per staining were compared.

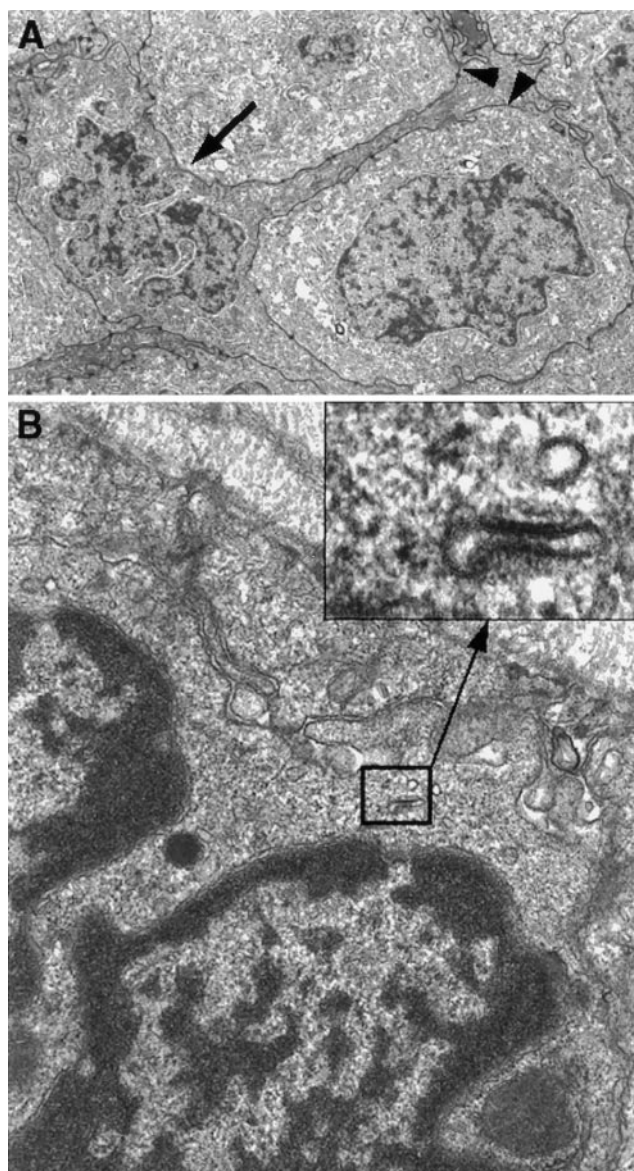

FIGURE 5. Transmission electron micrograph of central corneal LCs. (A) The center of normal uninflamed corneas contained numerous dendritic cells (arrow) with long processes interdigitating between epithelial cells (arrowheads) as seen by TEM. (B) Typical multilaminated Birbeck granules, a specific marker exhibited by some LCs can be found on a subset of these cells (B). Magnification: (A) $\times 7,500$; (B) $\times 52,500$; (B, inset) $\times 150,000$.

characteristic high expression of MHC class II by professional APC (including DCs and LCs) populations, on the one hand, coupled with the failure to routinely detect class II-positive cells in the uninflamed cornea on the other, has led to the conclusion that the cornea is devoid of resident APCs.^{9,12,19–29}

Using an immunofluorescence double-staining technique applied to confocal microscopy, we observed two phenotypically distinct populations of leukocytes throughout the corneal epithelium: a MHC class II-positive population, located in the periphery of the cornea and the limbus, and a MHC class II-negative population, located in the central areas of the normal cornea. TEM studies confirmed the presence of dendritic-shaped cells in the central corneal epithelium; moreover, a subset of these cells contained Birbeck granules, identifying them as having an LC lineage. Given that these cells collectively exhibit dendritic morphology and, except for MHC class

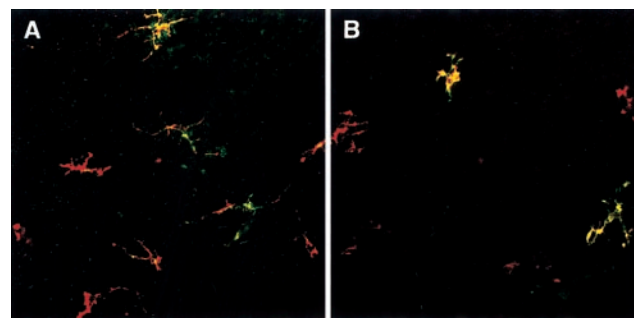

FIGURE 6. Inflamed eyes contained MHC class II-positive LCs. Corneas of BALB/c mice received cautery in the central 2 mm, and whole-mounted corneal epithelial sheets were assessed for expression of MHC class II in the center of the cornea. Two representative sections are shown (A, B). Double staining was performed for CD11c (red) and MHC class II (green), demonstrating that unlike the absent expression of MHC class II in the normal uninflamed cornea, some of these LCs expressed MHC class II (yellow) (A, B). Magnification, $\times 400$.

II expression, have identical expression (or absence of expression) of cell surface markers ($CD45^+$, $CD11b^-$, $CD11c^+$, $CD3^-$, $CD80^-$, $CD86^-$), we believe that they represent an LC-type DC population.⁴⁸ The absence of CD80 or CD86 expression by these cells regardless of their location is characteristic of LCs in normal uninflamed tissues^{48,49} and defines these cells as being in an immature or precursor stage. The negative expression for CD3 and CD11b excludes the presence of T-cells (including Thy-1 positive dendrite-shaped T-cells), and monocytes-macrophages in this lineage.

The MHC class II-positive LCs in the periphery account for slightly more than half of the total resident LCs ($CD11c^+$ $CD45^+$) in the cornea. The MHC class II-positive LC density of 100 cells/mm² in the periphery correlates with results previously obtained by other groups.^{9,50} However, to our knowl-

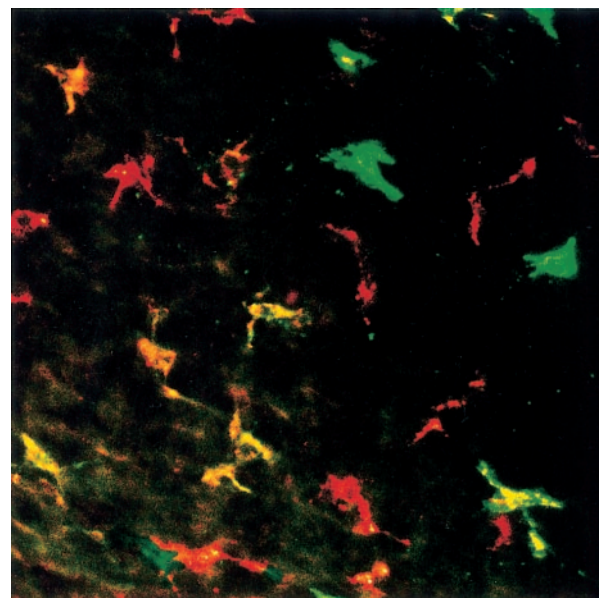

FIGURE 7. Corneal dendritic cells in inflamed corneas expressed co-stimulatory molecules. Double staining of inflamed (cauterized) whole-mounted corneal epithelial sheets with MHC class II (IA^d; green) and B7.2/CD86 (red) shows significant numbers of MHC class II-positive cells in the paracentral region of the cornea. Many of these cells also coexpressed costimulatory molecules (yellow). A representative micrograph is shown; similar results were obtained with B7.1/CD80. Magnification, $\times 400$.

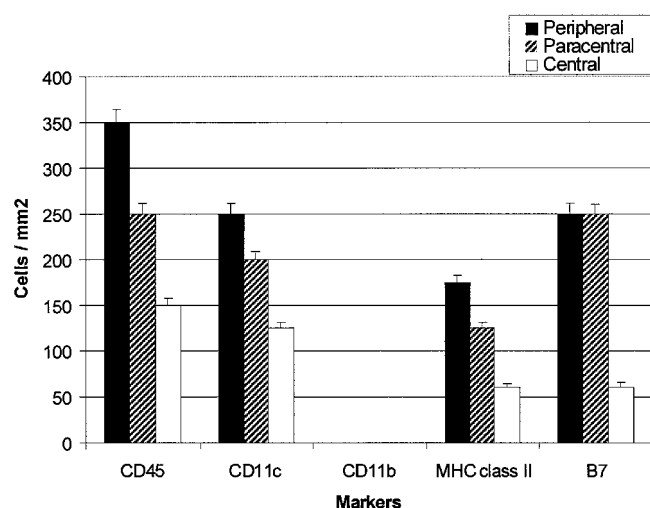

FIGURE 8. Enumeration of multiple cell surface phenotypic markers, based on location, in the inflamed cornea. The data indicate that CD45⁺-CD11c⁺ cells migrated into the cornea. Moreover, a significant number of cells upregulated expression of MHC class II and B7 costimulatory molecules after induction of inflammation. Mean cells per square millimeter \pm SD from five to eight fields of at least three corneas per staining are compared.

edge, we are the first group to report the presence of MHC class II-negative LCs in the cornea. In 1964, when LCs were thought to be melanocytes, Segawa et al. described three different populations of LCs in the human cornea.⁵¹ One of these populations, the "nonpigmented dendritic cell" was found in "all" parts of the cornea, including the center of the epithelium. In retrospect, it is not clear whether Segawa et al. were looking at the same cells as are described in this study. In several studies, MHC class II-negative LCs have been described in the skin.⁵²⁻⁵⁵ Because CD1a is a highly reliable indicator for noncorneal LCs, those studies demonstrate that CD1a⁺ LCs may be class II negative in the skin epidermis.

The comparison between CD1a and MHC class II antigen expression, is not possible in the corneal epithelium, however, because corneal LCs do not express the CD1a antigen, in contrast to their counterparts in the skin.^{31,56,57} Therefore, it may not be surprising that the novel MHC class II-negative LC population described herein was not detected previously. In addition, our studies are based on confocal microscopic evaluation of corneal epithelial sheets, which has the advantage of examining multiple layers over a broad surface area. In our experience, even with confocal microscopy, detection of LC populations in the cornea is very difficult in cross-sectional studies, because the transection of the LCs makes it difficult to evaluate these cells' morphology. This may explain why some investigators have described occasional class II⁺ dendrite-like cells^{11,14,24,30-32} in the cross-sectioned cornea, but were unable to make any firm conclusions regarding their identity.

We found that in inflammation, the expression of MHC class II and B7 molecules (CD80 and CD86) is potently upregulated. This upregulation was observed in cauterized corneas uniformly at day 3 after cauterization: first near the cautery sites and later throughout the cornea. Although cells migrating into the cornea from the limbus also contribute to the increased density of MHC class II⁺ and B7⁺ cells, our data suggest that most of these cells, especially in the central and paracentral areas, are resident LCs. There are several lines of evidence to support this: First, although the total number of CD11c⁺ cells increased from 80/mm² in the normal cornea to 103/mm² in the inflamed cornea, the number of MHC class II⁺ cells increased from 0/mm² to 51/mm², suggesting that recruitment of

cells into the corneal center was not entirely responsible for changes in MHC class II expression. Second, at early time points after cautery, MHC class II and B7 positive cells were first present around cautery sites in the corneal center, whereas the peripheral sites were still negative for these activation markers, suggesting that cells expressing these markers were not simply being recruited from the periphery. Third, in the transplantation experiments, we noted novel expression of donor-derived MHC Ia antigens among the graft's CD11c⁺ cells 24 hours after transplantation, similarly suggesting that recruitment of cells from the (host) periphery could not entirely explain the upregulation of MHCs in the graft.^{8,32,37} Moreover, the negative expression of donor MHC antigens at early time points after transplantation rules out contamination as a cause of this expression. We also noted that the CD11c cells migrated centrifugally toward the graft-host interface before class II upregulation, suggesting that the environment at the graft-host border plays a major role in the upregulation of class II in these cells.

Candidate molecules that are known to upregulate expression of costimulatory and MHC class II molecules and induce the maturation of DCs and LCs, include tumor necrosis factor (TNF)- α , granulocyte-macrophage colony-stimulating factor (GM-CSF), and interleukin (IL)-1.⁵⁸⁻⁶² Previous studies by our group using the IL-1 receptor antagonist (IL-1ra) to suppress IL-1 function locally, showed that topical IL-1ra suppresses LC activities and ultimately promotes ocular immune privilege and corneal transplant survival.^{63,64} One way IL-1ra's immune modulatory effect could be explained is its suppression of limbal (host) APC recruitment into the graft, which would result in decreased capacity for antigen processing. However, in view of our current data, we speculate that one additional mechanism by which anti-inflammatory agents may downmodulate corneal immunity is by suppressing the maturation of resident APCs in

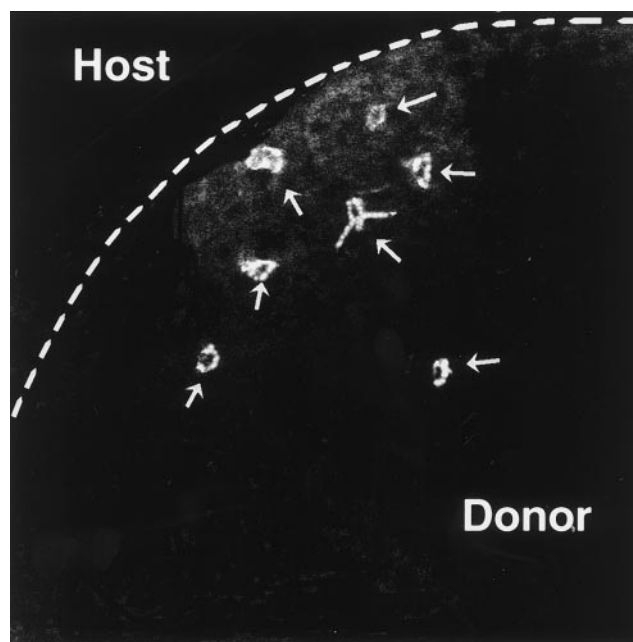

FIGURE 9. MHC class II-negative corneal button shows upregulated donor-type MHC class II 24 hours after transplantation. Corneal transplantation was performed using C57BL/6 (Ia^b) mice as donors and BALB/c (Ia^d) mice as recipients. The central donor cornea, which was devoid of MHC class II (Ia^b)-positive cells before transplantation, exhibited donor-derived MHC class II-positive cells (arrows) as early as 24 hours after transplantation. These cells were CD11c positive in double-stained corneas. Magnification, $\times 400$.

the cornea. This hypothesis is supported by previous data from our laboratory in which we showed that intracorneal injection of LCs can promote generation of immunity to intracameral antigens, but that suppression of IL-1 activity (even in the presence of high numbers of intracorneal LCs) abrogates the capacity of LCs to promote immunity to ocular antigens.⁶⁴ Hence, we propose that the absence (or generation) of immunity to corneal antigens cannot be explained simply by the numbers of APCs present in the cornea, but also must take into account these cells' maturation state.

The cells described herein fit the phenotypic characteristics of progenitor or immature APCs. Progenitor and immature APCs (including DCs and LCs) in general have negligible to absent MHC class II and B7 costimulatory expression.⁶⁵ Although immature LCs are highly capable of antigen uptake and processing, in contrast to mature LCs, they have a weak stimulatory capacity for activating T cells, due to their failure to provide naive T cells with requisite costimulatory signals.⁶⁵ However, exposure of these cells to the proper (proinflammatory) cytokine microenvironment promotes their maturation, during which these cells lose their capacity to process antigens and instead gain the capacity to stimulate T cells. Our data suggest that the proinflammatory milieu induced by cauterization or transplantation of the cornea is associated with maturation of resident corneal LCs.

Little is known about the exact molecular mechanisms that regulate LC maturation in the cornea on the one hand, or those that retain large numbers of these LCs in an immature state on the other. It is known that prostaglandin E₂⁶⁶ and cytokines such as TGF- β and IL-10^{49, 67} have a profound capacity to suppress the stimulatory role of LCs and to downregulate MHC class II expression. Given that there is constitutive expression of a variety of immunosuppressive factors in the eye (including the cornea), it is attractive to propose that active suppression of LC maturation, with associated absence of MHC class II and costimulatory molecule expression, may in fact represent an important facet of ocular immune privilege.

The presence of an MHC class II-negative subpopulation of immature LCs in the cornea may have important implications for a wide range of immunoinflammatory responses in the anterior segment, including alloimmune, autoimmune, and innate immune responses. Further studies are needed, to determine the molecular mechanisms that regulate the maturation of these cells and their immunobiologic phenotype in stimulating (or tolerizing) T cells generated in response to ocular antigens.

Acknowledgments

The authors thank their colleagues at the Schepens Eye Research Institute, Ilene Gipson and Wayne Streilein, for helpful advice; Don Pottle (Confocal Microscopy Unit) for excellent technical assistance; and Pat Pearson (Morphology Unit) for providing invaluable help in the corneal TEM studies.

References

1. Langerhans P. Über die Nerven der menschlichen Haut. *Virchows Arch Path Anat Physiol*. 1868;44:325-337.
2. Steinman RM. The dendritic cell system and its role in immunogenicity. *Annu Rev Immunol*. 1991;9:271-296.
3. Engelmann TW. Über die Hornhaut des Auges (1867). In: Virchow H, ed. *H. Graefe-Saemisch. Handbuch der gesamten Augenheilkunde*. Vol. 1, 2nd ed. Leipzig, 1910:30-31.
4. Katz SI, Tamaki K, Sachs DH. Epidermal Langerhans cells are derived from cells originating in bone marrow. *Nature*. 1979;282:324-326.
5. Stingl G, Tamaki K, Katz SI. Origin and function of epidermal Langerhans cells. *Immunol Rev*. 1980;53:149-174.

6. Tamaki K, Katz SI. Ontogeny of Langerhans cells. *J Invest Dermatol*. 1980;75:12-13.
7. Wolff K, Stingl G. The Langerhans cell. *J Invest Dermatol*. 1983;80(suppl):17S-21S.
8. Dana MR, Qian Y, Hamrah P. Twenty-five-year panorama of corneal immunology. emerging concepts in the immunopathogenesis of microbial keratitis, peripheral ulcerative keratitis, and corneal transplant rejection. *Cornea*. 2000;19:625-643.
9. Gillette TE, Chandler JW, Greiner JV. Langerhans cells of the ocular surface. *Ophthalmology*. 1982;89:700-711.
10. Klareskog L, Forsum U, Malmnäs T, Rask L, Peterson PA. Expression of Ia antigen-like molecules on cells in the corneal epithelium. *Invest Ophthalmol Vis Sci*. 1979;18:310-313.
11. Rodrigues MM, Rowden G, Hackett J, Bakos I. Langerhans cells in the normal conjunctiva and peripheral cornea of selected species. *Invest Ophthalmol Vis Sci*. 1981;21:759-765.
12. Fujikawa LS, Colvin RB, Bhan AK, Fuller TC, Foster CS. Expression of HLA-A/B/C and -DR locus antigens on epithelial, stromal, and endothelial cells of the human cornea. *Cornea*. 1982;1:213-222.
13. Whitsett CF, Stulting RD. The distribution of HLA antigens on human corneal tissue. *Invest Ophthalmol Vis Sci*. 1984;25:519-524.
14. Vantrappen L, Geboes K, Missotte L, Maudgal PC, Desmer V. Lymphocytes and Langerhans cells in the normal human cornea. *Invest Ophthalmol Vis Sci*. 1984;26:220-225.
15. Catry L, Van den Oord J, Foets B, Missotten L. Morphologic and immunophenotypic heterogeneity of corneal dendritic cells. *Graefes Arch Clin Exp Ophthalmol*. 1991;29:182-185.
16. Rowden G, Lewis MG, Sullivan AK. Ia antigen expression on human epidermal Langerhans cells. *Nature*. 1977;268:247-248.
17. Klareskog L, Tjernlund UM, Forsum U, Peterson PA. Epidermal Langerhans cells express Ia antigens. *Nature*. 1977;268:248-250.
18. Parham P, Strominger J. Histocompatibility antigens: structure and function. In: *Histocompatibility Antigens*. London: Chapman and Hall; 1982:119-185.
19. Bergstresser PR, Fletcher CR, Streilein JW. Surface density of Langerhans cells in relation to rodent epidermal sites with special immunologic properties. *J Invest Dermatol*. 1980;74:77-80.
20. Rowden G. Expression of Ia antigens on Langerhans cells in mice, guinea pigs, and man. *J Invest Dermatol*. 1980;75:22-31.
21. Tagawa Y, Takeuchi T, Matsuda H, Prendergast RA, Silverstein AM. Distribution and immunologic role of Langerhans cells in ocular surface epithelium. *Invest Ophthalmol Vis Sci*. 1981;20(Suppl):2.
22. Jager MJ. Corneal Langerhans cells and ocular immunology. *Reg Immunol*. 1992;4:186-195.
23. Tuft SJ, Hawkins P, McKenzie JL, Hart DNJ. The localization of histocompatibility antigens in human cornea. *Trans Ophthalmol Soc NZ*. 1984;36:36-37.
24. Treseler PA, Foulks GN, Sanfilippo F. The expression of HLA antigens by cells in the human cornea. *Am J Ophthalmol*. 1984;98:763-772.
25. Mayer DJ, Daar AS, Casey TA, Fabre JW. Localization of HLA-A, B, C and HLA-DR antigens in the human cornea: practical significance for grafting technique and HLA typing. *Transplant Proc*. 1983;15:126-129.
26. Streilein JW, Toews GB, Bergstresser PR. Corneal allografts fail to express Ia antigens. *Nature*. 1979;282:320-321.
27. Peeler JS, Niederkorn JY. Antigen presentation by Langerhans cells in vivo: donor-derived Ia⁺ Langerhans cells are required for induction of delayed-type hypersensitivity but not for cytotoxic T lymphocyte responses to alloantigens. *J Immunol*. 1986;136:4362-4371.
28. Pepose JS, Gardner KM, Nestor MS, Foos RY, Pettit TH. Detection of HLA class I and II antigens in rejected human corneal allografts. *Ophthalmology*. 1985;92:1480-1484.
29. Baudouin C, Fredj-Reygrobelle D, Gastaud P, Lapalus P. HLA DR and DQ distribution in normal human ocular structures. *Curr Eye Res*. 1988;7:903-911.
30. Chandler JW, Cummings M, Gillette TE. Presence of Langerhans cells in central cornea of normal human infants. *Invest Ophthalmol Vis Sci*. 1985;26:113-116.

31. Seto SK, Gillette TE, Chandler JW. HLA-DR⁺/T6⁻ Langerhans cells of the human cornea. *Invest Ophthalmol Vis Sci.* 1987;28:1719-1722.
32. Katami M. The mechanisms of corneal graft failure in the rat. *Eye.* 1995;9:197-207.
33. Suzuki T, Sano Y, Kinoshita S. Conjunctival inflammation induces Langerhans cell migration into the cornea. *Curr Eye Res.* 2000;21:550-553.
34. Asbell PA, Kamenar T. The response of Langerhans cells in the cornea to herpetic keratitis. *Curr Eye Res.* 1987;6:179-182.
35. Williamson JSP, Dimarco S, Streilein JW. Immunobiology of Langerhans cells on the ocular surface. I: langerhans cells within the central cornea interfere with induction of anterior chamber associated immune deviation. *Invest Ophthalmol Vis Sci.* 1987;21:759-765.
36. Niederkorn JY, Peeler JS, Mellon J. Phagocytosis of particulate antigens by corneal epithelial cells stimulates interleukin-1 secretion and migration of Langerhans cells into central cornea. *Reg Immunol.* 1989;2:83-90.
37. Sano Y, Ksander BR, Streilein JW. Fate of orthotopic corneal allografts in eyes that cannot support anterior chamber-associated immune deviation induction. *Invest Ophthalmol Vis Sci.* 1995;36:2176-2185.
38. Lang RM, Friedlaender MH, Schoenrock BJ. A new morphologic manifestation of Langerhans cells in guinea pig corneal transplants. *Curr Eye Res.* 1981;1:161-167.
39. Garcia-Olivares E, Carreras B, Gallardo JM. Presence of Langerhans cells in the cornea of *Klebsiella* kerato-conjunctivitis mice. *Invest Ophthalmol Vis Sci.* 1988;29:108-111.
40. Lafferty KJ, Prowse SJ, Simeonovic CJ, Warren HS. Immunobiology of tissue transplantation: a return to the passenger leukocyte concept. *Annu Rev Immunol.* 1983;1:143-173.
41. Hendricks RL, Janowicz M, Tumpey TM. Critical role of corneal Langerhans cells in CD4⁺ but not CD8-mediated immunopathology in herpes simplex virus-1-infected mouse corneas. *J Immunol.* 1992;148:2522-2529.
42. Jager MJ, Atherton SS, Bradley D, et al. Herpetic stromal keratitis in mice: less reversibility in the presence of Langerhans cells in the central cornea. *Curr Eye Res.* 1991;10:69-73.
43. Jager MJ, Bradley D, Atherton SS, et al. Presence of Langerhans cells in the central cornea linked to the development of ocular herpes in mice. *Exp Eye Res.* 1992;54:835-841.
44. McLeish W, Rubsamen P, Atherton SS, et al. Immunobiology of Langerhans cells on the ocular surface. II: role of central corneal Langerhans cells in stromal keratitis following experimental HSV-1 infection in mice. *Reg Immunol.* 1989;2:236-243.
45. Miller JK, Laycock KA, Nash MM, et al. Corneal Langerhans cell dynamics after herpes simplex virus reactivation. *Invest Ophthalmol Vis Sci.* 1993;34:2282-2290.
46. Yamagami S, Miyazaki D, Ono S, Dana MR. Differential chemokine gene expression after corneal transplantation. *Invest Ophthalmol Vis Sci.* 1999;40:2892-2897.
47. Gillette TE, Chandler JW. Immunofluorescence and histochemistry of corneal epithelial flat mount: use of EDTA. *Curr Eye Res.* 1981;1:249-253.
48. Hart DNJ. Dendritic cells: unique leukocyte populations which control the primary immune response. *Blood.* 1997;90:3245-3287.
49. Kawamura T, Furue M. Comparative analysis of B7-1 and B7-2 expression in Langerhans cells: differential regulation by T helper type 1 and T helper type 2 cytokines. *Eur J Immunol.* 1995;25:1913-1917.
50. Hazlett LD, Grevengood C, Berk RS. Change with age in limbal conjunctival epithelial Langerhans cells. *Curr Eye Res.* 1983;2:423-425.
51. Segawa K. Electron microscopic studies on the human corneal epithelium: Dendritic cells. *Arch Ophthalmol.* 1964;72:650-659.
52. Fithian E, Kung P, Goldstein G, Rubinfeld M, Fenoglio C, Edleson R. Reactivity of Langerhans cells with hybridoma antibody. *Proc Natl Acad Sci USA.* 1981;78:2541-2544.
53. Haftek M, Faure M, Schmitt D, Thivolet J. Langerhans cells in skin from patients with psoriasis: quantitative and qualitative study of T6 and HLA-DR antigen-expressing cells and changes with aromatic retinoid administration. *J Invest Dermatol.* 1983;81:10-14.
54. Harrist TJ, Muhlbauer JE, Murphy GF, Mihm MC, Bhan AK. T6 is superior to Ia (HLA-DR) as a marker for Langerhans cells and indeterminate cells in normal epidermis: a monoclonal antibody study. *J Invest Dermatol.* 1983;80:100-103.
55. Silberer M, Stingl G, Aberer E. Downregulation of class II molecules on epidermal Langerhans cells in Lyme borreliosis. *Br J Dermatol.* 2000;143:786-794.
56. Seto SK, Chandler JW. Lack of T6 induction on human corneal Langerhans cells in vitro. *Invest Ophthalmol Vis Sci.* 1990;31:102-106.
57. Philipp W, Göttinger W. T6-Positive Langerhans cells in diseased corneas. *Invest Ophthalmol Vis Sci.* 1991;32:2492-2497.
58. Dekaris I, Zhu SN, Dana MR. TNF- α Regulates corneal Langerhans cell migration. *J Immunol.* 1999;162:4235-4239.
59. Heufler C, Koch F, Schuler G. Granulocyte/macrophage colony-stimulating factor and interleukin 1 mediate the maturation of murine epidermal Langerhans cells into potent immunostimulatory dendritic cells. *J Exp Med.* 1988;167:700-705.
60. Caux C, Dezutter-Dambuyant C, Schmidt D, Banchereau J. GM-CSF and TNF- α cooperate in the generation of dendritic Langerhans cells. *Nature.* 1992;360:258-261.
61. Cumberbatch M, Dearman RJ, Kimber I. Langerhans cells require signals from both tumor necrosis factor- α and interleukin-1 β for migration. *Immunology.* 1997;92:388-395.
62. Schuler G, Steinman RM. Murine epidermal Langerhans cells mature into potent immunostimulatory dendritic cells in vitro. *J Exp Med.* 1985;161:526-546.
63. Dana MR, Yamada J, Streilein JW. Topical interleukin 1 receptor antagonist promotes corneal transplant survival. *Transplantation.* 1997;63:1501-1507.
64. Dana MR, Dai R, Zhu SN, Yamada J, Streilein JW. Interleukin-1 receptor antagonist suppresses Langerhans cell activity and promotes ocular immune privilege. *Invest Ophthalmol Vis Sci.* 1998;39:70-77.
65. Thomson AW, Lu L, Murase N, Demetris AJ, Rao AS, Starzl TE. Microchimerism, dendritic cell progenitors and transplantation tolerance. *Stem Cells.* 1995;13:622-639.
66. Henke PK, Bergamini TM, Brittian KR, Polk HC. Prostaglandin E2 modulates MHC-II (Ia) suppression in biomaterial infection. *J Surg Res.* 1997;69:372-378.
67. Enk AH, Saloga J, Becker D, et al. Induction of hapten-specific tolerance by interleukin-10 in vivo. *J Exp Med.* 1994;179:397-402.