



Klippel–Feil Syndrome with Sprengel Deformity and Extensive Upper Extremity Deformity: A Case Report and Literature Review

Citation

Stelzer, John W., Miguel A. Flores, Waleed Mohammad, Nathan Esplin, Jonathan J. Mayl, and Christopher Wasylw. 2018. "Klippel–Feil Syndrome with Sprengel Deformity and Extensive Upper Extremity Deformity: A Case Report and Literature Review." *Case Reports in Orthopedics* 2018 (1): 5796730. doi:10.1155/2018/5796730. <http://dx.doi.org/10.1155/2018/5796730>.

Published Version

doi:10.1155/2018/5796730

Permanent link

<http://nrs.harvard.edu/urn-3:HUL.InstRepos:35014822>

Terms of Use

This article was downloaded from Harvard University's DASH repository, and is made available under the terms and conditions applicable to Other Posted Material, as set forth at <http://nrs.harvard.edu/urn-3:HUL.InstRepos:dash.current.terms-of-use#LAA>

Share Your Story

The Harvard community has made this article openly available.
Please share how this access benefits you. [Submit a story](#).

[Accessibility](#)

Case Report

Klippel–Feil Syndrome with Sprengel Deformity and Extensive Upper Extremity Deformity: A Case Report and Literature Review

John W. Stelzer ¹, Miguel A. Flores,² Waleed Mohammad,³ Nathan Esplin ³,
Jonathan J. Mayl,³ and Christopher Wasyliv²

¹Department of Orthopaedic Surgery, Massachusetts General Hospital, Harvard Medical School, Boston, MA, USA

²Department of Diagnostic Radiology, Florida Hospital, Orlando, FL, USA

³University of Central Florida College of Medicine, Orlando, FL, USA

Correspondence should be addressed to John W. Stelzer; jwstelzer@gmail.com

Received 24 August 2017; Accepted 26 November 2017; Published 18 January 2018

Academic Editor: Koichi Sairyo

Copyright © 2018 John W. Stelzer et al. This is an open access article distributed under the Creative Commons Attribution License, which permits unrestricted use, distribution, and reproduction in any medium, provided the original work is properly cited.

Introduction. Klippel–Feil syndrome (KFS) is a congenital anomaly resulting from fusion of cervical vertebral bodies secondary to the dysregulation of signaling pathways during somite development. It is commonly associated with scoliosis and Sprengel deformity. We present a case of KFS with commonly associated abnormalities as well as deformities that have not yet been reported in the literature. **Case Presentation.** A 3-year-old girl presented for further evaluation of a left upper extremity deformity following a negative genetic workup. Upon physical exam and radiographic imaging, the patient was diagnosed with KFS and associated abnormalities including cervical scoliosis, Sprengel deformity, and congenital deformity of the left upper extremity. Deformities of the left upper extremity include radioulnar synostosis, a four-rayed hand, and absent thenar musculature. The Sprengel deformity was corrected surgically with a Woodward procedure. **Discussion.** Congenital musculoskeletal deformities can be differentiated based upon spinal and limb embryology. The presence of extraspinal abnormalities not originating from somite differentiation may suggest a severe form of KFS. Important considerations in the workup of the KFS patient include looking for deformities of the shoulder girdle and upper extremities to identify abnormalities for intervention at a young age.

1. Introduction

Klippel–Feil syndrome (KFS) is a congenital anomaly resulting from fusion of cervical vertebral bodies, characterized by the triad of cervical vertebral body fusion, low posterior hairline, and short neck with limited range of motion [1–3]. KFS is a rare condition, seen in approximately 1 in 40,000–42,000 live births with approximately equal distribution in males and females [4–6]. Pathogenesis of the disorder likely involves various dominant and recessive genetic mutations including *GDF6*, *GDF3*, *MEOX1*, and *RIPPLY2* which are responsible for transcription regulation and signaling pathways involved in somite development during embryogenesis [7–12]. KFS may be associated with other deformities, including Sprengel deformity (a congenitally high scapula), scoliosis, hearing impairment, congenital heart disease, lung defects, and genitourinary malformation [13, 14].

2. Case Presentation

The patient is a 3-year-old girl from China who initially presented with an ongoing diagnosis of left upper extremity deformity. Previous radiographs showed a deformity within the left forearm and hand, but left radial aplasia was excluded. Holt–Oram syndrome was previously excluded due to the lack of cardiac malformations and, more definitively, the lack of mutations within the *TBX5* gene. Klippel–Trenaunay syndrome was previously excluded due to the lack of a port-wine stain or other vascular malformations and the absence of limb or tissue overgrowth. Previous genetic testing revealed no mutations within the *PIK3CA* gene, making Klippel–Trenaunay syndrome unlikely.

Physical examination demonstrated a left hand with only four digits, likely from congenital fusion of the first and second digits which functioned as a thumb, opposing to the

fifth digit with very good strength. The patient's left forearm measured 2 centimeters shorter than the right with apparent synostosis of the left proximal radioulnar joint. Additionally, the left humerus measured 3 centimeters shorter than the right. The patient was unable to undergo passive pronation or supination of the hand with preserved flexion and extension at the elbow joint. Examination of the patient's back demonstrated a symmetrically higher left scapula with a hard prominence palpable at the cervicothoracic junction.

Initial outside radiographs of the cervical, thoracic, and lumbar spine demonstrated mild scoliosis of the cervical spine. Further imaging revealed partial fusion of the left cervicothoracic spine from C4 to T1 (Figure 1). Elevation of the left scapula with an associated omovertebral bone was also noted (Figures 2 and 3). These findings are consistent with Klippel-Feil syndrome with an associated Sprengel deformity. Additional imaging of the left upper extremity confirmed a proximal radioulnar synostosis (Figure 4). Incidental findings included a left cervical rib and tracheal bronchus. The patient suffered no hearing impairment and no congenital cardiac or genitourinary defects upon further workup. Although genetic testing to further support a diagnosis of KFS was offered, the parents of the patient declined, since the immediate treatment plans would remain unchanged regardless of the results. Additional conditions considered in the patient's differential diagnosis included Poland syndrome and MURCS (müllerian duct aplasia-renal aplasia-cervicothoracic somite dysplasia) association; however, these were unlikely due to the lack of symptomology classically associated with the musculoskeletal deformities seen in each condition.

3. Discussion

Klippel-Feil syndrome was described over 100 years ago by Maurice Klippel and André Feil. However, opinions regarding associated abnormalities and treatment options are still evolving [2, 3]. The classic cervical vertebral abnormalities of KFS are well known and associated with derangements within the signaling pathways during paraxial mesoderm differentiation and somite development [12]. The literature also reports occurrences of KFS with common associated anomalies. Our case is unique due to the multiple extraspinal manifestations identified in a single patient, including Sprengel deformity and significant left upper extremity deformities such as proximal radioulnar synostosis and a four-rayed hand without thenar musculature. To the best of the author's knowledge, oligodactyly with absence of thenar musculature has not yet been reported with KFS.

Cervical scoliosis, which is the most common associated abnormality with KFS, was seen in the case presented. The patient also demonstrated partial fusion of the left cervicothoracic spine from C4 to T1 (Figure 1). Vertebral anomalies at the cervicothoracic junction are secondary only to the C2-C3 junction in prevalence of fusion anomalies [15]. The classification system recently proposed by Samartzis et al. defines the cervical spine fusion patterns for patients with KFS. The classification is determined radiographically such that Type I patients are defined as having a single congenitally fused cervical segment. Type II patients have

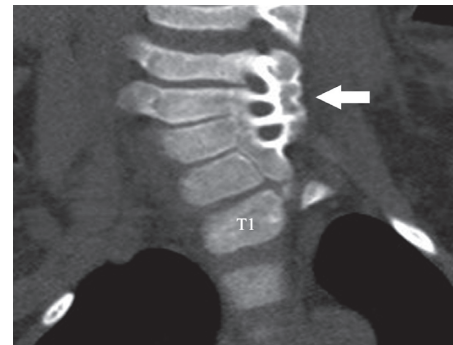

FIGURE 1: CT, coronal reformatted image demonstrates partial fusion involving the left cervicothoracic spine from C4 through T1 in a patient with Klippel-Feil syndrome (arrow). (Courtesy of Miguel Flores, MD, Orlando, FL.)



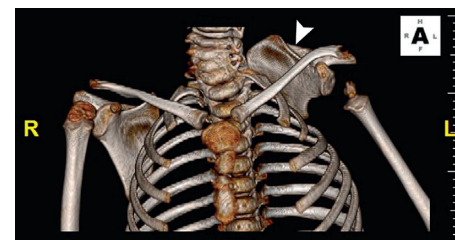

(a)



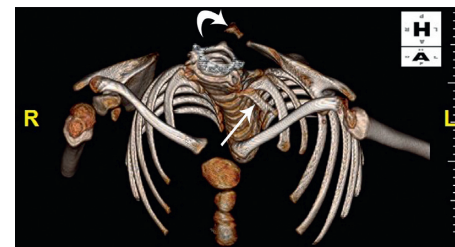

(b)

FIGURE 2: CT, 3D reconstructed images demonstrate Sprengel deformity in a patient with Klippel-Feil syndrome with abnormal elevation of the left scapula (a, arrowhead) and associated omovertebral bone (b, curved arrow). Incidental left cervical rib was also identified (b, arrow). (Courtesy of Miguel Flores, MD, Orlando, FL.)

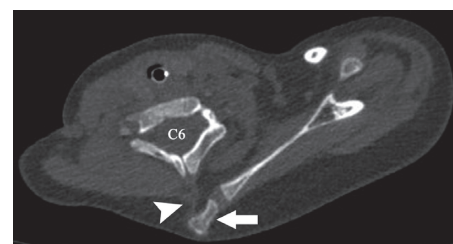

FIGURE 3: CT, axial image demonstrates Sprengel deformity with associated omovertebral bone (arrow) and fibrocartilaginous band (arrowhead). (Courtesy of Miguel Flores, MD, Orlando, FL.)

multiple, noncontiguous congenitally fused segments, and Type III patients have multiple contiguous, congenitally fused cervical segments [16]. Under this proposed classification, our patient would be classified as a Type III KFS.

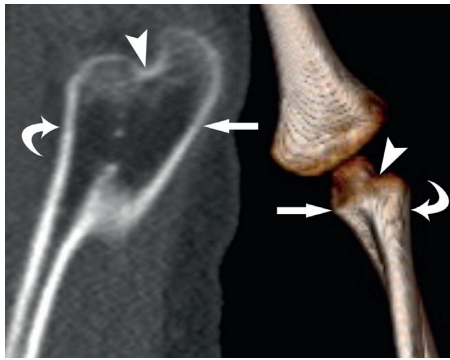

FIGURE 4: CT, sagittal reformatted (*left*) and 3D reconstructed (*right*) images demonstrate left radioulnar (radius = curved arrows, ulna = arrows) synostosis (arrowheads) in a patient with Klippel–Feil syndrome. (Courtesy of Miguel Flores, MD, Orlando, FL.)

No surgical intervention, such as disc arthroplasty or fusion of unstable adjacent cervical spine levels, was indicated for our patient, since neurologic symptoms to suggest radiculopathy or myelopathy were not evident. However, Type III KFS patients do have increased risk of developing radiculopathic or myelopathic symptoms when compared to Type I and II patients [16]. Typical age of onset of spine-related neurologic symptoms is between 10 and 11 years of age for KFS patients when the disorder is identified in childhood. However, patients with milder forms of KFS not detected in childhood can present with neurologic symptoms into their 40s [16–18]. For this reason, the patient was encouraged to continue routine follow-up to evaluate for future development of neurological deficit.

In addition to cervical scoliosis, the presence of a Sprengel deformity was identified. This deformity, the second most common deformity associated with KFS, was first described by Eulenberg in 1863 [13, 19]. Years later, others described cases of the congenitally elevated scapula, but it was Otto Sprengel who described the pathology and proposed a theory of its existence in 1891 [20, 21]. The accepted cosmetic classification of Sprengel deformity, the Cavendish classification, was proposed in 1972 [22].

The Cavendish classification system proposed grades based on the deformity. Grade 1 is described as a very mild deformity that is not noticeable when the patient is dressed. Grade 2 is described as a mild deformity that is visible as a lump in the web of the neck when the patient is dressed. Grade 3 is a moderate deformity described as an easily visible deformity with the shoulder joint elevated 2–5 centimeters. Grade 4 is a severe deformity with shoulder joint elevation greater than 5 centimeters or evidence of the superior angle of the scapula near the occiput with or without webbing. Grading can be difficult because of the variation in appearance within a single grade. Although this classification does not consider function, it is utilized in the management of the deformity for objective differentiation when surgical intervention is necessitated to correct both appearance and function.

In the case of our patient, the left shoulder was elevated with scapular elevation to the level of C4–5 on CT imaging (Figure 2), translating clinically to a Grade 3 Sprengel

deformity according to the Cavendish classification. The undescended scapula seen in Sprengel deformity is at times fixed in place to the adjacent vertebra by a pathognomonic omovertebral bone or fibrocartilaginous bridge preventing necessary scapular rotation during arm abduction past 90° (Figure 3) [23]. The arm is often unable to abduct and continue over the head due to the downward-facing glenoid cavity which may develop in the setting of a severely mal-rotated scapula.

The treatment for Sprengel deformity depends on the severity of the abnormality. For mild deformities classified as Cavendish Grades 1 and 2, nonsurgical options including physical therapy, stretching, and continued observation are most beneficial for the prevention of torticollis and decreased range of motion. Moderate and severe deformities that fall into the higher Cavendish classification grades are candidates for surgical intervention. Many surgical procedures for Sprengel deformity correction have been discussed in the literature, but the hallmark techniques involve resection of the omovertebral bone, if present, with caudal relocation of the scapula. Two of the most popular procedures are the Green's and Woodward procedures.

Green's procedure entails detaching muscles from their scapular insertion, elevating the trapezius muscle, and detaching the supraspinatus from the scapula followed by excision of the omovertebral bone. The supraspinous fossa of the scapula is resected, while being cautious not to injure the suprascapular neurovasculature, and the latissimus dorsi and serratus anterior are detached from the scapula as well. Once the scapula is descended to the corrected position, the muscles are reattached to it. Modifications have been made to the initial Green's procedure including a clavicular osteotomy to reduce the risk of brachial plexus injury, dissection of the insertion of the serratus anterior, and suturing of the inferior pole of the scapula to the thoracic cage into a pocket of the latissimus dorsi muscle [24].

The Woodward procedure was described in 1961 and is often the operation of choice for deformity correction. The procedure involves detaching the trapezius, rhomboid, and levator scapulae muscles at the midline origin followed by removing the omovertebral bone. Next, prominent bony portions of the scapula are removed as well, as the scapula is pulled downward and the muscle attachments are reattached distally to help secure the lowered scapula [25].

Surgical correction is recommended at a young age, usually between 3 and 8 years. However, a few studies have suggested that age does not influence outcomes [26, 27]. Since a higher-grade Sprengel deformity limits the patient's function by impeding necessary rotation of the scapula and shoulder girdle, surgical correction of the Sprengel deformity was indicated in our patient. Surgical correction would improve both function and aesthetics.

Limitations and complications specific to the surgical procedures for Sprengel deformity correction include hypertrophic scarring, regrowth of the resected bone, neurologic injury to the brachial plexus, and scapular winging [28–32]. Although cosmetic and functional improvements are not always optimally restored to normal, the improvements seen in the aesthetics and function of the scapula can

be very significant. The mean arm abduction improvements in studies with correctional surgery for Sprengel deformity have been reported between 49° and 77°. Additionally, the mean improvement of Cavendish grading has been reported from 1.5 to 2.0 grades lower in follow-up studies after surgical correction [28, 33–38].

The Sprengel deformity was not the only musculoskeletal abnormality resulting in physical limitation. The patient's left upper extremity syndactyly and proximal radioulnar synostosis (Figure 4) only allowed for flexion and extension at the elbow joint. Pronation and supination were not possible secondary to the proximal radioulnar synostosis that kept the left arm fixed in 10 degrees of pronation. Surgical correction to restore pronation and supination, however, was not advised. Surgical correction for congenital radioulnar synostosis is rarely indicated except in cases of severe deformity (i.e., $\geq 60^\circ$ of pronation) due to high recurrence rates and therefore was not performed [39–41].

4. Conclusion

Congenital musculoskeletal deformities can be differentiated based on mechanisms of spinal and limb embryology. The presence of extraspinous manifestations, not originating from somite differentiation, may be indicative of a more severe form of Klippel-Feil syndrome. Important considerations in the workup of the KFS patient include looking for deformities of the shoulder girdle and upper extremities. Identifying these associated abnormalities early is paramount to assess for potential surgical intervention at a young age.

Conflicts of Interest

The authors declare that they have no conflicts of interest.

References

- [1] D. Samartzis, P. Kalluri, J. Herman, J. P. Lubicky, and F. H. Shen, "Clinical triad findings in pediatric Klippel-Feil patients," *Scoliosis and Spinal Disorders*, vol. 11, p. 15, 2016.
- [2] M. Klippel and A. Feil, "Un cas d'absence des vertèbres cervicales. Avec cage thoracique remontant jusqu'à la base du crane (cage thoracique cervicale)," *Nouvelle Iconographie de la Salpêtrière*, vol. 25, pp. 223–250, 1912.
- [3] A. Feil, *L'absence et la diminution des vertèbres cervicales (étude clinique et pathogénique); le syndrome de réduction numérique cervicales*, Ph.D. thesis, Université de Paris, Paris, France, 1919.
- [4] E. O. Da Silva, "Autosomal recessive Klippel-Feil syndrome," *Journal of Medical Genetics*, vol. 19, no. 2, pp. 130–134, 1982.
- [5] C. H. Gunderson, R. H. Greenspan, G. H. Glaser, and H. A. Lubs, "The Klippel-Feil syndrome: genetic and clinical reevaluation of cervical fusion," *Medicine*, vol. 46, no. 6, pp. 491–512, 1967.
- [6] R. C. Juberg and J. J. Gershanik, "Cervical vertebral fusion (Klippel-Feil) syndrome with consanguineous parents," *Journal of Medical Genetics*, vol. 13, no. 3, pp. 246–249, 1976.
- [7] M. Tassabehji, Z. M. Fang, E. N. Hilton et al., "Mutations in GDF6 are associated with vertebral segmentation defects in Klippel-Feil syndrome," *Human Mutation*, vol. 29, no. 8, pp. 1017–1027, 2008.
- [8] M. Ye, K. M. Berry-Wynne, M. Asai-Coakwell et al., "Mutation of the bone morphogenetic protein GDF3 causes ocular and skeletal anomalies," *Human Molecular Genetics*, vol. 19, no. 2, pp. 287–298, 2010.
- [9] F. Bayrakli, B. Guclu, C. Yakicier et al., "Mutation in MEOX1 gene causes a recessive Klippel-Feil syndrome subtype," *BMC Genetics*, vol. 14, p. 95, 2013.
- [10] J. Y. Mohamed, E. Fageih, A. Alsiddiky, M. J. Alshammari, N. A. Ibrahim, and F. S. Alkuraya, "Mutations in MEOX1, encoding mesenchyme homeobox 1, cause Klippel-Feil anomaly," *American Journal of Human Genetics*, vol. 92, no. 1, pp. 157–161, 2013.
- [11] E. Karaca, O. O. Yuregir, S. T. Bozdogan et al., "Rare variants in the notch signaling pathway describe a novel type of autosomal recessive Klippel-Feil syndrome," *American Journal of Medical Genetics Part A*, vol. 167a, no. 11, pp. 2795–2799, 2015.
- [12] K. M. Kaplan, J. M. Spivak, and J. A. Bendo, "Embryology of the spine and associated congenital abnormalities," *Spine Journal*, vol. 5, no. 5, pp. 564–576, 2005.
- [13] R. N. Hensinger, J. E. Lang, and G. D. MacEwen, "Klippel-Feil syndrome; a constellation of associated anomalies," *Journal of Bone and Joint Surgery, American Volume*, vol. 56, no. 6, pp. 1246–1253, 1974.
- [14] W. B. Moore, T. J. Matthews, and R. Rabinowitz, "Genitourinary anomalies associated with Klippel-Feil syndrome," *Journal of Bone and Joint Surgery, American Volume*, vol. 57, no. 3, pp. 355–357, 1975.
- [15] D. Samartzis, J. Herman, J. P. Lubicky, and F. H. Shen, "Sprengel's deformity in Klippel-Feil syndrome," *Spine*, vol. 32, no. 18, pp. E512–E516, 2007.
- [16] D. D. Samartzis, J. Herman, J. P. Lubicky, and F. H. Shen, "Classification of congenitally fused cervical patterns in Klippel-Feil patients: epidemiology and role in the development of cervical spine-related symptoms," *Spine*, vol. 31, no. 21, pp. E798–E804, 2006.
- [17] A. Reyes-Sanchez, B. Zarate-Kalfopulos, and L. M. Rosales-Olivares, "Adjacent segment disease in a patient with Klippel-Feil syndrome and radiculopathy: surgical treatment with two-level disc replacement," *SAS Journal*, vol. 1, no. 4, pp. 131–134, 2007.
- [18] S. A. Mirhosseini, S. M. M. Mirhosseini, R. Bidaki, and A. P. Boshroabadi, "Sprengel deformity and Klippel-Feil syndrome leading to cervical myelopathy presentation in old age," *Journal of Research in Medical Sciences*, vol. 18, no. 6, pp. 526–528, 2013.
- [19] M. Eulenberg, "Casuistische Mittelheilungen aus dem Gebiete der Orthopädie," *Archiv fuer Klinische Chirurgie*, vol. 4, pp. 301–311, 1863.
- [20] T. Kolliker, "Mittheilungen aus der chirurgischen Casuistik und Kleinere Mittheilungen. Bemerkungen zum Aufsatz von Dr. Sprengel. Die angeborene Verschiebung des Schulterblattes nach oben," *Archiv für Klinische Chirurgie*, vol. 42, p. 925, 1891.
- [21] O. Sprengel, "Die angeborene Verschiebung des Schulterblattes nach oben," *Archiv für Klinische Chirurgie*, vol. 42, pp. 545–549, 1891.
- [22] M. E. Cavendish, "Congenital elevation of the scapula," *Journal of Bone and Joint Surgery, British Volume*, vol. 54, no. 3, pp. 395–408, 1972.
- [23] Y. Mikawa, R. Watanabe, and Y. Yamano, "Omoclavicular bar in congenital elevation of the scapula. A new finding," *Spine*, vol. 16, no. 3, pp. 376–377, 1991.

- [24] G. Andrault, F. Salmeron, and J. M. Laville, "Green's surgical procedure in Sprengel's deformity: cosmetic and functional results," *Orthopaedics & Traumatology: Surgery & Research*, vol. 95, no. 5, pp. 330–335, 2009.
- [25] D. P. Grogan, E. A. Stanley, and W. P. Bobechko, "The congenital undescended scapula. Surgical correction by the Woodward procedure," *Journal of Bone and Joint Surgery, British Volume*, vol. 65, no. 5, pp. 598–605, 1983.
- [26] B. Greitemann, J. J. Rondhuis, and A. Karbowski, "Treatment of congenital elevation of the scapula. 10 (2–18) year follow-up of 37 cases of Sprengel's deformity," *Acta Orthopaedica Scandinavica*, vol. 64, no. 3, pp. 365–368, 1993.
- [27] A. Khairouni, H. Bensahel, Z. Csukonyi, Y. Desgrippes, and G. F. Pennecot, "Congenital high scapula," *Journal of Pediatric Orthopaedics B*, vol. 11, no. 1, pp. 85–88, 2002.
- [28] A. A. Ahmad, "Surgical correction of severe Sprengel deformity to allow greater postoperative range of shoulder abduction," *Journal of Pediatric Orthopaedics*, vol. 30, no. 6, pp. 575–581, 2010.
- [29] J. L. Borges, A. Shah, B. C. Torres, and J. R. Bowen, "Modified Woodward procedure for Sprengel deformity of the shoulder: long-term results," *Journal of Pediatric Orthopaedics*, vol. 16, no. 4, pp. 508–513, 1996.
- [30] P. Farsetti, S. L. Weinstein, R. Caterini, F. De Maio, and E. Ippolito, "Sprengel's deformity: long-term follow-up study of 22 cases," *Journal of Pediatric Orthopaedics B*, vol. 12, no. 3, pp. 202–210, 2003.
- [31] W. G. Carson, W. W. Lovell, and T. E. Whitesides Jr., "Congenital elevation of the scapula. Surgical correction by the Woodward procedure," *Journal of Bone and Joint Surgery, American Volume*, vol. 63, no. 8, pp. 1199–1207, 1981.
- [32] D. M. Ross and R. L. Cruess, "The surgical correction of congenital elevation of the scapula. A review of seventy-seven cases," *Clinical Orthopaedics and Related Research*, no. 125, pp. 17–23, 1977.
- [33] S. J. Leibovic, M. G. Ehrlich, and D. J. Zaleske, "Sprengel deformity," *Journal of Bone and Joint Surgery, American Volume*, vol. 72, no. 2, pp. 192–197, 1990.
- [34] M. Bellemans and J. Lamoureux, "Results of surgical treatment of Sprengel deformity by a modified Green's procedure," *Journal of Pediatric Orthopaedics B*, vol. 8, no. 3, pp. 194–196, 1999.
- [35] I. McMurtry, G. C. Bennet, and C. Bradish, "Osteotomy for congenital elevation of the scapula (Sprengel's deformity)," *Journal of Bone and Joint Surgery, British Volume*, vol. 87, no. 7, pp. 986–989, 2005.
- [36] D. C. Mears, "Partial resection of the scapula and a release of the long head of triceps for the management of Sprengel's deformity," *Journal of Pediatric Orthopaedics*, vol. 21, no. 2, pp. 242–245, 2001.
- [37] J. J. Masquijo, O. Bassini, F. Paganini, R. Goyeneche, and H. Miscione, "Congenital elevation of the scapula: surgical treatment with Mears technique," *Journal of Pediatric Orthopaedics*, vol. 29, no. 3, pp. 269–274, 2009.
- [38] Z. M. Zhang, J. Zhang, M. L. Lu, G. L. Cao, and L. Y. Dai, "Partial scapulectomy for congenital elevation of the scapula," *Clinical Orthopaedics and Related Research*, vol. 457, pp. 171–175, 2007.
- [39] J. E. Cleary and G. E. Omer Jr., "Congenital proximal radio-ulnar synostosis. Natural history and functional assessment," *Journal of Bone and Joint Surgery, American Volume*, vol. 67, no. 4, pp. 539–545, 1985.
- [40] D. L. Fernandez and E. Joneschild, "'Wrap around' pedicled muscle flaps for the treatment of recurrent forearm synostosis," *Techniques in Hand and Upper Extremity Surgery*, vol. 8, no. 2, pp. 102–109, 2004.
- [41] J. M. Failla, P. C. Amadio, and B. F. Morrey, "Post-traumatic proximal radio-ulnar synostosis. Results of surgical treatment," *Journal of Bone and Joint Surgery, American Volume*, vol. 71, no. 8, pp. 1208–1213, 1989.