



Endoscopic submucosal dissection pocket technique for removal of recurrent colonic lesion

Citation

Aihara, Hiroyuki, Matthew J. Skinner, and Christopher C. Thompson. 2018. "Endoscopic submucosal dissection pocket technique for removal of recurrent colonic lesion." VideoGIE 3 (2): 63-64. doi:10.1016/j.vgie.2017.10.005. <http://dx.doi.org/10.1016/j.vgie.2017.10.005>.

Published Version

doi:10.1016/j.vgie.2017.10.005

Permanent link

<http://nrs.harvard.edu/urn-3:HUL.InstRepos:37298293>

Terms of Use

This article was downloaded from Harvard University's DASH repository, and is made available under the terms and conditions applicable to Other Posted Material, as set forth at <http://nrs.harvard.edu/urn-3:HUL.InstRepos:dash.current.terms-of-use#LAA>

Share Your Story

The Harvard community has made this article openly available.
Please share how this access benefits you. [Submit a story](#).

[Accessibility](#)

Endoscopic submucosal dissection pocket technique for removal of recurrent colonic lesion

Hiroyuki Aihara, MD, PhD, Matthew J. Skinner, MD, Christopher C. Thompson, MD

A 78-year-old woman had undergone a screening colonoscopy in 2010, which revealed an 11-mm flat lesion in the sigmoid colon. This was removed by EMR in a piecemeal fashion, and the area was tattooed. A subsequent colonoscopy in 2016 revealed a 30-mm flat lesion at the previous EMR site. She was referred to our hospital for endoscopic submucosal dissection (ESD).

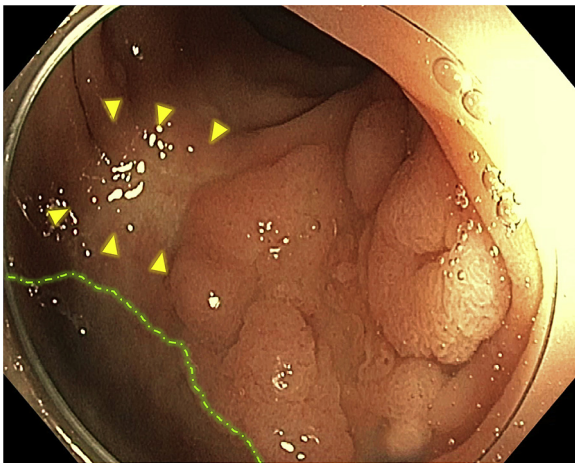

Figure 1. Under white light, EMR scar and tattooed area were observed at the left side of the lesion.

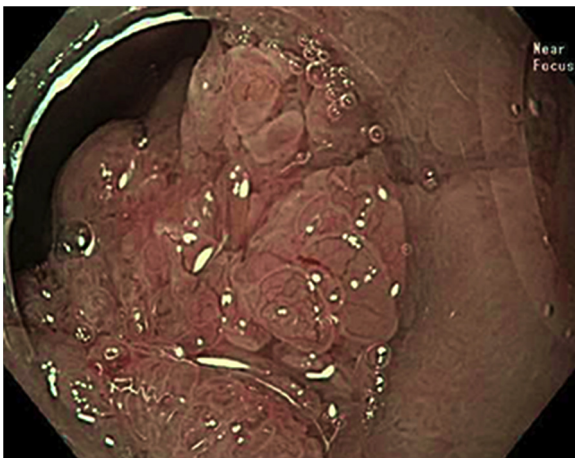

Figure 2. Magnified narrow-band imaging demonstrating dilated but regular capillaries, suggestive of a noninvasive pattern.

Under white light, the EMR scar and tattooed area were observed at the left side of the lesion (Fig. 1). Magnified narrow-band imaging demonstrated dilated but regular capillaries, suggestive of a noninvasive pattern (Fig. 2).¹



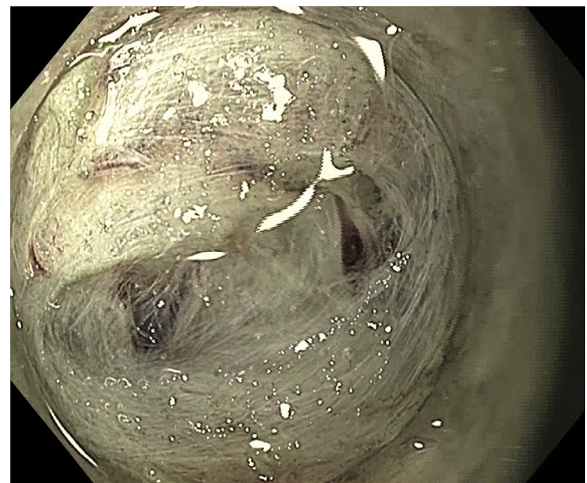

Figure 3. A significantly fibrotic area was observed at the center of the lesion; however, the dissection plane was successfully identified by a submucosal injection with 6% hydroxyethyl starch solution.

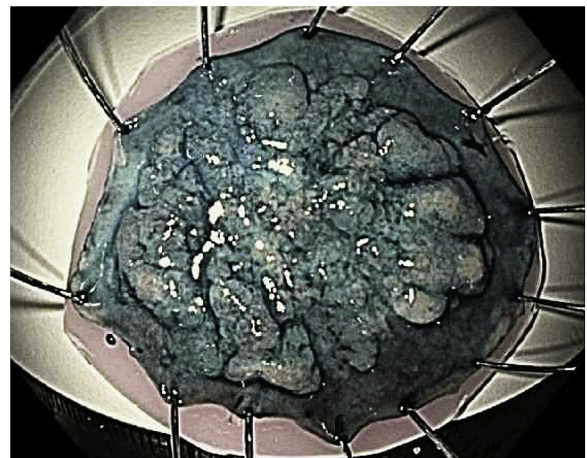

Figure 4. The lesion was removed in en-bloc fashion.

Written transcript of the video audio is available online at www.VideoGIE.org. This video was awarded the "Best of the Best Video Award" at Digestive Disease Week 2017.

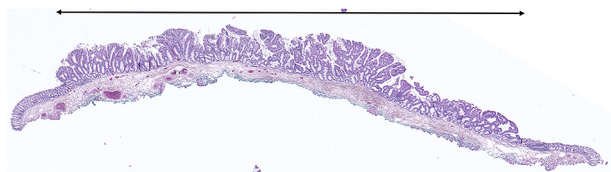

Figure 5. Histopathology showing the lesion to be an adenoma, 3.2 × 3.0 cm, with negative horizontal and vertical margins (H&E).

The pocket creation technique was chosen for the removal of this lesion ([Video 1](#), available online at www.VideoGIE.org).²⁻⁷ In the pocket creation technique, maintenance of the peripheral mucosa helps avoid fluid leakage, which is common in fibrotic lesions, and maintenance of the submucosal bleb. Furthermore, the pocket maintains ideal countertraction during dissection.

A significantly fibrotic area was observed at the center of the lesion ([Fig. 3](#)); however, this area was successfully dissected without muscle injury by the injection of additional solution to identify the dissection plane. Despite significant fibrosis, this technique allowed the ESD to be completed safely ([Fig. 4](#)).

Pathologic examination showed the lesion to be an adenoma measuring 3.2 × 3.0 cm with negative horizontal and vertical margins ([Fig. 5](#)).

DISCLOSURE

Dr Aihara and Dr Thompson are consultants for Olympus America. The other author disclosed no financial relationships relevant to this publication.

Abbreviation: ESD, endoscopic submucosal dissection.

REFERENCES

1. Sano Y, Ikematsu H, Fu KI, et al. Meshed capillary vessels by use of narrow-band imaging for differential diagnosis of small colorectal polyps. *Gastrointest Endosc* 2009;69:278-83.
2. Hayashi Y, Sunada K, Takahashi H, et al. Pocket-creation method of endoscopic submucosal dissection to achieve en bloc resection of giant colorectal subpedunculated neoplastic lesions. *Endoscopy* 2014;46:E421-2.
3. Miura Y, Hayashi Y, Lefor AK, et al. The pocket-creation method of ESD for gastric neoplasms. *Gastrointest Endosc* 2016;83:457-8.
4. Shinozaki S, Hayashi Y, Lefor AK, et al. What is the best therapeutic strategy for colonoscopy of colorectal neoplasia? Future perspectives from the East. *Dig Endosc* 2016;28:289-95.
5. Sakamoto H, Hayashi Y, Miura Y, et al. Pocket-creation method facilitates endoscopic submucosal dissection of colorectal laterally spreading tumors, non-granular type. *Endosc Int Open* 2017;5:E123-9.
6. Yoshida N, Naito Y, Kishimoto M. Endoscopic submucosal dissection of T1 cancer with colonic diverticulum by pocket-creation method. *Dig Endosc* 2017;29:726-7.
7. Miura Y, Shinozaki S, Hayashi Y, et al. Duodenal endoscopic submucosal dissection is feasible using the pocket-creation method. *Endoscopy* 2017;49:8-14.

Division of Gastroenterology, Hepatology, and Endoscopy, Brigham and Women's Hospital, Harvard Medical School, Boston, Massachusetts, USA.

Copyright © 2018 American Society for Gastrointestinal Endoscopy. Published by Elsevier Inc. This is an open access article under the CC BY-NC-ND license (<http://creativecommons.org/licenses/by-nc-nd/4.0/>).

<https://doi.org/10.1016/j.vgie.2017.10.005>