



Blood T1 measurements using slice-interleaved T1 mapping (STONE) sequence

The Harvard community has made this article openly available. [Please share](#) how this access benefits you. Your story matters

Citation	Bellm, Steven, Long Ngo, Jihye Jang, Sophie Berg, Kraig V Kissinger, Beth Goddu, Warren J Manning, and Reza Nezafat. 2016. "Blood T1 measurements using slice-interleaved T1 mapping (STONE) sequence." <i>Journal of Cardiovascular Magnetic Resonance</i> 18 (Suppl 1): P57. doi:10.1186/1532-429X-18-S1-P57. http://dx.doi.org/10.1186/1532-429X-18-S1-P57 .
Published Version	doi:10.1186/1532-429X-18-S1-P57
Citable link	http://nrs.harvard.edu/urn-3:HUL.InstRepos:29407620
Terms of Use	This article was downloaded from Harvard University's DASH repository, and is made available under the terms and conditions applicable to Other Posted Material, as set forth at http://nrs.harvard.edu/urn-3:HUL.InstRepos:dash.current.terms-of-use#LAA

POSTER PRESENTATION

Open Access

Blood T_1 measurements using slice-interleaved T_1 mapping (STONE) sequence

Steven Bellm^{1*}, Long Ngo¹, Jihye Jang¹, Sophie Berg¹, Kraig V Kissinger¹, Beth Goddu¹, Warren J Manning^{1,2}, Reza Nezafat¹

From 19th Annual SCMR Scientific Sessions
Los Angeles, CA, USA. 27-30 January 2016

Background

Slice interleaved T_1 (STONE) mapping sequence was recently proposed to take advantage of increased recovery time of spins to improve accuracy and precision of native myocardial T_1 values. In this sequence, a non-selective inversion pulse is followed by acquisition of the data for different slices. Therefore, blood pool may experience different recovery time at different slice location due to mixing effect and rapid blood flow movement. This may impact ECV measurements using STONE based T_1 mapping sequence. While, a short T_1 of blood after contrast allows full recovery, long native T_1 of blood pool may cause errors in T_1 measurements,

which will manifest as low reproducibility and variations across different locations. Therefore, we sought to assess the native blood T_1 values measured in the right ventricle (RV) and left ventricle (LV) by studying the reproducibility of T_1 measurements at different locations and slices.

Methods

Nine healthy subjects (38 ± 22 years, 4 males) were recruited to participate in an IRB-approved study for imaging. Each subject was in sinus rhythm and was imaged 5 times using STONE sequence with gradient echo readout (STONE-GRE) and steady-state free pre-

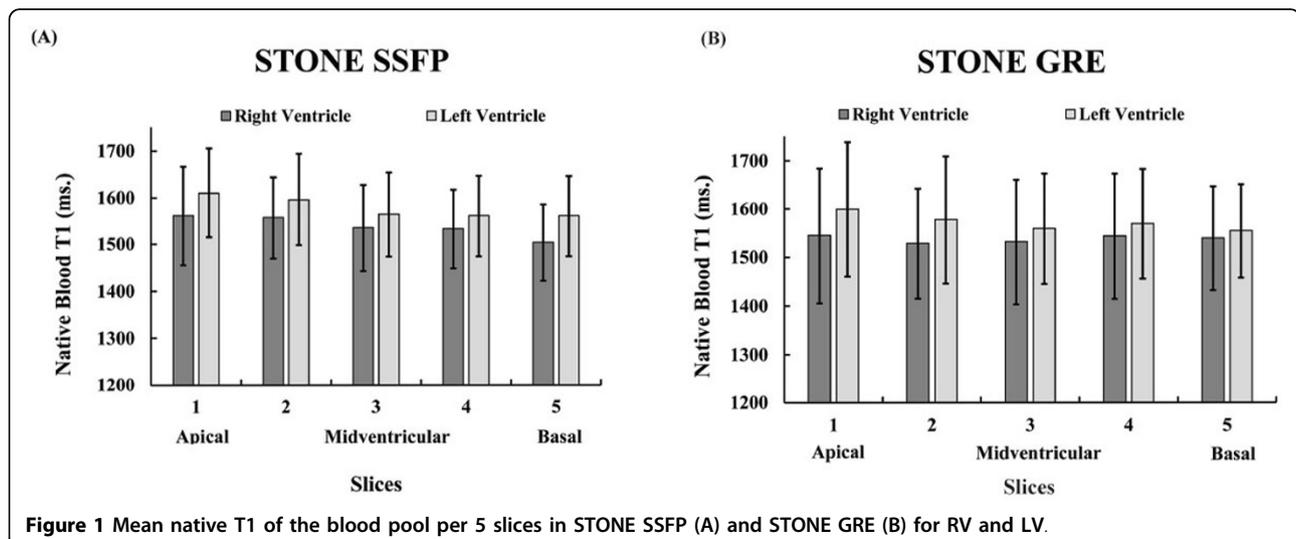

Figure 1 Mean native T_1 of the blood pool per 5 slices in STONE SSFP (A) and STONE GRE (B) for RV and LV.

¹Medicine, Beth Israel Deaconess Medical Center, Harvard Medical School, Boston, MA, USA

Full list of author information is available at the end of the article

cession sequence (STONE-SSFP). T_1 maps were reconstructed after motion correction and voxel-wise curve fitting using a 2-parameter fit model. The region of interest (ROI) for the blood pool was manually marked on five short-axis slices for RV as well as for LV to generate slice-based native T_1 values of the blood pool. Coefficient of variation (CV) analysis for each sequence was used to assess the variability of T_1 measurements between each slice and between the repetitions of measurements.

Results

Figure 1 shows mean T_1 values averaged over all subjects for STONE-SSFP and STONE-GRE. T_1 means in RV were systematically smaller than in LV for both sequences ($p < 0.05$). Figure 2 (A) shows a high reproducibility (GRE: $3.8 \pm 0.6\%$, SSFP: $1.6 \pm 0.4\%$) among 5 slices with significantly smaller CVs in STONE SSFP than in GRE ($p < 0.05$). There was similar variability among the 5 slices for each sequence. Figure 2 (B) shows variability among the subjects with higher reproducibility for STONE SSFP (GRE: $3.7 \pm 1.5\%$, SSFP: $1.6 \pm 0.5\%$).

Conclusions

Native blood T_1 measurements with STONE sequence are reproducible in both LV and RV and there is no systematic difference in T_1 measurements at difference slice locations within LV or RV. However, there are differences in T_1 measurements of LV vs. RV for both sequences.

Authors' details

¹Medicine, Beth Israel Deaconess Medical Center, Harvard Medical School, Boston, MA, USA. ²Radiology, Beth Israel Deaconess Medical Center, Harvard Medical School, Boston, MA, USA.

Published: 27 January 2016

doi:10.1186/1532-429X-18-S1-P57

Cite this article as: Bellm *et al.*: Blood T_1 measurements using slice-interleaved T_1 mapping (STONE) sequence. *Journal of Cardiovascular Magnetic Resonance* 2016 **18**(Suppl 1):P57.



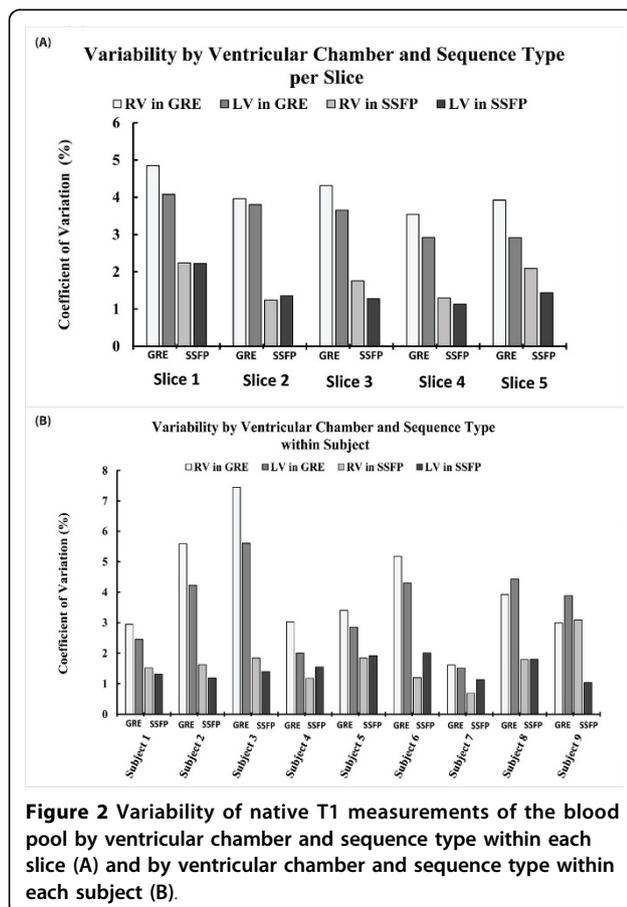

Submit your next manuscript to BioMed Central and take full advantage of:

- Convenient online submission
- Thorough peer review
- No space constraints or color figure charges
- Immediate publication on acceptance
- Inclusion in PubMed, CAS, Scopus and Google Scholar
- Research which is freely available for redistribution

Submit your manuscript at
www.biomedcentral.com/submit

